



TITLE:

# Retroperitoneal schwannoma mimicking lymph node metastasis of seminoma

AUTHOR(S):

Takashi, Munehisa; Sakata, Takao; Zhu, Yuanyuan;  
Sahashi, Masahumi; Shimoji, Toshio; Miyake, Koji

---

CITATION:

Takashi, Munehisa ...[et al]. Retroperitoneal schwannoma mimicking lymph node metastasis of seminoma. 泌尿器科紀要 1991, 37(3): 255-258

ISSUE DATE:

1991-03

URL:

<http://hdl.handle.net/2433/117138>

RIGHT:

## RETROPERITONEAL SCHWANNOMA MIMICKING LYMPH NODE METASTASIS OF SEMINOMA

Munehisa Takashi, Takao Sakata, Yuanyuan Zhu,  
Masahumi Sahashi, Toshio Shimoji and Koji Miyake  
*From the Department of Urology, Nagoya University School of Medicine*

We report a case of retroperitoneal schwannoma mimicking lymph node metastasis. A 32-year-old man presented with an intrascrotal mass, and underwent radical orchiectomy. Histological examination revealed a typical seminoma of the testis. Systemic work-up for staging demonstrated a retroperitoneal mass, which was located in the suprahilar interaorto-caval region. Under the diagnosis of retroperitoneal metastasis of the seminoma, he underwent three courses of cisplatin, vinblastine, and bleomycin (PVB) therapy. Persistence of the tumor after the chemotherapy led to retroperitoneal lymphadenectomy, histological examination then revealing a benign schwannoma. The location of the tumor and its unresponsiveness to chemotherapy might be useful indicators for differentiating lymph node metastasis of seminoma from primary tumors of other origin.

**Key words:** Schwannoma, Retroperitoneum, Seminoma, Lymph node metastasis

### INTRODUCTION

Schwannoma or neurilemoma is a common tumor of the peripheral nerves<sup>1-4)</sup>, benign schwannomas accounting for 0.3 % of retroperitoneal tumors<sup>5)</sup>. In most patients with a retroperitoneal schwannoma, symptoms only become manifest when the tumors became large. Only a few cases have been incidentally found during the course of examinations conducted for other diseases. We report a case of retroperitoneal schwannoma, which appeared to be lymph node metastasis at presentation, in a patient with seminoma.

### CASE REPORT

A 32-year-old man presented with an intrascrotal mass. Physical examination revealed a solid mass of the right testis, 4×3.5×3 cm. He had no pigmentation as found in von Recklinghausen's disease. Urinalysis, complete blood count, and blood chemistry were normal. He underwent right radical orchiectomy. Histological examination revealed a typical seminoma of the testis. Exploration for metastases by ultrasonography and computerized tomography (CT) demonstrated a retroperitoneal mass, located between the abdomi-

nal aorta and the inferior vena cava, cephalically at the level of the renal arteries (Fig. 1). Under the diagnosis of retroperitoneal lymph node metastasis of seminoma, the patient underwent three courses of cisplatin, vinblastine and bleomycin (PVB) therapy. Persistence of the tumor after the chemotherapy led to retroperitoneal lymphadenectomy. Histological examination of the specimen revealed a benign schwannoma of the retroperitoneum. The patient remains well 38 months after the operation.

*Pathological findings.* The resected retroperitoneal tumor had been located in the suprahilar interaorto-caval region. The tumor was encapsulated, measuring 3.6×2.6×2 cm. Its cut surface was gray-white with some central necrosis and hemorrhage. Histologically, spindle cells with twisted nuclei were observed proliferating in the fibrous stroma (Fig. 2). No nuclear palisading was apparent; mitotic figures were rarely present. An immunohistochemical study, employing the indirect peroxidase method previously described<sup>6)</sup>, demonstrated the spindle tumor cells to be positive for vimentin (Fig. 3A) and the  $\beta$ -subunit of S100 protein (S100- $\beta$ , Fig. 3B). In contrast, the tumor cells showed no staining

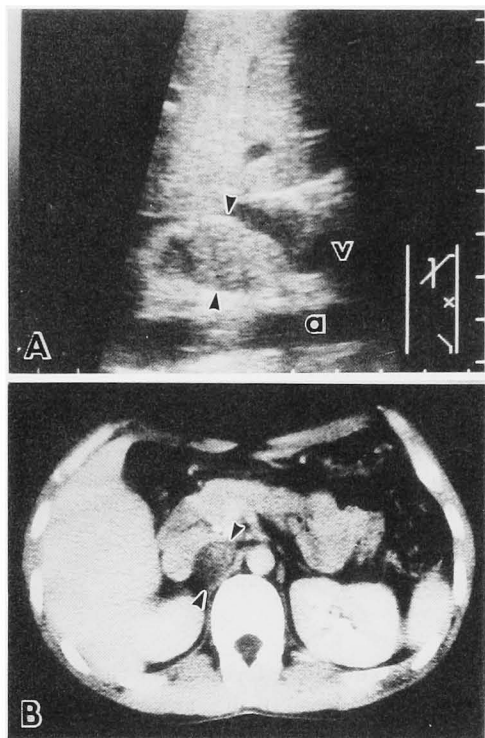

Fig. 1. (A) Ultrasonography and (B) computerized tomography demonstrating presence of a tumor (arrowheads) between the abdominal aorta (a) and the inferior vena cava (v).

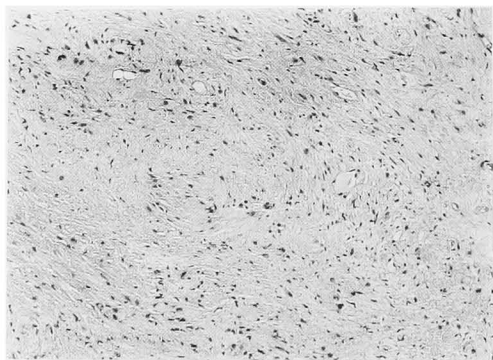

Fig. 2. Spindle cells proliferating in fibrous stroma (HE  $\times 55$ )

for the  $\alpha$ -subunit of S100 protein (Fig. 3C), desmin, muscle-specific actin, epithelial membrane antigen, or  $\gamma$ -enolase. The histological and immunohistochemical findings thus corresponded to those of benign schwannoma.

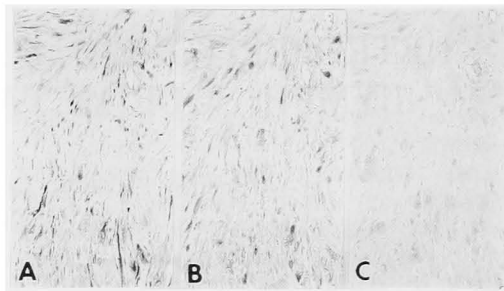

Fig. 3. (A) Immunohistochemical localization of vimentin in spindle tumor cells ( $\times 55$ ). (B) Immunohistochemical localization of the  $\beta$  subunit of S100 protein in tumor cells ( $\times 55$ ). (C) Tumor cells showing no immunostaining for the  $\alpha$ -subunit of S100 protein ( $\times 55$ ).

### DISCUSSION

Schwannoma is a common benign tumor of the peripheral nerves, 45% of benign solitary schwannomas being found in the head and neck, 33% in the extremities, 9% in the soft tissues of the trunk and 14% in various other unusual sites<sup>2)</sup>. About 0.7% solitary schwannomas occur in the retroperitoneum<sup>2)</sup> with benign schwannoma lesions accounting for 0.3% of retroperitoneal tumors<sup>5)</sup>. In the approximately one hundred cases of retroperitoneal schwannoma reported in Japan the sex distribution was equal and the patients were usually between 30 and 60 years of age<sup>7)</sup>. Of particular interest was the finding in one report that 16% of the patients with benign solitary schwannoma also had a malignant tumor apparently unrelated to peripheral nerves<sup>2)</sup>, although no possible explanation was attempted.

Retroperitoneal schwannomas usually present as large masses with abdominal pain, or with nonspecific gastrointestinal complaints<sup>8)</sup>. Tumors are symptomatic only by virtue of their large size<sup>4)</sup>. Although ultrasonography and CT incidentally demonstrate a retroperitoneal tumor as in the present case, the examinations do not provide enough information to enable a specific preoperative diagnosis<sup>8)</sup>.

About 25% of the patients with seminomas have been found to demonstrate metastasis at presentation<sup>9)</sup>. Although semi-

nomas first metastasize to retroperitoneal lymph nodes, supra hilar lymph nodes are rarely involved at an early stage<sup>10)</sup>. The location of the presently described tumor and its unresponsiveness of chemotherapy may therefore be useful indicators for differentiating lymph node metastasis of seminomas from primary tumors of other origin.

Schwannomas can usually be easily recognized under the light microscopy. They consist of two components: a highly ordered cellular component (Antoni A area) and a loose, myxoid component (Antoni B type)<sup>4)</sup>. Those arising in unusual locations may be confused with other benign and spindle-cell neoplasms, including malignant fibrous histiocytoma and smooth muscle tumors<sup>11)</sup>. Immunohistochemical exploration with S100- $\beta$  is useful for confirming the specific diagnosis<sup>12)</sup>, as was shown in the present case.

#### REFERENCES

- 1) Stout AP: The peripheral manifestations of the specific nerve sheath tumor (neurilemoma). *Am J Cancer* **24**: 751-796 1935
- 2) Das Gupta TK, Brasfield RD, Strong EW, et al.: Benign solitary schwannomas (neurilemmomas). *Cancer* **24**: 355-366, 1969
- 3) Harkin JC and Reed RJ: Solitary benign nerve sheath tumors. In: *Tumors of the peripheral nervous system. Atlas of tumor pathology*. Edited by Firminger HI. 2nd series, fascicle 3, pp. 29-51, Armed Forces Institute of Pathology, Washington DC, 1969
- 4) Enzinger FM and Weiss SW: Benign tumors of peripheral nerves. In: *Soft tissue tumors*. Edited by Harshberger SE. 2nd ed., pp. 719-780, Mosby, St. Louis, 1988
- 5) Scanlan DB: Primary retroperitoneal tumors. *J Urol* **81**: 740-745, 1959
- 6) Takashi M, Haimoto H, Murase T, et al.: An immunochemical and immunohistochemical study of S100 protein in renal cell carcinoma. *Cancer* **61**: 889-895, 1988
- 7) Miyagi T, Shimamura M, Rin S, et al.: Retroperitoneal schwannoma: a report of two cases and review of the literature. *Acta Urol Jpn* **32**: 207-214, 1986
- 8) Donnal JF, Baker ME, Mahony BS, et al.: Benign retroperitoneal schwannoma. *Urology* **31**: 332-334, 1988
- 9) Skinner DG: Surgical staging of testicular tumors. In: *Testis tumors*. Edited by Donohue JP. 1st ed., pp. 145-158, Williams & Wilkins, Baltimore, 1983
- 10) Donohue JP, Zachary JM and Maynard BR: Distribution of nodal metastasis in non-seminomatous testis cancer. *J Urol* **128**: 315-320, 1982
- 11) Steers WD, Hodge GB, Johnson DE, et al.: Benign retroperitoneal neurilemoma without von Recklinghausen's disease: a rare occurrence. *J Urol* **133**: 846-848, 1985
- 12) Takahashi K, Isobe T, Ohtsuki Y, et al.: Immunohistochemical study on the distribution of  $\alpha$  and  $\beta$  subunits of S-100 protein in human neoplasm and normal tissues. *Virchows Arch (Cell Pathol)* **45**: 385-396, 1984

(Received on April 19, 1990)  
(Accepted on May 7, 1990)

## 和文抄録

## セミノーマのリンパ節転移を疑わせた後腹膜神経鞘腫の1例

名古屋大学医学部泌尿器科学教室（主任：三宅弘治教授）

高士 宗久，坂田 孝雄，朱 遠源

佐橋 正文，下地 敏雄，三宅 弘治

セミノーマ患者にみられ，後腹膜リンパ節転移を疑わせた後腹膜神経鞘腫の1例を経験したので報告する。セミノーマに対して高位精巣摘除術を施行後，転移検索のために超音波検査とCTを行ったところ，後腹膜腫瘍が認められた。セミノーマの後腹膜転移と診断し化学療法を施行したが，化学療法後も腫瘍の縮

少が認められないため，後腹膜リンパ節郭清を施行した。病理組織学的検索により後腹膜神経鞘腫と診断した。精巣腫瘍患者にみられる後腹膜腫瘍についてはその局在部位と化学療法に対する反応性に注意する必要がある。

（泌尿紀要 37：255-258，1991）