



TITLE:

A case of spontaneous recanalization following renal infarction

AUTHOR(S):

Hibi, Hatsuki; Itoh, Kohichi; Mitsui, Kenji; Yamada,
Yoshiaki; Shimoji, Toshio

CITATION:

Hibi, Hatsuki ...[et al]. A case of spontaneous recanalization following renal infarction. 泌尿器科紀要 1993, 39(2): 159-162

ISSUE DATE:

1993-02

URL:

<http://hdl.handle.net/2433/117778>

RIGHT:

A CASE OF SPONTANEOUS RECANALIZATION FOLLOWING RENAL INFARCTION

Hatsuki Hibi and Kohichi Itoh

From the Department of Urology, Tosei General Hospital

Kenji Mitsui and Yoshiaki Yamada

From the Department of Urology, Aichi Medical University

Toshio Shimoji

From the Department of Urology, Nagoya University School of Medicine

A 30-year-old-male was admitted to our hospital with a tentative diagnosis of appendicitis. We found no signs of peritonitis, and therefore suspected urinary tract calculi.

Intravenous pyelography revealed his right kidney to be nonfunctional, while retrograde pyelography was normal. Angiography revealed right renal infarction. Renovascular hypertension was present, and treatment with captopril was prescribed. Two years later without medication he had normal blood pressure and plasma renin activity. Intravenous pyelography revealed a right kidney functioning well, and digital subtraction angiography (DSA) revealed spontaneous recanalization of his right renal artery.

(Acta Urol. Jpn. 39: 159-162, 1993)

Key words: Renal infarction, Spontaneous recanalization

INTRODUCTION

Although renal infarction is well known as a serious acute disease in the urological field, it is rarely found on routine examination. The present paper documents a spontaneous cure of renal infarction in a young male.

CASE REPORT

A 30-year-old-male presented with mild abdominal pain. His body temperature was 36.2 C, and his white blood cell (WBC) count was 10,700/mm³. He had no localized tenderness. No other blood values were abnormal, and conservative treatment was initiated with a tentative diagnosis of acute appendicitis. Two days later his WBC had decreased to 6,800/mm³, and he had no abdominal pain. Two days later he suffered another attack of abdominal pain and he was readmitted.

Blood and urine data were all within normal limits except WBC 10,500/mm³, LDH (lactic dehydrogenase) 286 IU/l and CRP (C-reactive protein) 16.3 mg/dl.

Abdominal findings again showed no per-

itonitic signs, and he was sent to our Department for suspicion of urinary calculi.

Renal echography gave a normal picture, but intravenous pyelography (IVP) disclosed his right kidney to be severely disturbed. No obstruction of the right ureter was noted upon retrograde pyelographic testing (RP). Renoscintigraphy showed very poor RI (radio isotope) uptake. We therefore began to suspect that his pain might have been caused by renal infarction, and initiated angiographic testing. This revealed his right main renal artery to be totally occluded, and that his collateral arteries were poorly enhanced. There were prominent dilatation of his superior mesenteric artery, irregularly curved aorta, and some irregularities in the internal wall of the aorta. All these findings suggested arteriosclerosis.

CLINICAL COURSE

Body temperature, WBC, and LDH were at their peak upon admission, and were brought to within normal limits one week later. His abdominal pain subsided with conservative treatment. However, his

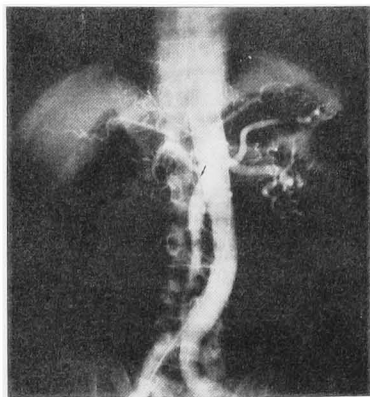

Fig. 1. Angiography revealed the absence of blood supply from the right renal artery (arrows).

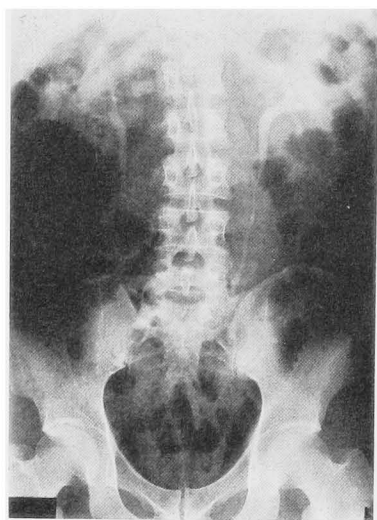

Fig. 2. IVP (two years later) revealed normal right pyelography except for mild atrophy.

blood pressure rose to 160~180 mmHg systolically, and his diastolic phase rose to 90~110 mmHg about 10 days after admission. His plasma renin activity (PRA) value (8.0 ng/ml/hr) lead us to a diagnosis of renovascular hypertension. We initially treated him with captopril 37.5 mg/d, and eventually increased the dose to 75 mg/d whereby his blood pressure could be controlled. The etiology of his renal infarction was unknown, although factors such as cardiac valve disorder, hyperlipidemia, and autoimmune disease could be ruled out.

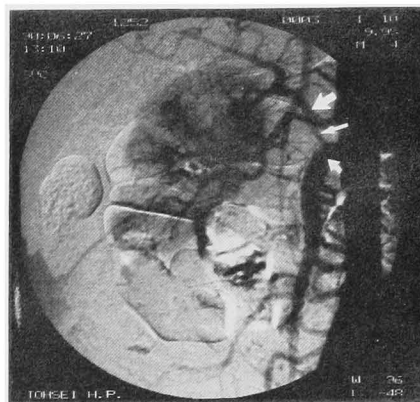

Fig. 3. DSA revealed recanalization of the right renal artery.

→: common hepatic artery
→: renal artery
→: superior mesenteric artery

He was discharged from our hospital, remained well and asymptomatic for a month. Thereafter he did not consult us. Two years later, he had normal blood pressure as well as PRA values (0.1 ng/ml/hr) without medication. IVP gave a normal right pyelogram except for mild atrophy and digital subtraction angiography (DSA) revealed recanalization of the right renal artery.

DISCUSSION

Causes of renal infarction include: cardiac disorders, post-abdominal aortic surgery, post-angiographic testing, autoimmune disease, and tumor invasion, segmental renal cortical infarction in adults during pregnancy, labor, acute inflammation, poisoning, trauma, and severe dehydration. Differential diagnosis from other acute abdominal problems is difficult, and although laboratory data may reveal leukocytosis, or high ESR (erythrocyte sedimentation rate), LDH, and GOT (glutamate oxaloacetate transaminase), values may be present in cases of renal infarction, our patient was an exception. His symptoms were mild as compared with cases presented in other reports with only slight elevation of WBC and LDH.

Renal echography, IVP, RP, computed tomography (CT), and angiography are all of assistance to make a definitive diag-

nosis of renal infarction. Takeshima et al.¹⁾ recommend employing DSA instead of arteriography as the latter may itself induce renal infarction.

While spontaneous recanalization of the renal artery has been described in the literature, Ouriel et al.²⁾ reported that functional recovery from a traumatic renal infarction could not be expected within the first 6 hours after its occurrence. When renal artery emboli are the result of arteriosclerosis or fibromuscular dysplasia, there is significantly richer collateral growth around the perirenal pelvis, periureter, and renal capsule and there have been several reports of improvement of stenosed renal arteries after treatment of hypertension or hyperlipidemia³⁻⁵⁾. This was related to spontaneous cures of renovascular hypertension, Takayasu's disease and fibromuscular dysplasia. Renal cortical infarction in infants resulting from upper bronchial infections or gastroenterocolitis has, like adult infarctions, also been known to occasionally improve spontaneously⁶⁾.

The reason for the occurrence of spontaneous recanalization may be the result of thrombolysis and/or a decrease in the size of the thrombosis. Takeshima et al.¹⁾ reported the only previous case of spontaneous recanalization in Japan. Renal infarction has been treated with the following modalities: 1) surgical thrombectomy, 2) systemic or local anti-coagulant therapy, and 3) angioplastic balloon catheterization. The efficacy of procedures 1) and 2) has been reported to be marginal at best, and conservative treatment was the avenue of choice of Manley et al.⁷⁾, who rejected surgical intervention. In our case, anticoagulant therapy was too late from its occurrence. Since the result of surgical intervention has not been good, he did not hope that. Therefore we chose conservative treatment. Sadoon et al.⁸⁾, on the other hand, related that 80% of cases of emboli caused renal failures could be helped by transluminal angioplasty.

Renal ischemia experiments revealed only minimal changes in the glomerular basement membrane (GBM) when the ischemia lasted for 3 hours⁹⁾, and that glomerular

function was completely restored when the collateral flow to the kidneys was abundant. Collateral circulation to the renal cortical vascular plexus flows from the lumbar, intercostal, inferior adrenal, gonadal and internal iliac arteries. The percolating branches of the renal cortex flow to the lateral portion of the renal cortex and anastomose with arched branches¹⁰⁾. Renal function in these cases can be maintained as a result of an abundant blood flow.

In conclusion, when kidney disease is not acute or complicated, conservative treatment and careful blood pressure control are the alternative of approaches.

SUMMARY

- (1) This report concerns a rare case of recanalization after renal infarction in a 30-year-old man.
- (2) Although he first showed renovascular hypertension, this healed spontaneously as a result of recanalization of his renal artery.
- (3) Renal functional recovery was complete with the exception of mild atrophy of the kidney.
- (4) This is the second such case report in the Japanese literature.

REFERENCES

- 1) Takeshima H, Ishikawa H and Koiso K: Spontaneously recovered renal infarction: A case report: *Nishinohon J Urol* 47: 1801-1805, 1985
- 2) Ouriel K, Andrus CH, Ricotta JJ, et al.: Acute renal artery occlusion: When is revascularization justified? *J Vasc Surg* 5: 348-355, 1987
- 3) Basta LL, Williams C, Kioschos M, et al.: Regression of atherosclerotic stenosing lesions of the renal arteries and spontaneous cure of systemic hypertension through control of hyperlipidemia. *Am J Med* 61: 420-423, 1976
- 4) Wiggelinkhuizen J, Cremin BJ and Cywes S: Spontaneous recanalization of artery stenosis in childhood Takayasu arteritis. *S Afr Med J* 19: 96-98, 1980
- 5) Siegler RL, Miller FJ, Mineau DE, et al.: Spontaneous reversal of hypertension caused by fibromuscular dysplasia. *J Pediatr* 100: 83-85, 1982

- 6) Nilsson S, Hesseljsjö R and Hedelin E: Segmental cortical renal infarction with spontaneous regression. *Scand J Urol Nephrol* 9: 80-84, 1975
- 7) Manley RJ and Belzer FO: Spontaneous reversal of renal failure by renal artery recanalization. *Arch Surg* 116: 107-109, 1981
- 8) Kadir S, Watson A and Burrow C: Percutaneous transcatheter recanalization in the management of acute renal failure due to sudden occlusion of the renal artery to a solitary kidney. *Am J Nephrol* 7: 445-449, 1987
- 9) Satoh S: Sequential ultrastructural changes of glomeruli during and after renal ischemia: *J Iwate Med Assoc* 38: 613-626, 1986
- 10) Hann L and Pfister RC: Renal subcapsular rim sign: New etiologies and pathogenesis. *AJR* 138: 51-54, 1982

(Received on July 2, 1992)
(Accepted on October 27, 1992)

和文抄録

自然再開通した腎梗塞の1例

公立陶生病院泌尿器科 (部長: 伊藤浩一)

日比 初紀*, 伊藤 浩一

愛知医科大学泌尿器科学教室 (主任: 瀬川昭夫教授)

三井 健司, 山田 芳彰

名古屋大学医学部泌尿器科学教室 (主任: 三宅弘治教授)

下 地 敏 雄

30歳男性, 右下腹部痛にて受診, 急性虫垂炎の疑いにて当院外科に入院した。腹部所見は軽度で保存的に軽快し3日後退院した。しかし2日後再び右下腹部痛のため再入院した。尿潜血をまったく認めないが尿路結石との鑑別のため泌尿器科依頼となった。

IVPにて右無機能腎を認めたため, RPを施行したが通過障害は認めなかった。そこで腎梗塞を疑い血管撮影を施行した。右腎動脈は根部より完全閉塞し

ずかに側副血行を認めるのみであった。また発症後10日目頃より血圧上昇傾向となり, 血清レニン活性(PRA)は8.0 ng/ml/hrと高値であり, 腎血管性高血圧症としてカプトプリルを投与した。しかしその後は外来通院せず, 約2年後何ら訴えなく受診したところ, 高血圧はなく, IVPで右腎盂像は描出された。PRAも0.1 ng/ml/hrと低下しており, DSAにて右腎動脈の再開通を確認した。

* 現: 名古屋大学医学部泌尿器科学教室