



TITLE:

# Utility of FDG PET/CT in IgG4-related systemic disease.

AUTHOR(S):

Nakatani, K; Nakamoto, Y; Togashi, K

---

CITATION:

Nakatani, K ...[et al]. Utility of FDG PET/CT in IgG4-related systemic disease.. Clinical radiology 2012, 67(4): 297-305

ISSUE DATE:

2012-04

URL:

<http://hdl.handle.net/2433/154860>

RIGHT:

© 2011 The Royal College of Radiologists. Published by Elsevier Ltd.; This is not the published version. Please cite only the published version.; この論文は出版社版ではありません。引用の際には出版社版をご確認ご利用ください。

# Utility of FDG PET/CT in IgG4-related systemic disease

Koya Nakatani, Yuji Nakamoto, Kaori Togashi

Department of Diagnostic Imaging and Nuclear Medicine, Kyoto University Graduate  
School of Medicine, 54 Shogoin-kawahara-cho, Sakyo-ku, Kyoto 606-8507, Japan

Corresponding author:

Koya Nakatani

Department of Diagnostic Imaging and Nuclear Medicine

Kyoto University Graduate School of Medicine.

54 Shogoin-kawahara-cho, Sakyo-ku, Kyoto 606-8507, Japan

Phone: +81-75-751-3419

Fax: +81-75-771-9709

E-mail: [koyakn@kuhp.kyoto-u.ac.jp](mailto:koyakn@kuhp.kyoto-u.ac.jp)

No financial disclosure. No conflict of interest.

1 **ABSTRACT**

2 IgG4-related systemic disease (IgG4-RSD) is an emerging clinical entity about which much  
3 remains to be elucidated, in terms of its aetiology, pathogenesis, diagnosis, treatment and  
4 outcome. Autoimmune pancreatitis (AIP) and Mikulicz Disease (MD) are the two major,  
5 well-studied constituents of IgG4-RSD. AIP and MD have common characteristics of  
6 forming tumour-mimicking lesions that consist of lymphoplasmacytic infiltrates and  
7 fibrosclerosis with numerous Immunoglobulin G4 (IgG4)-positive plasma cells, as well as  
8 various multi-organ manifestations of IgG4-RSD.

9 Fluorine-18 fluorodeoxyglucose positron emission tomography / computed tomography  
10 (FDG PET/CT) enables acquisition of whole-body images and provides functional  
11 information about disease activity, as such it has a valuable role in staging extent of disease,  
12 guiding biopsy and monitoring response to treatment. However, FDG PET/CT is likely to  
13 be only one component of the management strategy, and clinical, laboratory, imaging and  
14 histological findings are crucial in the overall diagnosis of the condition. At present FDG  
15 PET/CT does not have a well-established role in the assessment of patients with IgG4-RSD  
16 and future prospective studies are required to more accurately define the cost-effectiveness  
17 and clinical impact in this patient group.

18

19 **Keywords**

20 IgG4, autoimmune pancreatitis, Mikulicz disease, PET/CT, FDG

21

## 1 *Introduction*

2     Immunoglobulin G4 (IgG4)-related systemic disease (IgG4-RSD) is a new systemic  
3     entity characterized by mass-forming lesions in various organs that consist of  
4     lymphoplasmacytic infiltrates and fibrosclerosis with numerous IgG4-positive plasma cells  
5     [1-3]. For example, the pancreatic manifestation of IgG4-RSD is known as autoimmune  
6     pancreatitis (AIP), and salivary gland manifestations include Mikulicz disease (MD) and  
7     Küttner tumour [1, 4, 5]. One of the most important peculiarities of IgG4-RSD is that  
8     involved lesions often mimic malignancies but respond well to steroid therapy [6]. The  
9     epidemiologic information about IgG4-RSD is currently sparse, because it is still an  
10    emerging clinical entity and a large number of patients probably remain under-diagnosed  
11    [3]. As for AIP, a national-wide survey in Japan in 2002 reported that the prevalence was  
12    estimated to be 0.82 per 100,000, predominantly seen in men over the age of 45 years  
13    (male : female ratio was 2.85 : 1 in their study population) [7].

14    Fluorine-18 fluorodeoxyglucose positron emission tomography / computed tomography  
15    (FDG PET/CT) is one of the imaging techniques commonly used in the field of clinical  
16    oncology [8, 9]. Patients with IgG4-RSD have usually undergone FDG PET/CT imaging to  
17    differentiate benign from malignant findings [10-12]. However, this technique is  
18    increasingly recognized as useful for diagnosis, characterization, and monitoring of



1 response to therapy in patients with inflammatory disorders [13]. This article will provide  
2 an overview of IgG4-RSD and the potential role of FDG PET/CT will be illustrated.

3

#### 4 *An overview of IgG4-RSD*

##### 5 *Autoimmune pancreatitis and IgG4*

6 AIP is a unique form of pancreatitis predominantly incident in elderly males in which  
7 autoimmune mechanisms are thought to be involved in the pathogenesis [14-16]. AIP is  
8 one of the major, well-studied constituents of IgG4-RSD. There exist well developed  
9 consensus criteria for the diagnosis of AIP: Asian diagnostic criteria from the Japan-Korea  
10 Symposium on AIP and HISTOR criteria from Mayo Clinic [16, 17]. The symptoms in  
11 patients with AIP are generally nonspecific. Abdominal pain is usually mild or almost none,  
12 though patients occasionally experience acute pancreatitis. The symptoms are rather  
13 mimicking those in patients with pancreatic cancer; patients often experience obstructive  
14 jaundice and sometimes with back pain and weight loss. Patients with AIP often have  
15 diabetes mellitus. They sometimes experience symptoms from accompanying extra-  
16 pancreatic lesions [17, 18].

17 AIP is morphologically characterized by irregular narrowing of the main pancreatic duct  
18 and diffuse or segmental enlargement of the pancreas [19, 20]. One of the most

1 characteristic imaging features of AIP is a “sausage-like” enlargement of pancreas with  
2 “capsule-like” rim, which reflects intense fibrosis around peripancreatic tissue (**Fig. 1**).  
3 Dynamic contrast enhanced CT and magnetic resonance imaging (MRI) are outstanding  
4 imaging techniques for representing these specific features. Ultrasound sonography (US) is  
5 also effective and convenient technique for revealing “sausage-like” pancreas [18]. Main  
6 pancreatic duct in the mass is usually narrow. If the duct is found as penetrating through the  
7 mass, which is known as “duct-penetrating sign”, it is considered to be helpful finding for  
8 differentiating AIP from pancreatic cancer. Although pancreatography is a gold standard  
9 for the accurate evaluation of pancreatic ducts, magnetic resonance  
10 cholangiopancreatography (MRCP) and US may also support identifying this sign [18].  
11 However, AIP sometimes exhibits rather atypical imaging features which make the imaging  
12 diagnosis difficult; some patients have only focal pancreatic mass, some patients have  
13 irregular and slightly dilated pancreatic duct, and some patients have calcification in the  
14 pancreas [18].

15 Patients with AIP often have elevation of serum gamma-globulin, IgG, and IgG4 levels,  
16 along with the presence of some autoantibodies. Among these, IgG4 is the best marker for  
17 differentiating between AIP and pancreatic cancer [21].

18 The current concept of AIP, including associated extrapancreatic lesions, suggests that it  
19 may be a systemic disease, related to IgG4 [1]. However, IgG4 is not entirely specific;

some patients with pancreatic cancer have elevated serum IgG4 [22]. Histopathological findings of AIP are characterized by dense lymphoplasmacytic infiltration with fibrosis and obliterative phlebitis, or lymphoplasmacytic sclerosing pancreatitis (LPSP) [23, 24]. Immunostaining of LPSP lesions show a number of IgG4-positive plasma cells. On the other hand, idiopathic duct-centric chronic pancreatitis (IDCP), showing infiltration of neutrophils into the epithelium of the main pancreatic duct, has been proposed as another type of AIP [23, 25]. However, as it does not usually show marked IgG4-positive plasma cells infiltration, IDCP cannot be included in AIP as an IgG4-related disease [26, 27].

#### *Mikulicz disease and Küttner tumour as IgG4-related diseases*

MD is a persistent symmetrical swelling of the lacrimal and salivary glands with non-neoplastic and non-infectious origins (**Fig. 2**). It usually manifests as painless glandular swellings. Patients with MD often do not have keratoconjunctivitis sicca and salivary function [28]. Interestingly, unlike AIP, MD is reported to be predominantly seen in middle-aged or elderly women [28]. Imaging techniques such as CT, MRI, gallium-67 scintigraphy, and US are often performed for the evaluation of disease distribution. US findings of bilateral nodal change in submandibular glands are considered as one of the characteristic findings in MD [29].

1     Formerly, MD was regarded as one manifestation of Sjögren syndrome (SS) [30]. Recently,  
2     several differences were reported: while patients with MD have enlarged lacrimal and  
3     salivary glands, they show rather mild xerostomia and xerophthalmia; raised serum IgG4  
4     levels and dense IgG4-positive plasma cell infiltration are common in MD, while not in SS;  
5     lymphocytic follicle formation is often observed but lymphocytic infiltration in the ducts  
6     (lymphoepithelial lesion) is rarely seen; coexisting disorders such as AIP are often seen;  
7     and much better response to steroid therapy is achieved. Therefore, MD, as an IgG4-related  
8     disease, would be distinct from SS [4, 31-33].

9     Chronic sclerosing sialadenitis (Küttner tumour) is a fibroinflammatory disease of the  
10    salivary glands affecting unilateral or bilateral submandibular glands. It also shows  
11    abundant IgG4-positive plasmacytes [5]. Although there remains some discussion about the  
12    similarity of the disease with MD, both seem to belong to IgG4-related disease [34, 35].

13

14    *Various multi-organ manifestations with plasmacytic infiltration: IgG4-RSD as an*  
15    *integrated entity*

16    In various extra-pancreatic organs of AIP patients, dense infiltration of IgG4-positive  
17    plasma cells is often observed as well as CD4- or CD-8 positive T lymphocytes and fibrosis,  
18    representative of which is obliterative phlebitis, e.g. sclerosing cholangitis (most often seen  
19    in lower bile duct), sclerosing cholecystitis, sclerosing sialadenitis, renal involvement and

1 retroperitoneal fibrosis [1, 2, 36-39]. Moreover, in AIP patients, IgG4-positive plasma cell  
2 infiltration can be seen in almost all organs including stomach, duodenum, colon, liver, and  
3 bone marrow [40]. Also, identified in patients with MD are a variety of extra-gland lesions  
4 such as AIP, tubulointerstitial nephritis, and retroperitoneal fibrosis [33]. These lesions  
5 have similar histological and immunohistochemical structures, though there remains some  
6 discussion about their differences, such as the extent of fibrosis, the frequency of  
7 obliterative phlebitis, and the frequency of lymphoid follicle formation [1, 33, 41, 42].  
8 Concomitant lymphadenopathy is also common, which occasionally manifests as systemic  
9 lymphadenopathy with polyclonal hyperimmunoglobulinemia, and especially the elevation  
10 of IgG and IgE, and positivity of various autoantibodies. Currently, there are five  
11 histological subtypes to be considered in IgG4-related lymphadenopathy: Castleman's  
12 disease-like morphology, reactive follicular hyperplasia, interfollicular plasmacytosis and  
13 immunoblastosis, progressive transformation of germinal centre-like, and inflammatory  
14 pseudotumour-like morphology [43]. In addition, a variety of other systemic manifestations  
15 have been reported as IgG4-related disease (**Table 1**): e.g. pachymeningitis, hypophysitis,  
16 pulmonary inflammatory pseudotumour and interstitial pneumonia, hepatic lesion, breast  
17 lesion, prostatitis, inflammatory aortic aneurysm and cutaneous lesions (although it should  
18 be noted that no more than a part of each disorder has been reported to have a relationship  
19 with IgG4) [44-52]. Therefore, an integrated clinicopathological entity, IgG4-RSD,  
20 characterized by extensive IgG4-positive plasma cell and T-lymphocyte infiltration in

systemic organs, has been advocated [1, 2, 53]. The importance of the recognition of this entity lies in its remarkable response to steroid therapy. However, it should be stressed that the occurrence of numerous IgG4-positive plasma cells is not specific to this disease [43].

### *The role of FDG PET/CT*

#### *Evaluation of disease distribution to support the diagnosis of IgG4-RSD*

As previously mentioned, various manifestations of IgG4-RSD have been reported. Among these, several lesions have characteristic patterns: AIP as diffuse or multi-focal pancreatic swelling (**Fig. 3**); MD as symmetric swelling of lacrimal and submandibular glands; and retroperitoneal fibrosis as periaortic or periureteral / peripelvic renal mass lesions [1, 11, 33, 39]. The individual lesions are not pathognomonic for IgG4-RSD, but combinations of these suggest the possibility of the disease.

Whole-body FDG PET/CT provides excellent information about the distribution of disease.

It would be a useful tool for detecting systemic involvement in patients with IgG4-RSD.

Nakajo et al. reported that PET scans revealed intense FDG uptake by AIP in all six patients and that abnormal FDG uptake by extrapancreatic lesions were observed in five of the six patients [12]. Although it is hard to differentiate malignancy from inflammatory lesions even if using dual-time-point imaging, the understanding of disease distribution

obtained by using PET/CT may provide important information for distinguishing AIP from pancreatic cancer. Ozaki et al. studied 15 patients with AIP and 26 patients with pancreatic cancer and stated that the maximum standardized uptake value (SUV) did not differ significantly in either the early or delayed phase between AIP (the median max SUV was 4.6 in the early phase and 5.4 in the delayed phase) and pancreatic cancer (the median max SUV was 5.3 in the early phase and 6.5 in the delayed phase) [11]. However, they stated that multiple foci in the pancreas were significantly more often observed in AIP (8 of 15 cases) than in pancreatic cancer (1 of 19 cases). Also, hilar lymphadenopathy was significantly more frequent in patients with AIP (9 of 15 cases) than in patients with pancreatic cancer (3 of 26 cases). Concomitant FDG uptake in the lacrimal gland, salivary gland, biliary duct, retroperitoneal space, and prostate were seen only in patients with AIP in their study [11]. Therefore, it seems that concomitant FDG uptake in these organs may support the diagnosis of AIP (**Fig. 4**). The predominance of FDG PET/CT about the diagnostic accuracy compared with CT or MRI has yet to be investigated. Gallium-67 scintigraphy and single-photon emission tomography (SPECT) / CT are also feasible imaging techniques for the evaluation of disease distribution in patients with IgG4-RSD [54, 55], though PET/CT has an advantage in spatial resolution and signal-to-noise ratio.

*Guiding minimally invasive tissue diagnosis to support the diagnosis of IgG4-RSD*

1 Intensity of FDG uptake cannot always distinguish between malignant and benign  
2 disorders; however, it generally reflects glucose metabolism and thereby disease activity.  
3 Therefore, FDG PET/CT can be a helpful adjunct for detecting an adequate biopsy site.  
4 Moreover, minimally invasive biopsy can be accomplished. For instance, the identification  
5 of an evident submandibular lesion can avoid the need for the biopsy of periaortic fibrosis  
6 (**Fig. 5**).

7

#### 8 *Pointing out specific condition for which steroid therapy is indicated*

9 Steroid therapy is indicated for symptomatic IgG4-RSD, that is, AIP with obstructive  
10 jaundice or abdominal pain, MD with xerophthalmia and xerostomia, and other associated  
11 symptomatic lesions such as retroperitoneal fibrosis, interstitial pneumonia and  
12 tubulointerstitial nephritis [56, 57]. Various organ manifestations can result in critical  
13 conditions. In such cases, providing an adequate diagnosis of IgG4-RSD is made, the  
14 immediate introduction of steroids leads to better convalescence and outcome. For example,  
15 IgG4-related tubulointerstitial nephritis causes acute renal failure that prohibits the use of  
16 IV contrast agents. If FDG PET/CT is used to make the diagnosis, steroid therapy can bring  
17 about a quick recovery of renal function (**Fig. 6**) [58]. Actually, IgG4-RSD is often  
18 concurrent with asthma, which causes difficulty in the use IV contrast media [33]. FDG  
19 PET/CT can be safely employed for the imaging of such patients. However, IgG4-RSD,



and especially AIP, is also frequently concurrent with diabetes mellitus [1], which should be taken into account when using FDG PET/CT. For patients with diabetes, specific preparations before examinations are required for controlling plasma glucose and serum insulin levels that considerably affect biological distribution of FDG [59], such as extensive skeletal muscle accumulation.

#### *Monitoring response to therapy*

After 2–4 weeks at the initial steroid dose (0.6mg/kg/day oral prednisolone as recommended by Japanese AIP guidelines), the dose should be reduced (by 5mg) every week based on changes in the clinical manifestations, biochemical blood tests (such as liver enzymes and serum IgG or IgG4 levels), and repeated imaging findings. After dose is reduced over a period of 2–3 months, a maintenance dose (2.5-5mg/day) is recommended to prevent relapse [56]. After stopping medication, patients should undergo follow up for occurrence of relapse. Maintenance steroid therapy should be planned within at least 3 years, in cases with radiological and serological improvement [56]. Patients should not interrupt their medication immediately even though they have become asymptomatic. Long term outcome of patients with IgG4-RSD has yet to be well-analyzed. Relapse of IgG4-RSD, exocrine or endocrine dysfunction, steroid induced glucose intolerance, and possible associated malignancy are supposed to have an influence upon the patients' outcome [56].

1 Imaging procedures for the use of monitoring therapy response are still challenging. FDG  
2 PET/CT may have a potential for an effective imaging technique for monitoring steroid  
3 response in IgG4-RSD patients (**Fig. 7**). The advantage of PET is that SUV is available as a  
4 semi-quantitative score to evaluate the activity of inflammatory disease. Matsubayashi et al.  
5 reported that in 11 patients with AIP who underwent FDG PET before and after steroid  
6 therapy FDG accumulation was diminished in almost all systemic lesions, with the mean of  
7 maximum SUV in the pancreatic lesion from 5.12 to 2.69, accompanied by the decrease of  
8 serum IgG and IgG4 levels [60]. However, it should be kept in mind that hyperglycemia  
9 due to diabetes mellitus, which is often accompanied with AIP patients, can influence SUV,  
10 usually with underestimation [61]. Performing PET/CT whilst on steroids could over-  
11 estimate the response. There have been no prospective studies that compare the  
12 predominance of FDG PET/CT to other imaging techniques or assessing symptomatic  
13 response. It should also be noted that currently there is no consensus about the duration of  
14 steroid therapy [56]. Therefore, currently there is still no consensus for the use of FDG  
15 PET/CT for steroid therapeutic strategy, though several reports have mentioned its potential  
16 value. The optimal timing of PET/CT after steroid therapy remains unclear. As a matter of  
17 course, there is currently no consensus that maintenance therapy is stopped by the  
18 disappearance of FDG uptake.

Another advantage of FDG PET/CT is that it may have the ability of identifying disease relapse earlier than other imaging techniques. The relapse rate of AIP is reported to be 10% to 53% [56]. In patients with a relapse of IgG4-RSD, elevated serum IgG4 or IgG, elevated soluble IL-2 receptor or immune complex, complement consumption are often observed. Impaired exocrine function or other organ dysfunction is also a sign of disease relapse. Currently, CT, MRI, and US are often examined in patients with the signs of relapse, where the evidence of relapse is shown as morphological enlargement. However, one of the important characteristic of IgG4-RSD is that relapse can occur in different organs from the primary lesion site [56], some of which these conventional imaging techniques may be difficult to identify. FDG PET/CT, as a whole body imaging technique, may be the optimal technique for detecting such an unexpected activated disease relapse at a glance. On the other hand, it should be noted that there exists no consensus about the optimal timing or frequency of PET/CT examinations for surveillance for relapse of IgG4-RSD.

#### *Outstanding issues related to differential diagnosis*

The differential diagnosis of IgG4-RSD from other autoimmune diseases or lymphoproliferative disorders (e.g. multicentric Castleman's disease or idiopathic plasmacytic lymphadenopathy) is important [33, 43]. The most important problem is the differential diagnosis from malignant lymphoma, both radiologically and histologically.

1 IgG4-related lymphadenopathy with atypical lymphoplasmacytic and immunoblastic  
2 proliferation type shows histological characters often confused with malignant lymphoma,  
3 especially angioimmunoblastic T-cell lymphoma, which typically presents with polyclonal  
4 hypergammaglobulinemia [62, 63].

5 Moreover, there are reports about “IgG4-related MALT lymphoma” or “IgG4-producing  
6 lymphoma” in ocular adnexal regions [43]. MALT lymphoma often arises from the lesion  
7 with a background of chronic inflammation, often autoimmune disorders that result in  
8 accumulation of extranodal lymphoid tissue. Some authors advocate that patients with  
9 ocular adnexal IgG4-related disease might be at an increased risk of developing MALT  
10 lymphoma. However, it should be also noted that IgG4-related MALT lymphoma is rarely  
11 reported in the other organs [43].

12 The development of lymphoma during the follow-up of IgG4-RSD is occasionally  
13 experienced (**Fig. 8**). Takahasahi et al. studied 111 patients with IgG4-RSD and during  
14 their 331 patient-years of observation 3 patients developed non-Hodgkin lymphoma 3- 5  
15 years after the diagnosis of IgG4-RSD [64]. However, further studies are needed to  
16 elucidate the hypothesis that patients with IgG4-RSD are at an increased risk of developing  
17 lymphoma.

18

19 *Future prospects*

1 In this article, we have discussed how to make use of FDG PET/CT for the clinical  
2 evaluation of IgG4-RSD. However, IgG4-RSD is not a definitively established disease  
3 entity. Several synonyms such as “IgG4-related sclerosing disease” or “IgG4-positive  
4 multiorgan lymphoproliferative syndrome” are used [1, 33]. It remains controversial  
5 whether these are entirely the same concept. It should be emphasized that no specific  
6 diagnostic criteria currently exist for IgG4-RSD. Moreover, most studies have  
7 retrospectively investigated mainly symptomatic lesions, so these may not have been fully  
8 objective. For instance, patients with MD are rarely examined by abdominal scanning and  
9 those with AIP often are not examined using head and neck scanning. Pathogenesis and  
10 pathophysiology of IgG4-RSD are still unsolved. Several authors suggested that regulatory  
11 T cells (Tregs) seem to play an important role in progression as well as in induction of the  
12 disease and that IgG4 or IgG4-immune complexes are unlikely to be pathogenetic factors  
13 but may be anti-inflammatory factors [65-67]. Therefore, the role of serum IgG4 in the  
14 diagnosis of IgG4-RSD is currently controversial, whereas the sensitivity and specificity of  
15 raised serum IgG4 in the diagnosis of AIP were reported to be 80% and 98% respectively,  
16 the highest diagnostic value among all serological diagnostic methods [18]. Hence, full  
17 details about IgG4-RSD remain unclear.

18 Although FDG PET/CT is only one component in the diagnostic pathway of this  
19 challenging condition, the advantage of PET/CT is that it can provide whole-body images

1 and (semi-) quantitative scores that benefit objective information. Though there is to date a  
2 paucity of data on the use of FDG PET/CT in this patient group, FDG PET/CT might have  
3 a potential to help uncover more detail radiological aspects of IgG4-RSD. Besides, the  
4 impact of FDG PET/CT on patient management and its cost-effectiveness are unclear.  
5 Patient exposure to radiation must be optimized. The relatively high radiation dose hinders  
6 the use of FDG PET/CT from repeated assessments of non-malignant disease [68].  
7 Therefore, well designed prospective studies would be required to more accurately define  
8 the optimal use of FDG PET/CT.

9 Besides FDG, new PET tracer for more specific mechanism of uptake in the immune  
10 activation is expected in the future. Fluorine-18 fluoroarabinofuranosyl cytosine (FAC), a  
11 novel PET probe for the deoxyribonucleotide salvage pathway, is reported to enable  
12 visualization of lymphoid organs and to be sensitive to localized immune reaction in a  
13 mouse model of antitumour immunity [69]. The use of FAC PET may have a potential to  
14 offer new insights in the evaluation of autoimmune disorders [13], though it would be  
15 difficult to allow confident distinction between inflammation and malignancy.

16

## 17 ***Conclusions***

18 In this article, an overview of IgG4-RSD has been presented and the potential roles of FDG  
19 PET/CT have been illustrated. It can be useful for diagnosis, recognition of activated

1 lesions, monitoring of therapy response and detecting relapse. There remain several  
2 unresolved problems, among which the most serious is the differential diagnosis from  
3 malignant lymphoma. Since it is not yet a definitively established disease entity, we  
4 propose using FDG PET/CT for promoting more detailed prospective clinical studies about  
5 IgG4-RSD.

6

## 1 *References*

- 2       1   Kamisawa T, Okamoto A. Autoimmune pancreatitis: proposal of IgG4-related  
3       sclerosing disease. *J Gastroenterol* 2006;41:613-625.
- 4       2   Pannala R, Chari ST. Autoimmune pancreatitis. *Curr Opin Gastroenterol*  
5       2008;24:591-596.
- 6       3   Khosroshahi A, Stone JH. A clinical overview of IgG4-related systemic disease.  
7       *Curr Opin Rheumatol* 2011;23:57-66.
- 8       4   Yamamoto M, Takahashi H, Ohara M et al. A new conceptualization for Mikulicz's  
9       disease as an IgG4-related plasmacytic disease. *Mod Rheumatol* 2006;16:335-340.
- 10      5   Kitagawa S, Zen Y, Harada K et al. Abundant IgG4-positive plasma cell infiltration  
11      characterizes chronic sclerosing sialadenitis (Küttner's tumor). *Am J Surg Pathol*  
12      2005;29:783-791.
- 13      6   Hirano K, Tada M, Isayama H et al. Long-term prognosis of autoimmune  
14      pancreatitis with and without corticosteroid treatment. *Gut* 2007;56:1719-1724.
- 15      7   Nishimori I, Tamakoshi A, Otsuki M. Prevalence of autoimmune pancreatitis in  
16      Japan from a nationwide survey in 2002. *J Gastroenterol* 2007;42 (Suppl.):6-8.
- 17      8   Czernin J, Benz MR, Allen-Auerbach MS. PET/CT imaging: The incremental value  
18      of assessing the glucose metabolic phenotype and the structure of cancers in a single  
19      examination. *Eur J Radiol* 2010;73:470-480.
- 20      9   Patel CN, Goldstone AR, Chowdhury FU, Scarsbrook AF. FDG PET/CT in  
21      oncology: "raising the bar". *Clin Radiol* 2010;65:522-535.



- 1        10 Nakamoto Y, Saga T, Ishimori T et al. FDG-PET of autoimmune-related
- 2            pancreatitis: preliminary results. *Eur J Nucl Med* 2000;27:1835-1838.
- 3        11 Ozaki Y, Oguchi K, Hamano H et al. Differentiation of autoimmune pancreatitis
- 4            from suspected pancreatic cancer by fluorine-18 fluorodeoxyglucose positron
- 5            emission tomography. *J Gastroenterol* 2008;43:144-151.
- 6        12 Nakajo M, Jinnouchi S, Fukukura Y, Tanabe H, Tateno R, Nakajo M. The efficacy
- 7            of whole-body FDG-PET or PET/CT for autoimmune pancreatitis and associated
- 8            extrapancreatic autoimmune lesions. *Eur J Nucl Med Mol Imaging* 2007;34:2088-
- 9            2095.
- 10       13 Basu S, Zhuang H, Torigian DA, Rosenbaum J, Chen W, Alavi A. Functional
- 11           imaging of inflammatory diseases using nuclear medicine techniques. *Semin Nucl*
- 12           *Med* 2009;39:124-145.
- 13       14 Sarles H, Sarles JC, Muratore R, Guilen C. Chronic inflammatory sclerosis of the
- 14           pancreas--an autonomous pancreatic disease? *Am J Dig Dis* 1961;6:688-698.
- 15       15 Yoshida K, Toki F, Takeuchi T, Watanabe S, Shiratori K, Hayashi N. Chronic
- 16           pancreatitis caused by an autoimmune abnormality. Proposal of the concept of
- 17           autoimmune pancreatitis. *Dig Dis Sci* 1995;40:1561-1568.
- 18       16 Otsuki M, Chung JB, Okazaki K et al. Asian diagnostic criteria for autoimmune
- 19           pancreatitis: consensus of the Japan-Korea Symposium on Autoimmune Pancreatitis.
- 20           *J Gastroenterol* 2008;43:403-408.

- 1        17 Chari ST. Diagnosis of autoimmune pancreatitis using its five cardinal features:  
2            introducing the Mayo Clinic's HISORt criteria. *J Gastroenterol* 2007;42 (Suppl.):39-  
3            41.
- 4        18 Okazaki K, Kawa S, Kamisawa T et al. Japanese consensus guidelines for  
5            management of autoimmune pancreatitis: I. Concept and diagnosis of autoimmune  
6            pancreatitis. *J Gastroenterol* 2010;45:249-265.
- 7        19 Irie H, Honda H, Baba S et al. Autoimmune pancreatitis: CT and MR characteristics.  
8            *AJR Am J Roentgenol* 1998;170:1323-1327.
- 9        20 Nakazawa T, Ohara H, Sano H et al. Difficulty in diagnosing autoimmune  
10           pancreatitis by imaging findings. *Gastrointest Endosc* 2007;65:99-108.
- 11       21 Hamano H, Kawa S, Horiuchi A et al. High serum IgG4 concentrations in patients  
12           with sclerosing pancreatitis. *N Engl J Med* 2001;344:732-738.
- 13       22 Raina A, Krasinskas AM, Greer JB et al. Serum immunoglobulin G fraction 4 levels  
14           in pancreatic cancer: elevations not associated with autoimmune pancreatitis. *Arch*  
15           *Pathol Lab Med* 2008;132:48-53.
- 16       23 Kawaguchi K, Koike M, Tsuruta K, Okamoto A, Tabata I, Fujita N.  
17           Lymphoplasmacytic sclerosing pancreatitis with cholangitis: a variant of primary  
18           sclerosing cholangitis extensively involving pancreas. *Hum Pathol* 1991;22:387-395.
- 19       24 Notohara K, Burgart LJ, Yadav D, Chari S, Smyrk TC. Idiopathic chronic  
20           pancreatitis with periductal lymphoplasmacytic infiltration: clinicopathologic  
21           features of 35 cases. *Am J Surg Pathol* 2003;27:1119-1127.

- 1        25 Klöppel G, Detlefsen S, Chari ST, Longnecker DS, Zamboni G. Autoimmune
- 2            pancreatitis: the clinicopathological characteristics of the subtype with granulocytic
- 3            epithelial lesions. *J Gastroenterol* 2010;45:787-793.
- 4        26 Zhang L, Notohara K, Levy MJ, Chari ST, Smyrk TC. IgG4-positive plasma cell
- 5            infiltration in the diagnosis of autoimmune pancreatitis. *Mod Pathol* 2007;20:23-28.
- 6        27 Chari ST, Kloepfel G, Zhang L, Notohara K, Lerch MM, Shimosegawa T;
- 7            Autoimmune Pancreatitis International Cooperative Study Group (APICS).
- 8            Histopathologic and clinical subtypes of autoimmune pancreatitis: the Honolulu
- 9            consensus document. *Pancreas* 2010;39:549-554.
- 10       28 Yamamoto M, Takahashi H, Sugai S, Imai K. Clinical and pathological
- 11           characteristics of Mikulicz's disease (IgG4-related plasmacytic exocrinopathy).
- 12           *Autoimmun Rev* 2005;4:195-200.
- 13       29 Shimizu M, Moriyama M, Okamura K et al. Sonographic diagnosis for Mikulicz
- 14           disease. *Oral Surg Oral Med Oral Pathol Oral Radiol Endod* 2009;108:105-113.
- 15       30 Morgan WS, Castleman B. A clinicopathologic study of 'Mikulicz's disease'. *Am J*
- 16           *Pathol* 1953;29:471-503.
- 17       31 Tsubota K, Fujita H, Tsuzaka K, Takeuchi T. Mikulicz's disease and Sjögren's
- 18           syndrome. *Invest Ophthalmol Vis Sci* 2000;41:1666-1673.
- 19       32 Yamamoto M, Ohara M, Suzuki C et al. Elevated IgG4 concentrations in serum of
- 20           patients with Mikulicz's disease. *Scand J Rheumatol* 2004;33:432-433.

- 1 33 Masaki Y, Dong L, Kurose N et al. Proposal for a new clinical entity, IgG4-positive  
2 multiorgan lymphoproliferative syndrome: analysis of 64 cases of IgG4-related  
3 disorders. *Ann Rheum Dis* 2009;68:1310-1315.
- 4 34 Geyer JT, Ferry JA, Harris NL et al. Chronic sclerosing sialadenitis (Küttner tumor)  
5 is an IgG4-associated disease. *Am J Surg Pathol* 2010;34:202-210.
- 6 35 Takano K, Yamamoto M, Takahashi H, Shinomura Y, Imai K, Himi T.  
7 Clinicopathologic similarities between Mikulicz disease and Küttner tumor. *Am J*  
8 *Otolaryngol* 2010;31:429-434.
- 9 36 Zen Y, Harada K, Sasaki M et al. IgG4-related sclerosing cholangitis with and  
10 without hepatic inflammatory pseudotumor, and sclerosing pancreatitis-associated  
11 sclerosing cholangitis: do they belong to a spectrum of sclerosing pancreatitis? *Am*  
12 *J Surg Pathol* 2004;28:1193-1203.
- 13 37 Kubota K, Wada T, Kato S et al. Highly active state of autoimmune pancreatitis  
14 with mikulicz disease. *Pancreas* 2010;39:e6-10.
- 15 38 Takahashi N, Kawashima A, Fletcher JG, Chari ST. Renal involvement in patients  
16 with autoimmune pancreatitis: CT and MR imaging findings. *Radiology*  
17 2007;242:791-801.
- 18 39 Zen Y, Onodera M, Inoue D et al. Retroperitoneal fibrosis: a clinicopathologic  
19 study with respect to immunoglobulin G4. *Am J Surg Pathol* 2009;33:1833-1839.
- 20 40 Deheragoda MG, Church NI, Rodriguez-Justo M et al. The use of immunoglobulin  
21 g4 immunostaining in diagnosing pancreatic and extrapancreatic involvement in  
22 autoimmune pancreatitis. *Clin Gastroenterol Hepatol* 2007;5:1229-1234.

- 1        41 Geyer JT, Deshpande V. IgG4-associated sialadenitis. *Curr Opin Rheumatol*  
2        2011;23:95-101.
- 3        42 Chiba T. Are immunoglobulin G4-positive multiorgan lymphoproliferative  
4        syndrome and autoimmune pancreatitis different manifestations of a common  
5        clinicopathologic entity? *Gastroenterology* 2010;138:781-784.
- 6        43 Sato Y, Notohara K, Kojima M, Takata K, Masaki Y, Yoshino T. IgG4-related  
7        disease: historical overview and pathology of hematological disorders. *Pathol Int*  
8        2010;60:247-258.
- 9        44 Chan SK, Cheuk W, Chan KT, Chan JK. IgG4-related sclerosing pachymeningitis:  
10       a previously unrecognized form of central nervous system involvement in IgG4-  
11       related sclerosing disease. *Am J Surg Pathol* 2009;33:1249-1252.
- 12       45 Wong S, Lam WY, Wong WK, Lee KC. Hypophysitis presented as inflammatory  
13       pseudotumor in immunoglobulin G4-related systemic disease. *Hum Pathol*  
14       2007;38:1720-1723.
- 15       46 Zen Y, Kitagawa S, Minato H et al. IgG4-positive plasma cells in inflammatory  
16       pseudotumor (plasma cell granuloma) of the lung. *Hum Pathol* 2005;36:710-717.
- 17       47 Inoue D, Zen Y, Abo H et al. Immunoglobulin G4-related lung disease: CT findings  
18       with pathologic correlations. *Radiology* 2009;251:260-270.
- 19       48 Umemura T, Zen Y, Hamano H, Kawa S, Nakanuma Y, Kiyosawa K.  
20       Immunoglobulin G4-hepatopathy: association of immunoglobulin G4-bearing plasma  
21       cells in liver with autoimmune pancreatitis. *Hepatology* 2007;46:463-471.

- 1        49 Zen Y, Kasahara Y, Horita K et al. Inflammatory pseudotumor of the breast in a  
2        patient with a high serum IgG4 level: histologic similarity to sclerosing pancreatitis.  
3        Am J Surg Pathol 2005;29:275-278.
- 4        50 Uehara T, Hamano H, Kawakami M et al. Autoimmune pancreatitis-associated  
5        prostatitis: distinct clinicopathological entity. Pathol Int 2008;58:118-125.
- 6        51 Kasashima S, Zen Y, Kawashima A et al. Inflammatory abdominal aortic aneurysm:  
7        close relationship to IgG4-related periaortitis. Am J Surg Pathol 2008;32:197-204.
- 8        52 Cheuk W, Lee KC, Chong LY, Yuen ST, Chan JK. IgG4-related Sclerosing disease:  
9        a potential new etiology of cutaneous pseudolymphoma. Am J Surg Pathol  
10       2009;33:1713-1719.
- 11       53 Takahashi H, Yamamoto M, Suzuki C, Naishiro Y, Shinomura Y, Imai K. The  
12       birthday of a new syndrome: IgG4-related diseases constitute a clinical entity.  
13       Autoimmun Rev 2010;9:591-594.
- 14       54 Saegusa H, Momose M, Kawa S et al. Hilar and pancreatic gallium-67  
15       accumulation is characteristic feature of autoimmune pancreatitis. Pancreas  
16       2003;27:20-25.
- 17       55 Momose M, Kadoya M, Yano K et al. Semiquantitative measurement of pulmonary  
18       hilar gallium-67 uptake using single photon emission computed  
19       tomography/computed tomography for the diagnosis of autoimmune pancreatitis.  
20       Jpn J Radiol 2010;28:733-739.
- 21       56 Kamisawa T, Okazaki K, Kawa S, Shimosegawa T, Tanaka M; Research  
22       Committee for Intractable Pancreatic Disease and Japan Pancreas Society. Japanese

- 1 consensus guidelines for management of autoimmune pancreatitis: III. Treatment  
2 and prognosis of AIP. J Gastroenterol 2010;45:471-477.
- 3 57 Yamamoto M, Harada S, Ohara M et al. Beneficial effects of steroid therapy for  
4 Mikulicz's disease. Rheumatology (Oxford) 2005;44:1322-1323.
- 5 58 Saeki T, Nishi S, Imai N et al. Clinicopathological characteristics of patients with  
6 IgG4-related tubulointerstitial nephritis. Kidney Int 2010;78:1016-1023.
- 7 59 Boellaard R, O'Doherty MJ, Weber WA, et al. FDG PET and PET/CT: EANM  
8 procedure guidelines for tumour PET imaging: version 1.0. Eur J Nucl Med Mol  
9 Imaging 2010;37:181-200.
- 10 60 Matsubayashi H, Furukawa H, Maeda A et al. Usefulness of positron emission  
11 tomography in the evaluation of distribution and activity of systemic lesions  
12 associated with autoimmune pancreatitis. Pancreatology 2009;9:694-699.
- 13 61 Diederichs CG, Staib L, Glatting G, Beger HG, Reske SN. FDG PET: elevated  
14 plasma glucose reduces both uptake and detection rate of pancreatic malignancies. J  
15 Nucl Med 1998;39:1030-1033.
- 16 62 Sato Y, Kojima M, Takata K et al. Systemic IgG4-related lymphadenopathy: a  
17 clinical and pathologic comparison to multicentric Castleman's disease. Mod Pathol  
18 2009;22:589-599.
- 19 63 Dogan A, Attygalle AD, Kyriakou C. Angioimmunoblastic T-cell lymphoma. Br J  
20 Haematol 2003;121:681-691.

- 1        64 Takahashi N, Ghazale AH, Smyrk TC et al. Possible association between IgG4-  
2        associated systemic disease with or without autoimmune pancreatitis and non-  
3        Hodgkin lymphoma. *Pancreas* 2009;38:523-526.
- 4        65 Zen Y, Fujii T, Harada K et al. Th2 and regulatory immune reactions are increased  
5        in immunoglobulin G4-related sclerosing pancreatitis and cholangitis. *Hepatology*  
6        2007;45:1538-1546.
- 7        66 Miyoshi H, Uchida K, Taniguchi T et al. Circulating naïve and CD4+CD25high  
8        regulatory T cells in patients with autoimmune pancreatitis. *Pancreas* 2008;36:133-  
9        140.
- 10       67 Okazaki K, Uchida K, Fukui T. Recent advances in autoimmune pancreatitis:  
11       concept, diagnosis, and pathogenesis. *J Gastroenterol* 2008;43:409-418.
- 12       68 Gotthardt M, Bleeker-Rovers CP, Boerman OC, Oyen WJ. Imaging of inflammation  
13       by PET, conventional scintigraphy, and other imaging techniques. *J Nucl Med*  
14       2010;51:1937-1949.
- 15       69 Radu CG, Shu CJ, Nair-Gill E et al. Molecular imaging of lymphoid organs and  
16       immune activation by positron emission tomography with a new [18F]-labeled 2'-  
17       deoxycytidine analog. *Nat Med* 2008;14:783-788.
- 18



1 **Fig. 1** A case of autoimmune pancreatitis (AIP). An axial image from a contrast-enhanced  
2 CT scan is shown. Diffuse pancreatic swelling with a capsule-like rim is seen (arrows).

3

4 **Fig. 2** A case of Mikulicz disease (MD). Axial images from an unenhanced CT scan show  
5 (a) diffuse bilateral swelling of lacrimal glands and (b) diffuse bilateral swelling of  
6 submandibular glands (arrows).

7

8 **Fig. 3** A case of AIP. (a) A Maximum intensity projection (MIP) image from FDG PET  
9 and (b) oblique coronal reconstruction from fused PET/CT images are shown. Multifocal  
10 lesions with intense uptake are seen in the pancreatic head and the pancreatic tail (arrows),  
11 and are helpful features for distinguishing AIP from pancreatic cancer. Maximum SUVs  
12 were 6.5 at the pancreatic head lesion and 5.5 at the pancreatic tail lesion.

13

14 **Fig. 4** A case of AIP. A MIP image from FDG PET shows diffuse uptake in the pancreas  
15 and focal uptake in the hilar nodes and the gallbladder (arrows), representing a typical  
16 distribution in AIP. Maximum SUV at the pancreatic lesion was 4.6.

17

1 **Fig. 5** A MIP image of FDG PET in a case of IgG4-RSD. IgG4-RSD was suspected  
2 because of periaortic fibrosis and hilar lymphadenopathy. In addition, PET showed a  
3 submandibular lesion (thick arrow), where IgG4-related sialadenitis was proved by biopsy.  
4 (Parotid tumour (thin arrow) had been proven to be benign beforehand, using fine-needle  
5 aspiration cytology, though its detailed histology remained unclear.)

6

7 **Fig. 6** A MIP image of FDG PET in a case of IgG4-related sclerosing sialadenitis (proved  
8 by submandibular biopsy beforehand). The image shows diffuse intense uptake in bilateral  
9 kidneys that suggests IgG4-associated nephropathy, the probable cause of acute renal  
10 dysfunction. Activated lesions with intense FDG uptake are also seen in bilateral  
11 submandibular glands, left supraclavicular lymph nodes, bilateral hilar and mediastinal  
12 lymph nodes, periaortic soft tissue, and prostate.

13

14 **Fig. 7** MIP images of FDG PET in a case of IgG4-RSD (a) at the initial scan and (b) at  
15 week 4 after steroid induction. Intermediate FDG uptake by the retroperitoneal lesion  
16 (arrow) has vanished after steroid therapy. Maximum SUV in the retroperitoneal lesion was  
17 3.7 at the initial scan and 2.2 after steroid therapy.

18

1    **Fig. 8** A MIP image of FDG PET in a case of B-cell non-Hodgkin lymphoma developed  
2    during follow-up of IgG4-RSD. Although no active lesion was seen in the follow-up scan  
3    after steroid therapy for IgG4-RSD (not shown), bulky lymphoma abruptly appeared,  
4    together with extranodal lesions such as multi-focal osseous involvement, during following  
5    8 months.

6

7

Fig. 1



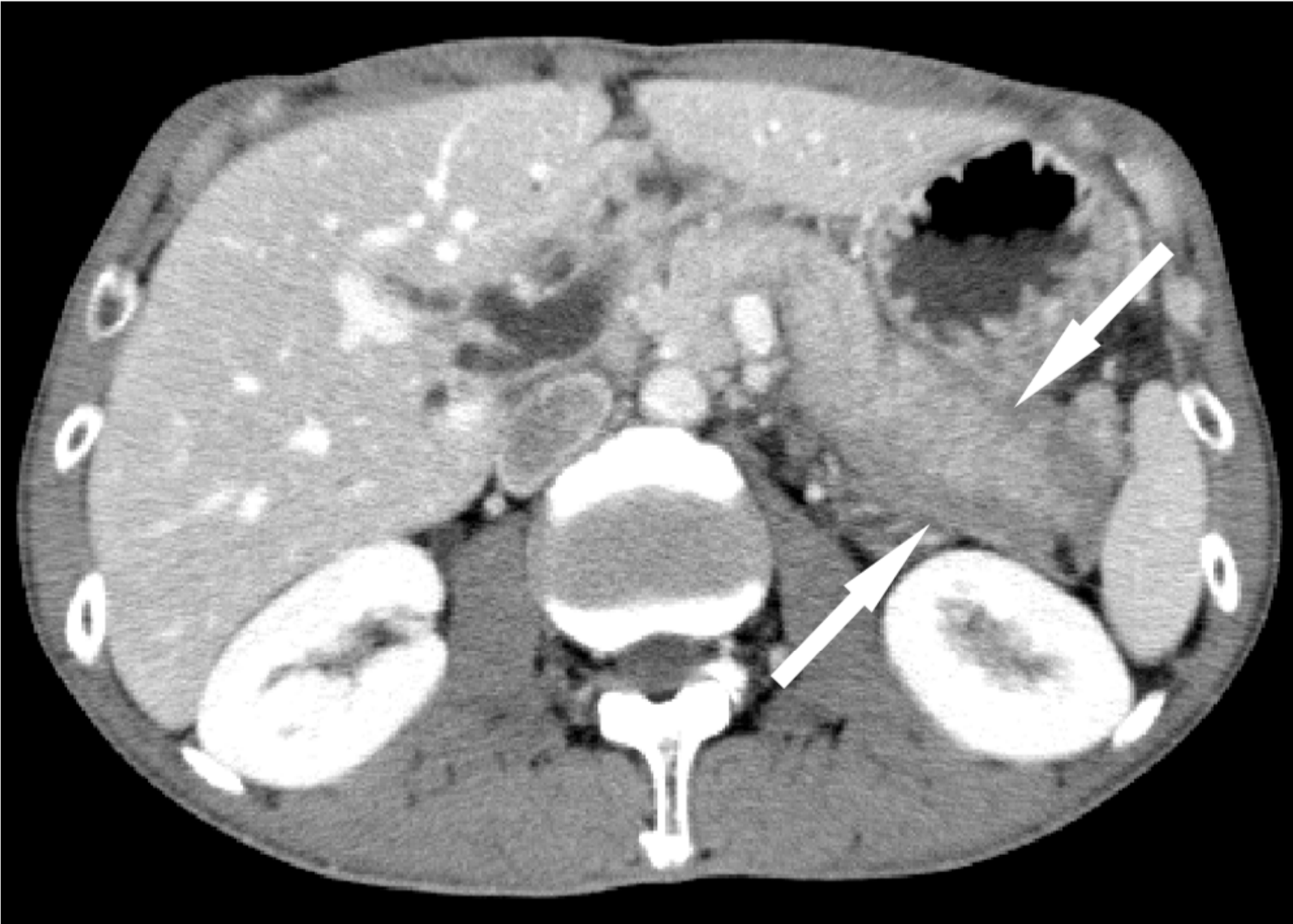

Fig. 2(a)

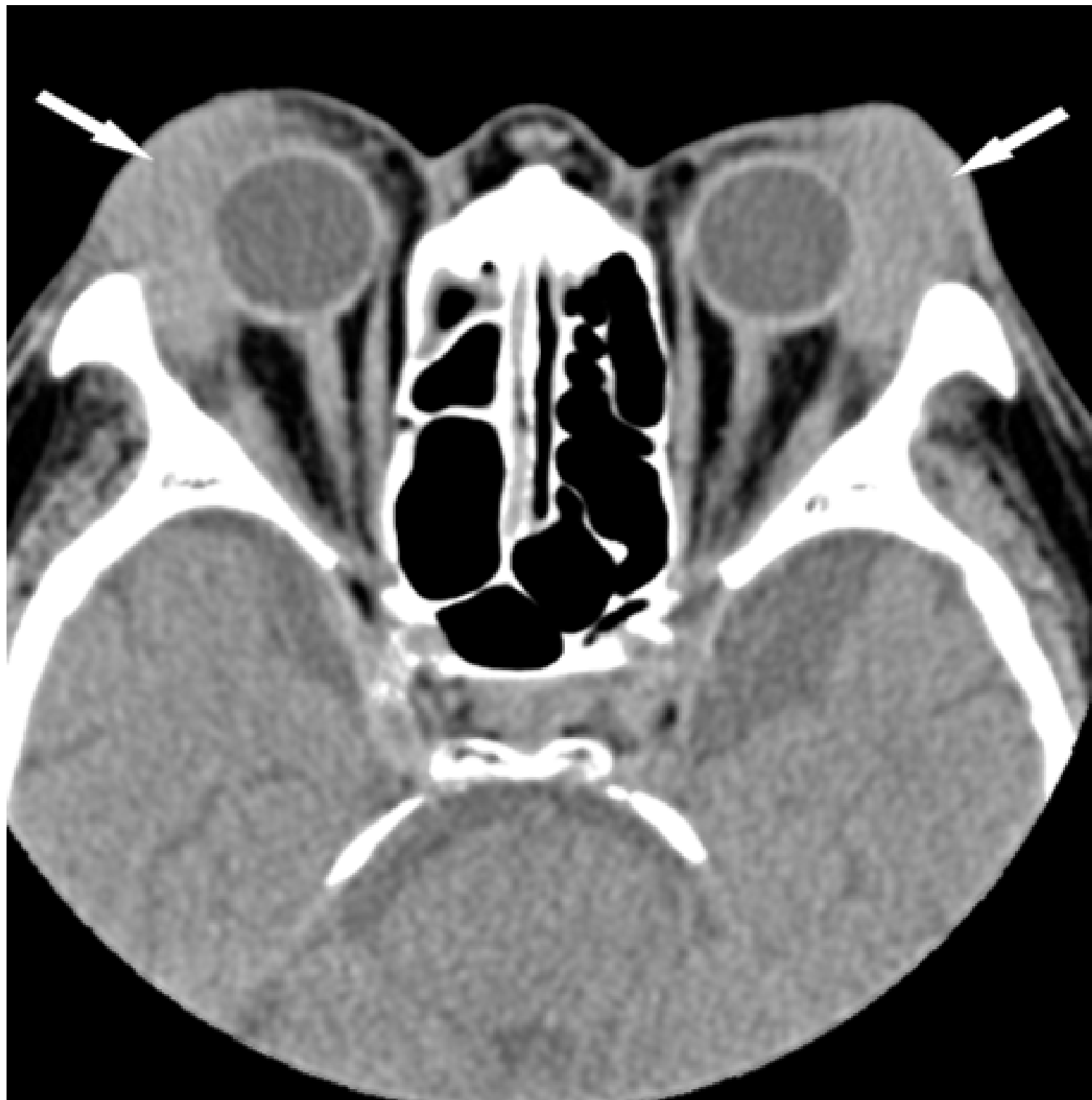

Fig. 2(b)



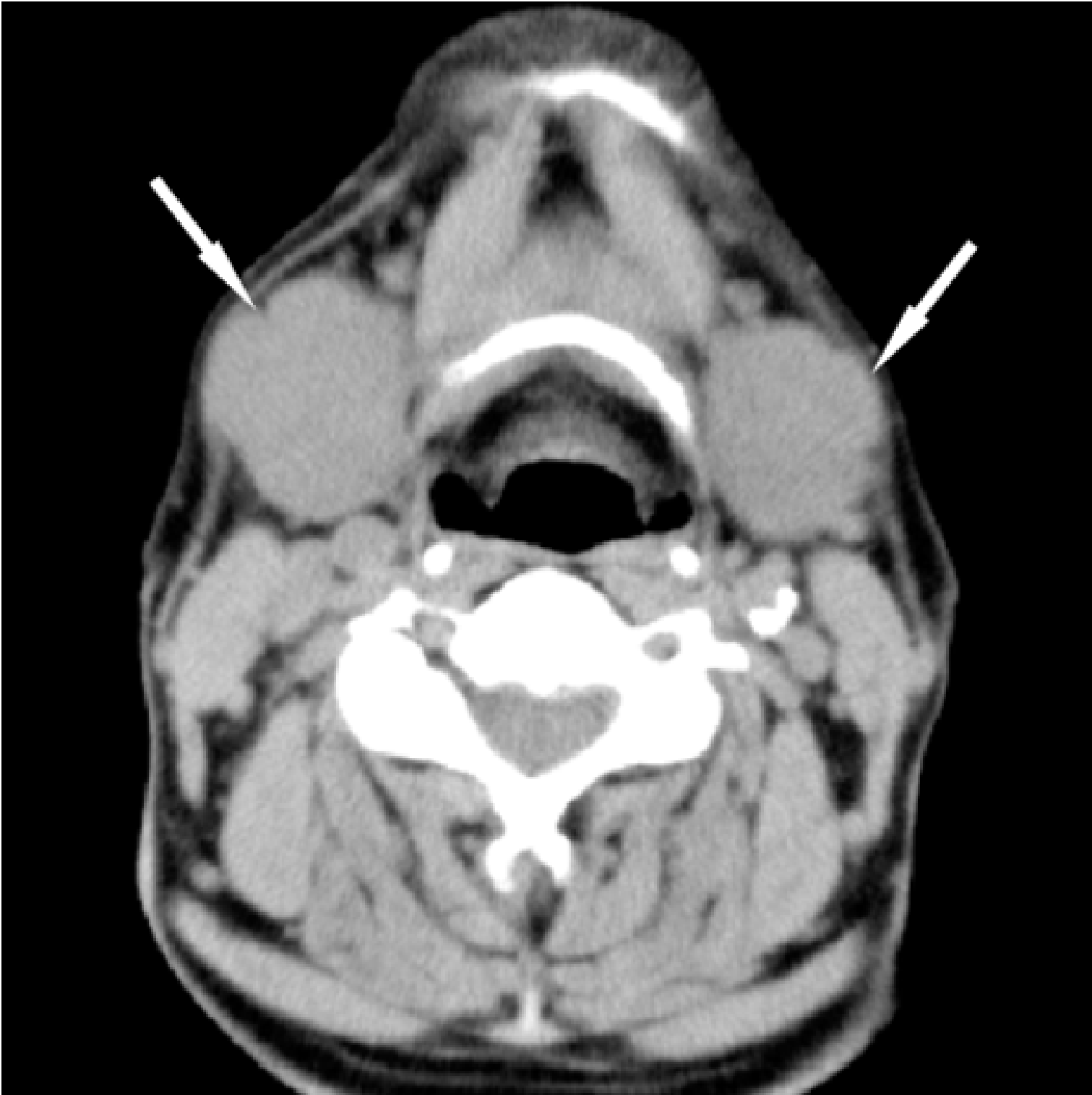

Fig. 3(a)



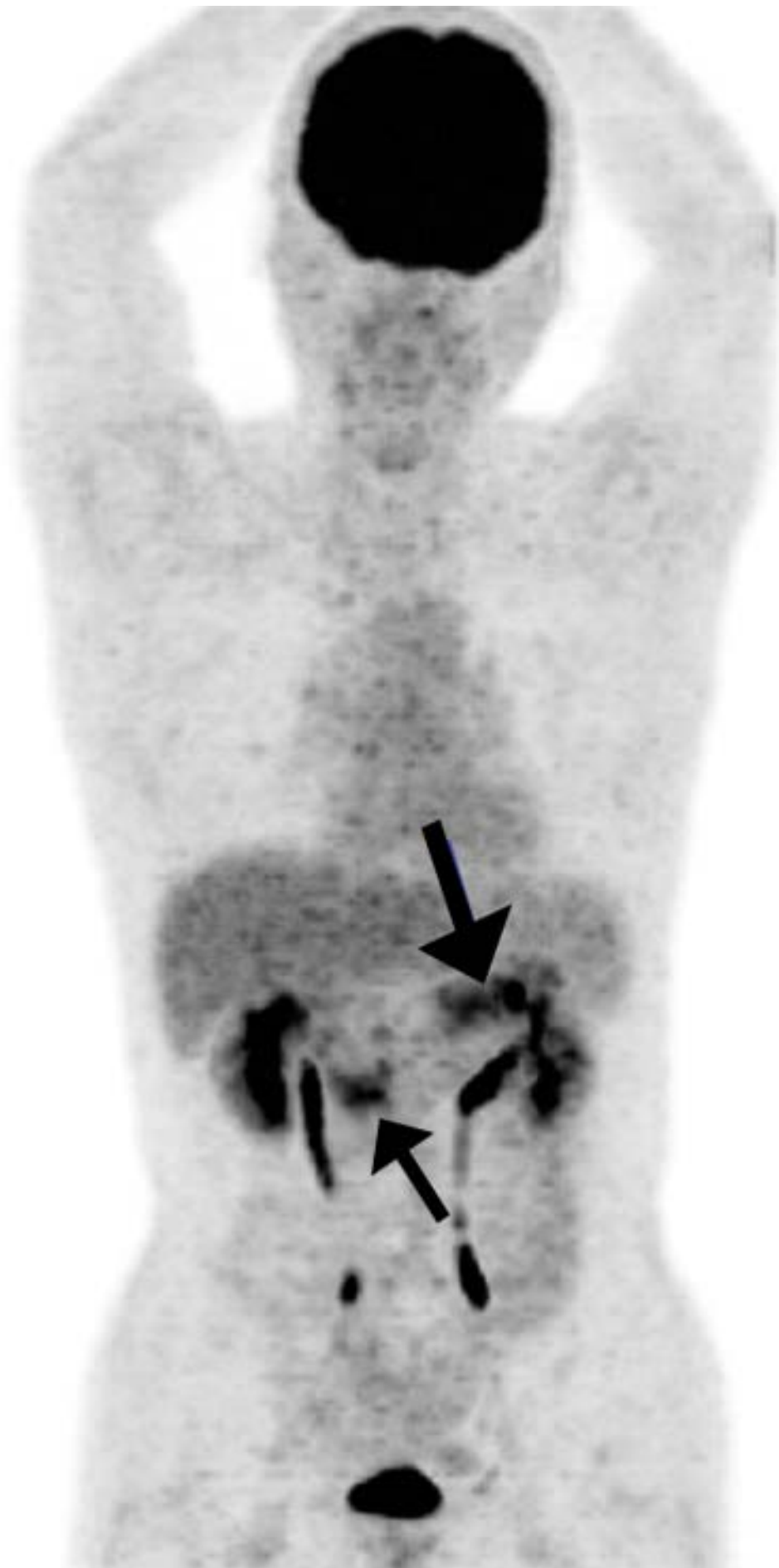

Fig. 3(b)

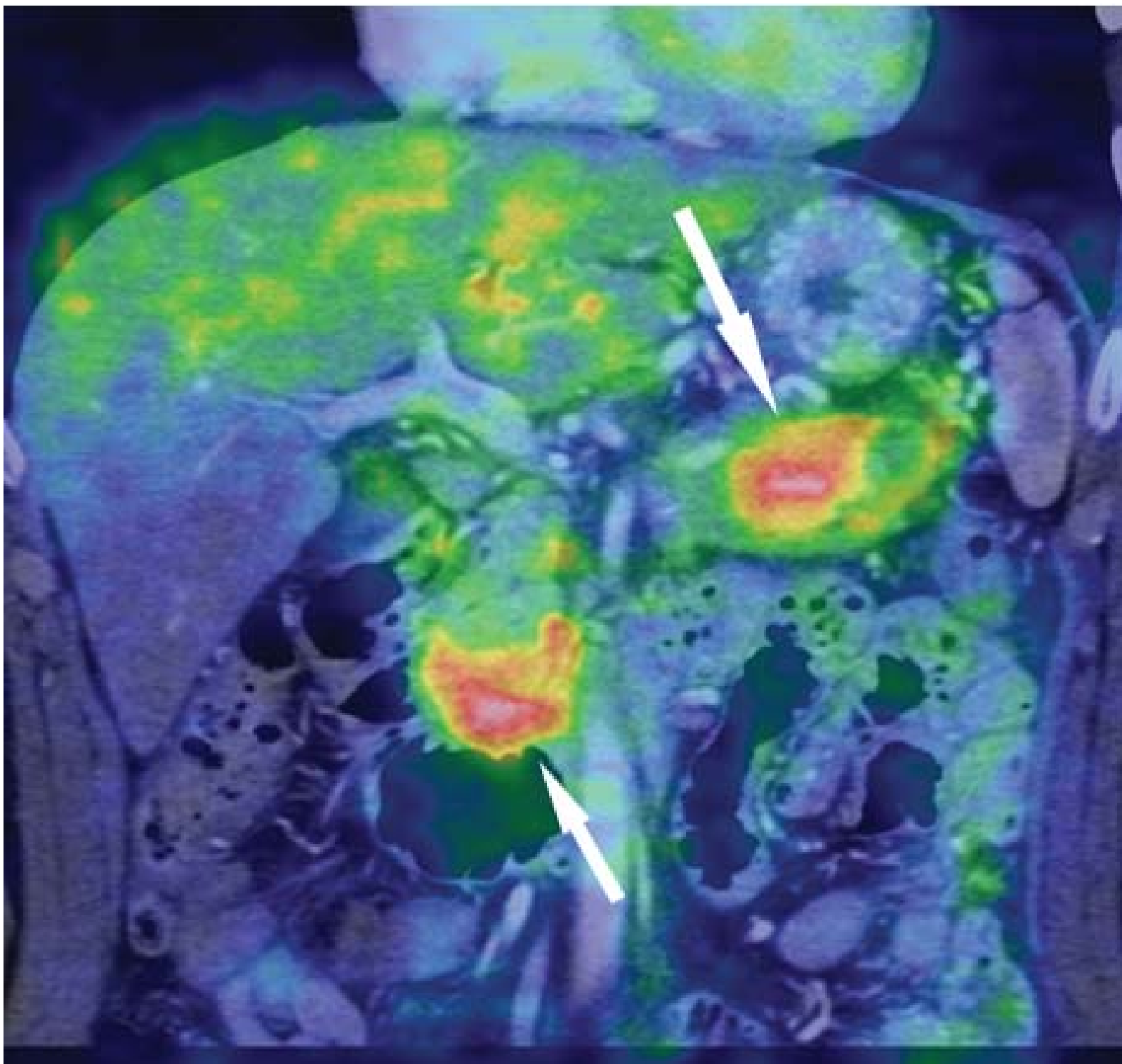

Fig. 4

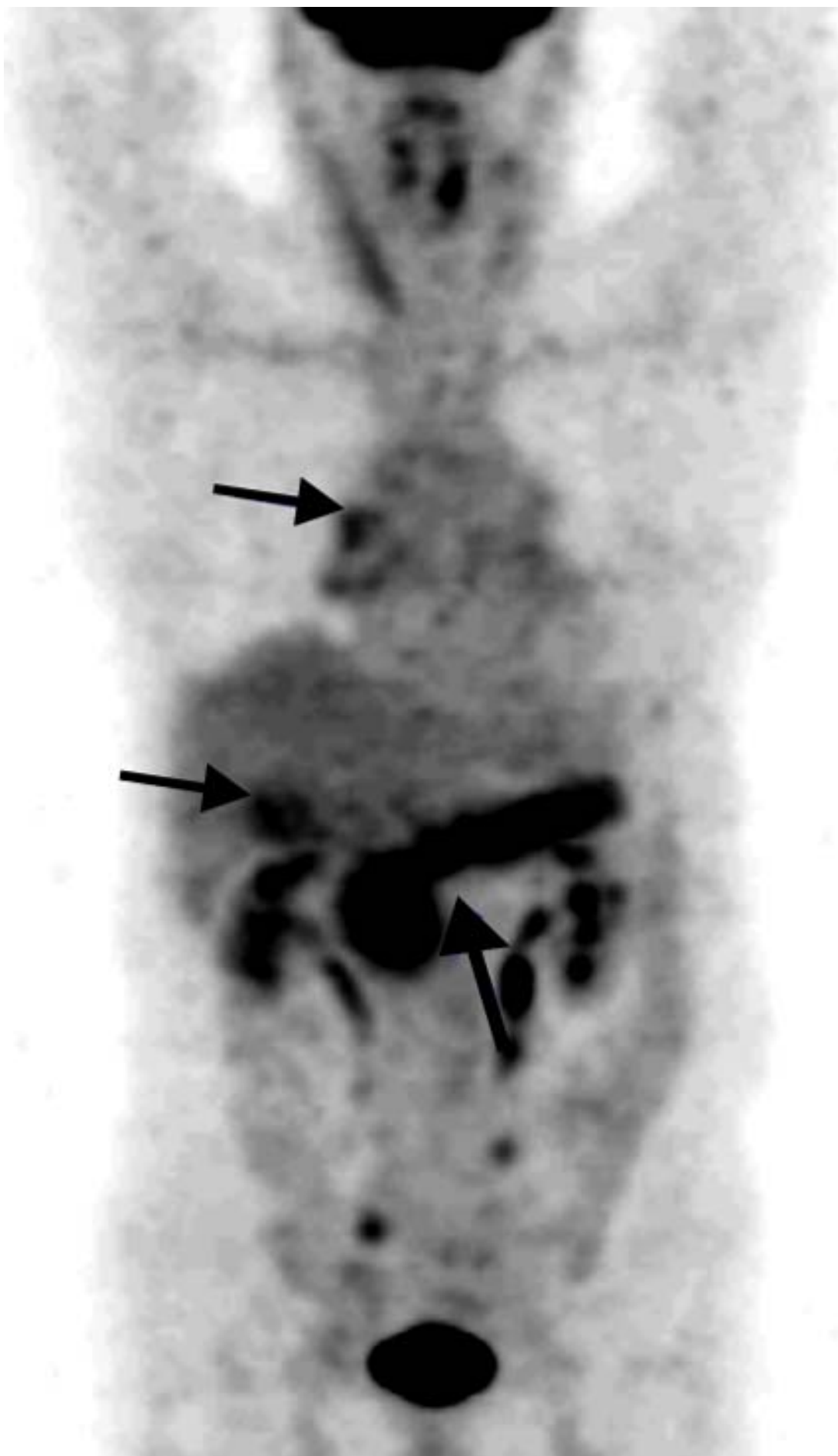

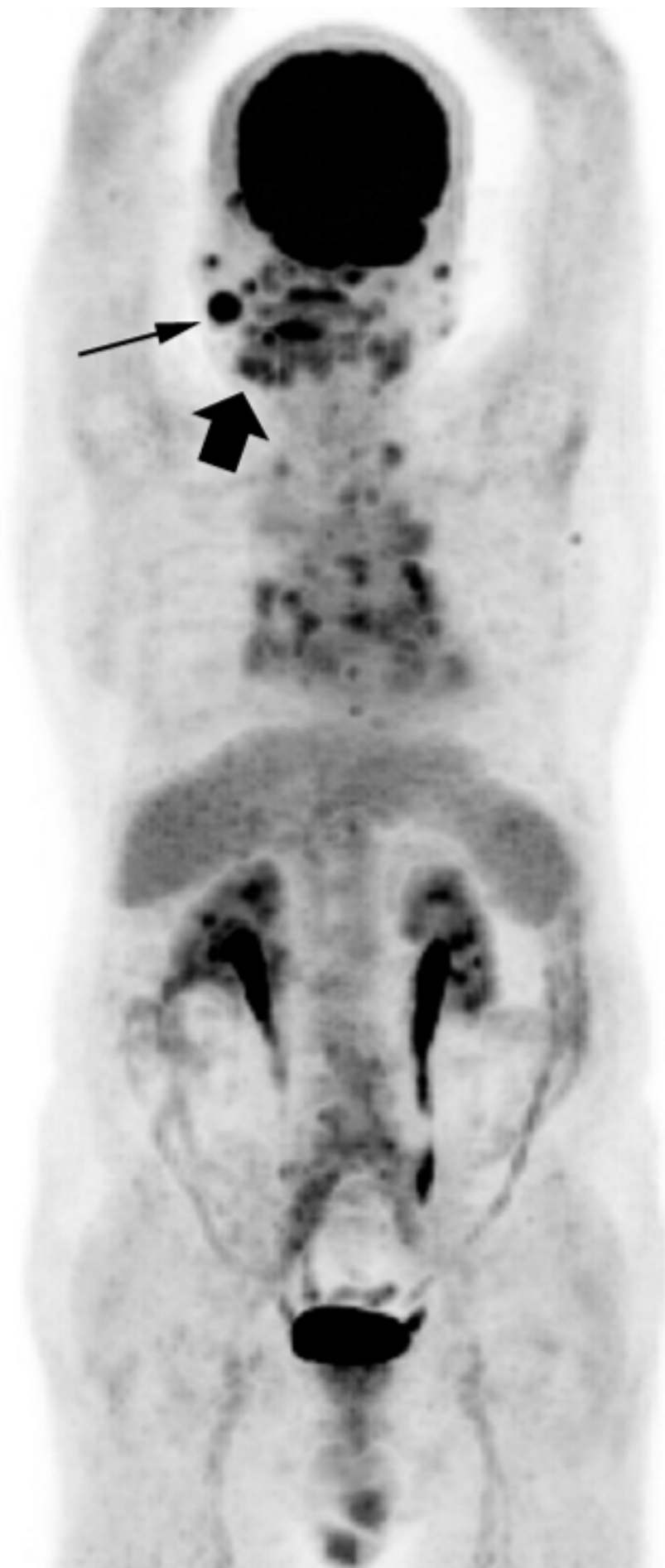

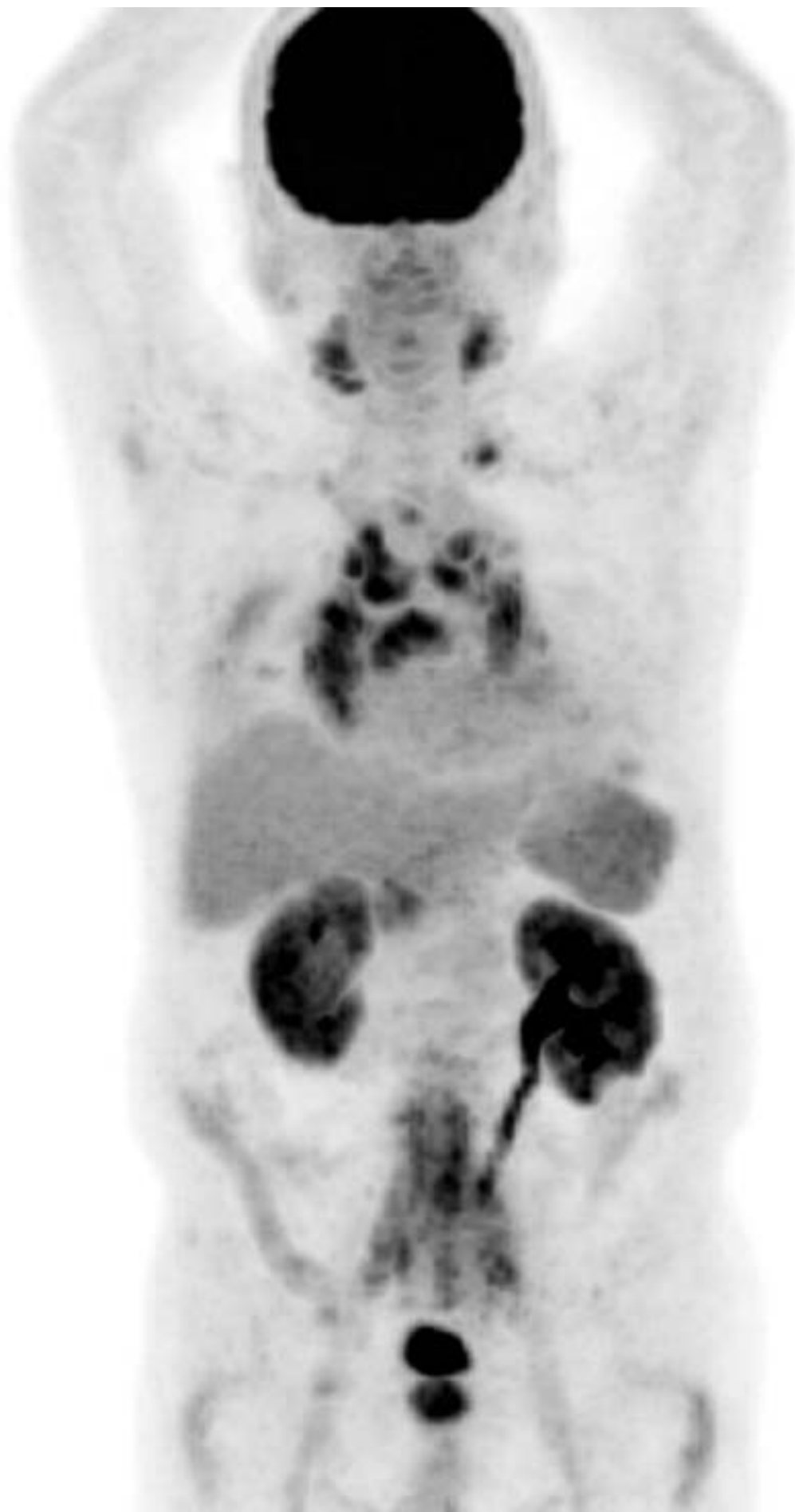

Fig. 7(a)



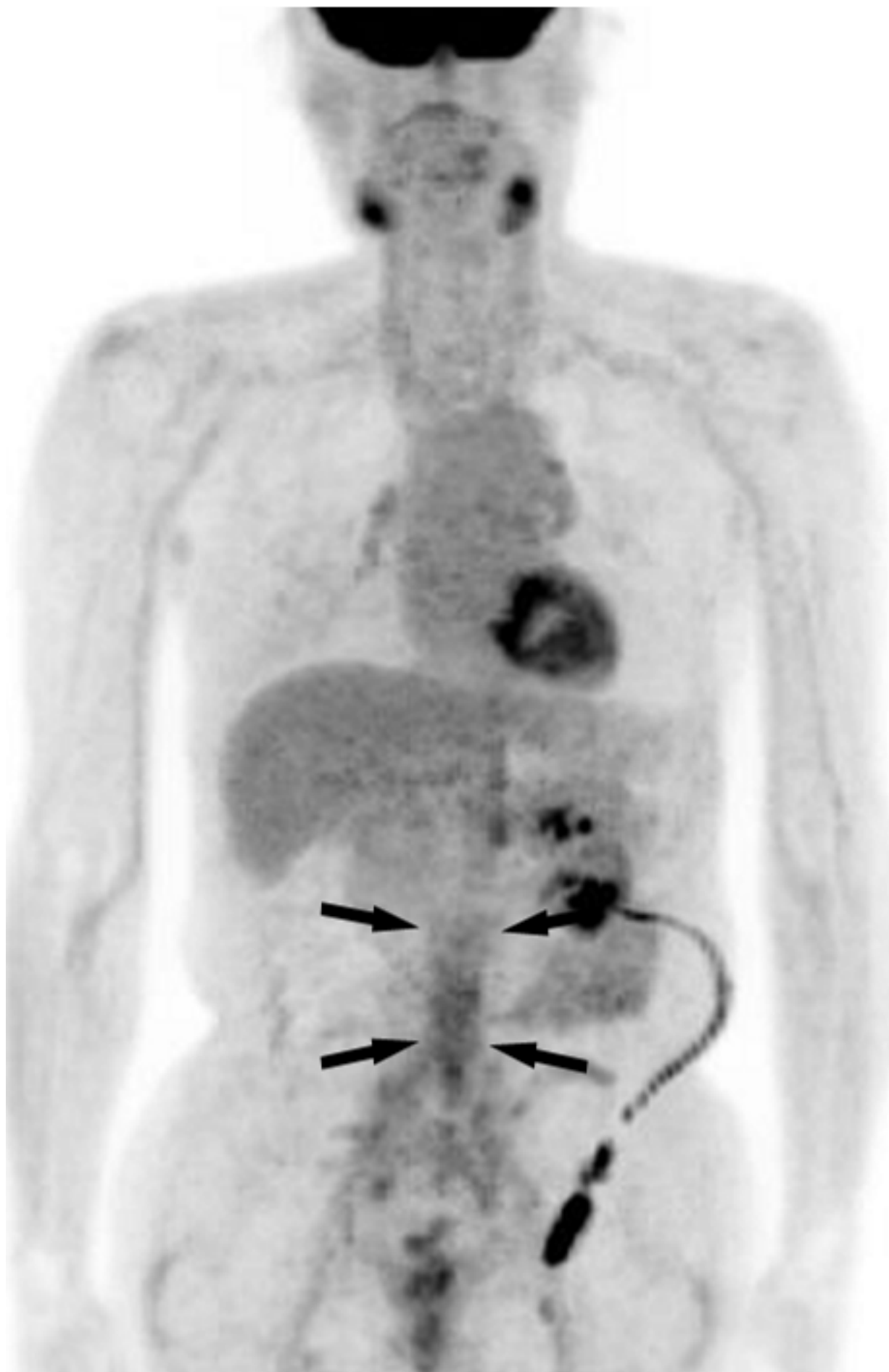

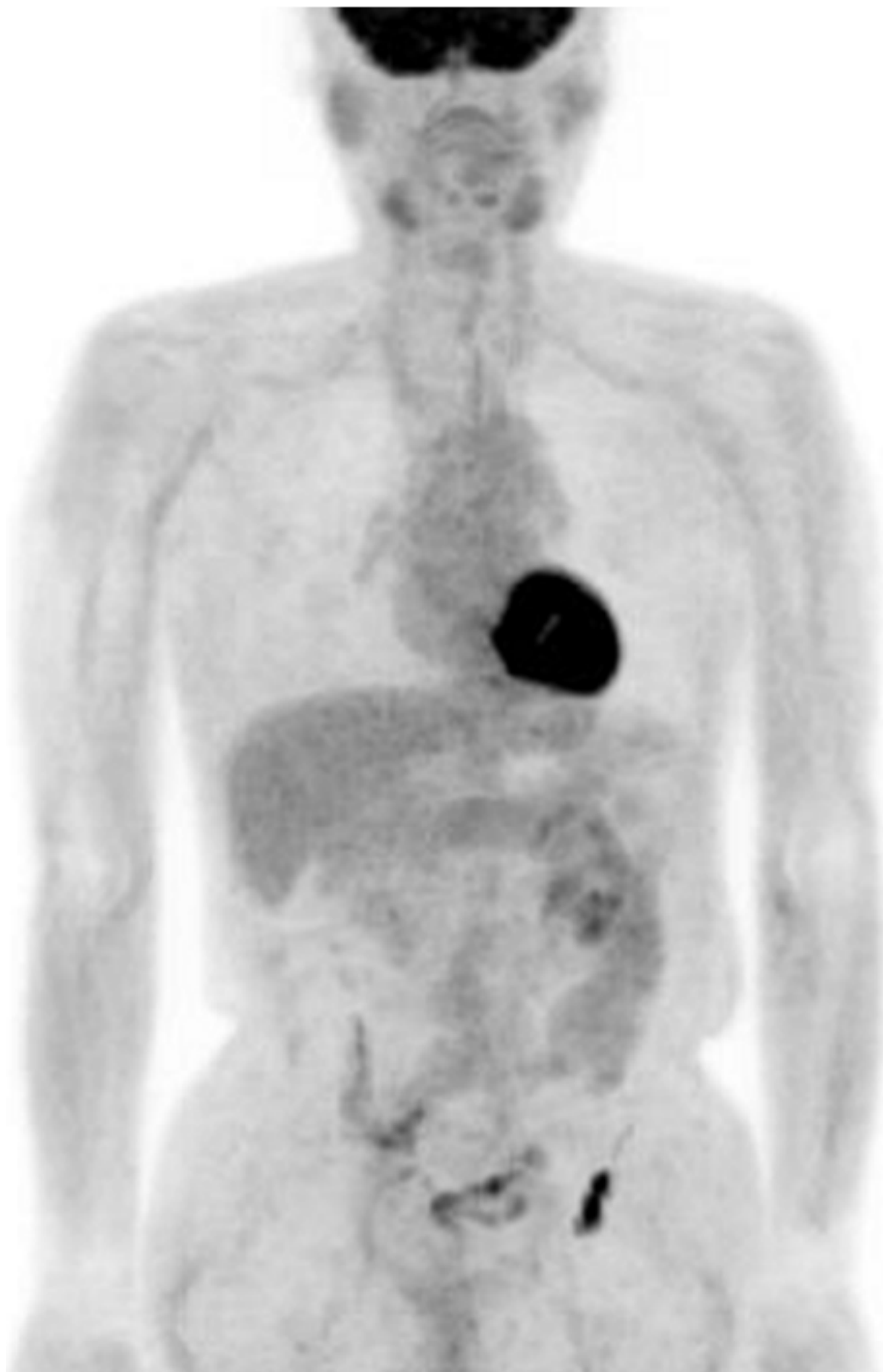

Fig. 8



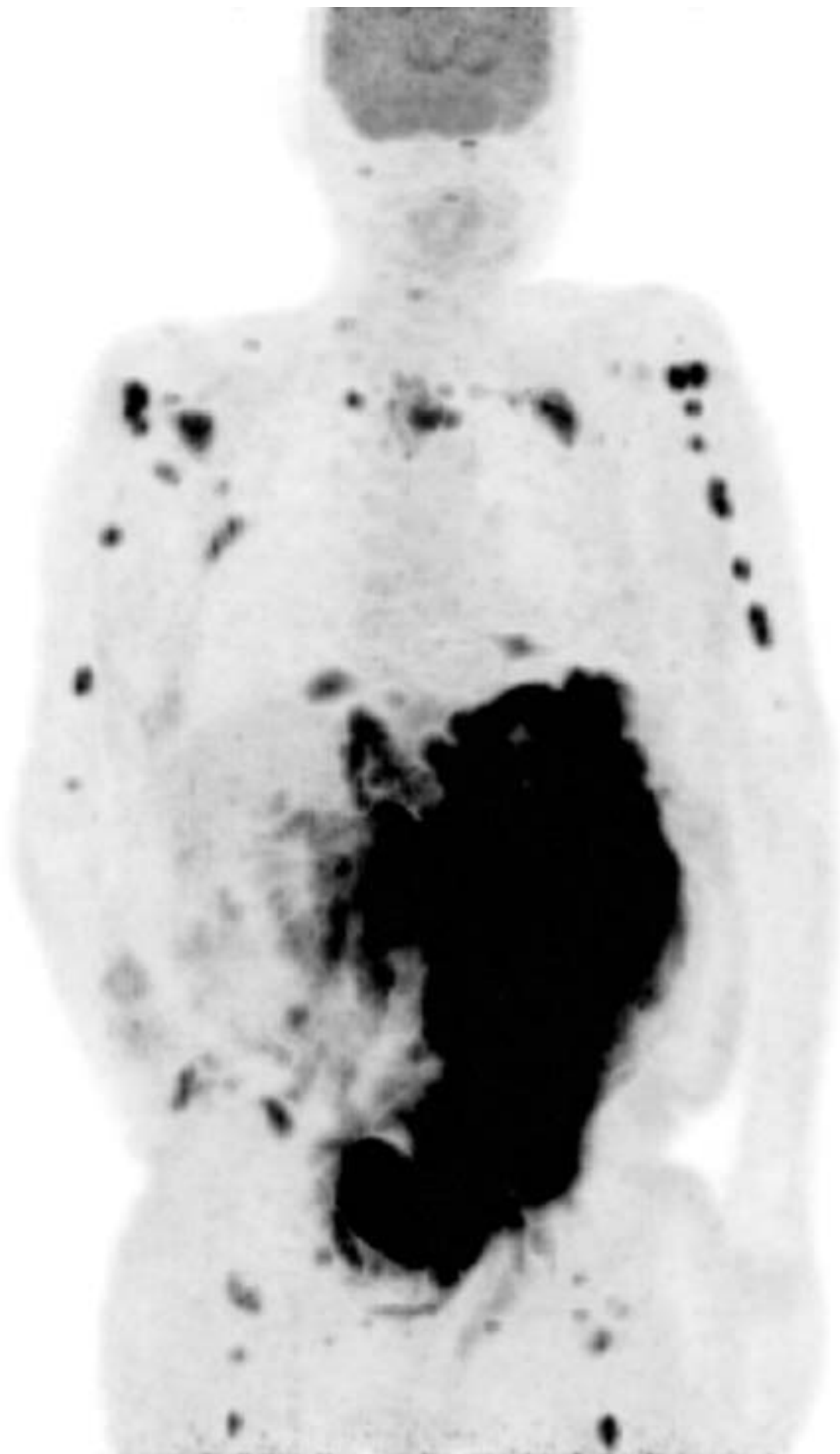

- 1 **Table 1** Various multi-organ manifestations in IgG4-RSD. Note —the diseases listed are
- 2 not always the constituents of IgG4-RSD.

Organs	Previously reported IgG4-related lesions
Meninges	Pachymeningitis
Hypophysis	Hypophysitis
Ocular adnexa / Lacrimal gland	Orbital inflammatory pseudotumour
	Mikulicz disease
Salivary gland	Mikulicz disease
	Sclerosing sialadenitis (Küttner tumour)
Thyroid gland	Riedel thyroiditis
Lung	Plasma cell granuloma (Inflammatory pseudotumour)
	Interstitial pneumonia
Breast	Inflammatory pseudotumour
Pancreas	Autoimmune pancreatitis
Liver	Inflammatory pseudotumour
	Hepatopathy

Biliary duct / Gallbladder	Sclerosing cholangitis / Sclerosing cholecystitis
Retroperitoneum	Retroperitoneal fibrosis
Aorta	Inflammatory aortic aneurysm (Periaortic fibrosis)
Kidney	Tubulointerstitial nephritis
Prostate	Prostatitis
Lymph node	Lymphadenopathy
Skin	Cutaneous pseudolymphoma

---