



TITLE:

Detection of symptomatic vasospasm after subarachnoid haemorrhage: initial findings from single time-point and serial measurements with arterial spin labelling.

AUTHOR(S):

Aoyama, Kunihiro; Fushimi, Yasutaka; Okada, Tomohisa; Miyasaki, Akihiro; Taki, Hideaki; Shibamoto, Kazunori; Togashi, Kaori

---

CITATION:

Aoyama, Kunihiro ...[et al]. Detection of symptomatic vasospasm after subarachnoid haemorrhage: initial findings from single time-point and serial measurements with arterial spin labelling.. European radiology 2012, 22(11): 2382-2391

ISSUE DATE:

2012-11

URL:

<http://hdl.handle.net/2433/179138>

RIGHT:

The final publication is available at [link.springer.com](http://link.springer.com); この論文は出版社版ではありません。引用の際には出版社版をご確認ご利用ください。 ; This is not the published version. Please cite only the published version.

## Title Page

**Detection of symptomatic vasospasm after subarachnoid haemorrhage: initial findings from single  
time-point and serial measurements with arterial spin labelling**

## Abstract

*Objectives* To detect symptomatic hemispheres during the postoperative course of subarachnoid haemorrhage (SAH) using arterial spin labelling (ASL).

*Methods* Eighteen patients with aneurysmal SAH were included; 4 exhibited symptomatic vasospasm postoperatively. All patients underwent ASL on days 9–10 (single time-point ASL). Nine patients underwent serial measurements of ASL (serial ASL) on days 1–2, 9–10 and 13–21, and 7 patients also underwent imaging on days 4–7. CBF in the posterior part of the MCA territory was measured, and the ipsilateral/contralateral ratio of CBF was calculated. Differences between symptomatic hemispheres and others underwent ROC analysis.

*Results* Single time-point ASL revealed that  $CBF_{day9-10}$  and  $CBF_{i/c\_day9-10}$  were significantly lower in symptomatic hemispheres than in asymptomatic hemispheres ( $P<0.001$ ). Serial ASL was significantly decreased on  $CBF_{day4-7}$  compared with  $CBF_{day1-2}$  and on  $CBF_{day9-10}$  compared with  $CBF_{day4-7}$ , and significantly increased on  $CBF_{day13-21}$  compared with  $CBF_{day9-10}$ . ROC analysis of single time-point ASL revealed that AUC for  $CBF_{day9-10}$  was 0.95, significantly higher than  $CBF_{i/c\_day9-10}$  ( $P<0.001$ ). ROC analysis of serial ASL showed that AUC for  $CBF_{day9-10}$  was 0.93 and significantly higher than

$CBF_{\text{day9-10/day1-2}}$  and  $CBF_{i/c\_day9-10}$  ( $P < 0.001$ ).

*Conclusions* Single time-point ASL revealed significant CBF reduction in symptomatic hemispheres compared with asymptomatic hemispheres. Serial ASL showed time-dependent CBF changes after SAH.

*Key points*

- *MR arterial spin labelling (ASL) can non-invasively assess cerebral blood flow (CBF)*
- *ASL revealed significant CBF reduction in symptomatic hemispheres compared with asymptomatic hemispheres*
- *Serial ASL measurements enable observation of time-dependent CBF changes after SAH*
- *ASL is non-invasive and suitable for serial repeated examinations*



## Introduction

Angiographic vasospasm occurs in 30–70% of patients with aneurysmal subarachnoid haemorrhage (SAH), with a typical onset of 3–5 days after haemorrhage, maximal narrowing at 5–14 days, and gradual resolution over 2–4 weeks [1]. However, the risk of symptomatic vasospasm remains at between 20–40%, and vasospasm has been thought to be associated with delayed ischaemic neurological deficits. Approximately 15–20% of patients suffer stroke or die of vasospasm during the postoperative course [2].

Imaging studies including diffusion-weighted imaging (DWI) and perfusion-weighted imaging (PWI) or magnetic resonance (MR) imaging [3,4], single photon emission computed tomography [5], positron emission tomography (PET) [6], and computed tomography (CT) have been reported to be advantageous in guiding management of the vasospasm [1]. However, diagnostic accuracy varies with time, and serial measurements are necessary. Transcranial Doppler ultrasound (TCD) can be performed repeatedly, but covers only the middle cerebral artery (MCA), and a meta-analysis found no evidence for TCD as a valid method for diagnosing vasospasm [7]. Many centres continue to rely on cerebral angiography for the diagnosis of vasospasm [1].

Arterial spin labelling (ASL) has been introduced as a non-invasive method capable of assessing cerebral blood flow (CBF) [8]. ASL can be performed without administration of contrast media or exposure to radiation, allowing repeated measurements. The purpose of this study was thus to evaluate CBF in patients with aneurysmal SAH during the postoperative course using ASL and to examine the capabilities of ASL for diagnosing vasospasm.

## **Patients and methods**

This study was approved by the local institutional review board and written informed consent was obtained from all patients or their families. The group of participants comprised 18 patients with aneurysmal SAH treated in our hospital (4 men, 14 women; mean age,  $62.2 \pm 11.2$  years). Patient characteristics are provided in Table 1. Fourteen patients underwent surgical clipping and 4 patients underwent endovascular coiling. Treatment was conducted within 24 h of onset for all patients. Metallic materials were not applied in cranioplasty for surgical clipping as far as possible in order to avoid metallic artefact over cortices on ASL.

Symptomatic vasospasm was defined as any new neurological deficit presenting after onset of SAH, confirmed and explained by angiographic findings, and not

explained by other causes of neurological deterioration (rebleeding, hydrocephalus, electrolyte disturbances, hypoxia or seizure). Four symptomatic patients were examined with conventional cerebral angiography when symptoms became apparent. Angiography confirmed vasospasm in all 4 symptomatic patients at least at the posterior trunk of the ipsilateral MCA. The other 14 asymptomatic patients were not examined using conventional angiography. The laterality was determined by the location of the ruptured aneurysm. When the aneurysm was located in midline, the side with more subarachnoid haemorrhage was termed as ipsilateral.

#### Imaging protocol

Patients underwent MR imaging using a 3-T system (Magnetom Verio; Siemens, Erlangen, Germany) with a 32-channel phased array head coil. Day 0 was designated the day of SAH onset. All patients underwent ASL measurement on days 9–10 (single time-point ASL). Nine patients had three serial ASL measurements on days 1–2, 9–10 and 13–21 (serial ASL). Seven also had an ASL measurement on days 4–7. Several additional measurements of ASL were performed when necessary. ASL on days 1–2 was considered to represent baseline postoperative CBF. Restless and/or uncooperative patients were sedated as necessary.

## Imaging parameters

Pulsed ASL was performed using the second version of the quantitative imaging of perfusion with thin-slice TI periodic saturation (Q2TIPS) [9]. Imaging parameters were as follows: repetition time, 3000 ms; echo time, 14 ms; field of view,  $256 \times 256$  mm; matrix,  $64 \times 64$  pixels; slice thickness, 8 mm; interslice gap, 2 mm; 9 slices; partial Fourier acquisition rate, 7/8;  $TI_1$ , 700 ms;  $TI_{1s}$ , 1600 ms;  $TI_2$ , 1800 ms; 45 pairs of labelled and unlabelled images. For quantitation, the following values were used:  $\lambda$  (brain/blood partition coefficient of water), 0.9 g/mL;  $\alpha$  (inversion efficiency), 0.95; and  $T_{1a}$  (longitudinal relaxation time of arterial blood), 1496.19 ms. Other routine imaging sequences including DWI, T2-weighted imaging and MR angiography were performed as needed.

## Image data analysis

The CBF images were created on the MR operating system. DICOM data of ASL images were transferred to an off-line workstation. ASL images were anatomically normalised using iNeurostat software (Nihon Medi-Physics, Tokyo, Japan). Region of interest (ROI) analysis was automatically performed for normalised CBF images based

on vascular territories, and ROIs were placed on each slices, average CBF values for each of ROIs were calculated (Fig. 1) [10]. ROIs of the posterior parts of MCA territories were adopted and the number of ROIs was 26 for each hemisphere.

Box-and-whisker plots of CBF for all ROIs involving the posterior parts of MCA territories on days 9–10 ( $CBF_{day9-10}$ ) were calculated for each subject to evaluate single time-point ASL measurements, and three percentiles (25th, 50th and 75th) were determined. For serial ASL, plots of CBF for all ROIs in the posterior parts of MCA territories in 9 patients were also created for days 1–2 ( $CBF_{day1-2}$ ), days 4–7 ( $CBF_{day4-7}$ ), days 9–10 ( $CBF_{day9-10}$ ) and day 13–21 ( $CBF_{day13-21}$ ). In 2 patients, no ASL imaging was conducted on days 4–7 and the values of 7 patients were thus used. When ASL was performed multiple times during days 13–21, ASL of the latest day was adopted.

For  $CBF_{day9-10}$ , CBF ratios of ipsilateral to contralateral sides of ruptured aneurysms ( $CBF_{i/c\_day9-10}$ ) were derived for both single and serial ASL. Ratios of CBF (days 9-10) against baseline ASL (days 1-2) were also calculated ( $CBF_{day9-10/day1-2}$ ) for serial ASL.

## Statistical analysis

$CBF_{day9-10}$  for single time-point ASL was compared between symptomatic and asymptomatic hemispheres using one-way analysis of variance in all 18 patients,

followed by Tukey's *post-hoc* test. Distal MCA ROIs were selected, because vasospasm was confirmed at the posterior trunk of the ipsilateral MCA in all 4 symptomatic patients on conventional angiography. ROIs of both symptomatic as well as asymptomatic hemispheres were compared in the statistical analysis. ROIs at the ipsilateral hemisphere of symptomatic patients were assigned to symptomatic hemispheres. ROIs at the contralateral hemisphere of symptomatic patients and ROIs at both hemispheres of asymptomatic patients were assigned to asymptomatic hemispheres.

Concerning serial ASL, changes among  $CBF_{day1-2}$ ,  $CBF_{day4-7}$ ,  $CBF_{day9-10}$  and  $CBF_{day13-21}$  of both hemispheres were compared using the Games–Howell test for 9 patients (7 patients for  $CBF_{day4-7}$ ).

Receiver operating characteristic (ROC) curve analysis was conducted to detect CBF decreases in distal MCA areas for  $CBF_{day9-10}$  and  $CBF_{i/c\_day9-10}$  with single time-point ASL, and for  $CBF_{day9-10}$ ,  $CBF_{i/c\_day9-10}$  and  $CBF_{day9-10/day1-2}$  with serial ASL. Areas under the curve (AUCs) for  $CBF_{day9-10}$ ,  $CBF_{i/c\_day9-10}$  and  $CBF_{day9-10/day1-2}$  were analysed using a non-parametric approach [11]. Positive predictive value (PPV) and negative predictive value (NPV) for symptomatic vasospasm were derived from ROC analysis. Values of  $P < 0.05$  were considered indicative of a statistically significant

difference. SPSS version 15 software (IBM Japan, Tokyo, Japan) was used for all statistical analyses.

## Results

Box-and-whisker plots of  $CBF_{day9-10}$  and  $CBF_{i/c\_day9-10}$  for single time-point ASL are shown in Fig. 2a and 2b. The three percentiles (25th, 50th and 75th) for  $CBF_{day9-10}$  were 19.34, 22.63 and 25.21 mL/100 g/min for symptomatic hemispheres and 30.13, 35.76 and 43.60 mL/100 g/min for asymptomatic hemispheres, respectively ( $P<0.001$ ) (Fig. 2a). The three percentiles (25th, 50th and 75th) for  $CBF_{i/c\_day9-10}$  were 0.55, 0.65 and 0.79 for symptomatic hemispheres and 0.87, 1.01 and 1.19 for asymptomatic hemispheres, respectively ( $P<0.001$ ) (Fig. 2b). Box-and-whisker plots of CBF for serial ASL are shown in Fig. 3. The three percentiles (25th, 50th and 75th) were 41.99, 49.42 and 55.90 mL/100 g/min for  $CBF_{day1-2}$ , 33.70, 41.13 and 48.75 mL/100 g/min for  $CBF_{day4-7}$ , 29.67, 36.26 and 45.79 mL/100 g/min for  $CBF_{day9-10}$ , and 37.87, 40.26, and 53.59 mL/100 g/min for  $CBF_{day13-21}$ , respectively (Fig. 3). All  $P$  values were less than 0.05 except for  $CBF_{day4-7}$  compared with  $CBF_{day13-21}$  ( $P=0.849$ ) (Table 2).

The ROC analysis for single time-point ASL revealed that AUCs for  $CBF_{day9-10}$  and  $CBF_{i/c\_day9-10}$  were 0.95 and 0.89 ( $P<0.001$ ) (Fig. 4). The optimal cut-off for  $CBF_{day9-10}$

was 26.9 mL/100 g/min (sensitivity, 90.38%; specificity, 93.89%; PPV, 46.53%; NPV, 99.40%). ROC analysis of serial ASL measurements showed AUCs for  $CBF_{day9-10}$ ,  $CBF_{day9-10/day1-2}$  and  $CBF_{i/c\_day9-10}$  of 0.93, 0.87 and 0.86, respectively (Fig. 5). The optimal cut-off for  $CBF_{day9-10}$  was 26.9 mL/100 g/min (sensitivity, 90.38%; specificity, 92.31%; PPV, 59.49%; NPV, 98.71%). *P* values from ROC analyses were as follows:  $CBF_{day9-10}$  vs.  $CBF_{i/c\_day9-10}$ ,  $P<0.001$ ;  $CBF_{day9-10}$  vs.  $CBF_{day9-10/day1-2}$ ,  $P<0.001$ ; and  $CBF_{i/c\_day9-10}$  vs.  $CBF_{day9-10/day1-2}$ ,  $P=0.832$ .

Representative cases of symptomatic patients (Figs. 6, 7) and an asymptomatic patient (Fig. 8) are shown with serial CBF changes at multiple ROIs for the posterior parts of the MCA.

## Discussion

Single time-point ASL revealed a significant CBF reduction in the posterior parts of the MCA territory in symptomatic hemispheres compared with asymptomatic hemispheres on days 9–10. Decreased CBF associated with vasospasm will lead to cerebral infarction and delayed ischaemic neurological deficits (DIND). As the upper part of the pyramidal tract is fed by the long insular artery from the insular segment of the MCA and/or medullary arteries from the opercular and cortical segments of the



MCA [12], CBF decrease in MCA territory due to vasospasm might cause motor weakness. As observed in the cases presented in Figs. 6 and 7, areas of decreased CBF were larger than the high-intensity areas on DWI for symptomatic patients, suggesting that ASL reveals an ischaemic penumbra. However, additional study is necessary to confirm this possibility, given the relatively small number of symptomatic patients in this study.

Our results showed that  $CBF_{day9-10}$  can predict CBF reduction in the posterior part of the MCA territory better than  $CBF_{i/c\_day9-10}$ . This suggests that CBF reduction on the contralateral side increased  $CBF_{i/c\_day9-10}$ , which may indicate that weak vasospasm also occurred contralaterally [13].

Serial ASL revealed the value of CBF to be decreased to the order of  $CBF_{day1-2}$ ,  $CBF_{day4-7}$ , and  $CBF_{day9-10}$  and increased for  $CBF_{day13-21}$ , confirming that serial ASL imaging is useful for monitoring vasospasm, although  $CBF_{day9-10/day1-2}$  was less predictable than  $CBF_{day9-10}$ . Vasospasm represents the most important cause of DIND, because early aneurysm surgery has been reported to decrease the risk of rebleeding [14]. Intensive prophylactic therapy for vasospasm such as hypervolaemia, hypertension, and haemodilution (triple-H) is preferable for impaired CBF [15]. A PET study showed a wide variation in CBF patterns for patients with vasospasm, ranging from reduced to

normal to hyperaemic [6], because PET studies are usually performed only once during the postoperative course. Serial ASL imaging in the present study showed a gradual decrease in CBF before clinical symptoms or DWI abnormalities became evident, consistent with previous reports of DWI-PWI mismatch in vasospasm [4,16]. Serial ASL may help us to understand temporal changes in vasospasm for each patient and to select the timing for the treatment of vasospasm, such as endovascular treatment and CSF drainage [17,18]. ASL is less invasive than MR/CT perfusion and suitable for repeated examinations, because ASL can measure CBF without any administration of contrast media or exposure to radiation.

Serial ASL also showed recovery from impaired CBF. Triple-H therapy has been widely performed, but the hypertension and hypervolaemia with such therapy may increase the risks of cardiac failure, electrolyte abnormality and cerebral oedema [1]. Hypertension and hypervolaemia therapy can be less intensive, if serial ASL shows improvement of CBF, although additional investigation is necessary to evaluate the therapeutic effects of serial ASL.

We focused on ROIs for the posterior part of the MCA territory in this study. This was because metallic artefacts derived from aneurysm clips severely affected CBF values for ROIs placed at the anterior part of MCA territory. The purpose of this study

was to diagnose vasospasm after SAH, so this selection was considered inevitable and we chose a feasible imaging protocol and processing method. However, several limitations to this study must be considered when interpreting the results. Serpiginous high signal was sometimes observed when labelled blood did not reach the capillary bed and remained in the artery, representing delayed artery transit artefacts [19]. Vasospasm occurs not only in the proximal artery segment, but also in the distal artery or even in intraparenchymal arterioles [20]. This increases cerebral circulation time [21] and causes artery transit artefacts in ASL. In this context, CBF measured by ASL may not represent the true CBF, but serial ASL is still a useful tool for detecting vasospasm, because delayed artery transit indicates delayed artery circulation.

Another limitation is that the symptom is likely to have developed on days 9-10. There has been no prospective study featuring vasospasm on ASL in the literature according to our knowledge. Therefore, we firstly focused on the visualization of cerebral ischemia caused by vasospasm on ASL. It might be more meaningful to set the day of ASL imaging as prior to day 9-10. However, the purpose of this study was to investigate visualization of vasospasm, and early detection and prediction of vasospasm would be another study. Additional study with more patients will be necessary to determine the lowest CBF and calculate diagnostic performance of serial ASL for

vasospasm

Another limitation is that ASL images were not coregistered to 3-dimensional (3D) anatomical images. Coregistration to 3D anatomical images is widely applied in image analysis [22], but 3D anatomical images were not obtainable due to the increased imaging time required conflicting with the need to minimise the time spent by ill patients in the MR unit. As we used ROI analysis, a small degree of misregistration may not have had a great effect on the results.

To increase the precision of perfusion quantification the signal evolution after arterial labeling needs to be sampled at more than two points in time [23]. Multi TI will be helpful for quantifying CBF, however, it takes longer imaging times for equivalent SNR [24]. Several reports demonstrated single TI is sensitive to identification of pathology because of its high sensitivity to delay [25,26]. Delayed arterial arrival time will lead to decrease of CBF on ASL, which will add some advantage for detection of vasospasm after aneurysmal SAH.

The last limitation is that posterior part of MCA territory provides a very small window for evaluation of perfusion differences. Because conventional angiography confirmed vasospasm of at the posterior trunk of MCA in all 4 symptomatic patients, we targeted posterior part of MCA. Additional comparison studies are necessary to evaluate

the entire brain perfusion after aneurysmal SAH.

In conclusion, single ASL revealed significant decreases in CBF for the posterior parts of the MCA territory in hemispheres with symptomatic vasospasm compared with asymptomatic hemispheres on days 9–10. Serial ASL detected a tendency towards CBF reduction related to vasospasm during the postoperative course of aneurysmal SAH.

## References

- 1 Bederson JB, Connolly ES, Jr., Batjer HH, et al. (2009) Guidelines for the management of aneurysmal subarachnoid hemorrhage: a statement for healthcare professionals from a special writing group of the Stroke Council, American Heart Association. *Stroke* 40:994-1025
- 2 Weidauer S, Lanfermann H, Raabe A, Zanella F, Seifert V, Beck J (2007) Impairment of cerebral perfusion and infarct patterns attributable to vasospasm after aneurysmal subarachnoid hemorrhage: a prospective MRI and DSA study. *Stroke* 38:1831-1836
- 3 Condette-Auliac S, Bracard S, Anxionnat R, et al. (2001) Vasospasm after subarachnoid hemorrhage: interest in diffusion-weighted MR imaging. *Stroke* 32:1818-1824
- 4 Ohtonari T, Kakinuma K, Kito T, Ezuka I, Kanazawa T (2008) Diffusion-perfusion mismatch in symptomatic vasospasm after subarachnoid hemorrhage. *Neurol Med Chir (Tokyo)* 48:331-336; discussion 336
- 5 Egge A, Sjöholm H, Waterloo K, Solberg T, Ingebrigtsen T, Romner B (2005) Serial single-photon emission computed tomographic and transcranial doppler

- measurements for evaluation of vasospasm after aneurysmal subarachnoid hemorrhage. *Neurosurgery* 57:237-242; discussion 237-242
- 6 Minhas PS, Menon DK, Smielewski P, et al. (2003) Positron emission tomographic cerebral perfusion disturbances and transcranial Doppler findings among patients with neurological deterioration after subarachnoid hemorrhage. *Neurosurgery* 52:1017-1022; discussion 1022-1014
- 7 Lysakowski C, Walder B, Costanza MC, Tramer MR (2001) Transcranial Doppler versus angiography in patients with vasospasm due to a ruptured cerebral aneurysm: A systematic review. *Stroke* 32:2292-2298
- 8 Deibler AR, Pollock JM, Kraft RA, Tan H, Burdette JH, Maldjian JA (2008) Arterial spin-labeling in routine clinical practice, part 1: technique and artifacts. *AJNR Am J Neuroradiol* 29:1228-1234
- 9 Luh WM, Wong EC, Bandettini PA, Hyde JS (1999) QUIPSS II with thin-slice T11 periodic saturation: a method for improving accuracy of quantitative perfusion imaging using pulsed arterial spin labeling. *Magn Reson Med* 41:1246-1254
- 10 Ogura T, Hida K, Masuzuka T, Saito H, Minoshima S, Nishikawa K (2009) An automated ROI setting method using NEUROSTAT on cerebral blood flow

SPECT images. *Ann Nucl Med* 23:33-41

- 11 DeLong ER, DeLong DM, Clarke-Pearson DL (1988) Comparing the areas under two or more correlated receiver operating characteristic curves: a nonparametric approach. *Biometrics* 44:837-845
- 12 Kumabe T, Higano S, Takahashi S, Tominaga T (2007) Ischemic complications associated with resection of opercular glioma. *J Neurosurg* 106:263-269
- 13 Rabinstein AA, Weigand S, Atkinson JL, Wijdicks EF (2005) Patterns of cerebral infarction in aneurysmal subarachnoid hemorrhage. *Stroke* 36:992-997
- 14 Ross N, Hutchinson PJ, Seeley H, Kirkpatrick PJ (2002) Timing of surgery for supratentorial aneurysmal subarachnoid haemorrhage: report of a prospective study. *J Neurol Neurosurg Psychiatry* 72:480-484
- 15 Sen J, Belli A, Albon H, Morgan L, Petzold A, Kitchen N (2003) Triple-H therapy in the management of aneurysmal subarachnoid haemorrhage. *Lancet Neurol* 2:614-621
- 16 Rordorf G, Koroshetz WJ, Copen WA, et al. (1999) Diffusion- and perfusion-weighted imaging in vasospasm after subarachnoid hemorrhage. *Stroke* 30:599-605
- 17 Alaraj A, Charbel FT, Amin-Hanjani S (2009) Peri-operative measures for



- treatment and prevention of cerebral vasospasm following subarachnoid hemorrhage. *Neurol Res* 31:651-659
- 18 Tanaka K, Minami H, Kota M, Kuwamura K, Kohmura E (2005) Treatment of cerebral vasospasm with intra-arterial fasudil hydrochloride. *Neurosurgery* 56:214-223; discussion 214-223
- 19 Chalela JA, Alsop DC, Gonzalez-Atavales JB, Maldjian JA, Kasner SE, Detre JA (2000) Magnetic resonance perfusion imaging in acute ischemic stroke using continuous arterial spin labeling. *Stroke* 31:680-687
- 20 Uhl E, Lehmberg J, Steiger HJ, Messmer K (2003) Intraoperative detection of early microvasospasm in patients with subarachnoid hemorrhage by using orthogonal polarization spectral imaging. *Neurosurgery* 52:1307-1315; discussion 1315-1307
- 21 Beck J, Raabe A, Lanfermann H, et al. (2006) Effects of balloon angioplasty on perfusion- and diffusion-weighted magnetic resonance imaging results and outcome in patients with cerebral vasospasm. *J Neurosurg* 105:220-227
- 22 Kiebel SJ, Ashburner J, Poline JB, Friston KJ (1997) MRI and PET coregistration--a cross validation of statistical parametric mapping and automated image registration. *Neuroimage* 5:271-279

- 23 Gunther M, Bock M, Schad LR (2001) Arterial spin labeling in combination with a look-locker sampling strategy: inflow turbo-sampling EPI-FAIR (ITS-FAIR). *Magn Reson Med* 46:974-984
- 24 Zaharchuk G, Do HM, Marks MP, Rosenberg J, Moseley ME, Steinberg GK (2011) Arterial spin-labeling MRI can identify the presence and intensity of collateral perfusion in patients with moyamoya disease. *Stroke* 42:2485-2491
- 25 Xie J, Gallichan D, Gunn RN, Jezzard P (2008) Optimal design of pulsed arterial spin labeling MRI experiments. *Magn Reson Med* 59:826-834
- 26 Zaharchuk G, Bammer R, Straka M, et al. (2009) Arterial spin-label imaging in patients with normal bolus perfusion-weighted MR imaging findings: pilot identification of the borderzone sign. *Radiology* 252:797-807

## Figure captions

### Fig. 1

ROI analysis was automatically performed for the normalised CBF based on vascular territories; the results of all ROIs were then analysed. Diagrams show ROIs of ACA, MCA (M2 anterior, M2 posterior), PCA, basal ganglia, thalamus, cerebellar hemisphere and brainstem on the ROI template

### Fig. 2

Box-and-whisker plot for  $CBF_{day9-10}$  and  $CBF_{i/c\_day9-10}$ . The three percentiles (25th, 50th, 75th) for ROIs of  $CBF_{day9-10}$  are 19.34, 22.63 and 25.21 mL/100 g/min for symptomatic hemispheres and 30.13, 35.76, and 43.60 mL/100 g/min for asymptomatic hemispheres, respectively ( $P<0.001$ ) (a). The three percentiles (25th, 50th and 75th) of  $CBF_{i/c\_day9-10}$  are 0.55, 0.6 and 0.79 for symptomatic hemispheres and 0.87, 1.01 and 1.19 for asymptomatic hemispheres, respectively ( $P<0.001$ ) (b)

### Fig. 3

Box-and-whisker plot for CBF with serial ASL. The three percentiles (25th, 50th, 75th) for ROIs of CBF are 41.99, 49.42 and 55.90 mL/100 g/min for  $CBF_{day1-2}$ ,

33.70, 41.13, and 48.75 mL/100 g/min for CBF<sub>day4-7</sub>, 29.67, 36.26 and 45.79 mL/100 g/min for CBF<sub>day9-10</sub>, and 37.87, 40.26, and 53.59 mL/100 g/min for CBF<sub>day13-21</sub>. *P* values are less than 0.05 except between CBF<sub>day4-7</sub> and CBF<sub>day13-21</sub> (*P*=0.849). A gradual CBF reduction is observed from CBF<sub>day1-2</sub> to CBF<sub>day9-10</sub>, and recovery of CBF on CBF<sub>day13-21</sub> to nearly equal to CBF<sub>day4-7</sub> is observed

#### Fig. 4

ROC analysis for single time-point ASL revealed that AUCs of CBF<sub>day9-10</sub> and CBF<sub>i/c\_day9-10</sub> are 0.95 and 0.89. This indicates that CBF<sub>day9-10</sub> is a better parameter for predicting CBF reduction than CBF<sub>i/c\_day9-10</sub>. The optimal cut-off for CBF<sub>day9-10</sub> is 26.9 mL/100 g/min (sensitivity, 90.38%; specificity, 93.89%; PPV, 46.53%; NPV, 99.40%)

#### Fig. 5

ROC analysis for serial ASL measurements shows that AUCs of CBF<sub>day9-10</sub>, CBF<sub>day9-10/day1-2</sub> and CBF<sub>i/c\_day9-10</sub> are 0.93, 0.87 and 0.86, respectively. Optimal cut-offs for CBF<sub>day9-10</sub> are 26.9 mL/100 g/min (sensitivity, 90.38%; specificity, 92.31%; PPV, 59.49%; NPV, 98.71%)

## Fig. 6

A 67-year-old woman with symptomatic vasospasm (Case 15). Clipping for the right IC–PC aneurysm was performed on day 0. The patient had been conscious without motor weakness after surgery until day 6. Left-sided hemiplegia, sensory disturbance and hemispatial neglect appeared on day 7. ASL immediately after the occurrence of these symptoms revealed decreased CBF in the right MCA territory, particularly in the distal slices (upper row) (a). Conventional angiography revealed vasospasm in the M1 segment of the right MCA. Repeated endovascular treatment was performed and temporal improvement of MCA stenosis and paralysis was achieved, but left-sided hemiparalysis remained. Serial ASL measurements show gradual decreases in CBF even before the onset of symptoms and increasing hyperintensity on DWI (lower row) (a). A propensity towards a relative CBF decrease is seen in distal slices (b). Fluctuating CBF is shown on the left side, and slight CBF decrease is shown in distal slices on day 8 (c). Note that DWI was not obtained for days 4 and 6. Proximal slices are displayed in black and distal slices in grey

## Fig. 7

A 77-year-old woman with symptomatic vasospasm (Case 17). Clipping for

right IC–PC aneurysm was performed on day 0. She had been well with no motor weakness except mild drowsiness until day 8. Left-sided hemiplegia and sensory disturbance occurred on day 9. ASL immediately after the occurrence of symptoms revealed decreased CBF in the right MCA territory, particularly in distal slices (upper row) (a). Conventional angiography revealed vasospasm in the M2 segment of the right MCA. Repeated endovascular treatment was performed, achieving a temporary improvement in paralysis. Unfortunately, left-sided hemiplegia deteriorated between days 10 and 13 and MR imaging was not performed during this interval. DWI (lower row) shows a hyperintense area in the posterior part of the right MCA territory on day 13 (a). Serial ASL measurements show gradual CBF decreases even before symptom onset and a propensity toward a relative CBF decrease in the distal slices (b). A slight CBF decrease is shown on the left side (c). Proximal slices are displayed in black and distal slices in grey

# Fig. 8

An asymptomatic 65-year-old woman (Case 12). Emergency endovascular coiling for basilar aneurysm was performed on day 0. She had been under sedation with spinal drainage for SAH. After gradual recovery from drowsiness, no apparent

neurological focal deficits were identified during the postoperative course. ASL shows no apparent decrease in CBF (upper row) and DWI (lower row) reveals no abnormalities (a). Serial ASL shows a mild CBF decrease around day 9, but to no less than 30 mL/100 g/min (b, c). Proximal slices are displayed in black and distal slices in grey

Table  
1 The characteristics of the patients

Case	Sex	Age	Operation	Aneurysm	H&K	WFNS	Fisher	Symptomatic vasospasm	ASL measurement
1	F	37	coiling	BA	IV	IV	III	no	single time-point
2	F	73	clipping	rt MCA	III	II	III	no	single time-point
3	F	55	clipping	lt. IC-PC	III	II	III	no	single time-point
4	F	70	clipping	lt. IC-PC	III	II	III	no	single time-point
5	F	62	coiling	Acom	III	II	III	no	single time-point
6	M	51	clipping	Acom	III	II	III	no	single time-point
7	F	78	clipping	A2-3	III	IV	III	no	single time-point
8	F	62	clipping	rt. MCA	III	II	III	no	single time-point
9	F	58	clipping	Acom	III	II	III	no	single time-point
10	M	68	clipping	rt. IC-PC	IV	IV	III	no	serial
11	F	69	coiling	BA	I	I	II	no	serial
12	F	65	coiling	BA	III	II	III	no	serial
13	F	69	clipping	lt. IC-PC	III	II	II	no	serial
14	F	54	clipping	lt. AChA	III	II	III	yes	serial
15	F	67	clipping	rt. IC-PC	III	II	III	yes	serial
16	M	39	clipping	Acom	III	II	III	yes	serial
17	M	77	clipping	rt. IC-PC	III	II	III	yes	serial
18	F	66	clipping	rt. IC-PC	III	IV	III	no	serial

Abbreviations: AChA = Anterior choroidal artery, Acom = anterior communicating artery,  
BA = basilar artery, IC-PC = internal carotid - posterior communicating artery,



MCA = middle cerebral artery

H&K = Hunt and Kosnik scale, WFNS = World Federation of Neurosurgeons grading system,

Fisher = Fisher SAH CT grading scale

Table 2  $P$  values among CBF<sub>day1-2</sub>, CBF<sub>day4-7</sub>, CBF<sub>day9-10</sub> and CBF<sub>day13-21</sub>.

	CBF <sub>day1-2</sub>	CBF <sub>day 4-7</sub>	CBF <sub>day 9-10</sub>	CBF <sub>day 13-21</sub>
CBF <sub>day1-2</sub>				
CBF <sub>day 4-7</sub>	<0.001			
CBF <sub>day 9-10</sub>	<0.001	0.006		
CBF <sub>day 13-21</sub>	<0.001	0.849	<0.001	

$P$  values among CBF<sub>day1-2</sub>, CBF<sub>day4-7</sub>, CBF<sub>day9-10</sub> and CBF<sub>day13-21</sub> were shown. All  $P$

values were less than 0.05 except for CBF<sub>day4-7</sub> compared with CBF<sub>day13-21</sub>

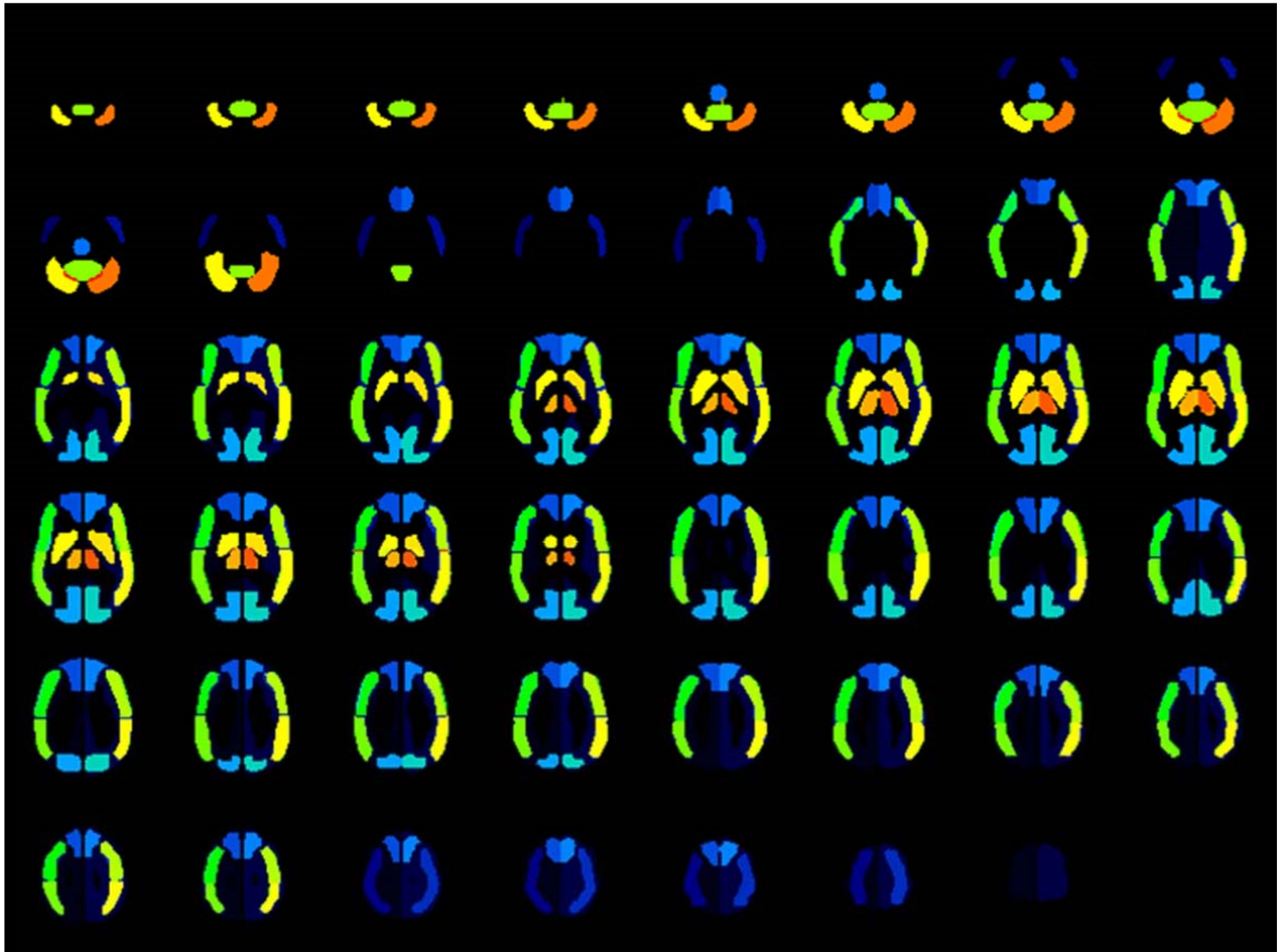

Fig. 1

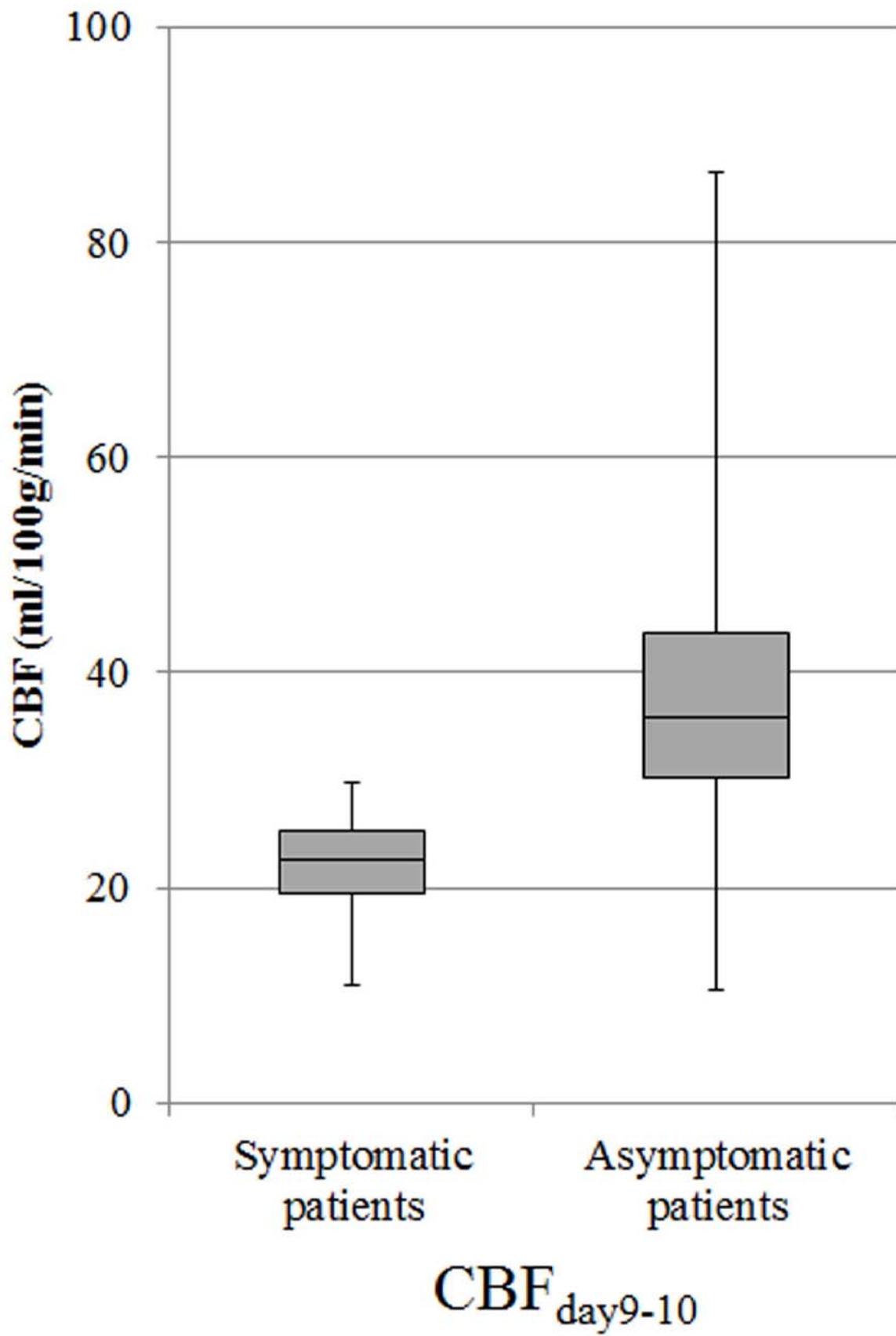

Fig. 2(a)

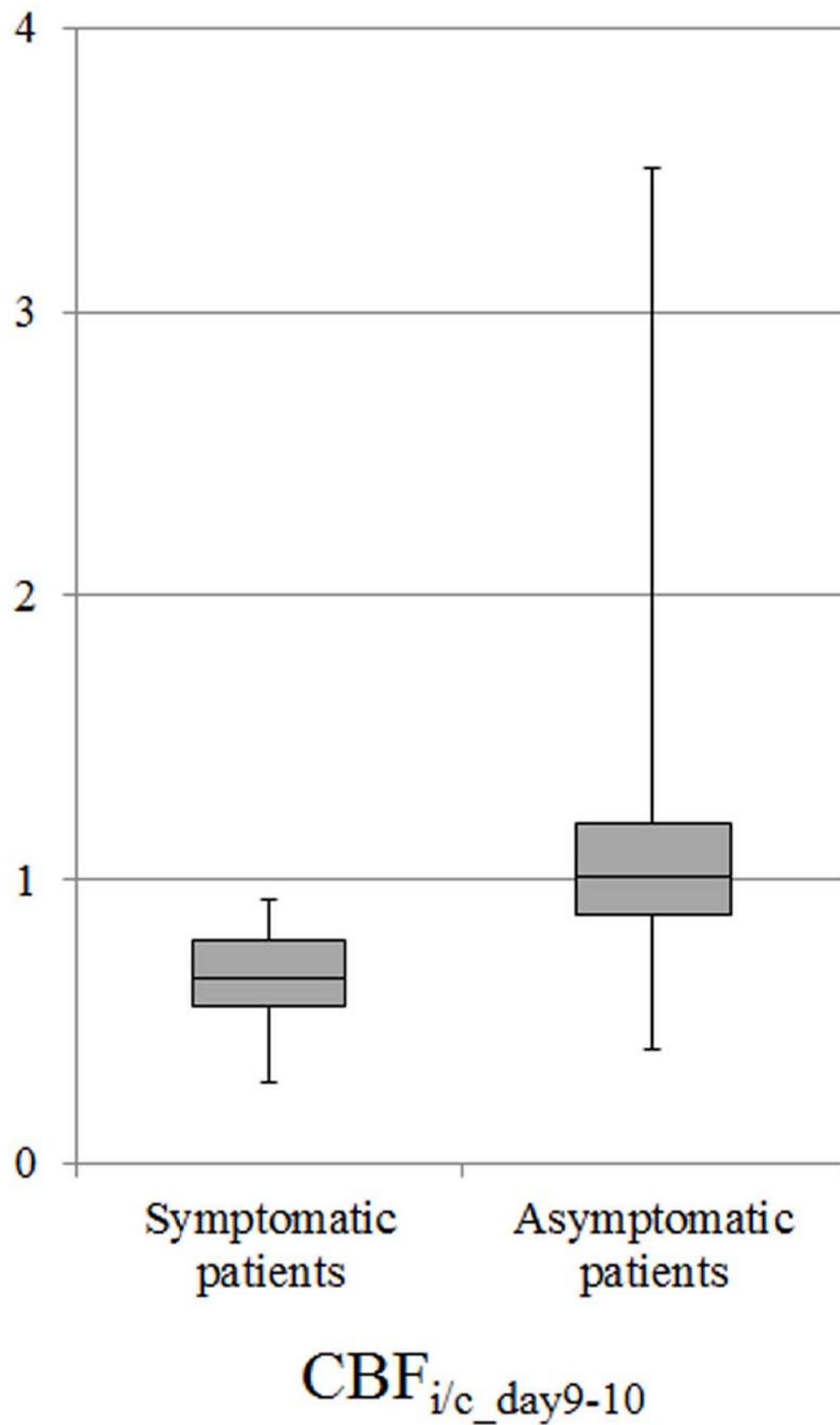

Fig. 2(b)

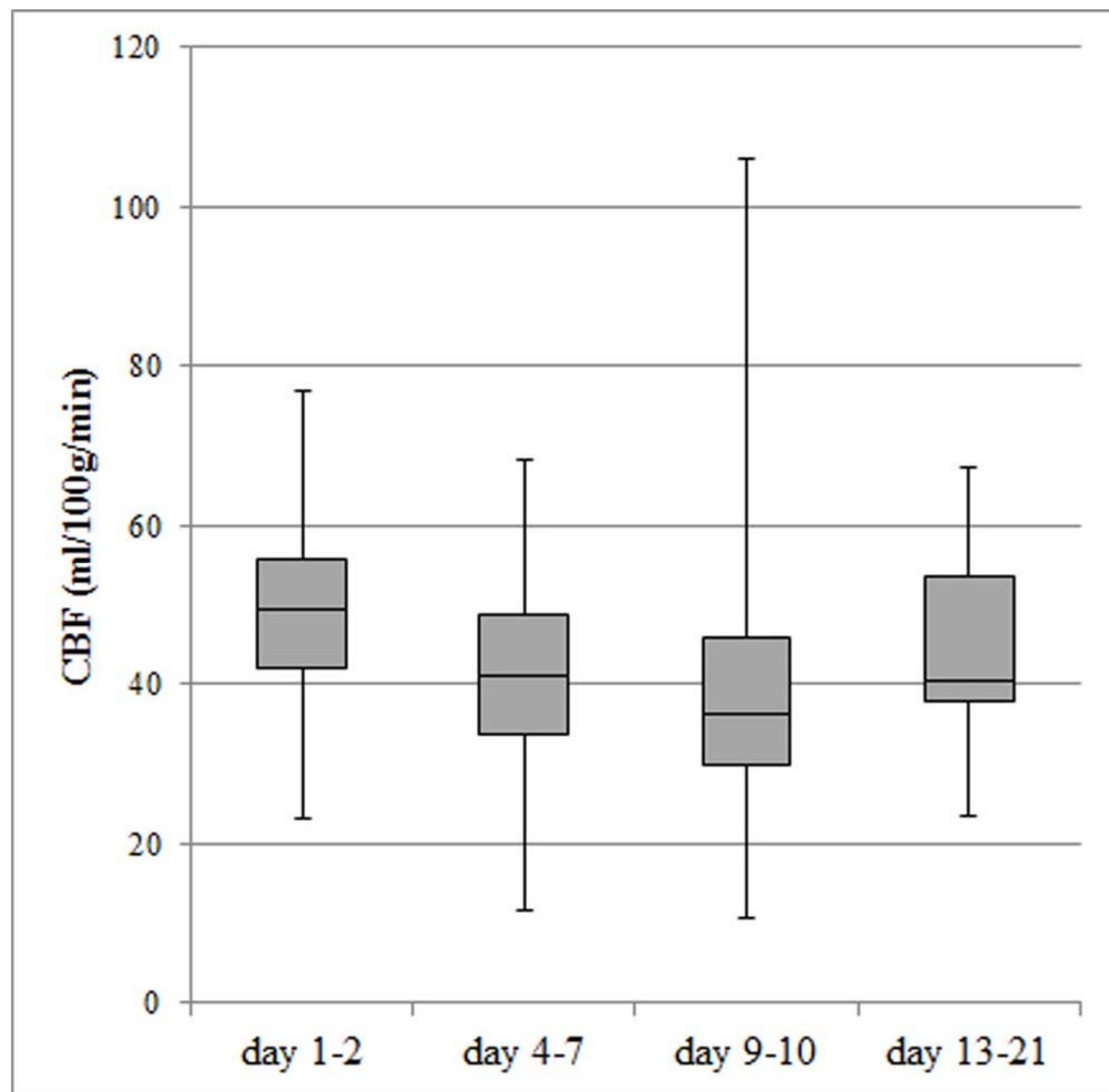

Fig. 3

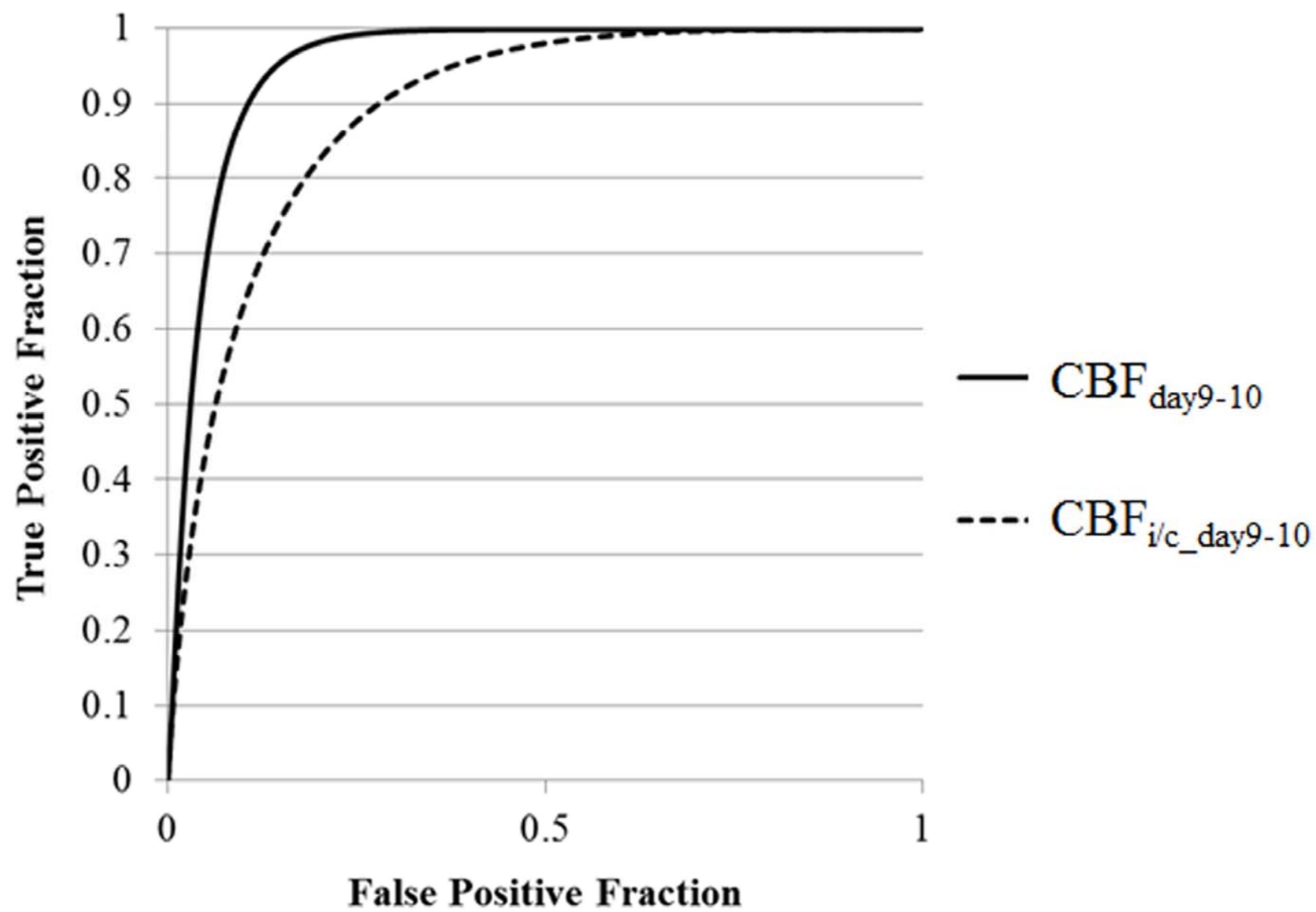

Fig. 4

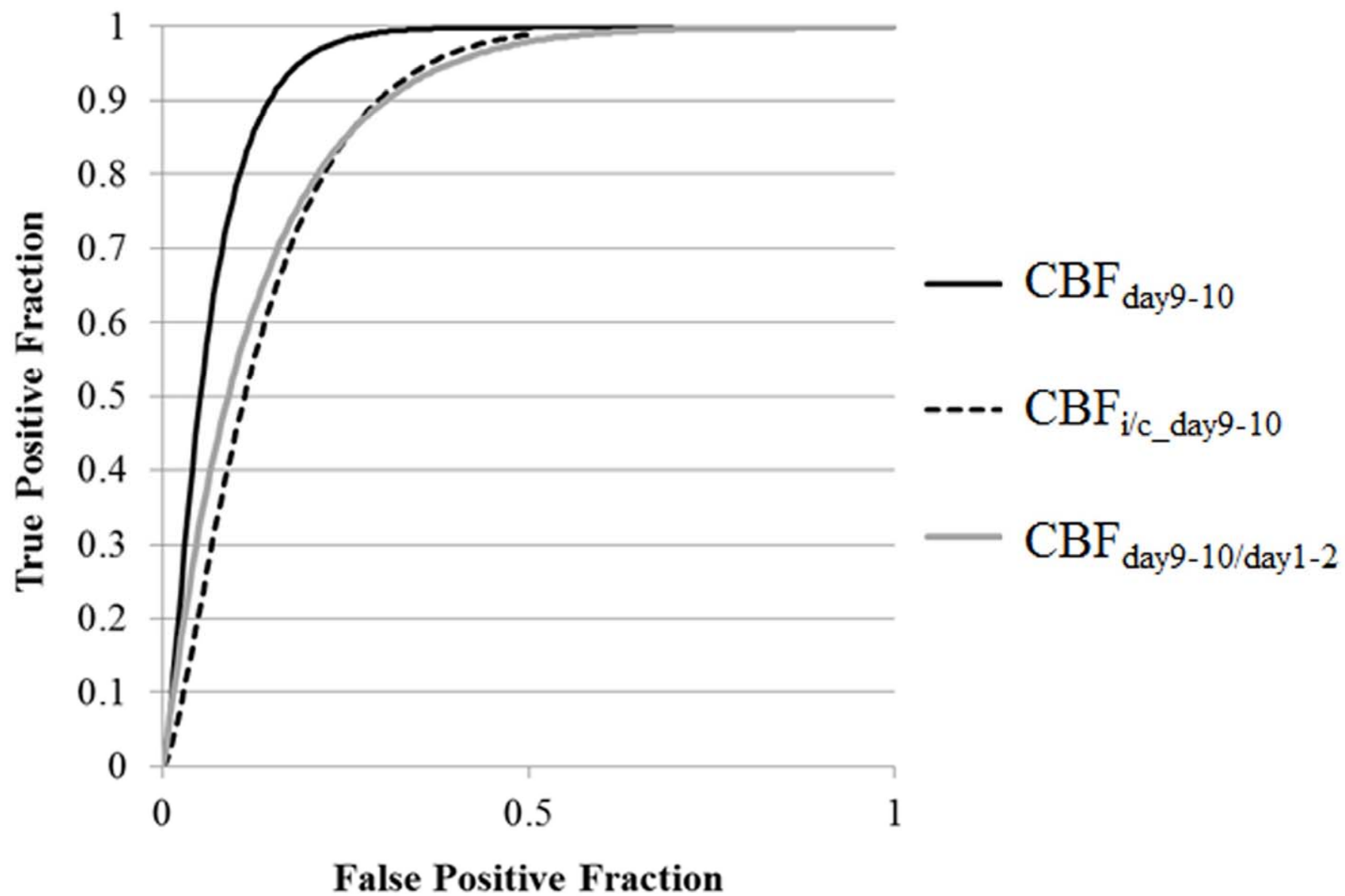

Fig. 5



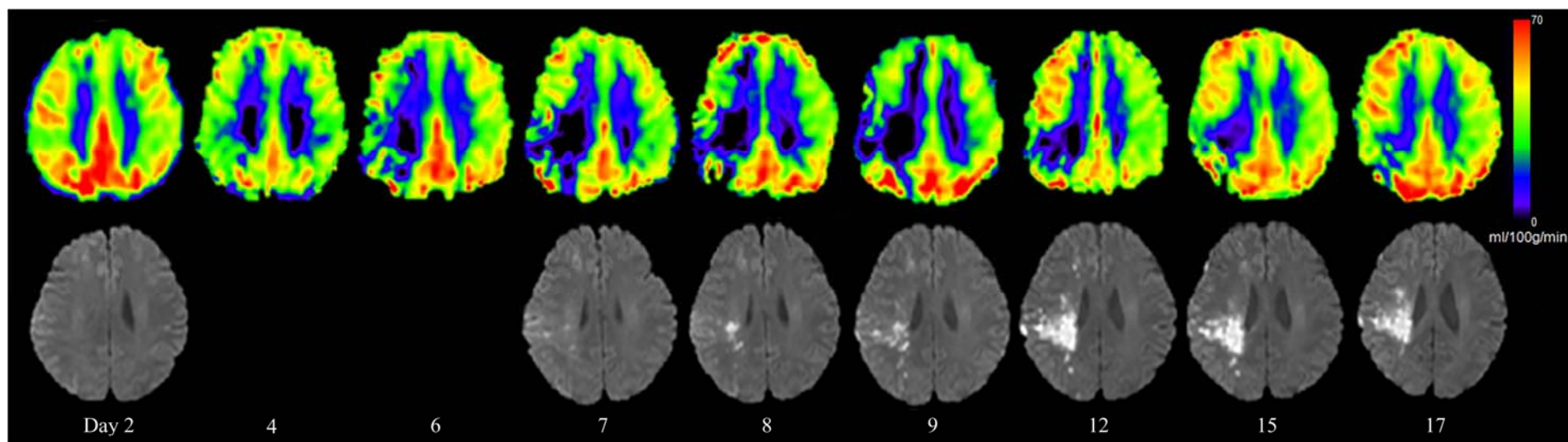

Fig. 6(a)

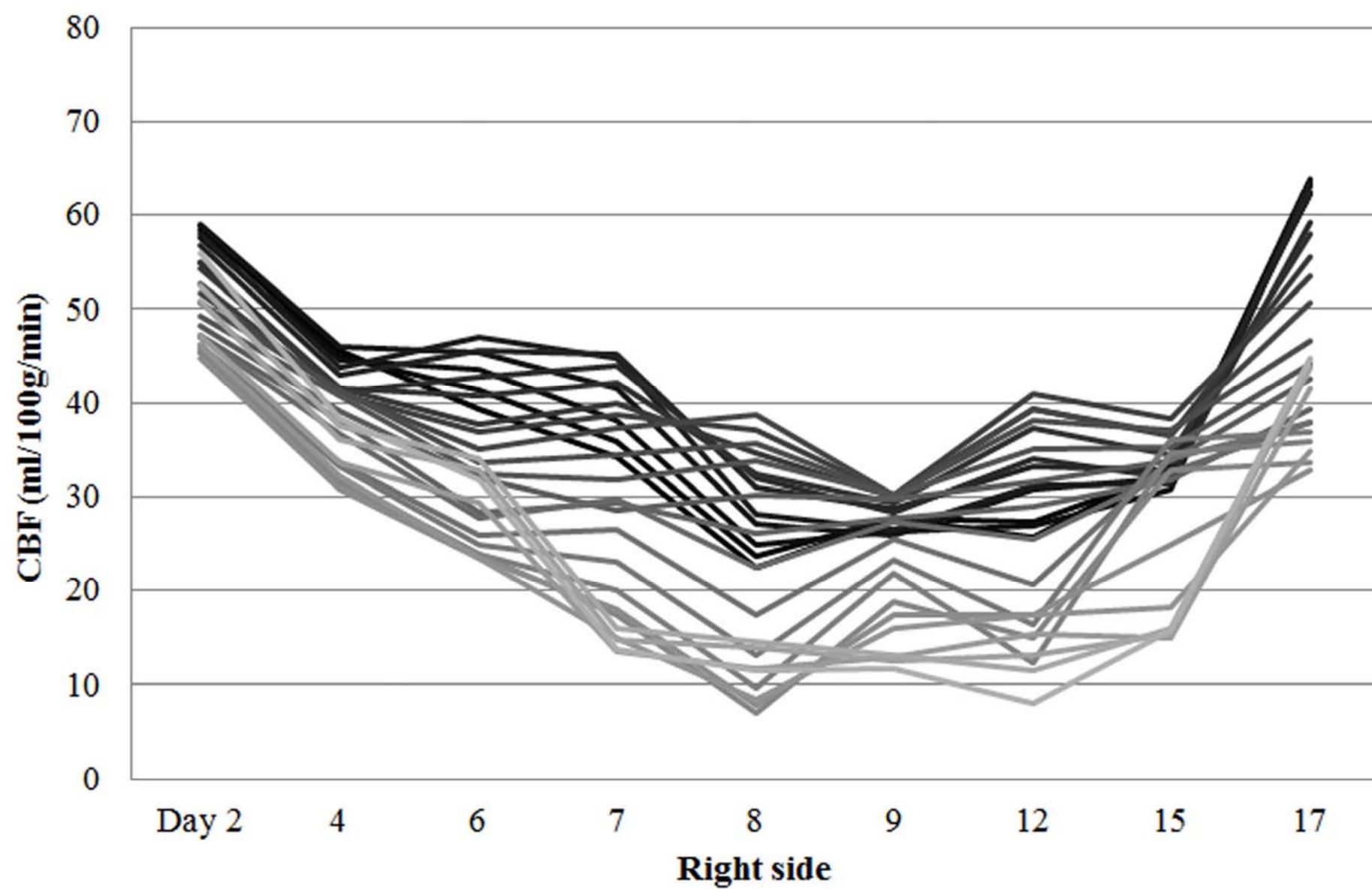

Fig. 6(b)

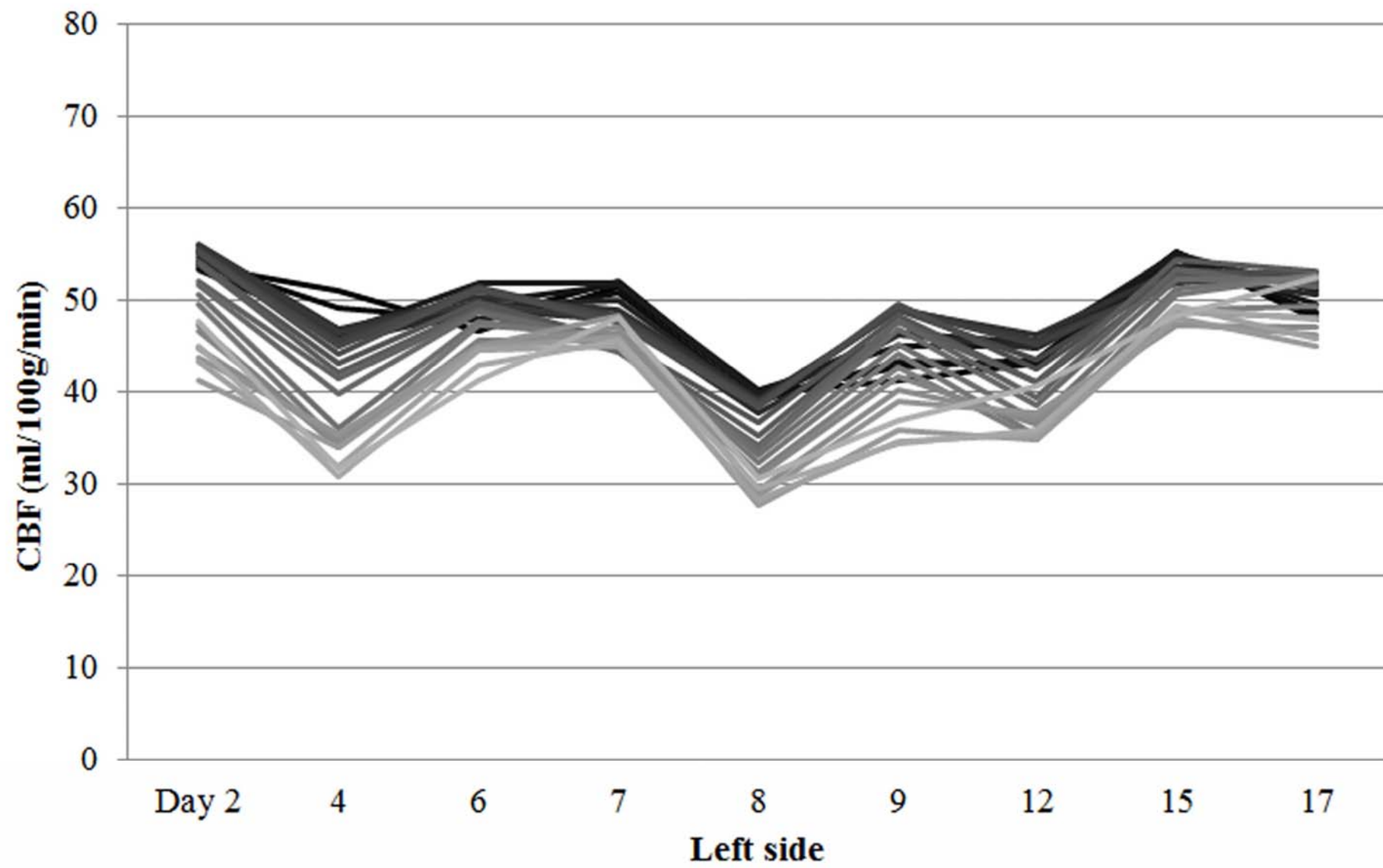

Fig. 6(c)

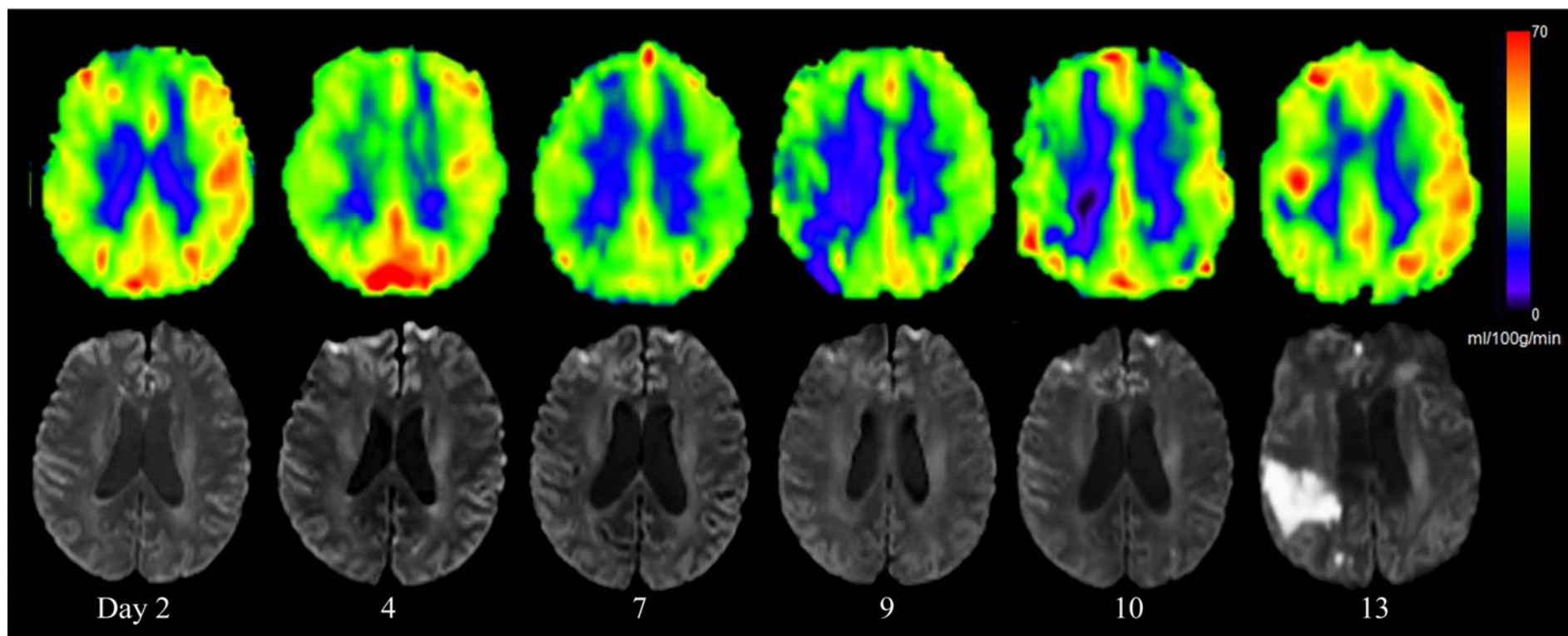

Fig. 7(a)

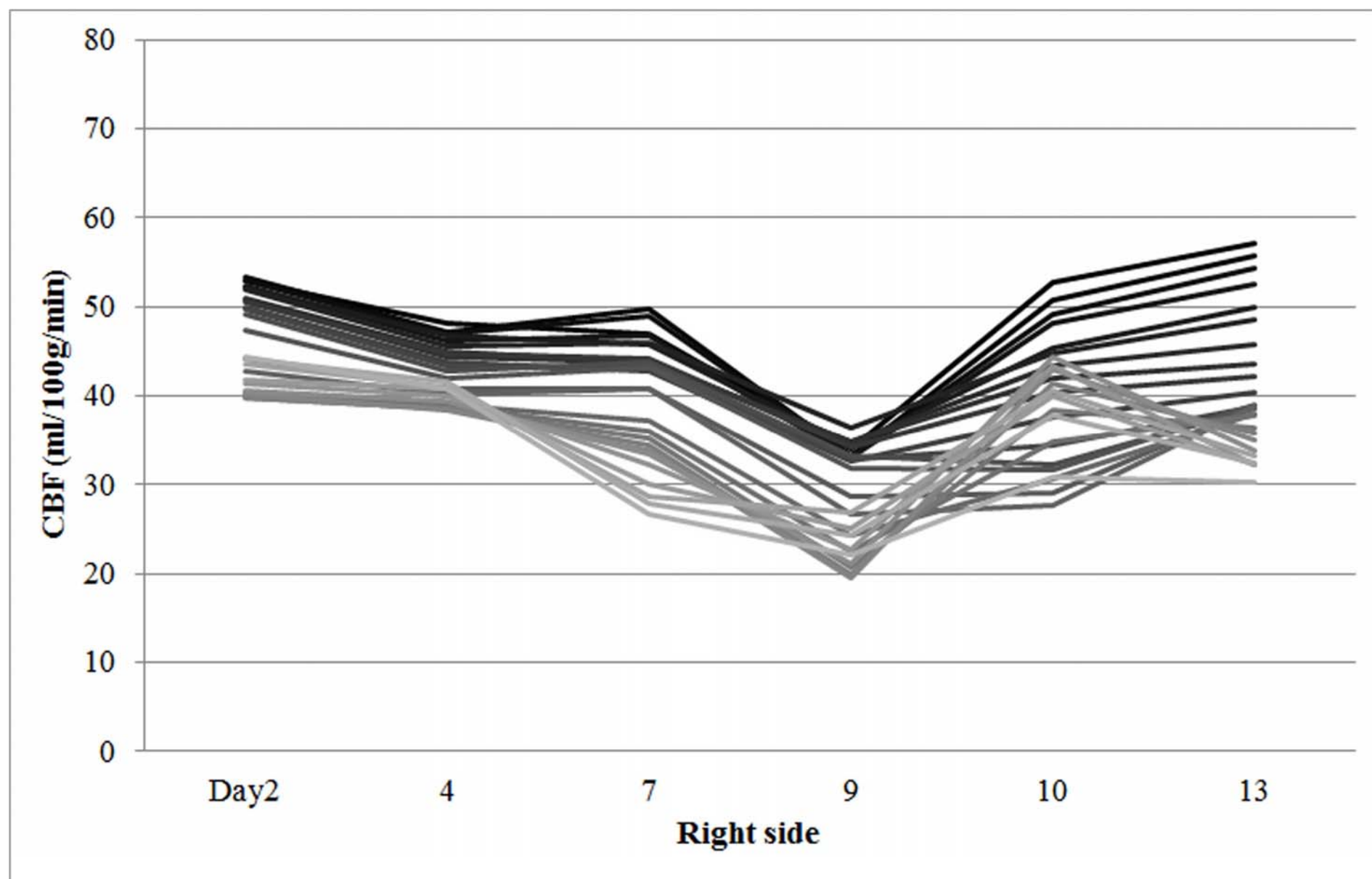

Fig. 7(b)

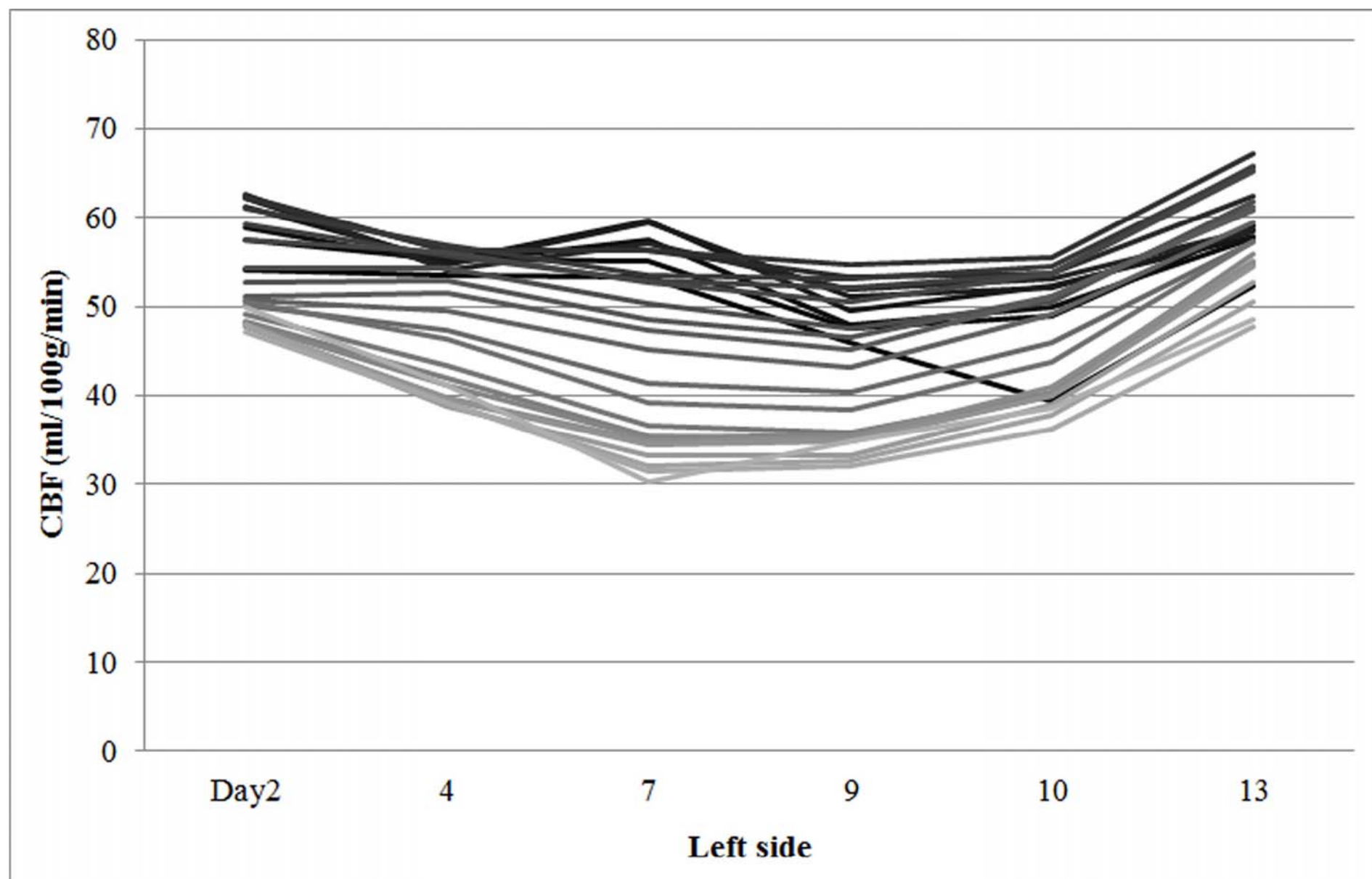

Fig. 7(c)



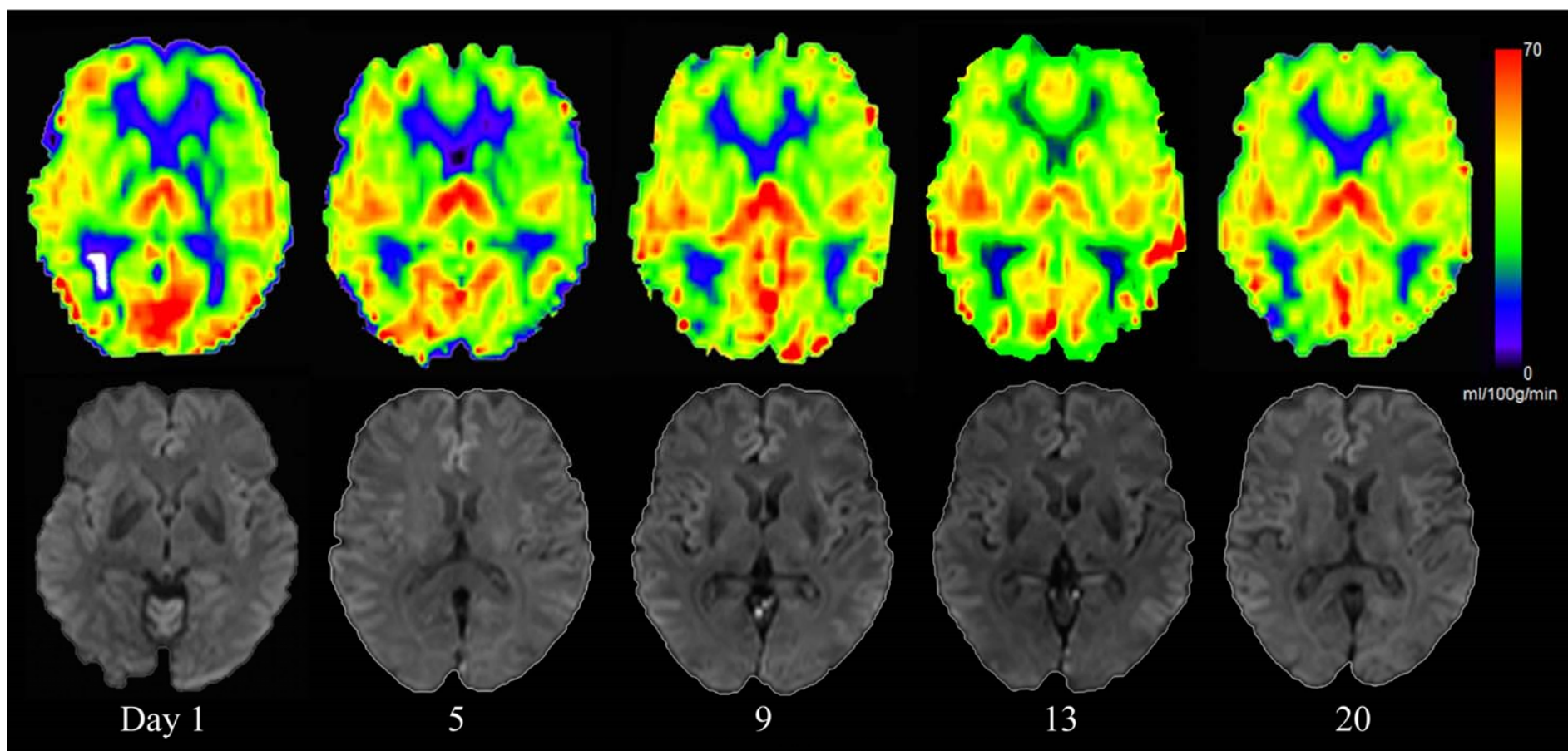

Fig. 8(a)

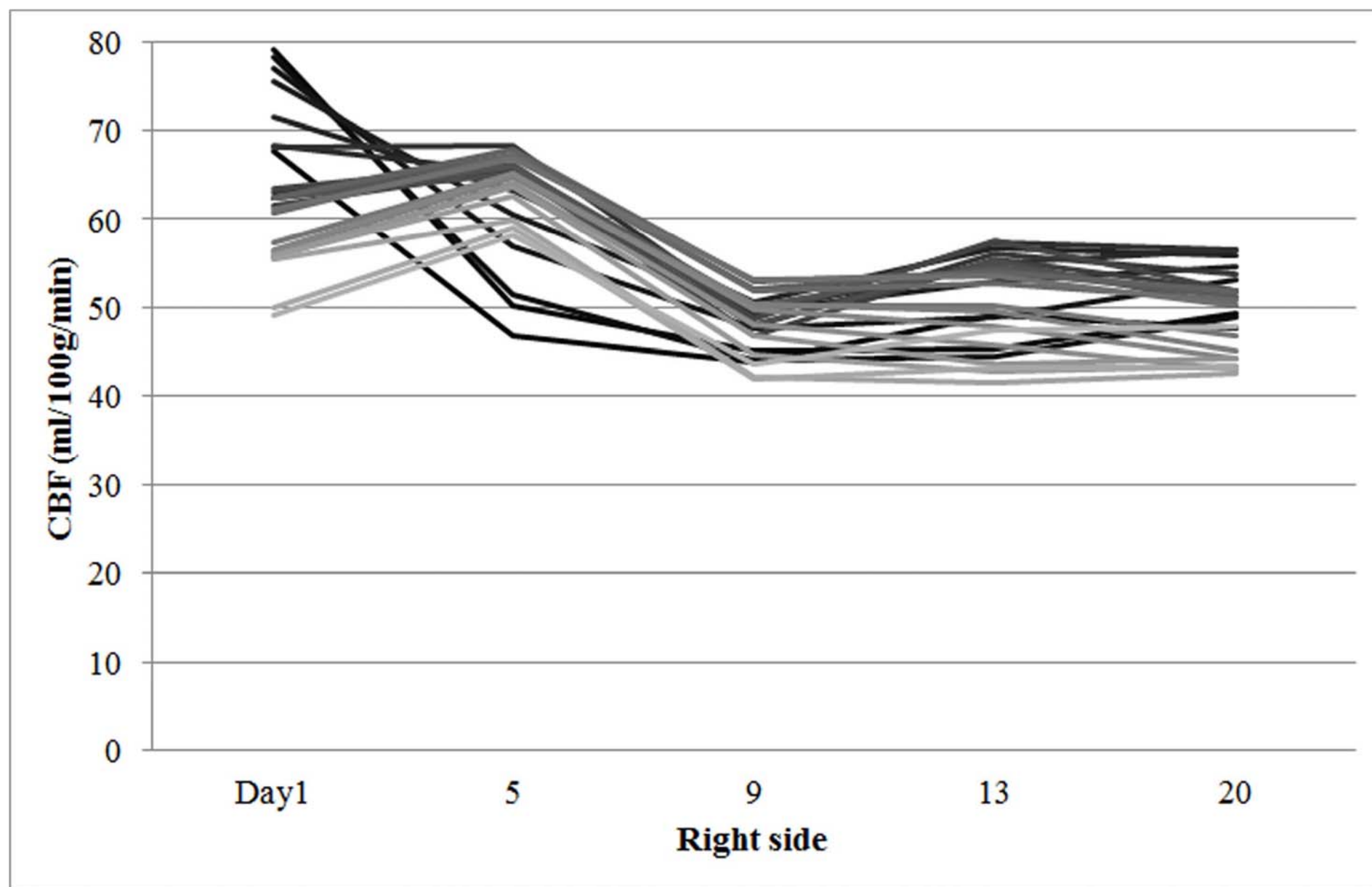

Fig. 8(b)



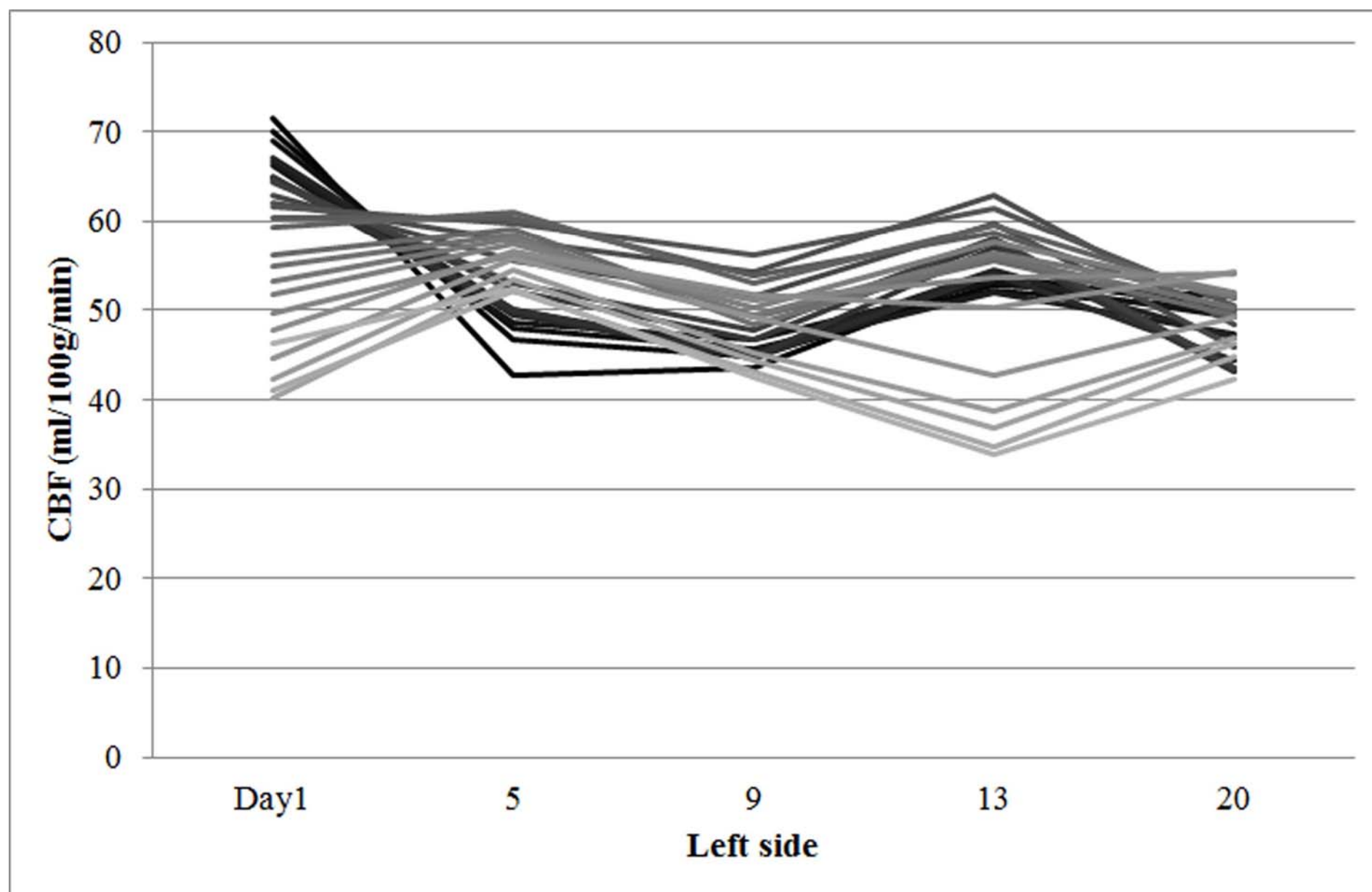

Fig. 8(c)