



TITLE:

# A case of maxillary sarcoma in a chimpanzee (*Pan troglodytes*).

AUTHOR(S):

Fujisawa, M; Udono, T; Nogami, E; Hirosawa, M;  
Morimura, N; Saito, A; Seres, M; ... Hirata, S;  
Tsuruyama, T; Matsubayashi, K

CITATION:

Fujisawa, M ...[et al]. A case of maxillary sarcoma in a chimpanzee (*Pan troglodytes*).. *Journal of medical primatology* 2014, 43(2): 111-114

ISSUE DATE:

2014-04

URL:

<http://hdl.handle.net/2433/199614>

RIGHT:

This is the peer reviewed version of the following article: Fujisawa, M., Udono, T., Nogami, E., Hirosawa, M., Morimura, N., Saito, A., Seres, M., Teramoto, M., Nagano, K., Mori, Y., Uesaka, H., Nasu, K., Tomonaga, M., Idani, G., Hirata, S., Tsuruyama, T. and Matsubayashi, K. (2014), A case of maxillary sarcoma in a chimpanzee (*Pan troglodytes*). *Journal of Medical Primatology*, 43: 111–114, which has been published in final form at <http://dx.doi.org/10.1111/jmp.12086>. This article may be used for non-commercial purposes in accordance with Wiley Terms and Conditions for Self-Archiving.; This is not the published version. Please cite only the published version.; この論文は出版社版ではありません。引用の際には出版社版をご確認ください。

1    **A case of maxillary sarcoma in a chimpanzee (*Pan troglodytes*)**

2    Michiko Fujisawa<sup>1,2</sup>, Toshifumi Udono<sup>1</sup>, Etsuko Nogami<sup>1</sup>, Mari Hirosawa<sup>1</sup>, Naruki Morimura<sup>1</sup>,

3    Aya Saito<sup>1</sup>, Michael Seres<sup>3</sup>, Migaku Teramoto<sup>1</sup>, Kunitoshi Nagano<sup>1</sup>, Yusuke Mori<sup>1</sup>, Hirosuke

4    Uesaka<sup>1</sup>, Kazuyo Nasu<sup>1</sup>, Masaki Tomonaga<sup>3</sup>, Gen'ichi Idani<sup>1</sup>, Satoshi Hirata<sup>3</sup>, Tatsuaki

5    Tsuruyama<sup>4</sup>, Kozo Matsubayashi<sup>2</sup>

6

7    1. Kumamoto Sanctuary, Wildlife Research Center, Kyoto University, Uki, Kumamoto,

8    Japan

9    2. Center for Southeast Asian Studies, Kyoto University, Kyoto, Kyoto, Japan

10   3. Primate Research Institute, Kyoto University, Inuyama, Aichi, Japan

11   4. Department of Diagnostic Pathology, Kyoto University Hospital, Kyoto, Kyoto, Japan

12

13   Acknowledgments of funding

14   This study was financially supported by MEXT (20002001, 20040001, 22659141) and WISH Grant and

15   Human Evolution Grant to the Primate Research Institute, Kyoto University.

16

17   Corresponding author: Michiko Fujisawa

18   Center for Southeast Asian Studies, Kyoto University

19   46, Shimoadachi-cho, Yosida, Sakyo-ku, Kyoto-shi, Kyoto 606-8501, Japan

20 Tel: 075-753-7302,

21 Fax: 075-753-7350,

22 E-mail: mfujisaw@cseas.kyoto-u.ac.jp

23

24 Running Title

25 A case of maxillary sarcoma in a chimpanzee.

26

27 Total numbers of figure

28 2

29

30 Key Words

31 ape, malignant neoplasm, aging, care

32

33

34 Abstract

35 Oral malignancy is rare in chimpanzees. A 34-year-old female chimpanzee (*Pan troglodytes*) at Kumamoto

36 Sanctuary, Japan had had developed it. Treatment is technically difficult for chimpanzees while malignant

37 neoplasm is seemingly rising in captive populations. Widespread expert discussion, guidelines for

38 treatment, especially for great apes in terminal stages is urgently needed.

39

## 40 Case Report

41 Genetically chimpanzees are the closest living relatives of human. We were diverged almost 7 millions  
42 years ago, and the changes in disease conditions could have occurred in conjunction with evolutionary  
43 changes. As our life expectancies increased, the later-onset diseases such as malignant neoplasm,  
44 arteriosclerotic diseases, and dementia have also increased, thus, becoming a serious issue. These diseases  
45 are dependent on the lifestyle and aging; they could be referred to as age-dependent diseases.

46 In contrast, very little is known about the nature of age-dependent diseases in chimpanzees. The  
47 question remains whether the age-dependent diseases are exclusively human, or simply undiagnosed in  
48 chimpanzees. For example, malignancy is extremely rare in chimpanzees [4]. Previous studies have shown  
49 only few examples of such diseases in chimpanzees [2, 5].

50 This is the first report of oral sarcoma in a chimpanzee. The case occurred in an estimated 34-year-old  
51 wild born female. She was utilized in hepatitis C virus (HCV) infection research at another facility  
52 between 1979 and 1987. Persistent HCV infection was observed without other specific notations.

53 The subject's right cheek had started swelling in February 2011. We suspected bacterial infection of the  
54 dental root. Antibiotics were administered; however, no improvement was observed (Figure 1). Blood  
55 analysis showed slight increases in white-blood-cell, C-reactive protein, and  $\gamma$ -glutamyl  
56 transpeptidase levels and decrease in albumin level. No other noteworthy observations were made. Her  
57 weight was 43 kg.

Figure 2 shows histopathological image of the lesion. Abnormal undifferentiated cells including spindle cells and adipose-like cells proliferated papillary or focally. Increased N/C ratio and multiple images of mitosis showed this tumor was highly malignant. By immunohistological stain, vimentin was positive, cytokeratine was partially slightly positive. On X-ray examination maxilla invasion was identified, however, no pulmonary metastasis could be observed. Cervical lymph nodes were not swollen.

The common treatment for sarcoma in humans is mainly surgical resection with radiation or chemotherapy. In this case, because extensive resection was required, the reconstruction of the oral cavity must be considered. Surgical resection and radiation could not be options due to technical difficulties. Chemotherapy was avoided as the side effects were thought to be too severe in proportion to the potential results. It was also difficult to give her injection due to risking anesthesia on a daily basis. A conservative palliative treatment was chosen instead during the remaining progression of the disease.

The tumor reached the end of hard palate, began to construct the pharynx. However, food intake was still achieved by altering the texture of food. A timetable was created incorporating contact time with other chimpanzees, with staffs, and time spent alone. Gradually, the time spent being recumbent increased, however, she would still rise to interact with staff. Breathing difficulty appeared except when lying on her right side. On August 15, she had eventually attempted to roll over and reached with her arms and legs out to staff. She died at 9:30 am on August 17. Euthanasia was debated during the course, but was not performed because she was still able to ingest food and did not appear to be in great distress.

When she died her weight was 26 kg. Pathological autopsy showed that the tumor had already invaded

77 her maxilla. The mass had protruded into the oral cavity, and it was largely necrotic and ulcerated but the  
78 tumor had not yet progressed into the orbital cavity. Despite the tumor extended almost to cover the entire  
79 palate it did not reach the pharynx. The mandible and cervical lymph nodes were largely swollen and the  
80 right cervical lymph nodes entwined the carotid artery. Multiple metastatic lesions were identified in  
81 lymph nodes of the pulmonary hilum and of posterior mediastinum, in lungs, and in diaphragm. The right  
82 lung showed poor aeration with the lower lung atelectasis. No pleural effusion was observed. No  
83 intraperitoneal spread was detected.

84 Pathological diagnosis: (1) maxillary sarcoma with multiple metastases, (2) respiratory failure due to  
85 metastases.

86 There are very few reports of malignant tumors in chimpanzees. Till recently, a number of hypotheses  
87 have been raised, including claims that malignant tumors are simply remain undiagnosed [5] or that  
88 because apoptosis suppression difference between human and chimpanzees, there is a known relationship  
89 between suppression of apoptosis and increased risk of the onset of malignancy [3][12]. Recent studies  
90 also have shown multiple genetic differences associated with malignancies [1, 8, 14, 15]. From these  
91 findings, it is now understood that currently, there are very few identified genetic predispositions for  
92 malignant neoplasm in chimpanzees.

93 The ratio that of chimpanzees actually reaches an advanced age is low [9]. Although the frequency of  
94 occurrence of malignancy because of gene restoration anomalies increases with aging, the frequency of  
95 malignancy remains low in chimpanzees due to the shorter lifespan. This can be a possible explanation for

96 the minimal number of age-related diseases that are observed in chimpanzees.

97 The case subject had persistent HCV infection. In humans, oral squamous-cell carcinoma is considered  
98 as a complication of HCV infection [7, 10, 11, 13]. Chimpanzees with a history of being utilized in  
99 hepatitis research are numerous in Japan and in several countries, including USA. Although cases of  
100 hepatic carcinoma have been reported, thus far there have been no reports of oral malignancy.

101 As outlined above, the possibility is that HCV infection is partially responsible for the oral sarcoma.  
102 Since the subject was not young, the potential for gene restoration mistakes to occur at a higher rate along  
103 with advancement in age must also be taken into consideration.

104 Noteworthy, that the subject was able to ingest food orally till the end; further, pain did not seem to  
105 appear. The subject was able to live out the remainder of her life in relative comfort during the terminal  
106 phase of the disease due to devoted staff until her very last day. The actual treatment of a chimpanzee  
107 during the terminal phase of disease may be decided on a case-to-case basis. The number of aging  
108 chimpanzees in captivity is increasing, and so we have to consider the need for terminal care cases will  
109 also increase. Therefore, we think the necessity for a widespread discussion, regarding these issues is  
110 inevitable among other chimpanzee holding facilities.

111

## 112 ACKNOWLEDGMENTS

113 We thank Drs Yasunori Sumi and Zenzo Isogai of National Center for Geriatrics and  
114 Gerontology Hospital for providing valuable suggestion on treating malignanct tumor in oral

115 cavity and skin. This study was financially supported by the following grants: MEXT  
116 20002001, 20040001, 22659141, and WISH Grant and Human Evolution Grant to the Primate Research  
117 Institute, Kyoto University.

118

## 119 References

- 120 1) Ahmed J, Günther S, Möller F, Preissner R. A structural genomics approach to the regulation of  
121 apoptosis: chimp vs. human. *Genome Inform* 2007; 18: 22-34.
- 122 2) Amyx HL, Salazar AM, Newsome DA, Gibbs CJ Jr, Gajdusek DC: Nasopharyngeal carcinoma with  
123 intracranial extension in a chimpanzee. *J Am Vet Med Assoc* 1982; 181: 1425-1426.
- 124 3) Arora G, Polavarapu N, McDonald JF. Did natural selection for increased cognitive ability in humans  
125 lead to an elevated risk of cancer? *Med Hypotheses* 2009; 73: 453-456.
- 126 4) Bailey J: An examination of chimpanzee use in human cancer research. *Alter Lab Anim* 2009; 37:  
127 399-416.
- 128 5) Brown SL, Anderson DC, Edward J. Dick Jr., Rodolfo G-M, AnaPatricia G, Gene BH. Neoplasia in the  
129 Chimpanzee. (*Pan spp.*) *J Med Primatol.* 2009; 38: 137-144.
- 130 6) Carrozzo M. Oral diseases associated with hepatitis C virus infection. Part 1: sialadenitis and salivary  
131 glands lymphoma. *Oral Dis* 2008; 14: 123-130.
- 132 7) Carrozzo M. Oral diseases associated with hepatitis C virus infection. Part 2: lichen planus and other  
133 diseases. *Oral Dis* 2008; 14: 217-228.



- 134 8) Calarco JA, Xing Y, Cáceres M, Clarco JP, Xiao X, Pan Q, Lee C, Preuss TM, Blencowe BJ. Global  
135 analysis of alternative splicing differences between humans and chimpanzees. *Genes dev* 2007; 21:  
136 2963-2975.
- 137 9) Finch CE. Evolution of the human lifespan and disease of aging: role of infection, inflammation, and  
138 nutrition. *Proc Natl Acad Sci* 2010; 107: 1718-1724.
- 139 10) Gandolfo S, Richiardi L, Carrozzo M, Broccoletti R, Carbone M, Pagano M, Vestita C, Rosso S,  
140 Merletti F. Risk of oral squamous cell carcinoma in 402 patients with oral lichen planus: a follow-up  
141 study in an Italian population. *Oral Oncol* 2004; 40: 77-83.
- 142 11) Grossmann SM, Teixeira R, de Aguiar MC, de Moura MD, do Carmo MA. Oral mucosal conditions in  
143 chronic hepatitis C Brazilian patients: a cross-sectional study. *J Public Health Dent* 2009; 69: 168-175.
- 144 12) Lowe SW, Lin AW. Apoptosis in cancer. *Carcinogenesis* 2000; 21: 485-495.
- 145 13) Nagao Y, Sata M, Noguchi S, Seno'o T, Kinoshita M, Kameyama T, Ueno T: Detection of hepatitis C  
146 virus RNA in oral lichen planus and oral cancer tissues. *J Oral Pathol Med* 2000; 29: 259-266.
- 147 14) Wallace DC, Brown MD, Lott MT. Mitochondrial DNA variation in human evolution and disease.  
148 *Gene* 1999; 238: 211-230.
- 149 15) Wallace DC. A mitochondrial paradigm of metabolic and degenerative diseases, aging, and cancer: A  
150 dawn for evolutionary medicine. *Annual Rev Genet* 2005; 39: 359-407.



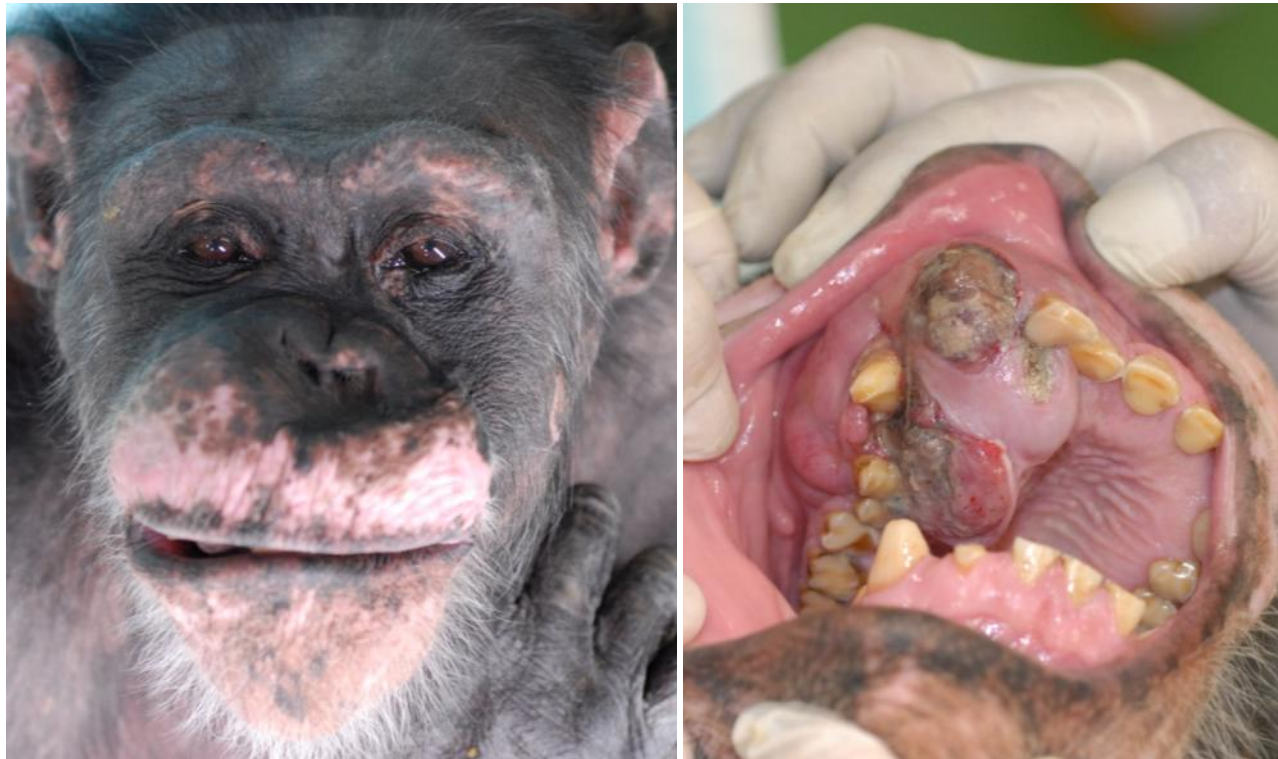

Figure 1



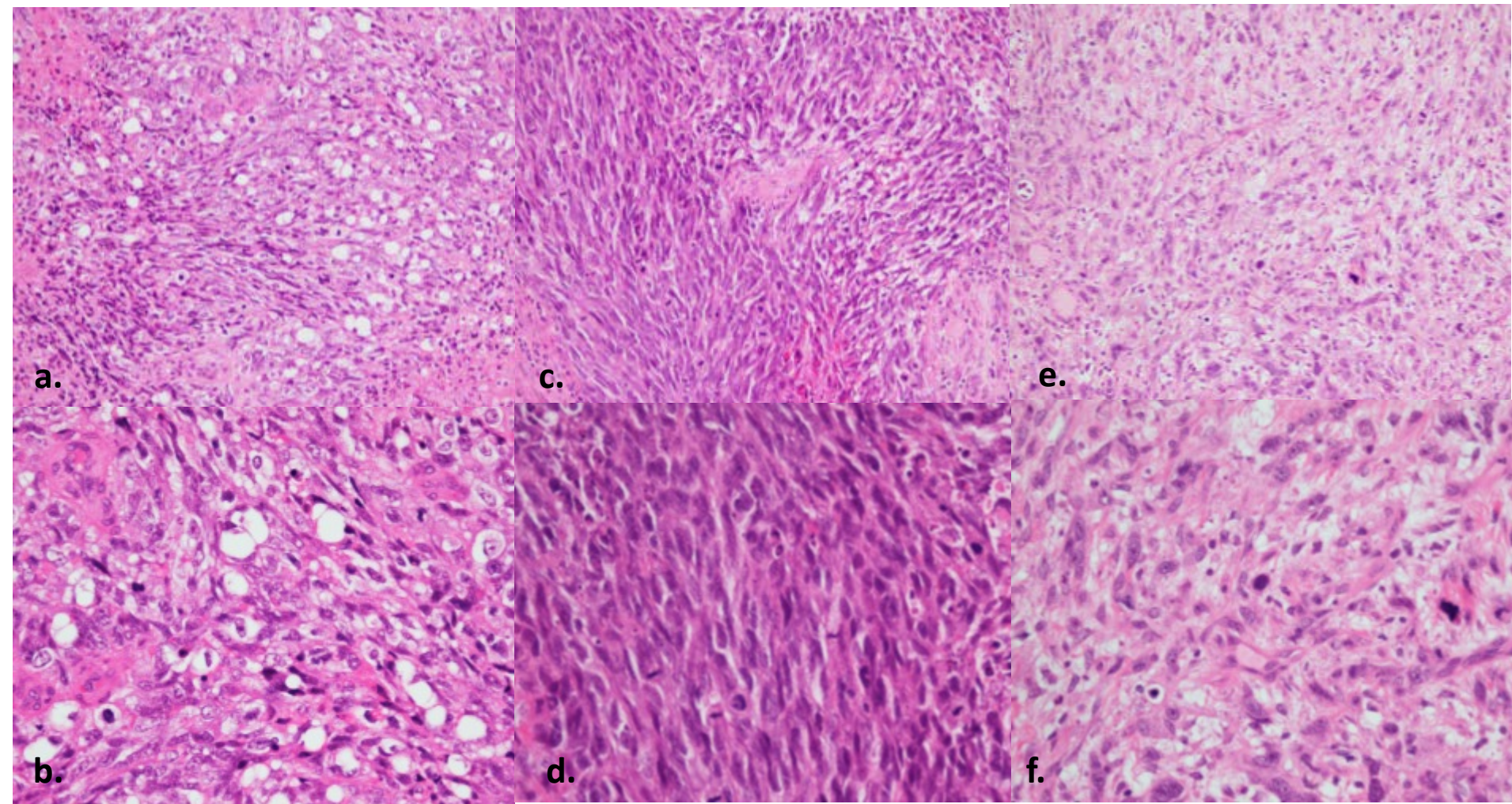

Figure 2