



TITLE:

表紙ほか

AUTHOR(S):

---

CITATION:

表紙ほか. 日本外科宝函 1969, 38(1)

ISSUE DATE:

1969-01-01

URL:

<http://hdl.handle.net/2433/207538>

RIGHT:

ARCHIV  
*Für*  
*Japanische Chirurgie*

Bd. 38 Nr. 1 JAN. 1, 1969

日本外科宝函

第 38 卷 第 1 号

昭和44年1月1日発行



CHIRURGISCHE UNIVERSITÄETSKLINIK  
KYOTO JAPAN

(Arch. Jap. Chir.)

京都大学医学部外科整形外科学教室内

(日. 外. 宝)

日本外科宝函編集室

# 各科領域で いよいよ真価を発揮 抗炎症剤の第一次選択に

★非ステロイド・消炎剤

## ベンチリン®

ベンチリンは“a primary anti-inflammatory agent”ともよばれる新しい非ステロイド系の消炎剤です

本剤の大きな特長は 局所性に作用することで 内分泌器官や血漿蛋白などにはほとんど影響を与えません すなわち primary(局所性または正常反応性)の炎症に特異的な効果を有します したがって局所性の炎症疾患に選択的に使用できる便利さがあること さらに鎮痛・解熱作用が強く 連用しても浮腫の心配がない等の特長を有することから 近時にわかに注目をあつめ 各科領域で多用されています

【本 質】一般名：塩酸ベンジダミン

1-Benzyl-3-(3-dimethylaminopropoxy)-1H-indazole hydrochloride

【適応症】下記の疾患に伴う炎症性反応の消炎

各科領域……………手術後ならびに外傷後の炎症性反応

外科・整形外科領域…腰痛症、関節症

歯科領域……………智歯周囲炎、急性単純性歯髄炎、抜歯後痛

泌尿器科領域…………膀胱炎、睾丸炎、副睾丸炎、尿路結石、  
検査後痛

内科領域……………感冒、急・慢性気管支炎

耳鼻咽喉科領域…………咽・喉頭炎、扁桃炎、鼻炎



【薬価基準】(統一品名 塩酸ベンジダミン錠)

糖衣錠(25mg) 1錠当り 28円00銭

(50mg) 1錠当り 49円90銭

### 健保適用

【包 装】糖衣錠(25mg)100錠 600錠 1,000錠 1,500錠 5,000錠 6,000錠

(50mg)100錠 1,000錠 1,500錠



製造 / 吉富製薬 販売 / 武田薬品

提携 / アンジェリーニ・フランチェスコ社(イタリア)

## 目 次

### 話 題

心臓移植是非論争を顧みる……………武 内 敦 郎 ( 1 )

### 原 著

高血圧性脳出血に於ける線状体動脈群の脳血管所見について……………金 谷 春 之・他 ( 3 )

Glioblastoma の電子顕微鏡的観察……………楠 徳 郎 ( 12 )

日本人末梢神経の Funicular Pattern……………田 村 清 ( 35 )

再生肝の神経……………安 井 完 二 ( 59 )

急性膵炎の病因及び病態生理……………畑 尾 正 彦 ( 76 )

胆石，就中コレステロール系結石の成因に就ての基礎的並びに臨床的研究(Ⅲ)……………日 笠 頼 則・他 ( 107 )

同種大動脈弁移植の実験的研究とその臨床応用および蛍光抗体法による  
犬および人大動脈弁の抗原性に関する研究……………森 渥 視 ( 125 )

冷却により誘起されるL株細胞の同調分裂に関する研究……………真 鍋 撰 ( 155 )

Mitomycin Cによる実験的肝癌の治療に関する研究……………加 戸 弘 二 ( 171 )

乳児低体温麻酔下開心根治術の臨床的検討……………岡 本 好 史 ( 188 )

低温処置にて誘起される HeLa 細胞同調分裂……………安 沢 良 一 ( 208 )

### 症 例

ブラウン吻合部に発生した腸重積症の1治験例……………高 見 武 夫，他 ( 220 )

# 目 次

## 話 題

頸 部 症 候 群	景 山 直 樹 (225)
-----------	---------------

## 原 著

組織化学的蛍光法によるラット及び猫の脳血管の交感神経支配に関する研究	梶 川 博 (227)
腹部血管のアドレナリン作動性神経の分布に関する研究	毛利善久男, 他 (236)
実験的神経膠腫の前癌期に出現するウイルス様粒子の再検討	河 村 悌 夫 (249)
部分的虚血による家兎腓骨神経麻痺の研究	池 田 清 (270)
胆石症における胆嚢病変の臨床的ならびに病理組織学的研究	亀 森 英 明 (278)
関節疾患の関節液中トリプトファン代謝について	土 沢 正 雄 (302)

## 臨 床

腰薦或は上腰交感神経節状索切除術の適応症	大 沢 達 (316)
外傷後頭痛に対する血管拡張療法の奏効機転について	坂 田 一 記・他 (323)
椎骨動脈写における後下小脳動脈の一計測法	田 中 千 凱・他 (331)

## 症 例

Chilaiditi 症候群を合併せる Melanosis Coli の1例	加 藤 正 夫・他 (336)
直腸滑平筋肉腫の1例	吉 川 治 (342)



## 目 次

### 話 題

脊 柱 側 彎 症.....	小野村 敏 信 ( 317 )
----------------	-----------------

### 原 著

脳 血 管 攣 縮.....	宇 坂 邦 彦 ( 349 )
大同種移植腎に於ける拒絶反応発現時の皮質内血流動態の経時的観察.....	大 西 浩 人 ( 372 )
食道再建用有茎胃管への迷走神経縫合追加の効果.....	西 嶋 義 信 ( 394 )
脳室出血に関する実験的研究.....	田 中 千 凱 ( 424 )
Tungstic Acid Gel 焦点よりの発作放電の伝播 .....	加 古 誠 ( 445 )
血管壁 tissue activator の線溶系に及ぼす影響.....	蝦 名 一 夫 ( 457 )
外傷時における Radio isotope 筋クリアランスの研究.....	溝 口 藤 雄 ( 482 )

### 集 談 会

1968年度京都大学医学部脳神経外科集談会.....	( 498 )
----------------------------	---------

## 目 次

### 話 題

外科系医学教育問題に関連して……………香 川 輝 正 (541)

### 原 著

外科的立場からみた食道リンパ系に関する実験的研究……………白 羽 誠 (543)

ハムスターに於けるコレステロール系結石の実験的作成とその肝臓及び胆嚢の

組織学的研究に就いて……………東 郷 実 (565)

犬の骨格筋神経終末再発生時における筋電図学的及び組織学的研究……………宮 崎 和 躬 (581)

脳腫瘍における Fibrinogen の役割りに関する免疫組織学的研究 ……………鍋 島 祥 男 (597)

脳局所電気 Impedance の研究

—基礎的実験並びに定位脳手術及び深在性脳腫瘍破壊への応用— ……………島 袋 春 弘 (612)

ネコの中脳被蓋一側破壊による痙攣性斜頸様姿勢と眼症状の研究

—特に破壊部位と異常姿勢の相関に関する研究— ……………島 袋 春 弘, 他 (626)

静脈内注入同種脾細胞の臓器内分布……………高 見 武 夫 (633)

### 臨 床

後天性僧帽弁弁膜症の外科 (第1報) 遠隔成績を中心として……………鯉 江 久 昭, 他 (638)

後天性僧帽弁弁膜症の外科 (第2報) 再手術例の検討……………鯉 江 久 昭, 他 (646)

進行期乳癌及び再発乳癌に対する Testosterone propionate と Dromostanolone

propionate の治療比較 ……………天 晶 武 夫, 他 (652)

第50回岐阜外科集談会…………… (658)

第51回岐阜外科集談会…………… (661)

## 目 次

### 話 題

わが国の麻酔，過去と現在そして将来……………兵 頭 正 義 ( 665 )

### 原 著

胸腺における吉田肉腫の増殖について……………宮 脇 英 利，他 ( 667 )

脳浮腫に対する薬剤効果の数量的検索……………松 岡 俊 彦 ( 672 )

脳室内薬物注入時の脳室壁並びに脳室脈絡叢の形態学的研究……………松 沢 偕 広 ( 696 )

外傷性頸部症候群患者にみられる Finger Tremor (手のふるえ)  
についての生理学的考察……………越野兼太郎，他 ( 732 )

胃冷凍法に関する実験的研究……………相 澤 龍 ( 739 )

胃癌，胃潰瘍及び実験的腫瘍組織の Plasminogen Activator 及びTrypsin Inhibitor  
の変動に関する研究……………土 屋 俊 文 ( 760 )

### 臨 床

乳癌拡大根治手術に関する臨床的研究……………原 田 勇 ( 777 )

胃切除後の消化吸収機能の変化……………島 津 栄 一，他 ( 788 )

外科的感染症に対する Cephalexin (Lilly) の臨床効果……………石 井 良 治，他 ( 795 )

### 症 例

笑い発作を伴ない第三脳室底に Cystic Mass を認めた青春早発症  
(Pubertas Praecox) の症例……………森 和 夫 ( 800 )

Ebstein's Anomaly に対する人工弁移植術の経験……………都志見 久令男，他 ( 805 )



# 目 次

## 話 題

骨折の第一期癒合.....伊 藤 鉄 夫 ( 775 )

## 原 著

食道再建用有茎および完全遊離移植胃腸管の運動機能に対する  
体液性支配因子について.....行 森 清 治 ( 777 )  
Pulsatile Echoencephalographyに関する基礎的・臨床的研究.....樫 木 良 友 ( 796 )  
ネコ中枢神経系電気活動に及ぼすエーテルの影響.....三 谷 仁 ( 825 )

## 臨 床

Gelofusineによる血液稀釈体外循環の経験 .....伴 敏 彦, 他 ( 834 )  
胃癌手術後の予後に対する病悩期間の意義について.....宮 脇 英 利, 他 ( 840 )

投 稿 規 定 (昭.40.9.1 改正)

- 本誌は毎年1月, 3月, 5月, 7月, 9月及び11月の1日に発行する(年間6冊), 状況により臨時増刊を発行する。
- 本誌予約購読者の原稿を掲載する。
- 予約購読料は年額1,500円(送料を含む)とし, 分売は1冊300円とする。
- 原稿の長さはおおよそ下記の限度とし, 和文原稿には欧文表題・欧文抄録, 欧文原稿には和文表題及び和文抄録を添付されたい。
- 原著論文, 総説, 臨床, 400字詰40枚以内(図表共)
- 症例報告, 研究速報, 400字詰15枚以内(図表共)
- 原稿が当編集室へ到達した日附を受付日とする。
- 原稿の用語中, 固有名詞はすべて固有の文字を, 又数字はすべて算用数字を使用し, 日本語化した外国語は片かなでかく事。この際は「」不要。
- 数量の単位は下記の例による。
- 例, m, cm, mm, cc, kg, g, °C, μ,  
%, pH, 等ピリオド不要
- 原稿は横書とし新かなづかいを用いる事。
- 欧文及び欧文抄録はタイプライターで記入されたい。又, この他に欧和文とも100 words 以内の欧文抄録を添付されたい。
- 欧文中の人名にはアンダーラインを記入する事(文献を除く)。
- 挿画, 曲線等は必ず白紙又は青線方眼紙に墨で清書し, 直ちに凸版の製作が出来るようにして送附の事。また, その挿入位置を原稿に記入する事。
- 図, 表, 写真等はすべて別紙に記入, もしくは添付

し本文中には挿入箇所のみ指定する事。

- 原稿は完全なものとして御送附願いたい。校正の際における加筆補正は認めない。
- 引用文献は篇末に集め, 次の例による。
- Faris, T. D., Dickhans, A. J., Marchioro, T. L. and Starzl, T. E. : Radioisotope scanning in auxiliary liver transplantation. Surg. Gyn. Obst., **123** : 1261, 1966.
- Wolf, S. and Wolf, H. G. : Human Gastric Function. London, Oxford University Press, 1943.
- Sissons, H. A. : The growth of bone. In The Biochemistry and Physiology of Bone, edited by Bourne G. H. New York Academic Press Inc., 1956.
- 所 安夫: 脳腫瘍, 東京, 医学書院, 昭34.
- 三宅 儀: 副腎皮質ホルモンの測定と臨床。最新医学 **6** : 769, 昭26.
- 掲載料は実費として1頁より5頁まで1700円, 5頁を越えるもの1頁につき2300円とし, 図表写真版等の費用は著者の実費負担とする。アート紙の使用, コロタイプ, 天然色図版の掲載等に関しても著者において実費を負担するものとする。
- 執筆者において別刷希望の方は, 投稿と同時に希望数を附言せられたい。別刷は1頁5円を申し受ける。
- 原稿は書留郵便で下記に送られたい。
- なお原稿は返却しない。

京都市左京区聖護院川原町53

京都大学医学部附属病院外科学教室内

日本外科宝函編集室宛

電 (771) 8111 学内 5746

昭和43年12月20日印刷  
昭和44年1月1日発行

編集兼発行者

京都市左京区聖護院川原町

半 田 肇

印刷者

京都市下京区油小路松原上ル

立 石 健 三

印刷所

京都市下京区油小路松原上ル

東洋印刷株式会社

京都大学医学部外科整形外科学教室

発行所

日本外科宝函編集室

代表者 半 田 肇

(振替口座京都3691番)

最古の開発最新の技術追従をゆるさぬOGメカニズム

# オルソトラック

■OG式電動型間歇牽引装置■

- 全自動ワンタッチ操作
- オールタイマー方式
- 回転音振動などの雑音皆無
- 故障が全くない特殊機構
- 牽引ウェイト 0～100kg



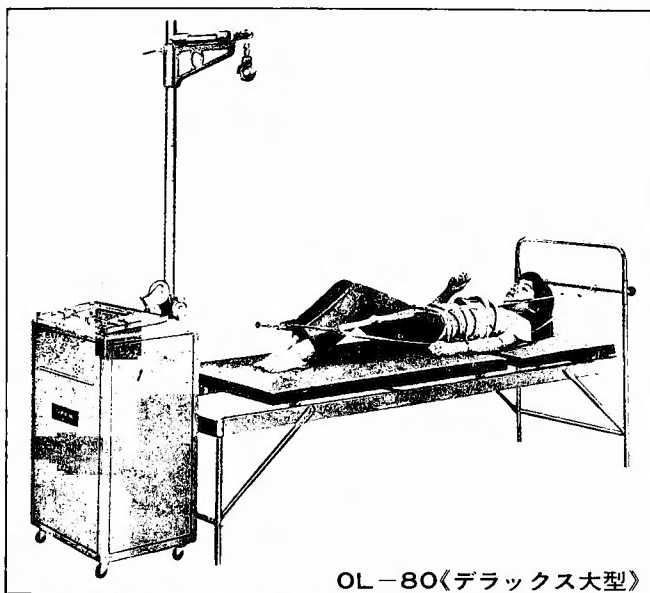

OL-80《デラックス大型》



OL-100《デラックス大型》



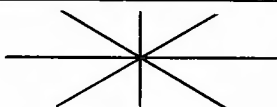

全国的アフターサービス網完備



OL-40《ポータブル型》

■イミテーションについてご注意下さい

TRADE MARK

## OG 技研株式会社

本社 岡山市海吉1835-7 TEL (0862) (代)77-7181-5  
営業所 東京 (813) 9633・大阪 (371) 5797・福岡 (64) 8451  
名古屋 (881) 1838・岡山 (77) 7181



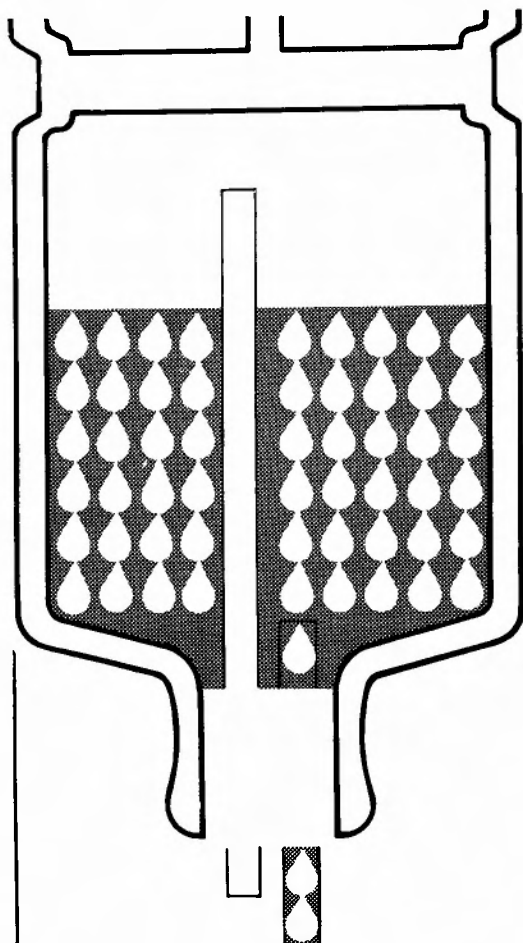

## ミドリ十字の

### 輸液・代用血漿

**ミドリ十字**は世界最大の血液銀行としての規模とサイエンスを立脚点として各種の優れた輸液・代用血漿を開発しました。

**ミドリ十字**のデキストラン製剤はデキストラン開発の歴史と共に歩み世界的なデキストラン製造メーカーとして知られる AB.Pharmacia(スウェーデン・ウプサラ)製の clinical dextran-substanceを用いており、分子量の規整が高度に標準化されているアメリカ型です。

#### 文献贈呈

- 1) Rheomacrodex 医学文献集, 医学書房刊, 1966
- 2) Amiel Segal, B.A. : The Clinical Use of Dextran Solution Medical Postgraduates, 3, 1965
- 3) 谷川十三生著: 体液異常の診断と輸液の実際, 医学書房刊, 1967

品 名	適 応	包装・薬価
血漿増量剤(輸血節減) <b>マクロデックス-D</b>	デキストランは血漿増量剤中最優秀と結論され N. N. R. に収載されている。輸血節減、肝炎防止の面からも、急性出血、ショック、火傷、浮腫、ネフローゼ、脱水、水分欠乏症等に最適の代用血漿である。	500ml 1,020円
血流改善剤 10% <b>レオマクロデックス</b>	低分子デキストランの anti-sludging effect を応用した新しいデキストラン製剤。体外循環稀釈剤のほかに血管外科、熱傷、挫滅性損傷での末梢域の ischaemia における血流改善および動脈栓塞、心筋梗塞等に有効。	500ml 2,046円
栄養血漿増量剤 <b>※ アミノ-デキストラン液</b>	アミノ酸利用率の面より十分に考慮されたアミノ酸配合比をもつ。急性出血、ショック、火傷、浮腫、ネフローゼ、非経口的に蛋白源補給を要する場合等。	500ml 1,500円
栄養血流改善剤 <b>アミノ-レオデックス</b>	低分子量デキストランにアミノ酸の利用度を十分に考慮された配合比をもつアミノ酸を加えたもので、体外循環稀釈剤として最適。ほかに低分子デキストランの適応にも応用される。	500ml 2,700円
電解質補液 <b>フィジオゾール</b>	体液と水と電解質とそれらのバランスを考えて症状と必要に応じ、適合した水と電解質が1号L(補液開始用)、2号(脱水補給用)、3号(維持用)、4号(術後回復用)の使いわけで与えられる。	500ml 各号 420円
乳酸加リンゲル液 <b>ハルトマン液 -EDU ハルトマンD液 -EDU</b>	術中および術後数日間細胞内外より、いわゆる第3間隙に漏出する体液を、細胞外液と組成のよく似たハルトマン液の使用により補うことは、血圧の確保、ショックの防止に適し輸血液の節約にもなり予後を良好とする。	500ml 420円

投稿規定 (昭.40.9.1 改正)

○本誌は毎年1月, 3月, 5月, 7月, 9月及び11月の1日に発行する (年間6冊). 状況により臨時増刊を発行する.

○本誌予約購読者の原稿を掲載する.

○予約購読料は年額1,500円 (送料を含む) とし, 分売は1冊300円とする.

○原稿の長さはおよそ下記の限度とし, 和文原稿には欧文表題・欧文抄録, 欧文原稿には和文表題及び和文抄録を添付されたい.

原著論文, 綜説, 臨床, 400字詰40枚以内 (図表共)

症例報告, 研究速報, 400字詰15枚以内 (図表共)

○原稿が当編集室へ到達した日附を受付日とする.

○原稿の用語中, 固有名詞はすべて固有の文字を, 又数字はすべて算用数字を使用し, 日本語化した外国語は片かなでかく事. この際は「」不要.

○数量の単位は下記の例による.

例, m, cm, mm, cc, kg, g, °C, μ,

%, pH, 等ピリオド不要

○原稿は横書とし新かなづかいを用いる事.

○欧文及び欧文抄録はタイプライターで記入されたい. 又, この他に欧和文とも100 words 以内の欧文抄録を添付されたい.

○欧文中の人名にはアンダーラインを記入する事 (文献を除く).

○挿画, 曲線等は必ず白紙又は青線方眼紙に墨で清書し, 直ちに凸版の製作が出来るようにして送附の事. また, その挿入位置を原稿に記入する事.

○図, 表, 写真等はすべて別紙に記入, もしくは添付

し本文中には挿入個所のみ指定する事.

○原稿は完全なものとして御送附願いたい. 校正の際における加筆補正は認めない.

○引用文献は篇末に集め, 次の例による.

Faris, T. D., Dickhans, A. J., Marchioro, T. L. and Starzl, T. E. : Radioisotope scanning in auxiliary liver transplantation. Surg. Gyn. Obst., 123: 1261, 1966.

Wolf, S. and Wolf, H. G. : Human Gastric Function. London, Oxford University Press, 1943.

Sissons, H. A. : The growth of bone. In The Biochemistry and Physiology of Bone, edited by Bourne G. H. New York Academic Press Inc., 1956.

所 安夫: 脳腫瘍, 東京, 医学書院, 昭34.

三宅 儀: 副腎皮質ホルモンの測定と臨床. 最新医学6: 769, 昭26.

○掲載料は実費として1頁より5頁まで1700円, 5頁を越えるもの1頁につき2300円とし, 図表写真版等の費用は著者の実費負担とする. アート紙の使用, コロタイプ, 天然色図版の掲載等に関しても著者において実費を負担するものとする.

○執筆者において別刷希望の方は, 投稿と同時に希望数を附言せられたい. 別刷は1頁5円を申し受ける.

○原稿は書留郵便で下記に送られたい.

○なお原稿は返却しない.

京都市左京区聖護院川原町53

京都大学医学部附属病院外科学教室内

日本外科宝函編集室宛

電 (771) 8111 学内 5746

昭和44年2月20日印刷

昭和44年3月1日発行

編集兼発行者

京都市左京区聖護院川原町

半 田

肇

印刷者

京都市下京区油小路松原上ル

立 石 健

三

印刷所

京都市下京区油小路松原上ル

東洋印刷株式会社

京都大学医学部外科整形外科教室

発行所

日本外科宝函編集室

代表者 半 田 肇

(振替口座京都3691番)

# 投稿規定 (昭.40.9.1 改正)

○本誌は毎年1月, 3月, 5月, 7月, 9月及び11月の1日に発行する (年間6冊). 状況により臨時増刊を発行する.

○本誌予約購読者の原稿を掲載する.

○予約購読料は年額1,500円 (送料を含む) とし, 分売は1冊300円とする.

○原稿の長さはおおよそ下記の限度とし, 和文原稿には  
欧文表題・欧文抄録, 欧文原稿には和文表題及び和文抄録を添付されたい.

原著論文, 総説, 臨床, 400字詰40枚以内 (図表共)

症例報告, 研究速報, 400字詰15枚以内 (図表共)

○原稿が当編集室へ到達した日附を受付日とする.

○原稿の用語中, 固有名詞はすべて固有の文字を, 又数字はすべて算用数字を使用し, 日本語化した外国語は片かなでかく事. この際は「」不要.

○数量の単位は下記の例による.

例, m, cm, mm, cc, kg, g, °C,  $\mu$ ,

%, pH, 等ピリオド不要

○原稿は横書とし新かなづかいを用いる事.

○欧文及び欧文抄録はタイプライターで記入されたい. 又, この他に欧和文とも100 words 以内の欧文抄録を添付されたい.

○欧文中の人名にはアンダーラインを記入する事 (文献を除く).

○挿画, 曲線等は必ず白紙又は青線方眼紙に墨で清書し, 直ちに凸版の製作が出来るようにして送附の事. また, その挿入位置を原稿に記入する事.

○図, 表, 写真等はすべて別紙に記入, もしくは添付

し本文中には挿入個所のみ指定する事.

○原稿は完全なものとして御送附願いたい. 校正の際における加筆補正は認めない.

○引用文献は篇末に集め, 次の例による.

Faris, T. D., Dickhans, A. J., Marchioro, T. L. and Starzl, T. E. : Radioisotope scanning in auxiliary liver transplantation. Surg. Gyn. Obst., 123 : 1261, 1966.

Wolf, S. and Wolf, H. G. : Human Gastric Function. London, Oxford University Press, 1943.

Sissons, H. A. : The growth of bone. In The Biochemistry and Physiology of Bone, edited by Bourne G. H. New York Academic Press Inc., 1956.

所 安夫 : 脳腫瘍, 東京, 医学書院, 昭34.

三宅 儀 : 副腎皮質ホルモンの測定と臨床. 最新医学 6 : 769, 昭26.

○掲載料は実費として1頁より5頁まで1700円, 5頁を越えるもの1頁につき2300円とし, 図表写真版等の費用は著者の実費負担とする. アート紙の使用, コロタイプ, 天然色図版の掲載等に関しても著者において実費を負担するものとする.

○執筆者において別刷希望の方は, 投稿と同時に希望枚を附言せられたい. 別刷は1頁5円を申し受ける.

○原稿は書留郵便で下記に送られたい.

○なお原稿は返却しない.

京都市左京区聖護院川原町53

京都大学医学部附属病院外科学教室

日本外科学会函編集室宛

電 (771) 8111 学内 5746

昭和44年6月20日印刷

昭和44年7月1日発行

編集兼発行者

京都市左京区聖護院川原町

半

田

肇

印刷者

京都市下京区油小路松原上ル

立

石

健

三

印刷所

京都市下京区油小路松原上ル

東

洋

印

刷

株

式

会

社

京都大学医学部外科整形外科学教室

発行所

日本外科学会函編集室

代表者

半

田

肇

(振替口座京都3691番)

# 正 誤 表

第38巻 第2号 305頁 Fig. 2

308頁 Fig. 3 を次のように訂正します.

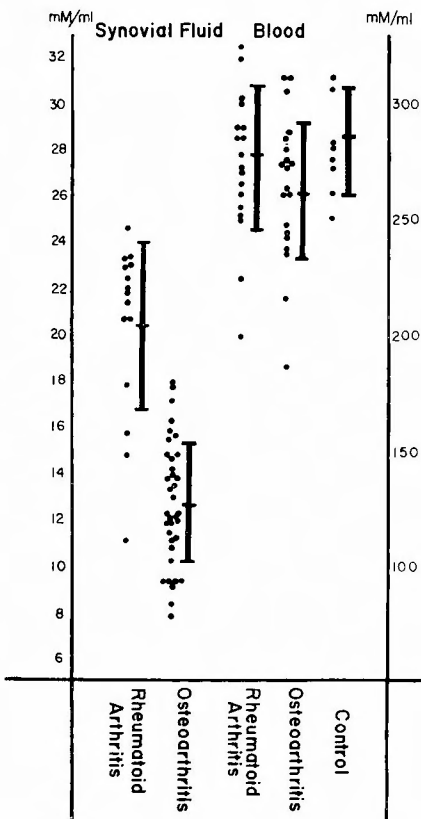

Fig. 2 Tryptophan Content in the Synovial Fluid and the Blood in the patient with Rheumatoid Arthritis and Osteoarthritis.

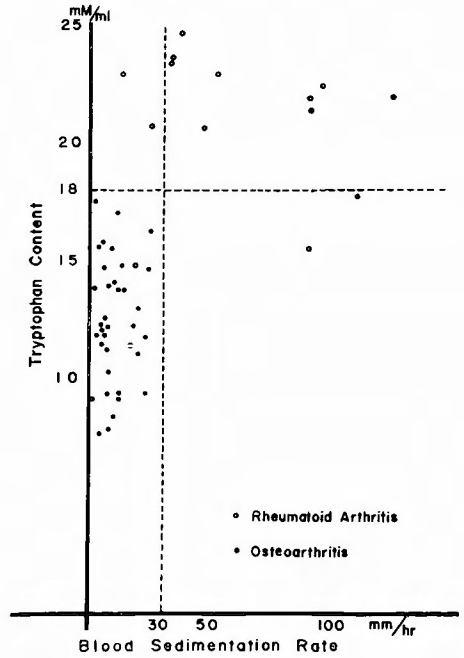

Fig. 3 Relationship Between Tryptophan Content in the Synovial Fluid and Blood Sedimentation Rate in the Patient with Rheumatoid Arthritis and Osteoarthritis.



投稿規定 (昭.40.9.1 改正)

- 本誌は毎年1月, 3月, 5月, 7月, 9月及び11月の1日に発行する (年間6冊)。状況により臨時増刊を発行する。
- 本誌予約購読者の原稿を掲載する。
- 予約購読料は年額1,500円 (送料を含む) とし, 分売は1冊300円とする。
- 原稿の長さはおよそ下記の限度とし, 和文原稿には欧文表題・欧文抄録, 欧文原稿には和文表題及び和文抄録を添付されたい。  
原著論文, 綜説, 臨床, 400字詰40枚以内 (図表共)  
症例報告, 研究速報, 400字詰15枚以内 (図表共)
- 原稿が当編集室へ到達した日附を受付日とする。
- 原稿の用語中, 固有名詞はすべて固有の文字を, 又数字はすべて算用数字を使用し, 日本語化した外国語は片かなでかく事。この際は「」不要。
- 数量の単位は下記の例による。  
例, m, cm, mm, cc, kg, g, °C, μ, %, pH, 等ピリオド不要
- 原稿は横書とし新かなづかいを用いる事。
- 欧文及び欧文抄録はタイプライターで記入されたい。又, この他に欧和文とも100 words 以内の欧文抄録を添付されたい。
- 欧文中の人名にはアンダーラインを記入する事 (文献を除く)。
- 挿画, 曲線等は必ず白紙又は青線方眼紙に墨で清書し, 直ちに凸版の製作が出来るようにして送附の事。また, その挿入位置を原稿に記入する事。
- 図, 表, 写真等はすべて別紙に記入, もしくは添付

し本文中には挿入箇所のみ指定する事。

- 原稿は完全なものとして御送附願いたい。校正の際における加筆補正は認めない。
- 引用文献は篇末に集め, 次の例による。  
Faris, T. D., Dickhans, A. J., Marchioro, T. L. and Starzl, T. E. : Radioisotope scanning in auxiliary liver transplantation. Surg. Gyn. Obst., **123** : 1261, 1966.  
Wolf, S. and Wolf, H. G. : Human Gastric Function. London, Oxford University Press, 1943.  
Sissons, H. A. : The growth of bone. In The Biochemistry and Physiology of Bone, edited by Bourne G. H. New York Academic Press Inc., 1956.  
所 安夫: 脳腫瘍, 東京, 医学書院, 昭34.  
三宅 儀: 副腎皮質ホルモンの測定と臨床. 最新医学 **6** : 769, 昭26.
- 掲載料は実費として1頁より5頁まで1700円, 5頁を越えるもの1頁につき2300円とし, 図表写真版等の費用は著者の実費負担とする。アート紙の使用, コロタイプ, 天然色図版の掲載等に関しても著者において実費を負担するものとする。
- 執筆者において別刷希望の方は, 投稿と同時に希望数を附言せられたい。別刷は1頁5円を申し受ける。
- 原稿は書留郵便で下記に送られたい。
- なお原稿は返却しない。

京都市左京区聖護院川原町53

京都大学医学部附属病院外科学教室内

日本外科宝函編集室宛

電 (771) 8111 学内 5746

昭和44年8月20日印刷

昭和44年9月1日発行

編集兼発行者

京都市左京区聖護院川原町

半田肇

印刷者

京都市下京区油小路松原上ル

立石健三

印刷所

京都市下京区油小路松原上ル

東洋印刷株式会社

京都大学医学部外科整形外科学教室

発行所

日本外科宝函編集室

代表者 半田肇

(振替口座京都3691番)

諸種の疾患に伴なう疼痛  
手術後疼痛・手術前処置  
強化麻酔に強力な効果を示す

# デトラン注

強力な内服鎮痛剤セデスの主成分に

クロルプロマジンに比べ……………

- 強力な鎮痛作用と
- 注射局所の刺激性の弱い  
レボメプロマジンが配合されております

1管 2cc中

塩酸レボメプロマジン(ヒルナミン)……………15mg

塩酸プロメタジン(ピレチア)……………6mg

エチルヘキサビタール・アミノピリン

分子化合物……………80mg

アミノピリン……………40mg

● 適応症 ① 手術後疼痛

- ② 諸種の疾患に伴なう疼痛——例えば胆嚢炎、胆石症、腸癒着、腸狭窄、胃・十二指腸潰瘍、胃炎などの場合の鎮痛・鎮静

- ③ 手術前処置(前麻酔・基礎麻酔)、強化麻酔

● 包装 2cc 10管、50管 [健保適用]

シオノギ製薬



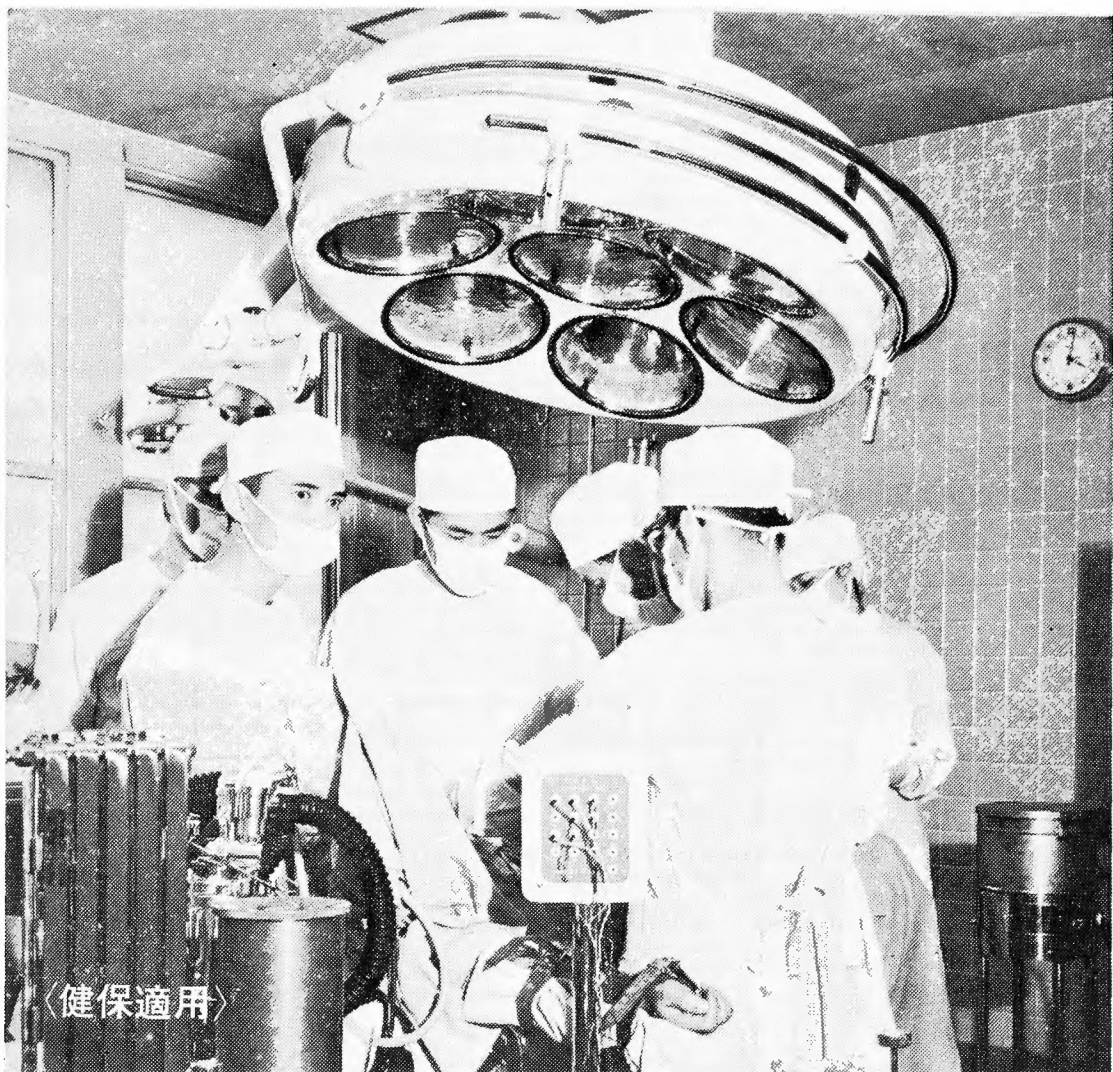

〈健保適用〉

## ○出血抑制と消炎に

卵白塩化リゾチーム製剤

# レフトーゼ

錠10mg・30mg、新製剤、注 100mg

本剤は生体の防衛的機能を示すと考えられる酵素で、①出血抑制②炎症抑制③組織修復作用を兼有するので、術直後よりの投与に好適

## ○腫脹、血腫の治療に

軟部腫脹治療剤

# ベリタジン

球、軟膏、注

術後必ず随伴する腫脹に対し、血管透過性を抑制、静脈の環流を促進して腫脹を急速に消失させるので患者の苦痛軽減効果が大きい。



日本新薬株式会社

京都市南区西大路八条下ル

LE-12

中枢・末梢性 筋緊張緩解剤

**ロキシーン**注・錠

メタンスルホン酸プリジノール

**新発売**

**LOXEEN<sup>®</sup>**

中枢性の脳及び脊髄に起因する疾患

脳卒中後の痙攣、脊髄横断麻痺時の痙攣、脊髄性痙攣性麻痺、脊椎分離、こり症、変形性脊椎症による痙攣、脳出血後の四肢強直、椎間板障害

末梢性の筋痙攣

腰背痛、肩こり、五十肩、関節疾患における筋の過緊張性痙攣、外傷等による筋の防禦的痙攣、腓腹筋痙攣

「特 長」

- 脳幹及び脊髄の介在ニューロンに作用して筋肉の異常痙攣、緊張を緩解する
- 運動外路系の障害にも有効である
- 末梢に対してはアトロピン様の鎮痙作用を示す
- 1日の使用量が少ない(注射は1日1ml)
- 経口と非経口投与が可能
- 筋力低下、意識の低下などの副作用が認められない

包 装    注 1ml    10管   50管  
             錠 100錠   500錠   1,000錠

文 献   謹   呈

健保薬価   注：1管 83.00円  
              錠：1錠 20.60円

発売元



**マルコ製薬株式会社**

名古屋市西区児玉町 2 - 3

輸入製造元

ホンメル社   スイス  
**東菱薬品工業株式会社**  
東京都千代田区有楽町1-5

新発売

血漿増量剤

# ゲラフシン



## 《特 長》

1. ゲラフシンは毒性がなく、抗体を形成することはありません。又温度変化に対して安定で使用が簡単です。
2. ゲラフシンは完全に代謝されますので、生体内に長く蓄積する事がなく、大量反復投与出来ます。
3. ゲラフシンは血液凝固、血液像への影響はなく、造血障害は起しません。
4. ゲラフシンは、事故や災害等の緊急時に血液の代用として適しております。

## 《適 応》

1. 外傷、外科手術、出産に伴う多量の失血の場合、及び循環血液量の保持。
2. 外傷及び出血時のショック症状の予防及び治療。
3. 開心手術時の血液稀釈液として。
4. 術前、術後の水分欠乏、並びに体液の喪失の場合。

## 《包 装》

500ml.    バイアル

## 《薬 価》

500ml 1バイアル 1,742



製造発売元

**東洋醸造株式会社**

東京・静岡・大阪・名古屋・福岡・札幌



提 携

**ハウスマン・ラボラトリー**

スイス・サンガレン

# 新輸入薬品

静注用脂肪乳剤

## イントラリピッド10%

### 健保適用



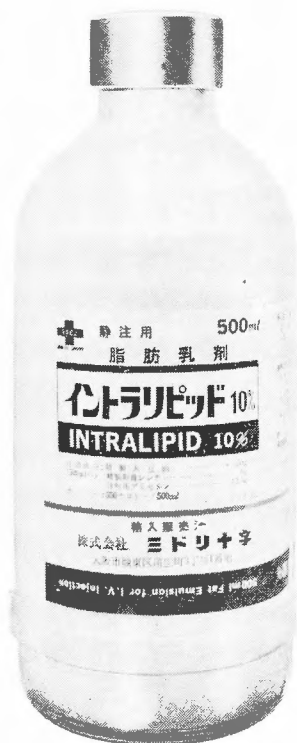

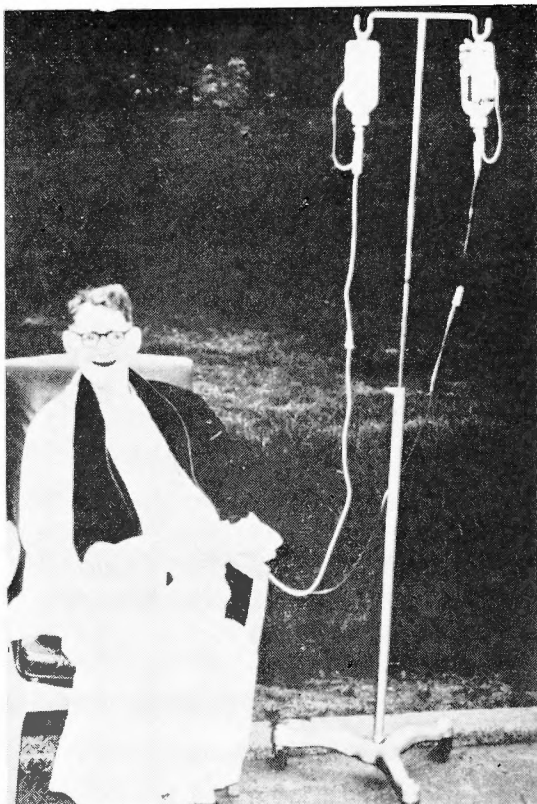

完全非経口栄養の症例：80歳、男子

患者は食道狭窄が原因で栄養失調症に陥り完全非経口栄養を受けている。

投与方法： Intralipid (20%) 1,000ml, Aminosol-  
Fructose 1,500ml, 10% Aminosol 500ml (カロリー  
合計 3,400カロリー：脂肪 200g, 果糖 225g, アミノ  
窒素 12.8g) を1日量とし、10日間を1クールとし、  
27クール(約10カ月)投与を続けた。

この間、体重は 45.8kg から 51.3kg に増加した。  
(Dr. Peaston).

一重症・手術患者の体力、栄養維持のために

一たん白の減耗を防ぐために

## 高カロリーの非経口注入＝完全非経口栄養へのアプローチ

組成：(500ml中)  
精製大豆油 50 g  
精製卵黄レシチン 6 g  
注射用グリセリン 12.5g

カロリー：550 カロリー/500ml

薬価基準：500ml 1瓶 2,891円

■ 包装 500ml ■ 文献贈呈

非経口栄養を行なわねばならない状態では、カロリーの需要をみたすには脂肪乳剤を静脈内投与することが最も理想的であり、小容量で大量のカロリー投与が可能である。

また浸透圧が高くないから静脈は刺激されない。したがって、それが注射される静脈に血栓性静脈炎を起すことがなく、表在性の小血管にでも注入できる。イントラリピッドは副作用がなく、臨床的にこの目的に合致した理想的な静注用脂肪乳剤である。



APOTEKSVARUCENTRALEN VITRUM

アポテクスバルセントラーレン・ヴィトルム

スウェーデン / ストックホルム



株式会社

輸入販売元

株式会社 ミドリ十字

大阪市城東区蒲生町3-1



## Lenticulostriate arteries in hypertensive intracerebral hemorrhage as demonstrated by angiography

HARUYUKI KANAYA, SETSUO ONO, YUTAKA HORIE, KATSUMARO OANA  
(Dept. of Surgery, Iwate Medical Univ. School of Medicine) Morioka, Iwate, Japan.

Arch. Jap. Chir. 38 (1) 3~11 (1969)

On the cases of hypertensive intracerebral hemorrhage, angiographical findings regarding the lenticulostriate arteries were investigated to determine the location of the hematoma. Angiography was carried out on both arteriosclerotic and healthy brains for this purpose. The distance ratio had a close relation to the site, volume and extension of the hematoma. When the ratio was less than 1.1 where the lenticulostriate artery lost its S-shaped curve to stand up straight or showed an inward displacement, most of these times hematoma existed in the outside of the thalamus or hypothalamus. These findings were of great value for the surgical indication.

岩手医科大学金谷外科 金谷春之, 小野勢津男, 堀江 寛, 小穴勝彦

## Electro microscopic observations on glioblastoma

TOKURO KUSUNOKI

Department of Surgery, Division 1, Kobe University School of Medicine (Director : TAKAO MITSUNO) Kobe, Hyogo, Japan.

Arch. Jap. Chir. 38 (1) 12~34 (1969)

Twenty three operated cases of gliomas with definite histological diagnosis, such as 13 cases of glioblastoma, 3 astrocytoma, and 7 ependymoma were observed electron microscopically to study the morphological characteristics of the neoplastic cells of glioblastoma in comparison with the mature type of gliomas. As the result, glioblastoma were classified into three groups, that is, the highly atypical type of astrocytoma, the type consisted of immature tumor cells and the type which seemed to have undergone an anaplastic de-differentiation or metaplastic differentiation. Some of ependymal tumors were included in glioblastoma electron microscopically.

神戸大学医学部第1外科 楠 徳郎

## The funicular Pattern of Japanese Peripheral Nerves

KIYOSHI TAMURA

From the Department of Orthopedic Surgery, Kyoto University Medical School (Director Prof. Tetsuo Ito) Sakyo-ku, Kyoto, Japan.

Arch. Jap. Chir. 38 (1) 35~58 (1969)

The funicular pattern of the radial, median and ulnar nerves in the upper extremity of three adult Japanese limbs has been described and an Intraneural Topographic Atlas was drawn. The possibility of fixed quadrant locations of the individual branch fibers was discussed and the length and grade of characteristic locations were described.

京都大学医学部整形外科学教室 田村 清

## Experimental Studies on Nerves in Regenerated Liver

KANJI YASUI

From the 1st Division of Surgery Kyoto University, Medical School. (Director : Prof. Dr. ICHIO HONJO) Sakyo-ku, Kyoto, Japan.

Arch. Jap. Chir. 38 (1) 59~75 (1969)

Neurohistologic findings of the residual liver parenchyma after 70 per cent hepatectomy in rats revealed granular degeneration, fragmentation of the elementary fibres in the terminal reticulum and vacuole formation in the cytoplasm of interstitial cells only in the early definite stadium. The findings such as nervous proliferation could not be observed in the residual liver even in the late stadium after the hepatectomy. On the other hand, no change was observed in the nervous fibres of the perivascular plexus and interlobular plexus at any period after the hepatectomy.

京都大学医学部外科学教室第1講座 安井完二



## On Etiology and Pathophysiology of Acute Pancreatitis ; with Special Reference to Participation of Phospholipase A

MASAAKI HATAO

From the 1st Department of Surgery, Kyoto University Medical School (Director : Prof. Dr. ICHIO HONJO) Sakyo-ku, Kyoto, Japan.

Arch. Jap. Chir. 38 (1) 76~106 (1969)

Activity of phospholipase A in the pancreas, the liver, portal blood, peripheral blood and peritoneal fluid increased in dogs with experimentally produced bile-pancreatitis. The dogs showed a tendency to die within a short period, as phospholipase A activity in portal blood and the liver increased abruptly in an early postoperative stage. When phospholipase A was infused into the portal vein or the retroperitoneal space, experimental animals died approximately 20 hours later. Acute pancreatitis of various degree could be observed, as various amount of phospholipase A was infused into the pancreatic duct of dogs.

京都大学医学部外科学教室第1講座 畑尾正彦

## Initiating Factors of Gallstones, Especially Cholesterol Stones (III)

YORINORI HIGASA, SUSUMU MATSUDA, MASAO NAGASE, MICHIO YOSHINAGA, TAKAYOSHI TOBE, IZUMI MARUYAMA, RYUZO SHIODA, HIROSHI TANIMURA, RYUSUKE MURAOKA, HIROHISA MUROYA and MINORU TOGO

From the Second Surgical Division, Faculty of Medicine, Kyoto University (Director : Prof. Dr. CHUJI KIMURA) Sakyo-ku, Kyoto, Japan,

Arch. Jap. Chir. 38 (1) 107~124 (1969)

Although many studies on the pathogenesis of cholelithiasis have been made up to the present time, they have not succeeded in unveiling it entirely. In our laboratory, we have long investigated the initiating factors of cholelithiasis experimentally and clinically<sup>1)-11)</sup>. As far as cholesterol stone formation is concerned, recently we have reached the conclusion that the dietary factors are of importance for it.

京都大学医学部外科学教室第2講座 日笠頼則, 松田 晋, 長瀬正夫, 吉永道生, 戸部隆吉, 丸山泉, 塩田隆三, 谷村弘, 村岡隆介, 室家大久, 東郷実

## Experimental and Clinical Homotransplantation of the Aortic Valve ; Antigenicity of Canine and Human Aortic Valves Demonstrated by Fluorescent Antibody Techniques

ATSUMI MORI

From the 2nd Surgical Division, Kyoto University Medical School (Director : Prof. Dr. CHUJI KIMURA), Sakyo-ku, Kyoto, Japan.

Arch. Jap. Chir. 38 (1) 125~154 (1969)

Recently homograft aortic valve grafts have been used for aortic valvular diseases, since they have several advantages over prosthetic valves. Since 1964, the properties and distribution of the antigenic substances in canine and human aortic valves have been studied by fluorescent antibody techniques. This paper describes experimental pulmonary single-cusp and aortic single-cusp replacements with homologous aortic valves in mongrel dogs. The prolonged function and durability of orthotopically transplanted homograft aortic valves without significant immune reaction were demonstrated, along with replacement of the graft by host tissues without loss of pliability of the leaflet. On the basis of these thorough fundamental experiments, total replacement of the aortic valve with homologous aortic valve was performed and studied in four clinical cases.

京都大学医学部外科学教室第2講座 森 渥視

## Parasynchronous Division of Strain L Mouse Fibroblast Cells Induced by Cooling

SYO MANABE

From the 1st Department of Surgery, Kyoto University Medical School (Director : Prof. Dr. ICHIO HONJO) Sakyo-ku, Kyoto, Japan,

Arch. Jap. Chir. 38 (1) 155~170 (1969)

Using suspension cultures of strain L mouse fibroblast cells in logarithmic growth, parasynchronous cell division induced by cooling is studied. Hypothermia at a temperature of under 17°C is necessary to induce a satisfactory parasynchronous cell division after return to 37°C. For example, cooling at 4°C for one hour, 10°C for 4 hours or 16-17°C for 6 hours induced a characteristic parasynchronous cell division.

Repeated cooling at 4°C for one hour has little effect on intensification of the degree of parasynchronous cell division.

京都大学医学部外科学教室第1講座 真鍋 晴

# **A Study on Chemotherapy of Experimental Liver Cancer with Mitomycin C Comparison between the Effect of Intra-arterial and Intra-portal Injection**

**HIROJI KATO**

From the 2nd Surgical Division, Kyoto University Medical School (Director : Prof. CHUJI KIMURA) Sakyo-ku, Kyoto, Japan.

Arch. Jap. Chir. 38 (1) 171~187 (1969)

The effects of intra-arterial and intra-portal injection of mitomycin C on liver tumors transplanted with Brown-Pearce carcinoma were compared, and the blood supply to the liver tumor after injection was studied using dye infusion technique.

The intra-arterial was more effective than the intra-portal injection in inhibiting gross tumor growth and causing degeneration of tumor cells, but there was no recognizable difference in the proliferation of fibrous tissue and the inhibition of widespread multiple hepatic metastases between the two routes of administration.

京都大学医学部外科学教室第2講座 加戸弘二

# **Clinical Studies for Open Heart Surgery in Infants with Profound Hypothermia**

**YOSHIFUMI OKAMOTO**

From the 2nd Surgical Division, Kyoto University Medical School (Director : Prof. Dr. CHUJI KIMURA) Sakyo-ku, Kyoto, Japan.

Arch. Jap. Chir. 38 (1) 188~207 (1969)

Radical operations were performed on severely ill babies with congenital heart disease, with the aide of deep hypothermic technique by surface cooling in combination with partial extra-corporal circulation at the rewarming stage. Operative result revealed excellent. In these operative cases, preoperative and postoperative status as well as indication for radical surgery were investigated.

京都大学医学部外科学教室第2講座 岡本好史

# **Partial Synchronous Division of HeLa Cells Induced by Low Temperature —An Attempt to Intensify the Effects of Anticancer Chemotherapeutics.—**

**RYOICHI YASUZAWA**

From the 1st Surgical Division, Kyoto University Medical School (Director : Prof. Dr. ICHIO HONJO) Sakyo-ku, Kyoto, Japan.

Arch. Jap. Chir. 38 (1) 208~219 (1969)

The partial synchronous division of cells were examined with HeLa cell culture by application of low temperature. Synthesis of DNA were arrested during low temperature and resumed burstly at 2nd to 4th hour after rewarming and stepwise increase of actual cell numbers were observed at 5th to 6th hour after rewarming.

京都大学医学部外科学教室第1講座 安沢良一

# **A Case of Jejunal Intussusception into the Braun's Anastomosis**

**TAKEO TAKAMI and TOSHIMICHI FUKATA**

From the Department of Surgery, Takamatsu Red-Cross Hospital, Takamatsu, Kagawa, Japan.

Arch. Jap. Chir. 38 (1) 220~223 (1969)

A 59-year-old female, was admitted to our clinic on December, 1966 because of severe abdominal pain. The patient was operated on gastric ulcer 9 years ago. At abdominal operation the retrograde jejunal intussusception into the Braun's anastomosis was found, and a necrotic portion of the jejunum was resected. An end-to-end anastomosis was performed between the remaining proximal loop and jejunum. She showed an uneventful postoperative course and was discharged 58 days after operation.

高松赤十字病院外科 高見武夫, 深田斉迪

# Mode of the sympathetic innervation of the cerebral vessels demonstrated by the fluorescent histochemical technique in rats and cat

HIROSHI KAJIKAWA From the Department of Neurosurgery, School of Medicine, Kyoto University (Director : Prof. Dr. HAJIME HANDA) and From the Department of Pharmacology, School of Medicine, Kyoto University (Director : Prof. Dr. KIRO SHIMAMOTO) Sakyoku, Kyoto, Japan.

Arch. Jap. Chir. 38 (2) 227~235 (1969)

The findings indicate that ; 1) The adrenergic nerve fibers in the cerebral arteries originate in the superior cervical ganglion. 2) There are two routes from the superior cervical ganglion : the rostral postganglionic and caudal postganglionic pathways. 3) The vertebro-basilar artery is overwhelmingly and sometimes overlappingly supplied according to the individual animals with the rostral postganglionic fibers via the internal carotid artery or/and the caudal postganglionic fibers via the vertebral artery. The ascending fibers in the basilar artery are the continuation of the fibers in the unilateral vertebral artery in not rare cases.

京都大学医学部脳神経外科学教室・薬理学教室 梶川 博

# Histochemical Demonstration of Adrenergic Fibers in the Smooth Muscle Layer of Media of Arteries Supplying Abdominal Organs

KIKUO MOHRI, NAOHIRO OHGUSHI, MASANAO IKEDA, KUNITARO YAMAMOTO and KENGO TSUNEKAWA From the 2nd Surgical Division, Kyoto University medical School (Director : Prof. Dr. CHUJI KIMURA)

MOTOHATSU FUJIWARA and TAKASHI MURYOBAYASHI Department of Pharmacology Kyoto University, Medical School, Sakyoku, Kyoto, Japan.

Arch. Jap. Chir. 38 (2) 236~248 (1969)

It is very important that catecholamine-fluorescent nerve fibers are detected to penetrate through the muscle layer of the media in the arteries supplying abdominal organs, as muscular arteries ; celiac artery, gastric arteries, gastropiploic arteries, splenic artery, gastroduodenal artery, common and proper hepatic arteries, superior mesenteric artery, inferior mesenteric artery and their branches. Catecholamine-fluorescent nerve fibers are detected very rarely in aorta of some species, such guinea pig or rat, as a elastic artery, between the adventitia and the media of aorta.

Mode of adrenergic innervation of muscular and elastic arteries was discussed with reference to physiological problems.

京都大学医学部外科学教室 毛利喜久男, 大串直太, 池田正尚, 山本國太郎, 恒川謙吾

京都大学医学部薬理学教室 藤原元始, 無量林 堯

# Reexamination of Virus-like Particles in Precancerous Lesions of Experimental Gliomas

YASUO KAWAMURA From the Department of Neurosurgery, Kyoto University Medical School (Director : Prof. Dr. HAJIME HANDA), Sakyoku, Kyoto, Japan.

Arch. Jap. Chir. 38 (2) 249~269 (1969)

Virus-like particles reported in intracerebral precancerous lesions induced by carcinogenic hydrocarbons were visualized in cytoplasm of phagocytes and reactive astrocytes in C3H mice supplied from Montefiore Hospital, New York, and the formation of virus-like particles evidently involved the endoplasmic reticulum. Similar particles were also evident in microsomal fraction.

On the contrary, they were not found in intracerebral precancerous lesions of C3H mice supplied from Kyoto University animal center by careful studies with electron microscope and fractionation.

Development of glioma by carcinogens was similar in rate in both mice. Although these particles represent immature or incomplete forms as an oncogenic virus, they are evolved in limited colony of mice.

京都大学医学部脳神経外科学教室 河村悌夫

# Experimental Segmental Ischemia of Peroneal Nerve of Rabbits

KIYOSHI IKEDA From the Department of Orthopedic Surgery, Kyoto University Medical School (Director Prof. Tetsuo Iro) Sakyoku, Kyoto, Japan.

Arch. Jap. Chir. 38 (2) 270~277 (1969)

The common peroneal nerve of rabbit was made ischemic segmentally by injecting air into a vasa nervorum of the nerve.

By this method, Wallerian degeneration was caused, in Some Cases, in the central area of the nerve and, in the others, in the whole area. However, segmental demyelination was never observed.

Therefore, it is thought that an acute anoxia of axon does not cause segmental demyelination, but Wallerian degeneration.

京都大学医学研究科 池田 清

## Clinicopathologic Studies on the Surgically Resected Gallbladder of the Patients with Biliary Lithiasis

HIDEAKI KAMEMORI From the Department of Surgery, Juntendo University School of Medicine (Director : Prof. Dr. TAMOTSU FUKUDA), Bunkyo-ku, Tokyo, Japan.

KA. Arch. Jap. Chir. 38 (2) 278~301 (1969)

The surgically resected gallbladder was classified into four types on the basis of morphologic changes of the mucosal fold, fibrosis and round cell infiltration of the wall of the gallbladder. Four types are normal type, chronic inflammation type, complete fibrosis type and acute inflammation type. Pathologic changes of the specimen were statistically studied as compared with history, laboratory examination, radiography and operative findings. 90% of these specimen revealed varying degrees of fibrous hypertrophy of the wall and morphologic changes of the mucosa of the gallbladder.

順天堂大学第1外科学教室 亀森英明

## Tryptophan Metabolism in the Synovial Fluid in Joint Diseases

MASAO TSUCHIZAWA Dept. of Orthopedic Surgery, School of Medicine, Iwate Medical University (Director : prof. T. IGARI) Morioka, Japan.  
Dept. of Biochemistry, School of Medicine, Iwate Medical University (Director : Prof. K. OBARA) Morioka, Japan.

Arch. Jap. Chir. 38 (2) 302~315 (1969)

The tryptophan contents in blood and synovial fluid and the tryptophan intermediates in synovial fluid were determined on rheumatoid arthritis and osteoarthritis. No changes of tryptophan in blood and xanthurenic acid in synovial fluid were found. Tryptophan, kynurenine and anthranilic acid were found to be increased in the synovial fluid in rheumatoid arthritis, but kynurenic acid and nicotinic acid showed an increase in the synovial fluid in osteoarthritis.

These results suggested that there are different metabolic pathways between synovial fluid and that some factors, whether latent or manifest are the dysfunctions of liver and adrenals, cause the depression of the tryptophan metabolic activity in rheumatoid arthritis.

岩手医科大学整形外科学教室 土沢正雄

## Indication for the Lumbosacral or Upper Lumbar Sympathico-Ganglionectomy

TOHRU OHSAWA Ohsawa Surgical Hospital, Nakagyoku Kyoto, Japan.

Arch. Jap. Chir. 38 (2) 316~322 (1969)

Independently of Adson and others, I reported two cases of spontaneous gangrene treated with lumbosacral sympathico-ganglionectomy by abdominal (1925), later by extraabdominal route (1928). I and co-workers extended this operation to gastric ptosis and dyskinesia colica. The effect obtained was reenforced by additional upper sympathectomy. Experiences with more than 1000 patients and systematic studies on the effect of operation revealed that this is most effective means for treatment of spontaneous gangrene, Raynaud's disease and dyskinesia colica. For the diseases of extremities bilateral operation is far more effective than unilateral operation.

大沢外科病院 大沢 達

## On the Mechanism of Vasodilatation Therapy for Posttraumatic Headache

KAZUKI SAKATA, HARUO SUZUKI, SENGAI TANAKA, ROKUZO MIO, TADASHI NAWA and NOBORU SAKAI From the 2nd Surgical Division, Gifu University School of Medicine (Chief : Prof. Dr. TAKAO TAKETOMO) Gifu, Japan.

Arch. Jap. Chir. 38 (2) 323~330 (1969)

In those of posttraumatic headache where the great occipital nerve was irritated, treatment was performed either by the occipital nerve blockades, the stellate ganglion blockades or administration of a cerebral vasodilating drug. A tendency was found that the occipital nerve irritability, examined by square wave stimulation, was reduced in the cases clinically improved by either kind of the treatments. Experimental investigations in rabbits suggested that one possible mechanism, by which cerebral vasodilatation therapy reduced irritability of the great occipital nerve, was functional modification of the brain stem reticular activating system. Another possible mechanism was also discussed.

岐阜大学医学部第2外科学教室 坂田一記, 鈴木晴雄, 田中千凱, 三尾六蔵, 名和 正, 坂井 昇

## **A Measurement of the Posterior Inferior Cerebellar Artery in Vertebral Angiogram**

SENGAI TANAKA, TOKICHI YAMADA, TOSHIHIKO MATSUOKA, YOSHITOKI MURASE, SHIGETOYO SAJI, TAKESHI CHUJO, AKIO OKUMA, and KAZUKI SAKATA From the 2nd Surgical Division, Gifu University School of Medicine. (Chief : Prof. Dr. TAKAO TAKETOMO) Gifu, Japan.

Arch. Jap. Chir. 38 (2) 331~335 (1969)

Caudal displacement of the posterior inferior cerebellar artery could be detected in lateral view, by measuring the distance "T-R" between the mid-point of the Twining's line and the peak of the rostral loop of the artery. Its normal value was found to be 0.61-1.6cm, or 6.1-1.8% of the total length of the Twining's line, and larger values indicated caudal displacement of the posterior inferior cerebellar artery.

岐阜大学医学部第2外科学教室 田中千凱, 山田藤吉, 松岡俊彦, 村瀬佳辰, 佐治董豊,  
中条 武, 大熊晟夫, 坂田一記

### Experimental Studies on Cerebrovascular Spasm in Cats

KUNIHICO OSAKA The Department of Neurosurgery, Kyoto University Medical School (Director : Prof. HAJIME HANDA) Sakyo-ku, Kyoto, Japan.

Arch. Jap. Chir. 38 (3) 349~371 (1969)

The various factors proposed as the cause of vasospasm, were systemically studied on the transorally exposed basilar arteries in cats. Vasospasm induced by mechanical stimulation was transient. The study of vasoconstrictor activity in the extravasated blood disclosed that the platelets had unstable vasoconstrictors, whereas the red cells, when lysed, released the stable vasoconstrictor which produced prolonged vasospasm. Exclusion of other probable causes in the experiment led to the conclusion that the prolonged clinical vasospasm is caused by the vasoconstrictors in the lysed red cells which works directly on the smooth muscle of the arterial wall.

京都大学医学部脳神経外科学教室 芋坂邦彦

### Serial Measurement of the Cortical Blood Flow in the Canine Renal Allografts During the Rejection Crisis

HIROTO OHNISHI The 2nd Surgical Department Kyoto University Medical School (Director : Prof. Dr. CHUJI KIMURA) Sakyo-ku, Kyoto, Japan.

Arch. Jap. Chir. 38 (3) 372~393 (1969)

The serial and continuous measurements of the cortical blood flow were performed using double thermocouple embedded in the cortical tissue of normal, autografted, and allografted kidneys in the dogs. It is shown that the abrupt and steep blood flow decrement occurs in the cortical tissue of renal allograft in the early rejection period ; the renal allograft rejection in the early stage can be reversed with the adrenocortical steroids ; the transplanted kidney acquires a hypersensitivity to nor-epinephrine by the 10th post-operative day. Ther response of the renal allograft to adrenocortical steroids, nor-epinephrine and acetylcholine is discussed in relation to the edema and the vasoconstriction.

### Effects of Additional Vagal Anastomosis on the Functions of the Kirschner-Nakayama Type of Gastric Tube for Esophageal Reconstruction (A Physiological Study)

YOSHINOBU NISHIJIMA The 2nd Surgical Division, Kyoto University Medical School (Director : Prof. Dr. CHUJI KIMURA) Sakyo-ku, Kyoto, Japan.

Arch. Jap. Chir. 38 (3) 394~423 (1969)

In order to prevent disorders after esophageal reconstruction with the KIRSCHNER-NAKAYAMA type of gastric tube, which were probably caused by the vagal denervation of the gastric tube, vagal anastomosis after esophagectomy and intrathoracic esophagogastrostomy was performed. In this study, secretory and motorial functions of the stomach were examined in four groups of dogs, which had undergone intrathoracic vagotomy, vagal anastomosis following vagotomy, esophagectomy with intrathoracic esophagogastrostomy, and esophagogastrostomy with vagal anastomosis, respectively.

In the gastric secretion test, cephalic phase secretion was observed 3 or 4 months after vagal anastomosis.

Gastric motility was also improved in the dogs with vagal anastomosis.

京都大学医学部外科学教室第2講座 西嶋義信

### Experimental Studies on Intraventricular Hemorrhage

SENGAI TANAKA The 2nd Surgical Division, Gifu University School of Medicine (Chief : Prof. TAKAO TAKETOMO) Gifu, Japan.

Arch. Jap. Chir. 38 (3) 424~444 (1969)

For the purpose of elucidating pathophysiology of the initial stage of spontaneous intraventricular hemorrhage, experimental intraventricular injection of the autogenous blood was performed in dogs and its effects on CSF pressure, blood pressure, rectal temperature, white blood cell count and cerebral blood flow were examined.

As control non-irritating substances and subarachnoid injection of the autogenous blood were performed. The results of these experiments were discussed. Autopsy findings suggested that the important cause of death was an acute hydrocephalus due to interventricular obstruction and to intense pressure exerted by the intraventricular blood.

## Spread of Paroxysmal Discharge from Tungstic Acid Gel Focus

MAKOTO KAKO The Department of Neurosurgery, Kyoto University. School of Medicine (Chief : Prof. Dr. HAJIME HANDA) Sakyo-ku, Kyoto, Japan.

Arch. Jap. Chir. 38 (3) 445~456 (1969)

In an attempt to assess the role of the corpus callosum in the propagation of seizure discharge, simultaneous recordings of ECoG, SP and depth (CM, Cd, VL, GL, Pul.) were made, both at the original foci and the contralateral homotopic points in an anesthetized cat.

It is concluded that the corpus callosum does play a major role in the spread of IPDs (Isolated Paroxysmal Discharges) from the original focus produced by the topical application of the tungstic acid gel to the contralateral homologous region, especially at the early stage of the developing focus.

京都大学医学部脳神経外科学教室 加古 誠

## Effect of the Tissue Activator of Vascular Walls on Fibrinolytic System in Dogs

KAZUO EBINA The Department of Neurosurgery, Kyoto University Medical School (Director : Prof. Dr. HAJIME HANDA) Sakyo-ku, Kyoto, Japan.

Arch. Jap. Chir. 38 (3) 457~481 (1969)

Tissue activator activity of canine vascular walls was estimated by the fibrin plate methods. The two types of tissue activator were found to distribute in the veins and cerebral artery. One of these, free form activator, was rapidly released to blood on acute bleeding, stimulation of autonomic nerves and inhalation of a variety of mixed gases following by an increase of the fibrinolytic activity in the blood.

京都大学医学部脳神経外科学教室 岡久一夫

## Experimental Study on Radioactive Muscular Clearance in Injuries of Central Nerve and Vessels

FUJIO MIZOGUCHI The 2nd Surgical Division, Juntendo University School of Medicine (Director : Prof. Dr. KENJI TANAKA) Tokyo, Japan.

Arch. Jap. Chir. 38 (3) 482~498 (1969)

The experimental study peripheral circulation by radioisotope muscular clearance presented.  $^{131}\text{I}$ -Na  $3\mu\text{C}$  was injected into gastrocnemius muscle of dog under nembutal anesthesia. In dogs ligated the femoral artery and/or vein, the  $t_{1/2}$  were prolonged markedly immediately after ligation, though recovered gradually as time elapsed. The  $t_{1/2}$  of dogs received arterial ligation and lumbar sympathectomy showed almost the same time as that of normal. Dogs with brain contusion showed the most prolonged  $t_{1/2}$  3~4 days after injuries, and 16 days after recovered completely. In dogs with the spinal injury, the  $t_{1/2}$  was slightly prolonged 2 days after injury.

順天堂大学医学部外科学教室第2講座 溝口藤雄



## Experimental Studies on the Lymphatics of the Esophagus from the Surgical Point of View

SEI SHIRAHATA The 2nd Surgical Division, Kyoto University Medical School (Director : Prof. Dr. CHUJI KIMURA) Sakyo-ku, Kyoto, Japan.

Arch. Jap. Chir. 38 (4) 543~564 (1969)

The investigations on the lymphatic system of the esophagus from clinical and experimental viewpoints would be significant for elucidating the features of lymphatic dissemination of esophageal cancer.

The lymphatics of the esophagus have a close relation with the thoracic duct. Therefore, radioactivities in thoracic duct lymph, venous blood, and regional lymph nodes were examined by using RIHSA injected into the esophagus under various conditions.

This report pertains to the sequence of changes in lymphatic dynamics of the esophagus which occurs following the performance of experiments from the surgical point of view.

京都大学医学部外科学教室第2講座 白羽 誠

## Cholesterol Gallstone Formation in Hamsters Correlated with Histological Findings in Livers and Gallbladders

MINORU TOGO The 2nd Surgical Division, Kyoto University Medical School (Director : Prof. Dr. CHUJI KIMURA) Sakyo-ku, Kyoto, Japan.

Arch. Jap. Chir. 38 (4) 565~580 (1964)

Cholesterol gallstones were produced in golden hamsters by feeding them various kinds of diets for 5-55 days. The histological findings in the livers and the gallbladders were correlated with the incidence of gallstones. There was no evidence to support the concept that infection is primarily associated with the occurrence of cholesterol gallstones. Some aspects of the histological appearance of their livers resembled that seen in diabetes mellitus.

京都大学医学部外科学教室第2講座 東郷 実

## Electromyographic and Histological Studies on Regeneration of Motor Nerve Endings in Dogs.

KAZUMI MIYAZAKI The Department of Orthopedic Surgery, Kyoto University Medical School (Director : Prof. Dr. TETSUO ITO) Sakyo-ku Kyoto, Japan. ; The Department of Orthopedic Surgery, Tenri Hospital, Tenri Nara, Japan.

Arch. Jap. Chir. 38 (4) 581~596 (1969)

The tibial nerve was severed and immediately sutured in dogs. Then, degenerative and regenerative processes of the motor nerve were studied electromyographically (especially by evoked E.M.G.), and compared with histological findings.

It was found that electromyographic findings were correlated approximately with histological observations in various postoperative periods.

Therefore, muscle action potential in response to supramaximal stimulation in evoked E.M.G. is regarded as a useful index of regenerative state of peripheral nerve injury or recovery of the neuromuscular function.

京都大学医学部整形外科学教室・天理病院整形外科 宮崎和躬

## The Fibrinogen-Fibrin System in Human Intracranial Tumor Tissues : An Immunohistological Study

SACHIO NABESHIMA The Department of Neurosurgery, Kyoto University Medical School (Director : Prof. Dr. HAJIME HANDA) Sakyo-ku, Kyoto, Japan.

Arch. Jap. Chir. 38 (4) 597~611 (1969)

Fifty cases of human intracranial tumors have been investigated for localization of fibrinogen by immunofluorescence technique. In most of malignant tumors such as glioblastoma, sarcoma and metastatic carcinoma, a large quantity of fibrinogen was localized in the interstitial spaces. On the other hand, there was no, or a trace of, fluorescence in the benign tumors like meningioma.

The localization of plasminogen in the intracranial tumor tissues was also studied by the similar technique and the role of the fibrinogen-plasminogen system in tumors was discussed.

京都大学医学部脳神経外科学教室 鍋島祥男

## Electrical Impedance Method For Localizing Brain Structures

HARUHIRO SHIMABUKURO The Department of Neurosurgery, Kyoto University Medical School (Director : Prof. Dr. HAJIME HANDA) Sakyo-ku, Kyoto, Japan.

Arch. Jap. Chir. 38 (4) 612~625 (1969)

We have investigated an impedance value of various brain structures both in animals and men, and a specially designed apparatus was used for this purpose.

- (1) At first, the fundamental experiments were performed in order to investigate various factors affecting the impedance value in cats, and the value of impedance (%) was obtained from each thalamic nucleus.
- (2) Clinically, the impedance curve was recorded during stereotaxic encephalotomy for parkinsonisms and centrally situated malignant brain tumors.
- (3) Ultimately, a value of impedance was obtained from various brain tumors.

京都大学医学部脳神経外科学教室 島袋春弘

## The Role of the Mesencephalic Tegmentum upon Manifestation of the Spasmodic Torticollis-like Posture and Ocular Symptomes in Cats

HARUHIRO SHIMABUKURO and KAZUO MORI The Department of Neurosurgery, Kyoto University Medical School (Director : Prof. Dr. HAJIME HANDA), Sakyo-ku, Kyoto, Japan.

Arch. Jap. Chir. 38 (4) 626~632 (1969)

The spasmodic torticollis-like posture was recognized after unilateral destruction of the paramedian mesencephalic tegmentum in the cats.

We studied the correlation between these postures and hitological findings, and moreover discussed to the complicated ocular symptomes.

It was concluded that involvement of the crossing components of the medial tectospinal tract, medial longitudinal fasciculus, and tectorubral tract was thought to be critical for the manifestation of spasmodic rotatory movement of the head.

Various ocular symptomes were noted, such as

- (1) oculomotor palsy, (2) conjugate deviation, (3) nystagmus, and (4) miosis.

京都大学医学部脳神経外科学教室 島袋春弘, 森 和夫

## The Distribution of Intravenously Injected Homologous Spleen Cells

TAKEO TAKAMI Thea 2nd Division Surgical Kyoto University, Medical School (Director : Prof. Dr. CHUJI KIMURA) Department of Surgery, Takamatsu Red-Cross Hospital Takamatsu, Kagawa, Japan.

Arch. Jap. Chir 38 (4) 633~637 (1969)

Spleen cells were labelled with  $^{51}\text{Cr}$ . The labelled spleen cells were injected into homologous recipients. Their distribution was determined at 24 hours after injection and compared with that of labelled Kupffer cells and peritoneal macrophages. Approximately 35% of the spleen cells localized in the recipient liver compared with approximately 80% of the Kupffer cells and 60% of peritoneal cells. The spleen contained about 2% of the injected spleen cells and Kupffer cells but up to 18% of injected peritoneal macrophages. The possible significance of these findings is discussed.

京都大学医学部外科学教室第2講座, 高松赤十字病院外科 高見武夫

## Surgery for Acquired Mitral Valve Disease (I) Long-Term Result

HISAOKI KOIE, KUREO TSUSHIMI, KIYOSHI TATEMACHI, AKIRA SUGITANI, SHOEI YO, YUTAKA KONISHI, YORINORI HIKASA The 2nd Surgical Division, Kyoto University Medical School (Director Prof. CHUJI KIMURA) Sakyo-ku, Kyoto, Japan.

Arch. Jap. Chir. 38 (4) 638~645 (1969)

Long-term follow up study was performed on the patients who survived the mitral surgery. Certain factors related with postoperative improvement of clinical status were studied. When both commissures were separated satisfactorily, the incidence of restenosis was rare. Mitral regurgitation, calcium deposition and certain other factors were analysed in relation to postoperative deterioration.

京都大学医学部外科学教室第2講座 鯉江久昭, 都志見久令男, 立道 清, 杉谷 章, 余 昌英, 小西 裕, 日笠頼則

## **Surgery for Acquired Mitral Valve Disease (II) Analysis of Reoperative Cases**

HISAAKI KOIE, KOKI ABE, KUREO TSUSHIMI, AKIRA SUGITANI, SHIGEHITO MIKI, KIYOSHI TATEMACHI, ATSUMI MORI, YORINORI HIKASA The 2nd Surgical Division, Kyoto University Medical School (Director Prof. CHUJI KIMURA) Sakyo-ku, Kyoto, Japan.

Arch. Jap. Chir. 38 (4) 646~651 (1969)

Twelve reoperative cases of mitral valve disease were presented and were discussed.

All the cases had closed mitral commissurotomy for the initial operation and had open mitral surgery for the second operation. Refusion of mitral valve, unsatisfactory separation of commissures, incidence of traumatic mitral regurgitation and the presence of immobile, fibrotic and often regurgitant mitral valve leaflet were the causes of reoperation.

京都大学医学部外科学教室第2講座 鯉江久昭, 阿部弘毅, 都志見久令男, 杉谷 章, 三木成仁, 立道 清, 森 渥視, 日笠頼則

## **Comparison of Mastisol (2 $\alpha$ -Methylandrostan-17 $\beta$ -ol propionate) and Testosterone Propionate in the Treatment of Advanced and Recurrent Cancer of the Breast**

TAKEO AMAAKI, KOHJI ENOMOTO, SADAHIRO SHIMADA, KIYOSHI NAGAI and NORIO MINAGAWA The Department of Surgery, Keio University School of Medicine, Shinyuku-ku, Tokyo, Japan.

Arch. Jap. Chir. 38 (4) 652~657 (1969)

We were fortunately able to try 2 $\alpha$ -methylandrostan-17 $\beta$ -ol propionate (Mastisol) on advanced or recurred breast cancer, comparing duration of regression and simultaneous androgenic effect with those of testosterone propionate.

Of the 20 patients treated with testosterone propionate, lesions regressed in 5 and progressed in 15. Of the 20 patients treated with Mastisol, lesions regressed in 7 and progressed in 13. Mastisol also affected much less virilization in frequency and in extent of the patients than testosterone propionate.

慶応義塾大学医学部外科学教室 天晶武夫, 榎本耕治, 嶋田貞博, 永井 淳, 皆川規雄

## Growth of Yoshida Sarcoma in the Thymus

HIDETOSHI MIYAWAKI The Department of Surgery, Kobe Municipal Kosei Hospital, Kobe, Japan.

TAKASHI AOYAMA The Department of Radiation Biophysics, Atomic Disease Institute, Nagasaki University School of Medicine, Nagasaki, Japan.

Arch. Jap. Chir. 38 (5), 667~671 (1969)

Susceptibility of the thymus to YOSHIDA sarcoma was compared by implanting the sarcoma cells into the thymus, subcutaneous tissue, liver, spleen and peritoneal cavity and observing the incidence of "take" and size of the tumors on the 7th day after implantation. In the thymus, incidence of "take" was 100 % in contrast to about 50 % in other organs, and the size of the tumor was also much larger in the thymus than in the other organs. These results suggest that the thymus is more susceptible to tumor cells than other tissues.

神戸市立厚生病院外科 宮脇英利  
長崎医科大学原爆病研究所 青山 喬

## Quantitative Evaluation of Drug Effects on Brain Edema

TOSHIHIKO MATSUOKA The 2nd Surgical Division, Gifu University School of Medicine (Chief : Prof. Dr. TAKAO TAKETOMO), Gifu, Japan.

Arch. Jap. Chir. 38 (5), 672~695 (1969)

In order to estimate brain edema quantitatively, cerebellar edema was produced experimentally in albino rats and granular cell density was measured at varying intervals following edema production. Effects of various drugs on brain edema were thus estimated. Hypertonic solution (urea, mannitol or glucose) caused cell density increase, or brain shrinkage, both in healthy and edematous brain, especially in the latter. The rebound phenomenon, which is known to occur in CSF pressure following administration of hypertonic solution, was not observed in the cell density study. Adrenal corticosteroid and CDP-choline were found to be effective on brain edema.

岐阜大学医学部第2外科学教室 松岡俊彦

## A Morphological Study of the Ependyma and the Choroid Plexus Following Injection of Various Drugs into the Ventricles —Clinical and experimental studies using the light and electron microscope—

TOMOHIRO MATSUZAWA The Department of Neurosurgery Juntendo University, School of Medicine (Director : Prof. Dr. KENJI TANAKA), Bunkyo-ku, Tokyo, Japan.

Arch. Jap. Chir. 38 (5), 696~731 (1969)

Direct injection of various contrast materials into the ventricles has been proposed for the radiological study, and also certain drugs are employed for injection into the ventricular cavity for the treatment of central nervous diseases.

The author studied on the pathology of choroid plexus and ependyma in autopsy cases including various brain diseases and the reaction of the ventricular wall were experimentally confirmed by the light and electron microscope.

The studies indicate that the direct injection of the drugs into the ventricle develops inflammatory reaction in the ventricular wall. In choroid plexus, hypersecretion of cerebrospinal fluid are considered. The author confirmed the process of inflammatory reaction by electron microscope and Zeiss-integrations ocular method for the quantitative study of inflammation in choroid plexus.

順天堂大学医学部第2外科学教室 松沢偕広

## Physiological Study of Finger Tremor in Patients of Traumatic Cervical Syndrome

KENTARO KOSHINO, SATORU KUBOTA, NAOKI KAGEYAMA, MAMORU TANAKA, MORIMASA KOHNO, TADAHISA KURIMOTO, YASUHIRO TSUJI and TAKAYUKI NAKAJIMA The Kansai Medical College, Department of Neurosurgery, Mori guchi, Osaka, Japan.

Arch. Jap. Chir. 38 (5), 732~738 (1969)

Various kinds of symptoms are recognized in the patients who are suffering from traumatic cervical syndrome. Finger tremor is one of the commonest symptoms among them but its cause and mechanism are still unknown.

Finger tremor was observed in 67 cases of 226 patients of traumatic cervical syndrome in our clinic. The analysis of frequency distribution of finger tremor revealed the bimodal frequency pattern with dominance at about 9 cycle/sec and 15~20 cycle/sec. The energy of finger tremor which is computed from the frequency distribution pattern through the frequency analyser, remarkably reduced in parallel with relief of the pain due to xylocaine injection in or around the stellate ganglion or the great occipital nerve, and increased by adrenalin or mecholil injection.

Moreover, the frequency distribution patterns of finger tremor in cases of traumatic cervical syndrome are quite different from those in cases of Parkinsonism and hysteria, but have considerable resemblance to those of physiologic tremor which is usually observed on tremogram in normal persons.

These facts suggest that finger tremor in cases of traumatic cervical syndrome is evoked by the stimulation of peripheral nerve, and probably manifested by intensification of the physiologic tremor.

関西医科大学脳神経外科 越野兼太郎, 窪田惺, 景山直樹, 田中衛, 河野守正, 栗本匡久, 辻靖弘, 中島孝之

**Experimental Studies with Gastric Freezing** —Histochemical examination of the gastric mucosa and effect of gastric freezing on the gastric secretory changes by pH indicator method—

RYU AIZAWA The 2nd Department of Surgery, School of Medicine, Iwate Medical University (Director: Prof. Dr. HARUYUKI KANAYA), Iwate Japan.

Arch. Jap. Chir. 38 (5), 739~759 (1969)

Gastric freezing was performed according to the Wangenstein's method. The ordinary balloon and the double balloon devised by us were used and each result was compared and studied histochemically and from its attitude of hydrochloric acid secretion inspected by pH indicator method.

In the patients to whom the double balloon was applied, the SDH-ase activity has decreased for 6 months, thus it was proved by pH indicator method that the gastric freezing using the double balloon played the role of bilateral vagous block.

岩手医科大学第2外科学教室 相沢 竜

# A Study of Plasminogen Activator and Trypsin Inhibitor in Gastric Cancer, Ulcer and Experimental Tumor

TOSHIFUMI TSUCHIYA The 2nd Clinic of Surgery, School of Medicine, Toho University (Director: Prof. Dr. SABURO AWAZU), Ota-ku Tokyo, Japan.

Arch. Jap. Chir. 38 (5), 760~776 (1969)

I measured plasminogen activator and trypsin inhibitor in cancer, ulcer, normal tissue of stomach, subcellular fractions, lymphnodes, ascites of carcinomatous peritonitis and EHRLICH ascites tumor and examined the effects of administering Mitomycin C.

Activator activity had a tendency to increase in gastric cancer tissue, and it is remarkable in middle granules fraction. Also, it was encouraged to increase by dosing Mitomycin C. The remarkable increase was recognized in normal tissue of stomach, lymphnodes with metastatic cancer, asites of carcinomatous peritonitis and EHRLICH ascites tumor by dosing Mitomycin C. Trypsin inhibitor had a tendency to decrease in gastric cancer tissue and increased in lymphnodes with metastatic cancer by dosing Mitomycin C.

Both activator and inhibitor showed no difference in ulcer and in normal tissue of stomach.

東邦大学医学部第2外科学教室 土屋俊文

# Clinical Studies on Extended Radical Operation for Mammary Cancer

ISAMU HARADA The 1st Surgical Division, Yamaguchi University Medical School (Director: Prof. Dr. RIKIO YAMAKI), Ube, Yamaguchi, Japan.

Arch. Jap. Chir. 38 (5), 777~787 (1969)

Forty-six patients have undergone the extended radical mastectomy. Preoperatively, lymphography of the upper extremity and internal mammary venography were done to know whether or not the regional lymph nodes were invaded.

i) There was no definite relation between the localization of mammary cancer and the frequency of parasternal lymph node metastases.

ii) It was difficult to know preoperatively whether or not the parasternal lymph nodes were invaded.

iii) Sometimes, the parasternal lymph nodes were invaded even in the early stage of mammary cancer (Stage 1 of TMN classification).

iv) There was found no complication due to a dissection of the parasternal lymphatics and lymph nodes.

From the foregoing data, it may be concluded that the standard HALSTED operation should be extended to include a dissection of the parasternal lymphatics and lymph nodes.

山口大学医学部外科学教室第1講座 原田 勇

# Absorption of Fat Following Gastric Resection

EIICHI SHIMAZU, KYOICHI MURASE, MITSU HARU ANDO, KAZUO KAYA, HIDETOMO INAGAKI, SHIGERU YAMAGUCHI, TOSHIO YOSHIDA, JUNJI HAYASHI and YUTAKA WATANABE The 1st Department of Surgery, Gifu University School of Medicine (Chief: Prof. Dr. KIYOSHI INADA), Gifu, Japan.

Arch. Jap. Chir. 38 (5), 788~794 (1969)

We performed the fat absorption test, using <sup>131</sup>I-Triolein, on 42 patients prior to and three weeks following gastric operation.

Billroth I group (19 patients): The total blood level was lower than control and showed a peak 4 hours after ingestion. Fecal fat level was  $1.5 \pm 0.7$  percent.

Billroth II group (19 patients): The total blood level was various. Fecal fat recovery was  $1.9 \pm 0.9$  percent.

A comparison of radioactivity in blood and feces between pre- and post-operation was performed on the same patient.

岐阜大学医学部第1外科学教室 島津栄一, 村瀬恭一, 安藤充晴, 嘉屋和夫, 稲垣英和, 山口 茂, 吉田敏生, 林 淳治, 渡辺 裕

# Clinical Studies of Cephalexin (Lilly) in Surgical Infections

RYOJI ISHII, HISAYA ISHIBIKI, SHIRO OSUGA, TOYOJI TANAKA and MORIHIRO SAHEKI The Department of Surgery, School of Medicine, Keio University (Chief : Prof. Dr. NOBUKATSU SHIMADA), Shinjyuku-ku, Tokyo, Japan.

Arch. Jap. Chir. 38 (5), 795~799 (1969)

The MIC values of 49 strains of Staphylococcus aureus to Cephalexin distributed mostly at the range of 1.56 to 12.5 mcg/ml. The peak blood levels of Cephalexin 250 mg and 500 mg was 8.1 and 12.4 mcg/ml respectively at 1 to 2 hours after a single oral administration, and there observed very little in the blood after 6 hours.

Clinical response of Cephalexin in 21 cases mostly of superficial infections was studied at the dosage of Cephalexin 0.25 to 2.0 gm daily for 3 to 12 days and the effectiveness was 76.2%.

慶応義塾大学医学部外科学教室 石井良治, 石引久弥, 大菅志郎, 田中豊治, 佐伯守洋

# Precocious Puberty with Fits of Laughter and with a Large Cystic Mass on the Floor of the Third Ventricle (Case Report)

KAZUO MORI The Department of Neurosurgery, Kyoto University Medical School (Chief : Prof. Dr. HAJIME HANDA), Sakyo-ku, Kyoto, Japan.

Arch. Jap. Chir. 38 (5), 800~804 (1969)

One rare case of sexual precocity with fits of laughter was presented. Radiological examinations revealed that a cystic mass of a size of golf-ball located on the floor of the third ventricle.

京都大学医学部脳神経外科学教室 森 和夫

# An Experience of Successful Surgical Correction for Ebstein's Anomaly with Prosthetic Tricuspid Valve

KUREO TSUSHIMI, YORINORI HIGASA The 2nd Surgical Division, Kyoto University Medical School (Director : Prof. Dr. CHUJI KIMURA), Sakyo-ku, Kyoto, Japan. NORIKAZU TATSUTA The Tenri Hospital Department of Cardio, vascular Surgery (Chief : Dr. TOSHIHIRA YAMAMOTO), TENRI, Nara, Japan.

Arch. Jap. Chir. 38 (5), 805~811 (1969)

Twenty-year-old male was admitted to Kyoto University Hospital complaining of cyanosis and clubbed fingers. On physical examinations, systolic murmur was heard best at left sternal border of fourth intercostal space and it radiated to the apex. His electrocardiogram showed complete right bundle branch block and cardiac enlargement was found in his chest X-ray. EBSTEIN's anomaly was confirmed by the findings of cardiac catheterization and selective angiography which revealed enormously dilated right atrium and downward displacement of tricuspidal leaflets. With the aid of extracorporeal circulation, replacement with STARR-EDWARDS caged ball valve 4M was performed after excision of the normally and abnormally positioned leaflet of tricuspid valve. The patient had an uneventful postoperative course except several episodes of arrhythmia. Two months after operation, cardiothoracic ratio of the patient reduced considerably and hemodynamic status is excellent.

京都大学医学部外科学教室第2講座 都志見久令男, 日笠頼則  
天理病院心臓血管外科 竜田憲和

## Humoral Factors which Control the Motor-Function of Pedunculated and Free Transplanted Gastrointestinal Tubes for Esophageal Reconstruction

SEIJI YUKIMORI 2nd Surgical Division, Kyoto University Medical School  
(Director : Prof. Dr. CHUJI KIMURA), Sakyo-ku, Kyoto, Japan.

Arch. Jap. Chir. 38 (6), 777~795 (1969)

In order to examine the role of gastrin as a humoral factor which controls the motor-function of pedunculated and free transplanted gastrointestinal tubes for esophageal reconstruction, effects of intravenous injections of gastrin-like tetrapeptide on the jejunum, ileum, colon, Pavlov pouches and free transplanted gastric fundic pouches were examined in dogs.

It is concluded that gastrin induces the peristalsis from which propulsion of intestinal contents results, is a mediator of the so-called gastrocolic response, and promotes the motor-function of the antethoracically transplanted pedunculated colonic tubes for esophageal reconstruction in clinical cases, especially, in bypass operation.

京都大学医学部外科学教室第2講座 行森清治

## Fundamental and Clinical Studies on Pulsatile Echoencephalography

YOSHITOMO KASHIKI 2nd Surgical Division, Gifu University School of Medicine  
(Chief : Prof. Dr. Takao Taketomo), Gifu, Japan.

Arch. Jap. Chir. 38(6), 796~824 (1969)

Pulsatile echoencephalography, which is a recently developed method of examining intracranial state dynamically, was studied as for its fundamental aspects and clinical application. Basic characters and mechanism of generation of pulsatile midline-echoencephalogram were investigated by clinical and model experiments. ECG, extracranial rheogram and pulsatile echoencephalogram were recorded simultaneously in cases of various intracranial diseases. Time lags among these curves were measured and their relation to the states of intracranial pressure and cerebral circulation was studied.

岐阜大学医学部第2外科学教室 榎木良友

## Effects of Ether Inhalation on the CNS Activities of Cats

HITOSHI MITANI Tokyo Womens Medical College, Shinjuku-ku, Tokyo, Japan.

Arch. Jap. Chir. 38 (6), 825~833 (1969)

The effects of ether inhalation on the CNS activities were studied in cats with chronic brain electrodes. Ether inhalation induced biphasic action on the CNS, i.e., during stages I, II, III and IV. EEG showed a gradual flattening and then hypersynchronous seizures appeared in the rhinencephalic structures which propagated to the neocortex. The midbrain reticular formation was not involved by the seizure. The reticular MUA (multiple unit activity) showed only a gradual decrease. However, the MUA of the rhinencephalic structures and the sensorimotor cortex decreased initially and then they showed an abrupt and explosive increase when the EEG seizure in these brain areas.

東京女子医科大学麻酔学教室 三谷 仁

## Experiences with Gelofusine as Perfusate in Extracorporeal Circulation with Intentional Hemodilution

TOSHIHIKO BAN and NORIKAZU TATSUTA The Department of Cardiovascular Surgery, Tenri-Hospital (Chief : Dr. TOSHIHIRA YAMAMOTO), Tenri, Nara, Japan.

YORINORI HIKASA 2nd Surgical Division, Kyoto University Medical School  
(Director : Prof. Dr. CHUJI KIMURA), Sakyo-ku, Kyoto, Japan.

Arch. Jap. Chir. 38 (5), 834~839 (1969)

52 cases of open heart operations were carried out in intentional hemodilution technique. Gelofusine, a modified gelatine solution were used as perfusate. The urine output was satisfactory by the use of diuretics and  $\beta$ -stimulant and so total oxygenator reinfusion could be completed in short period. The changes of plasma hemoglobin, serum electrolyte, serum protein and serum amino acid were also studied.

From these studies it was found the superiority of Gelofusine as priming solution in such hemodilution technique.

天理病院心臓血管外科 伴 敏彦, 竜田憲和  
京都大学外科学教室第2講座 日笠頼則



## Significance of Duration of Symptoms in the Prognosis of Gastric Carcinoma

HIDETOSHI MIYAWAKI, KOSHIRO UENO, and TAKUYA CHIHARA

Department of Surgery, Kobe Municipal Kosei Hospital, Hyogo-ku, Kobe, Japan

Arch. Jap. Chir. 38 (6), 840~843 (1969)

All in-patients who were operated for gastric carcinoma in Kobe Municipal Kosei Hospital during 1963~68, were followed.

From a statistical analysis of the case notes, it has been suggested that the duration of symptoms is one of the significant factors in prognosis and bears some relation to resectability and curability.

神戸市立厚生病院外科 宮脇英利, 上野孝四郎, 千原卓也