



TITLE:

表紙ほか

AUTHOR(S):

CITATION:

表紙ほか. 日本外科宝函 1981, 50(1)

ISSUE DATE:

1981-01-01

URL:

<http://hdl.handle.net/2433/208512>

RIGHT:

ARCHIV
Für
Japanische Chirurgie

Bd 50 Index

日 本 外 科 宝 函

第 50 卷 総 目 次

CHIRURGISCHE UNIVERSITAETSKLINIK
KYOTO JAPN

(Arch Jpn Chir)

京都大学医学部外科整形外科学教室内

(日 外 宝)

日本外科宝函編集室

CONTENS OF VOLUME 50

Topics

Pulsatile Cardiopulmonary Bypass and Profound Hypothermia	ATSUMI MORI (1)
Extended Radical Operation for Cancer of the Pancreas	TAKASHI SUZUKI (251)
Management of Ventricular Shunt Complications	KOREAKI MORI (403)
Artificial Liver	KAZUE OZAWA (557)
Treatment of Carcinoma of the Esophagus	SEI SHIRAHA (647)
Vascular Prosthesis	YOSHIFUMI OKAMOTO (727)

Review

Anatomy and Function of the Pylorus	SADAO OKAMURA, et al (405)
---	------------------------------

Original Articles

Techniques of Valvuloplastic Surgery of the Aortic Valve Prolapsed Into a Ventricular Septal Defect	NORIDAZU TATSUTA (3)
Vagal Influence on Gastrointestinal Histamine in the Rat	SEONG-EON KIM (14)
Immunological Studies on Esophageal Cancer —Cellular Immunocompetence and Histological Responses in Main Tumor and Regional Lymph Nodes in Esophageal Cancer Patients—	MASAAKI OKA (29)
Induction of Hepatoma in Mice by Direct Deep Black-Extra (DDB-EX) and Occurrence of Serum AFP	ISAMU ASADA, et al (45)
Relationship Between Appearance of AFP-Producing Cells and Serum AFP Levels in Chemically Induced Mouse Hepatoma	ISAMU ASADA, et al (56)
Studies on Surgical Adjuvant Chemotherapy for Colorectal Cancer and Administration of Neocarzinostatin into the Lumen of the Colon or Rectum using a Double Balloon Catheter and Iontophoresis	SHINJI AKAO (67)
A Study on Non-Specific Immunity of Whole Body Irradiated Mice	SEIICHI KINOSHITA (83)
Clinical Study of the Cervical Intra-Discal Pressure	HIROTSUGU ODA (95)
Clinical Study on Selective Arteriography of the Spinal Cord in Disorders of the Thoracic and Thoraco-Lumbar Region	TERUAKI SHIBATA (117)
Study on Pathogenesis on Thoracic Outlet Syndrome —Clinical and Morphological Study—	TETSUO IMAGAMA (143)
Log-Term Pacing in Conscious Dogs with Experimental Heart Block: Hemodynamic Changes at Rest and during Exercise	SHINJI MURATA (171)
Chemical Analysis of Gallstones [1] Extraction and Quantification of Gallstone Components	SUMIO MUKAIHARA (190)
Studies on the Pathogenesis of Stress Ulcers	TOSHISHIGE SHIMOI (253)
Gallstones in Western Japan —Epidemiologic Factors Affecting the Type and Location of Gallstones—	YORINORI HIKASA, et al (272)
Effects of Enflurane on the Brain Electrical Activities of Experimental Seizures in Cats	NOBUKATA URABE (289)
Clinical Studies on Cervical Osteochondrosis —In Special Reference to Type 1 of Myelopathy in Our Classification—	TATSUHIKO MIYAMOTO (295)

Studies on Experimental Cervical Spondylotic Myelopathy.....	SHUNKA NISHIJIMA (313)
Epidemiological and Clinical Study of Ossified Yellow Ligament in the Thoracic Spine	KAZUNARI TSUE (330)
Quantitative Analysis on Preoperative Left Heart Volume in Tetralogy of Fallot The effect on the results and hemodynamics after total repair.....	NAOKI SETSUIE (414)
Clinical Studies on the Segmental and Conductive Spinal Evoked Potentials	HIRONOBU KOTANI (426)
Computed Tomography of the Thoracic Canal —Experimental and Clinical Studies—.....	SHUJI NAKAMURA (445)
Genetic Study for Ossification of the Spinal Ligaments	NOBUO SETO (461)
Chemical Analysis on Gallstones [II] Classification and Composition of Human Gallstones	SUMIO MUKAIHARA (476)
Surgical Correction of the Inferior Vena Cava Obstruction with Budd-Chiari Syndrome	KANJI IWAHASHI (559)
Application of a Microwave Tissue Coagulator to Hepatic Surgery —The Hemostatic Effects on Spontaneous Rupture of Hepatoma and Tumor Necrosis—.....	KATSUYOSHI TABUSE, et al (571)
Studies on Silver Reactive Cells: The Relation of Pancreatic Islet Cells to Zinc.....	MASAHISA NAKAGAWA (580)
Studies on Silver Reactive Cells: Histochemical Identification of Silver Reactive Cells in the Human Pituitary Gland	MASAHISA NAKAGAWA (589)
Clinical and Experimental Studies of the Relationship Between Phasic Mitral Flow and Mitral Valve Echogram: Echographic Evaluation of Annuloplasty for Mitral Regurgitation.....	HIROSHI ISHIHARA (649)
Experimental and Clinical Studies on Various Methods of Myocardial Protection —With Special Reference to Mannitol-Insulin-Potassium(MIK)-Solution	KATSUHIKO MURATA (669)
Simplified Determination of Copper, Zinc and Manganese in Plasma and Bile by Flameless Atomic Absorption Spectrometry.....	TSUKASA SEKIYA, et al (729)
Determination of Serum Tocopherols by High Performance Liquid Chromatography.....	HITOSHI KATO, et al (740)
Relationship between Autonomic Innervation and Hemodynamics of the Gastric Tube for Esophageal Reconstruction, Especially the Effect of Thoracic Sympathectomy on the Microcirculatory Disturbance in the Gastric Tube	TOSHIAKI MII (747)
Studies on the Sensitivities of Esophageal Cancer to Anticancer Agents and the Supplementary Chemotherapy Combined with Surgical Treatment...	YASUSHI MASAKI (769)
In Vitro Aging of Pyridinoline Crosslinks in Bone and Tendon Collagens...	KATSUJI SHIMIZU, et al (789)
Immunosuppressive Activity of the Serum in Patients with Brain Tumors and Various Neurological Disorders —Anti-Sheep Red Blood Cell Plaque-Forming Cell Response in Mouse Spleens	KAZUO IWAKI (796)
Lymphocytes Reactivities Against Rat Neurogenic Tumor: Natural Killer and Suppressive Activities	YASUHIKO TOKURIKI (809)
Clinical Studies on Cervical Osteochondrosis —Reassessment of Our Classification for Myelopathy—.....	AKIRA MATSUOKA (826)

Clinical Studies

Late Results of Open Mitral Commissurotomy	
—Factors Influencing Long-Term Functional Rehabilitation—	YUTAKA KONISHI, et al (202)
Surgical Treatment of Esophageal Varices in Portal Hypertension	AKIHIKO GOTO, et al (212)
Clinical Application of a New Intravenous Fat Emulsion, "Venolipid"	HIROSHI TANIMURA, et al (219)
Acute Gastric Anisakiasis	
—with Special References to Clinical Features and its Roentgenological and Endoscopic Findings—	TADAKAZU YOH (229)
Alumina-Ceramics (Bioceram®) as the Implant Material in	
Anterior Cervical Fusion	YOSHIFUMI ODA (352)
Surgical Treatment for Ruptured Aneurysm of Sinus of Valsalva	TOSHIHIKO SAGA, et al (358)
Surgical Re-establishment of the Arterial Circulation in the Leg in Buerger's Disease	
—with special reference to the efficacy of prostaglandin	
E ₁ Used Concomitantly	YOSHIFUMI OKAMOTO, et al (501)
Retrospective Evaluation of the Operative Methods for	
Cancer of the Rectum	AKIHIKO GOTO, et al (509)
Monostotic Fibrous Dysplasia of the Rib	KAZUAKI MINAMI (516)
Intraventricular Hemorrhage in Blunt Head Injury	TOYOSHIRO YAMAMOTO, et al (526)
Surgical Treatment for Aortic Stenosis Associated with Narrow Annulus	
	KAZUAKI MINAMI, et al (599)
Clinical Application of Ensure® in Surgical Fields	TOHRU SAITO, et al (611)
Surgical Treatment of Type B Complete Atrioventricular Canal	KAZUAKI MINAMI, et al (689)
Evaluation of the Amylase Creatinine Clearance Ratio in Postoperative Patients	
	AKIRA TANAKA, et al (699)
Clinical Evaluation of Immunochemotherapy with Streptococcal Preparation	
"OK-432" on Inoperable Advanced Cancers	YOSHINORI NIO, et al (704)
A New Technique for Correction of Total Anomalous Pulmonary Venous	
Connection to the Right Atrium Using a Flap of the Right Atrial Wall	
	RYUSUKE MURAOKA, et al (860)
Correction of the Nasal Deformities Associated with the Unilateral Cleft Lip	TAKU NARA, et al (867)

Case Reports

A Case of Lipoma of the Terminal Ileum Showing Intussusception and Melena	YOSHINORI NIO (235)
Malignant Melanoma of the Rectum Report of One Case	HIROYUKI NOGUCHI (242)
Congenital Coronary Arterial Fistula	
—A Case Report—	KAZUAKI MINAMI, et al (366)
Recurrent Intestinal Behçet	
—A Case Report—	YOH KASAHARA, et al (377)
Aseptic Necrosis of the Femoral Head after Pregnancy	AKIRA HATTORI, et al (534)
Aspergillosis Forming Fungus Ball. A Report of case	YOSHIFUMI OKAMOTO, et al (539)
Two Cases of Calcifying Splenic cyst	MAKOTO YAGI, et al (619)
Reconstruction of an Upper Lip and the Colodoma in the Nasal	
Ala Accompanying with Freeman-Sheldon Syndrome	TAKU NARA (626)
Microwave Tissue Coagulation in Partial Splenectomy for	
Non-parasitic Splenic Cyst	KATSUYOSHI TABUSE, et al (711)
Heterotopic Bone Formation in the Scar of Abdominal Surgery	YOH KASAHARA, et al (876)

An Isolated Traumatic Hernia of Right Diaphragm Presenting a Mashroom-shaped Lesion	TAKESHI IDA, et al (885)
The Coexistence of Benign Papillary Adenoma and Adenocarcinoma of the Ampulla of Vater	KAZUHIKO TSUBOI, et al (891)
A Case of an Intrahepatic Fish Bone Penetration —Possibility of the Preoperative Diagnosis by CT scan—.....	KAZUHIKO TSUBOI, et al (899)
Hemolytic Anemia after Open Heart Surgery of Endocardial Cushion Defect with Polysplenia Syndrome	TOSHIHIKO SAGA, et al (904)
A Case of Suspected Spontaneous Rupture of Splenic Epidermoid Cyst.....	HIDEO KIM, et al (911)

第 50 卷 総 目 次

話 題

拍動流体循環と超低温法	森 渥 視 (1)
肺癌の拡大根治手術	鈴 木 敏 (251)
脳室シャントの合併症予防	森 惟 明 (403)
人工肝臓——その現状と将来への展望——	小 澤 和 恵 (557)
食道癌治療について	白 羽 誠 (647)
人工血管	岡 本 好 史 (727)

綜 説

幽門と解剖と機能	岡 村 貞 夫, 他 (405)
----------	--------------------

原 著

心室中隔欠損に脱転せる大動脈弁に対する弁形成術手技	龍 田 憲 和 (3)
迷走神経の胃腸管ヒスタミンに及ぼす影響	金 盛 彦 (14)
食道癌の免疫学的研究 ——食道癌患者における細胞性免疫能と主病巣および所属リンパ節の動態——	岡 正 朗 (29)
Direct Deep Black-Extra (DDB-EX) によるマウス肝癌の 発生とその血中 AFP 値	麻 田 勇, 他 (45)
マウス肝癌における AFP 陽性細胞の出現と血中 AFP 値の関係	麻 田 勇, 他 (56)
結腸直腸癌の手術合併症治療法に関する研究, とくに Double ballon catheter および電気泳動を応用した局所投与法	赤 尾 伸 二 (67)
放射線照射の細胞性免疫に及ぼす影響の研究 (Ⅱ) 全身照射マウスによる検射	木 下 誠 一 (83)
頸椎椎間板内圧測定に関する臨床的研究	小 田 裕 胤 (95)
胸椎・胸髄疾患の選択的脊髄動脈撮影に関する研究	柴 田 輝 明 (117)
胸敦出口症候群の病態に関する研究 ——臨床的及び形態学的研究——	今 釜 哲 男 (143)
完全房室ブロック作製有意識犬の長期ペーシング 安静時と運動負荷時の循環動態の変化	村 田 真 司 (171)
胆石の化学的分析 第 1 編: 胆石構成成分の抽出法と定量法に関する検討	向 原 純 雄 (190)
ストレス潰瘍の成因に関する研究	下 井 利 重 (253)
西日本における胆石症 ——胆石の種類及び所在部位に関する疫学的研究——	日 笠 頼 則, 他 (272)
実験的癲癇ネコにおける脳電気活動におよぼすエンフルレンの影響	浦 部 伸 方 (289)
頸部脊椎骨軟骨症の臨床的研究 ——脊椎症 I 型について——	宮 本 龍 影 (295)
頸部脊椎症に関する実験的研究	西 嶋 雋 嘉 (313)
胸椎黄色靱帯骨化に関する疫学的・臨床的研究	津 江 和 成 (330)
左心低形成を伴うファロー四徴症根治手術の臨床的研究: とくに左房・左室容積の根治手術成績ならびに 術後血行動態に及ぼす影響に関する検討	節 家 直 己 (414)

分節性及び伝導性脊髄誘発電位に関する臨床的研究	小 谷 博 信 (461)
CT 所見からみた胸椎椎管腔の形態に関する研究	中 村 修 二 (461)
脊柱諸靱帯骨化の素因に関する遺伝学的検討	
——家系調査を中心にして——	瀬 戸 信 夫 (461)
胆石の化学的分析	
第2編：胆石の分類法と構成成分組成に関する研究	向 原 純 雄 (476)
Budd-Chiari 症候群を伴った下大静脈閉塞症の外科治療	岩 橋 寛 治 (559)
マイクロ波組織凝固装置の肝外科臨床への応用	
——肝癌自然破裂に対する止血および腫瘍壊死効果——	田 伏 克 惇, 他 (571)
銀反応陽性細胞に関する研究：	
脾ラ氏島細胞と亜鉛反応との関連性	中 川 正 久 (580)
銀反応陽性細胞に関する研究：	
ヒト下垂体銀反応陽性細胞の組織化学的研究	中 川 正 久 (589)
僧帽弁エコー図と弁口血流波形の関係からみた	
僧帽弁輪縫縮術の評価法に関する実験的ならびに臨床的研究	石 原 浩 (649)
各種心筋保護法の実験的、臨床的検討	
特に Mannitol-Insulin-Potassium(MIK)-Solution による	
間歇的冷却冠灌流法の臨床応用について	村 田 雄 彦 (669)
フレームレス原子吸光分光光度計による血漿および	
胆汁中銅、亜鉛、マンガンの測定	関 谷 司, 他 (729)
高速液体クロマトグラフィーによる血清トコフェロール同族体の測定	加 藤 仁 司, 他 (740)
食道再建用胃管の自律神経支配とその循環動態および	
血行改善策としての胸部交感神経切除術	三 井 俊 明 (447)
食道癌の制癌剤感受性と手術補助制癌剤投与法に関する研究	正 木 康 史 (769)
骨・腱コラーゲン、ビリジノリン架橋の in vitro aging について	清 水 克 時, 他 (789)
脳疾患、特に脳腫瘍患者血清の抗体産生抑制作用に関する研究	岩 城 和 男 (796)
実験脳腫瘍におけるナチュラルキラー細胞及びサプレッサー T 細胞に関する研究	徳 力 康 彦 (809)
頸部脊椎骨軟骨症の臨床的研究	
——脊髄症の病型分類の再検討——	松 岡 彰 (826)

臨 床

直視下僧帽弁交連切開術後の遠隔成績	
——とくに術後機能回復に影響する因子について——	小 西 裕, 他 (202)
門脈圧亢進症における食道静脈瘤の外科的治療	後 藤 明 彦, 他 (212)
新しい静注用大豆油乳剤 Venolipid の臨床応用	谷 村 弘, 他 (219)
急性胃アニサキス症の検討	
——特に臨床像とレトゲン所見および内視鏡について——	楊 忠 和, 他 (229)
セラミックス・インプラント (Bioceram®) による頸椎前方固定の経験	織 田 祥 史, 他 (352)
バルサルバ洞動脈瘤の外科治療	佐 賀 俊 彦, 他 (358)
バーチャ病における下腿動脈血行再建術 Prostaglandin E ₁ の併用効果について	岡 本 好 史, 他 (501)
直腸癌の手術々式の評価について	後 藤 明 彦, 他 (509)
肋骨に発生する Monostotic fibrous dysplasia	南 一 明 (516)
脳室内出血を主体とした閉鎖性頭部外傷の 5 例	山 本 豊 城, 他 (526)
狭小弁輪を伴う大動脈狭窄症の外科治療	南 一 明, 他 (599)

外科領域における経腸栄養剤 Ensure® の臨床応用	斎藤 徹, 他 (611)
B型完全型心内膜床欠損症の手術	南 一明, 他 (689)
術後脾炎診断におけるアミラーゼ・クレアチニンクリアランス比の有用性の評価	田中 明, 他 (699)
OK-432 (Picibanil) による末期進行癌の免疫化学療法	仁尾義則, 他 (704)
右房還流型総肺静脈還流異常症に対する有茎右壁を利用した手術法	村岡隆介, 他 (860)
片側唇裂に伴う外鼻変形の修復	奈良 卓, 他 (867)

症 例

腸重積と大量下血を来した回腸脂肪腫の1例	仁尾義則, 他 (235)
直腸悪性黒色腫の1例	野口博志, 他 (242)
先天性冠動脈瘻の1手術治験例	南 一明, 他 (366)
腸型ベーチェットの再発例	笠原 洋, 他 (377)
妊娠中に生じたと思われる無腐性大腿骨頭壊死の1例	服部 彰, 他 (534)
Fungus ball を形成した肺アスペルギルス症の1治験例	岡本好史, 他 (539)
石灰化脾嚢腫の2例	八木 誠, 他 (619)
Freeman-Sheldon 症候群の口唇および鼻翼再建例	奈良 卓 (626)
マイクロ波組織凝固法による脾部分切除術 ——脾嚢腫に対する臨床応用——	田伏克惇, 他 (711)
腹壁手術創瘢痕内異所性骨形成	笠原 洋, 他 (876)
胸部レ線に特異な陰影を呈した肝副葉の1症例	井田 健, 他 (885)
Vater 乳頭部に乳頭状腺腫と高分化型腺癌の共存した1例	壺井和彦, 他 (891)
肝内魚骨刺入の1例 ——CT scan による術前診断の可能性について——	壺井和彦, 他 (899)
多脾症候群に合併した心内膜床欠損症根治術後に発症した 高度機械的溶血性貧血に対する手術治験例	佐賀俊彦, 他 (904)
自然破裂を疑った脾類表皮嚢腫の1例	金 秀男, 他 (911)
第12回近畿脳腫瘍研究会	(383)
第13回近畿脳腫瘍研究会	(633)
昭和55年京都大学脳神経外科学教室同門会集談会	(718)
第11回中国・四国神経外傷研究会	(396)
第12回中国・四国脳神経外科談話会抄録	(543)

INDEX OF VOLUME 50

Author Index

A

Akao, Shinji	67
Aoshima, Minoru	860
Asadsa, Isamu	45, 56

C

Chiba, Yukio	202, 599, 689
--------------------	---------------

F

Fukuda, Jinzo	212
Furuta, Haruhiko	509

G

Goto, Akihiko	212, 509
---------------------	----------

H

Hajiro, Akira	619
Handa, Hajime	352
Hashimoto, Masao	242
Hattori, Akira	534
Hayashi, Masatomo	212, 509
Hayashidera, Tadashi	366, 689
Henmi, Kimio	235, 699, 704
Higuchi, Keiichi	789
Hikasa, Yorinori	202, 219, 272, 366, 599, 611, 689, 729, 740
Hirata, Kazuo	202, 366, 599, 689
Higo, Shogoro	516
Horio, Shuji	358

I

Ichikawa, Toshihiro	699, 704
Ichimiya, Genta	242
Ida, Takeshi	885
Iemura, Junzo	904
Imagama, Tetsuo	143
Imanishi, Yoshio	876
Inaba, Hitoshi	534
Inamoto, Takashi	611
Inui, Hiroshi	509

Ishihara, Hiroshi	202, 599, 649, 689
Iwahashi, Kanji	559
Iwaki, Kazuo	796

K

Kamata, Toshio	272
Kano, Nobuyasu	212, 509
Kasahara, Yoh	377, 876
Katayama, Osamu	904
Kato, Hitoshi	219, 272, 740
Katori, Ryo	358
Katsumi, Masaharu	242, 405, 571, 711, 911
Kawai, Jun	358, 904
Kwai, Shuji	377
Kikuchi, Masatomo	867
Kim, Hideo	911
Kim, Seong-Eon	14
Kinoshita, Seiichi	83, 235
Kyoku, Inshin	760
Kyoku, Inshin	860
Kobayashi, Akira	860
Kobayashi, Nobuaki	219, 272, 611
Kokubo, Mitsuhara	509
Konishi, Yutaka	202, 366, 599, 689
Kono, Hirotoshi	911
Kono, Nobuji	403
Kotani, Hironobu	414
Kusumoto, Yukihiro	904
Kuyama, Takeshi	377, 876

M

Matsuda, Katsuhiko	202, 366, 599, 689
Matsumoto, Hiroki	377
Matsumoto, Mitsuhiko	619
Matsumoto, Yoshiro	45, 56
Matsuoka, Akira	826
Masaki, Yasushi	769
Maruyama, Keisuke	219, 272
Minami, Kazuaki	202, 352, 366, 516, 599, 689
Miki, Kiichiro	219, 272
Miyamoto, Tatsuhiko	295

Miyakawa, Mieko	45
Mizutani, Youichi	534
Mori, Atsumi	1, 516
Mori, Koreaki	403
Morimoto, Taisuke	885
Muraguchi, Tomohiko	202, 599, 689
Muraoka, Ryusuke	860
Murata, Katsuhiko	669
Murata, Shinji	171, 202, 599, 689
Mukaihara, Sumio	190, 219, 272, 476

N

Nakajima, Masaki	516
Nakajima, Yoshiro	891, 899
Nakagawa, Masahisa	580, 589
Nakamura, Shuji	445
Nakamura, Yoshihide	904
Nakano, Hiroyuki	860
Nakase, Akira	885
Nakayama, Kengo	501, 539
Nakamoto, Kouichi	235
Nagao, Masatoshi	899
Nagata, Norikazu	891
Nagase, Masao	272
Namikawa, Shoji	516
Nara, Taku	626, 867
Nishijima, Shunka	313
Nishimura, Kazumasa	899
Nishioka, Takasumi	358, 904
Nio, Yoshinori	235, 699, 704
Nitta, Naoki	235, 699, 704
Noguchi, Hiroyuki	242, 911
Nomoto, Shinichi	860
Koritake, Shozo	358, 904

O

Oogaki, Kazuhisa	611
Oda, Hirotugu	95
Oda, Yoshifumi	352
Ozawa, Kazue	557
Ogino, Masaaki	534
Ogata, Masahiro	526
Oka, Masaaki	29
Oka, Hiroshi	358, 904

Okada, Yoshio	516
Okamoto, Yoshifumi	501, 539, 727, 885
Okamura, Sadao	403
Oku, Hidetaka	358, 904
Onitsuka, Atsuyoshi	212, 509
Osaragi, Masataka	501

R

Ryo, Kiyo	242
-----------------	-----

S

Saga, Toshihiko	358, 904
Sato, Tomonobu	219, 611
Saito, Akihiro	860
Saito, Tohru	219, 611
Saito, Toshiaki	212, 509
Saika, Toshio	212
Sawamura, Toshihiko	212
Sekiya, Tsukasa	219, 729
Seto, Nobuo	461
Setoyama, Motoichi	272
Setsue, Naoki	414
Shibata, Teruaki	117
Shiraha, Sei	377, 647
Shiraishi, Yoshisada	202, 599, 689
Shimada, Tsuneji	619
Shimizu, Katsuji	789
Shimoi, Toshishige	253
Shirotani, Hitoshi	358, 904
Shinohara, Toru	904
Soloway, Roger D.	272
Sono, Jun	516
Sonobe, Narumi	876
Sudo, Takaaki	377
Sunagawa, Akio	904
Suzuki, Takashi	251

T

Tabuse, Katsuyoshi	571, 711, 911
Tanaka, Akira	253, 699, 704
Tanaka, Shigeru	377, 876
Tashi, Masahiro	358
Takahashi, Hiroshi	219, 611
Takano, Masataka	619

Takeda, Toshio	789
Takenaka, Masafumi	619
Tanimura, Hiroshi	219, 272, 611, 729, 740
Tatsuta, Norikazu	3, 202, 366, 599, 689
Tsuboi, Kazuhiko	891, 899
Tsue, Kazunari	330
Tsuhata, Kenji	242
Tsushimi, Kureo	229
Tobe, Takayoshi	45, 56
Tokuriki Yasuhiko	352, 809
Tokusawa, Eitetsu	619
Tomita, Ryosho	212, 509
Toshimitsu, Takashi	619
Totsuka, Tetsuo	619

U

Ueda, Ken	860
Ueda, Tadashi	366, 689
Umemoto, Takuya	212
Umemura, Hiroya	377, 876
Urabe, Nobukata	289

W

Wakaki, Nobuo	358, 904
Watanabe, Hiroshi	501

Y

Yagi, Makoto	619
Yamada, Kinya	885
Yamada, Yukikazu	377, 876
Yamamoto Michiko	891
Yamamoto, Shunji	891, 899
Yamamoto, Toyoshiro	526
Yamamuro, Takao	789
Yamasato, Ario	202, 599, 689
Yamauchi, Hajime	212, 509
Yoh, Tadakazu	229
Yokota, Michio	860
Yokoyama, Tatsuo	904
Yoshida, Keisuke	611
Yoshida, Osamu	45
Yoshii, Masao	891, 899

Subject Index

A

Abnormal papillary muscle.....	689
ACTH producing cell.....	589
Adjuvant chemotherapy.....	67
Advanced cancer	704
AFP	56
Aging	789
Alar deformity	867
Ampulla of Vater.....	891
Amygdaloid-kinking	289
Amylase creatinine clearance ratio	699
Anastomotic stricture	860
Anisakiasis	229
Ankylosing hyperostosis of the spine	461
Ankylosing spondylitis.....	461
Anterior fusion	352
Anterior spinal artery	117
Anti-convulsant	289
Aortic stenosis	599
AR with VSP	3
Argyrophil cell	580
Argyrophil cell	589
Arteriovenous anastomosis	747
Aseptic necrosis.....	534
Asperilosis	539
A-P diameter of the thoracic spinal canal.....	330
Autonomic innervation.....	747
Autonomic nerve	253

B

Behçet's disease	377
Benign adenoma	891
Black stone.....	272
Bleomycin	769
Bicuculline	289
Bile	729
Bilirubin stone	272
Broader skull.....	626
Budd-Chiari syndrome.....	559
Buerger's disease	501

C

Calcification	619
Cancer of the pancreas	251
Cardioplegic solution	358
Cathepsin	253
Ceramics	352
Cervical disc	352
Cervical halter traction	95
Cervical osteochondrosis (Cervical spondylosis)	826
Cervical osteochondrosis (Spondylosis).....	295
Cervical spondylosis	426
Cervical spine	95
Cervical spondylotic myelopathy	313
Chemical analysis	190, 476
Chemically induced hepatoma.....	45
Classification of gallstones	476
Classification of myelopathy.....	295, 826
Clinodactyly	626
Club foot.....	626
Coldsterol stone	272
Collagen	789
Coloboma.....	626
Colorimetry	190
Compiled imaging diagnosis	619
Complete heart block	171
Complications	403, 599
Composition of gallstones	191, 476
Computed tomography.....	445, 526, 619, 876, 899
Congenital coronary arterial fistula	366
Colorectal cancer	67
Conscious dogs	171
Corrected E-F slope	649
Costoclavicular space	143
Copper	729
Crosslink	789
Cross-patch technique	689

D

DDB-EX.....	45, 56
Demyelination	313

Double balloon catheter.....	67
Duodeno-gastric reflux.....	405

E

Ectopic ACTH producing tumor.....	589
Electrical vagal stimulation	14
En bloc resection of the portal vein	251
Endocardial cushion defect.....	904
Energy charge	557
Enflurane.....	289
Ensure	611
Enteral feeding	611
Esophageal cancer	29, 769
Esophageal carcinoma A ₃	647
Esophageal varices	212
Epidermoid syst.....	911

F

Family study	461
Fat emulsion	219
Femoral head	534
Fish bone.....	899
Flameless atomic absorption spectrometry.....	729
Fluorescence histochemistry	14
Flying bird incision	767
Frequent laparotomy.....	876
5-FU	67
Fungus ball.....	539

G

Gallstone	190, 476
Gastric allergy	229
Gastric mucosal edema	229
Gastric mucosal microcirculation	253
Gastric secretion	14
Gastric tube	747
Gastrointestinal histamine	14
Glucose-Insulin-Potassium (GIK)-solution	669
Gore-Tex sheet	904

H

Hahn's groove	461
Head injury.....	526
Hemodynamic changes during exercise	171

Hemolytic anemia	904
Hepatectomy	571
Hepatic coma	557
Hepatic vein occlusion.....	559
Hepatoma	56
Heterotopic bone formation	876
High performance liquid chromatography.....	740
Histidine	580
Human pituitary gland	589
Hydrocephalus	403
Hypoplasia of left heart	414
Hypoplastic peripheral pulmonary arteries.....	414

I

IABP	599
Immunochemotherapy	647, 704
Immunosuppression	83
Immunoenhancing factors	796
Immunofluorescent technique	56
Immunosuppressive factors.....	796
Immunological enhancement	809
Inferior vena cava obstruction	559
Intermittent coronary perfusion with cold cardioplegia	669
Interscalene triangle.....	143
Intervertebral disc	95
Intestinal penetration	899
Intraarterial infusion.....	501
Intracerebral inoculation	809
Intradiscal pressure.....	95
Intrahepatic penetration	899
Intravenous fat emulsion.....	740
Intussusception	235
Irradiation gastric function.....	647

J

Japanese Cholelithiasis	272
-------------------------------	-----

K

Konno's classification	578
Konno's operation.....	599

L

Left atrial maximal volume	414
----------------------------------	-----

Left heart failure	414
Left ventricular end-diastolic volume	414
Lifting method	867
Lipoma	235
Liver cirrhosis	559
Liver support	557
Lobectomy	539
Location of the VSD	3
Long-term pacing	171
Low residue diet	611
Lymph node reaction	29
Lymphocyte blastogenesis	29
Lysosomal enzyme	253

M

Manganese	729
Malignant change	891
Malignant melanoma	242
Mannitol-Insulin-potassium (MIK)-Solution	669
Melena	235
Microangiogram	313
Microcytotoxicity test	809
Microstomia	626
Microwave surgery	571
Microwave tissue coagulator	571
Microwave tissue coagulation	711
Mitogenic response	83
Mitral annuloplasty	649
Mitral regurgitation	649
Mitral valve echogram	649
Modified MIK-solution	669
Monostotic fibrous dysplasia	516
Myelopathy	295, 826
Myocardial protection	669

N

Natural Killer cell	809
Neocarzinostatin	67
Neurological findings in myelopathy	826
Neurovascular bundle	143

O

Ossification of the posterior longitudinal ligament	426
---	-----

Ossified yellow ligament	330, 426
OK-432 (Picibanil)	83, 704
Open heart surgery	904
Open mitral commissurotomy	202

P

Pancreatic islet	580
Pancreatoduodenectomy	891
Pancytopenia	911
Partial splenectomy	711
Partial splenectomy	911
Penicillin-induced seizure	289
Peplomycin	769
Phasic mitral flow	649
Plaque-forming cell	796
Plasma	729
Plication of the free edge	3
Polysplenia syndrome	904
Portal hypertension	212
Portal hypertension	559
Postoperative complications	377
Postoperative pancreatitis	699
Postoperative pulmonary hypertension	414
Postoperative thrombosis	366
Profound hypothermia	1
Pregnancy	534
Prostaglandin E ₁	501
Pulsatile cardiopulmonary bypass	1
Pyloric function	405
Pyloric sphincter incompetence	405
Pyloric shincter preserving gastrectomy	405
Pylorus	405
Pyridinoline	789

R

Radiculopathy	295
Radio-cardiography	202
Rastelli's classification	689
Rectal cancer	509
Rectal malignant melanoma	242
Rectal tumor	242
Recurrence	377
Reinforcement of the commissure	3
Revascularization	501

Roentgenogram of the chest	516
Ruptured aneurysm of sinus of Valsalva	358

S

Scar of the abdominal surgery	876
Selective celiac angiography	619
Selective spinal arteriography	117
Semi-conductor pressure transducer	95
Sensitivity test	769
Serum lipids	219
Septal deviation	867
Sheep red blood cell	796
Skin test	29
Stepwise extraction	190
Stress ulcer	253
Spastic paresis	352
Sphincter preserving operation	509
Spinal canal stenosis	445
Spinal cord	117, 295, 426, 826
Spinal cord circulation	313
Spinal disorder	117
Spinal evoked potentials	426
Splenic cyst	619, 711, 911
Spontaneous rupture	911
Spontaneous rupture of hepatoma	571
Subvalvular mitral stenosis	202
Supplementary chemotherapy	769
Suppressor cell	796
Suppressor T	83
Surgical nutrition	611
Surgical treatment	212, 509, 516
Surgical procedures	366

T

Techniques of valvuloplastic surgery	3
Terminal ileum	235

Thoracic canal	445
Thoracic myelopathy	117, 330, 445
Thoracic ossification of yellow ligament	445
Thoracic outlet syndrome	143
Thoracic sympathectomy	747
Total anomalous pulmonary venous connection	860
Total pancreatectomy	251
Trace element	729
Trans-right-ventricular closure with a sandwiched patch	358
Traumatic diaphragmatic hernia	885
Tube feeding	611
Type B complete atrioventricular canal	689

U

Ultrasonic cardiogram	599
Ultrasonic cardiography	366, 689
Unilateral cleft lip	867

V

Vagotomy	14, 747
Valvotomy vs valve replacement	202
Vascular prosthesis	727
Vascular test	143
Vasodilatation and antithrombosis	501
Venolipid	219
Ventricle	526
Ventricular shunt	403
Vitamin E	740

W

Whole body irradiation	83
------------------------------	----

Z

Zinc	580, 729
------------	----------

第 50 卷 索 引

人 名 索 引

A

赤尾 伸二	67
青嶋 実	860
麻田 勇	45, 56

C

千葉 幸夫	202, 599, 689
-------	---------------

F

福田 甚三	212
古田 治彦	509

G

後藤 明彦	212, 509
-------	----------

H

羽白 洸	619
半田 肇	352
橋本 雅夫	242
服部 彰	534
林 勝知	212, 509
林寺 忠	366, 689
辺見 公雄	235, 699, 704
樋口 京一	789
日笠 頼則	202, 219, 272, 366, 599, 611, 689
平田 和男	202, 366, 599, 689
肥後昌五郎	516
堀尾 俊治	358

I

市川 利洋	699, 704
一宮 源太	242
井田 健	885
家村 順三	904
今釜 哲男	143
今西 嘉男	876
稻場 斉	534
稻本 俊	611

乾 博史	509
石原 浩	202, 599, 689, 649
岩橋 寛治	559
岩城 和男	796

K

鎌田 壽夫	272
加納 宣康	212, 509
笠原 洋	377, 876
片山 治	904
加藤 仁司	219, 272, 740
香取 瞭	358
勝見 正治	242, 405, 711, 911
河井 淳	358, 904
川合 秀治	377
菊池 正知	867
金 秀男	911
金 盛彦	14
木下 誠一	83, 235
曲 人伸	860
小林 彰	860
小林 展章	219, 272, 611
小久保光治	509
小西 裕	202, 366, 599, 689
小谷 博信	414
河野 裕利	911
河野 暢之	403
楠本 幸弘	904
久山 健	377, 876

M

松田 捷彦	202, 366, 599, 689
松本 博城	377
松本 光弘	619
松本 由朗	45, 56
松岡 彰	826
正木 康史	769
丸山 啓介	219, 272
南 一明	202, 352, 366, 516, 599, 698

三木毅一郎	219, 272
宮本 龍彦	295
宮川美栄子	45
水谷 洋一	534
森 渥視	1, 516
森 惟明	403
森本 泰介	885
村口 和彦	202, 599, 689
村岡 隆介	860
村田 雄彦	669
村田 真司	171, 202, 599, 689
向原 純雄	190, 219, 272, 476

N

中島 真樹	516
中島 芳郎	891, 899
中川 正久	580, 588, 589
中村 修二	445
中村 好秀	904
中野 博行	860
中瀬 明	885
中山 健吾	501, 539
中元 光一	235
長尾 昌壽	899
長田 憲和	891
長瀬 正夫	272
並河 尚二	516
奈良 卓	626, 867
西嶋 篤嘉	313
西村 一雅	899
西岡 孝純	358, 904
仁尾 義則	235, 699, 704
新田 直樹	235, 699, 704
野口 博志	242, 911
野本 慎一	860
則武 正三	358, 904

O

大垣 和久	611
大仏 正隆	501
小田 裕胤	95
小沢 和恵	557
荻野 正明	534
織田 祥史	352

尾形 誠宏	526
岡 正朗	29
岡田 慶夫	516
岡本 好史	501, 539, 727, 885
岡村 貞夫	403
皐 弘志	358, 904
奥 秀喬	358, 904
鬼束 惇義	212, 509

R

梁 貴容	242
------	-----

S

Soloway, Roger D.	272
佐賀 俊彦	358, 904
佐藤 友信	219, 611
齊藤 彰博	860
齊藤 徹	219, 611
齊藤 敏明	212, 509
雑賀 俊夫	212
沢村俊比古	212
関谷 司	219, 729
瀬戸 信夫	461
瀬戸山元一	272
節家 直己	414
柴田 輝明	117
白羽 誠	377, 647
白石 義定	202, 599, 689
島田 恒治	619
清水 克時	789
下井 利重	253
城谷 均	358, 904
篠原 徹	904
藺 潤	516
園部 鳴海	876
須藤 峻章	377
砂川 晶生	904
鈴木 敏	251

T

田伏 克惇	571, 711, 911
田中 明	235, 699, 704
田中 茂	377, 876
田仕 雅洋	358

高橋 裕	219, 611
高野 正孝	619
竹田 俊男	789
竹中 正文	619
谷村 弘	219, 272, 611, 729, 740
龍田 憲和	3, 202, 366, 599, 689
壺井 和彦	891, 899
津江 和成	330
津秦 建治	242
都志見久令男	229
戸部隆吉	45, 56
徳力 康彦	352, 809
徳沢 英哲	619
富田 良照	212, 509
利光 敏	619
戸塚 哲男	619

U

上田 憲	860
上田 忠	366, 689
梅本 琢也	212
梅村 博也	377, 876

浦部 伸方	289
-------------	-----

W

若木 伸夫	358, 904
渡辺 裕	501

Y

八木 誠	619
山田 公弥	885
山田 幸和	377, 876
山本 道子	891
山本 俊二	891, 899
山本 豊城	526
山室 隆夫	789
山里 有男	202, 599, 689
山内 一	212, 509
楊 忠和	229
横田 通夫	860
横山 達郎	904
吉田 圭介	611
吉田 修	611
吉井 正雄	891, 899

物 件 索 引

A

A ₃	647
ACTH 産生細胞	589
AFP	45, 56
亜鉛	580, 729
悪性化	891
悪性黒色腫	242
アレルギー性胃炎	229
アニキサス症	229
アミラーゼクレアチニンクリアランス	669
アスペルギルス	539

B

バージャー病	501
バルサルバ洞動脈瘤破裂	358
バッド・キアリ症候群	559
ベーチェット病	377
ベノリピッド	219
弁炎自由縁の褶襞化	3
弁形成術手技	3
弁切開術か弁置換術か	202
ビタミンE	740
ビククリン	289
ビリルビン系石	272
微小血管造影	313
微量元素	729
鼻中隔彎曲	867
鼻翼変形	867
鼻翼欠損	626
ブレオマイシン	769
部分的脾摘出術	911

C

CTスキャン	526, 619, 899
CIK・液	669
チューブ栄養	611
直視下僧弁交連切開術	202
直腸癌	509
直腸悪性黒色腫	242
直腸腫瘍	242
腸型ベーチェット	377

腸重積	235
超音波断層法	689
超音波断層像	366, 599
超低体温法	1
長期ペーシング	171

D

DDB-EX	45, 56
大動脈狭窄症	599
大動脈内バルーンパンピング	599
大腿骨頭	534
脱髄	313
銅	729
動脈注入	501
動静脈吻合	747

E

エンフルレン	289
エンシュアー	611
Energy charge	557

F

5-FU	67
フアーター乳頭	891
フッ素ポリマー	727
フレイムス原子吸光分光光度計	729
腹部手術後癰瘍	876
腹部単純写真	876
吻合部狭窄	860

G

Gore-Tex-sheet	904
合併症	403, 599
外傷性横隔膜ヘルニア	885
外科的治療	212, 509, 516
外科的栄養	611
下血	235
魚骨	899

H

肺葉切除	539
拍動流体外循環	1

半導体圧力変換器	95
汎血球減少症	911
片側唇裂	867
扁桃核燃えあがり現象	289
脾部分切除術	711
脾嚢腫	619, 711, 911
ヒト下垂体	589
ヒッジ赤血球	796
ヒスチジン	580
比色定量法	190
皮内反応	29
頻回開腹	876
補助化学療法	769
補綴剤	352
本邦人の胆石症	272

I

Immunological enhancement	809
胃腸管ヒスタミン	14
胃液分泌	14
胃粘膜微小循環	253
胃粘膜浮腫	229
胃内逆流	405
遺伝性	461
異常乳頭筋	689
異所性 ACTH 産生腫瘍	589
異所性骨形成	876

J

自律神経	253
自律神経支配	747
十字型パッチ法	689
人工肝	557
人工血管	727
実験的肝細胞癌	45
術後合併症	377
術後血栓形成	366
術後肺高血圧症	414
術後肺炎	699
静注用脂肪乳剤	740

K

カテプシン	253
下大静脈閉塞	559

化学的分析法	190, 476
家系調査	461
架橋	789
加齢	789
回腸末端	235
開心術	904
肝癌自然破裂	571
肝細胞癌	45, 56
肝不全	557
肝硬変	559
肝切除術	571
肝内刺入	899
完全房室ブロック	171
完全型心内膜床欠損症 B 型	689
感受性試験	769
間歇的冷却冠灌流法	669
螢光組織化学	14
系統抽出法	190
頸部脊椎骨軟骨症(頸椎症)	295, 352, 826
頸部脊椎骨軟骨症脊髄症	313
頸椎	95
頸椎牽引	95
頸椎手術	352
頸椎骨軟骨症	426
経腸栄養	611
経右室サンドウィッチ閉鎖法	358
痙性麻痺	352
結腸直腸癌	67
血管束	143
血管拡張	501
血行再建	501
血清脂質	219
血漿	729
挙上法	867
胸部レ線像	516
胸部交感神経切除術	747
胸郭出口症候群	143
胸部出口症候群	143
胸椎部ミエロパチー	117, 330
胸椎脊椎管前後径	330
胸椎椎管腔	445
胸椎部黄色靱帯骨化	445
強直性脊椎炎	461
強直性脊椎骨増殖症	461

菌球	539
コンピューター断層撮影	445, 876
コラーゲン	789
コレステロール系石	272
後縦靱帯骨化症	426
交連部補強	3
肛門括約筋保存手術	509
好銀性細胞	580, 589
抗痙攣薬	289
抗血栓	501
抗血栓性	727
今野らの分類	358
今野の手術	599
高度液体クロマトグラフィー	740
屈指	626
黒色石	272

M

MIK-液	669
Modified MIK-液	669
マンガン	729
マイクロ波凝固装置	571
マイクロ波組織凝固法	711
マイクロ波外科	571
末期癌	704
末梢肺動脈の發育不全	414
迷走神経切離術	14, 747
迷走神経電気刺激	14
免疫化学療法	647, 704
免疫蝕抗体法	56
免疫増強因子	796
免疫抑制	83
免疫抑制因子	796
脈管テスト	143
門脈圧亢進症	212, 559
門脈合併切除	251
無腐性壊死	534

N

ナチュラルキラー細胞	809
内没用人工血管	727
内反足	626
ネオカルチノスタチン	67
二重バルーン付きカテーテル	67

妊娠	534
脳室	526
脳室シャント	403
脳内接種	809

O

OK-432 (ピシバニール)	83, 704
黄色靱帯骨化症	330, 426

P

ペニシリン誘発痙攣	289
ペプロマイシン	769
ピリジノリン	789
プラーク形成細胞	796
プロスタグランディン E ₁	501

R

Rastelli 分類	689
ライソゾーム酵素	253
ラジオカルジオグラフィー	202
良性腺腫	891
リンパ球幼若化反応	29, 83
肋骨	516
肋鎖間隙	143
類表皮嚢腫	911

S

サプレッサー T	83
サプレッサー経胞	796, 809
左心低形成	414
左心不全	414
左房最大容積	414
左室拡張末期容積	414
再手術	377
再建胃機能	647
細胞障害試験	809
セラミックス	352
石灰化像	619
脊柱管狭窄	445
脊髄	117, 426, 826
脊髄症	295, 826
脊髄血行	313
脊髄疾患	117
脊髄症の病型分類	295, 826

脊髓症・神経学的所見	826
脊髓誘発電位	426
先天性冠動脈瘻	366
選択的脊髓動脈撮影	117
選択的腹腔動脈造影	619
脂肪腫	235
脂肪乳剤	219
自然破裂	911
神経根症	295
新生内膜	727
心内膜床欠損症	904
心筋保護	669
心筋保護液	358
心室中隔中隔欠損の位置	3
心室中隔欠損兼大動脈弁閉鎖不全	3
斜角筋三角	143
手術合併化学療法	67
手術術式	366
手術適応	366
修正弁後退速度	649
照射療法	647
小口症	626
食道癌	29, 647, 769
食道静脈瘤	212
食道再建用胃管	747
消化管穿通	899
僧帽弁弁下狭窄	202
僧帽弁エコー図	649
僧帽弁口血流波形	649
僧帽弁閉鎖不全症	649
僧帽弁輪縫縮術	649
総合画像診断	619
総肺静脈還流異常症	860
組織反応	29
巣発性線維性胃形成	516
ストレス潰瘍	253

脾癌	251
脾頭十二指腸切除	891
脾ラ氏島	580
脾全摘	251
水頭症	403

T

多脾症候群	904
胆汁	729
胆石	190, 476
胆石の組成	476
胆石構成成分	190
胆石の分類法	476
椎間板	95
椎間板内圧	95
椎体窩溝	461
低残渣栄養剤	611
頭部外傷	526

U

運動能	171
運動時の循環動態の変化	171

Y

有茎心房片	860
幽門	405
幽門機能	405
幽門括約筋保存胃切除術	405
幽門括約筋機能不全	405
翼状切開	867
溶血性貧血	904

Z

頭蓋拡大	626
前脊髓動脈	117
全身照射	83

ARCHIV
Für
Japanische Chirurgie

Bd. 50 Nr. 1 Jan. 1, 1981

日本外科学会

第 50 卷 第 1 号

昭和56年1月1日発行

CHIRURGISCHE UNIVERSITÄTSKLINIK
KYOTO JAPAN

(Arch Jpn Chir)

京都大学医学部外科整形外科学教室

(日 外 宝)

日本外科学会編集室

健保適用



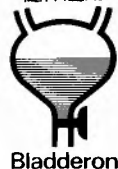

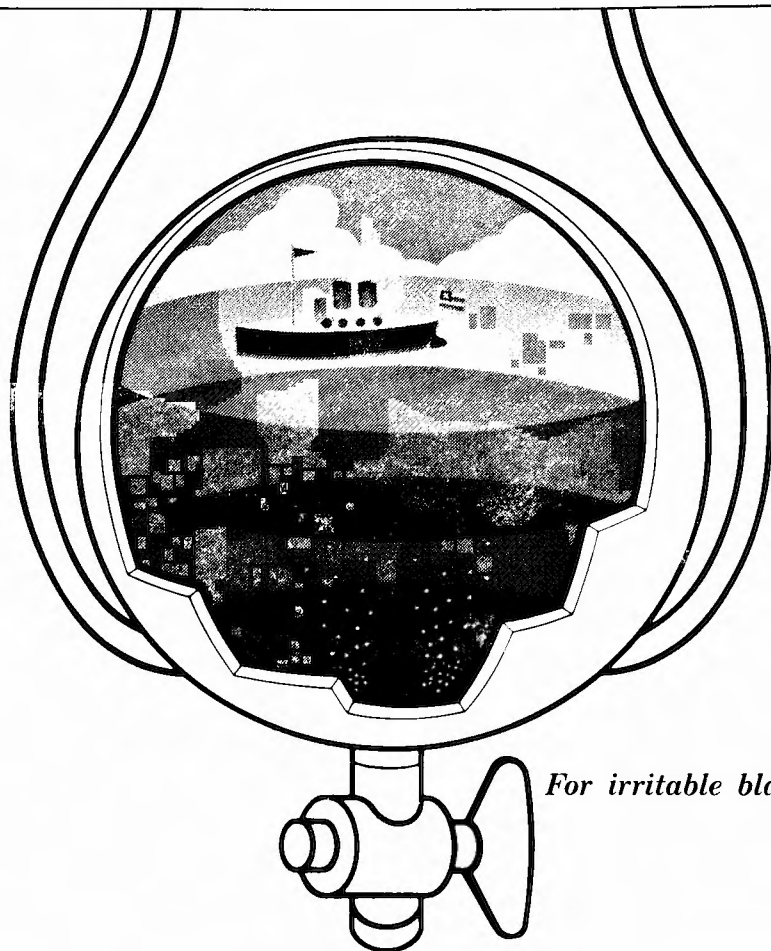

For irritable bladder

頻尿・残尿感など諸症状の改善に！

頻尿治療剤（排尿機能改善剤）

ブラダロン錠

（1錠中・塩酸フラボキサート200mg含有）

- 実質膀胱容量を増大し、排尿回数を減少する
- 刺激膀胱状態を改善する。
- 膀胱排尿力を保持する。

〈適 応 症〉下記疾患にともなう頻尿、残尿感、神経性頻尿、慢性前立腺炎、慢性膀胱炎


〈用法・用量〉通常成人1回1錠、1日3回 経口投与する。年齢、症状により適宜増減する

※使用上の注意・添付文書をご参照ください



日本新薬KK

〒601 京都市南区西大路八条

Under license from  Recordati

目 次

話 題

拍動流体循環と超低体温法……………森 渥 視 (1)

原 著

心室中隔欠損に脱転せる大動脈弁に対する弁形成術手技……………龍 田 憲 和 (3)

迷走神経の胃腸管ヒスタミンに及ぼす影響……………金 盛 彦 (14)

食道癌の免疫学的研究

—食道癌患者における細胞性免疫能と主病巣および所属リンパ節の動態—……岡 正 朗 (29)

Direct Deep Black-Extra (DDB-EX) によるマウス肝癌の

発生とその血中 AFP 値……………麻 田 勇, 他 (45)

マウス肝癌における AFP 陽性細胞の出現と血中 AFP 値の関係……………麻 田 勇, 他 (56)

結腸直腸癌の手術合併制癌療法に関する研究, とくに Double balloon catheter

および電気泳動を応用した局所投与法……………赤 尾 伸 二 (67)

放射線照射の細胞性免疫に及ぼす影響の研究 (Ⅱ)

全身照射マウスによる検射……………木 下 誠 一 (83)

頸椎椎間板内圧測定に関する臨床的研究……………小 田 裕 胤 (95)

胸椎・胸髄疾患の選択的脊髄動脈撮影に関する研究……………柴 田 輝 明 (117)

胸郭出口症候群の病態に関する研究

—臨床的及び形態学的研究—……………今 釜 哲 男 (143)

完全房室ブロック作製有意識犬の長期ペーシング

安静時と運動負荷時の循環動態の変化……………村 田 真 司 (171)

胆石の化学的分析

第 1 編: 胆石構成成分の抽出法と定量法に関する検討……………向 原 純 雄 (190)

臨 床

直視下僧帽弁交連切開術後の遠隔成績

—とくに術後機能回復に影響する因子について—……………小 西 裕, 他 (202)

門脈圧亢進症における食道静脈瘤の外科的治療……………後 藤 明 彦, 他 (212)

新しい静注用大豆油乳剤 Venolipid の臨床応用……………谷 村 弘, 他 (219)

急性胃アニサキス症の検討

—特に臨床像とレントゲン所見および内視鏡について—……………楊 忠 和, 他 (229)

症 例

腸重積と大量下血を来した回腸脂肪腫の 1 例……………仁 尾 義 則, 他 (235)

直腸悪性黒色腫の 1 例……………野 口 博 志, 他 (242)

目 次

話 題

膀胱の拡大根治手術.....鈴木 敏 敏 (251)

原 著

ストレス潰瘍の成因に関する研究.....下 井 利 重 (253)

西日本における胆石症

一胆石の種類及び所在部位に関する疫学的研究——.....日 笠 頼 則, 他 (272)

実験的痙攣ネコにおける脳電気活動におよぼすエンフルレンの影響.....浦 部 伸 方 (289)

頸部脊椎骨軟骨症の臨床的研究

一脊椎症 I 型について——.....宮 本 龍 影 (295)

頸部脊椎症に関する実験的研究.....西 嶋 雋 嘉 (313)

胸椎黄色靱帯骨化に関する疫学的・臨床的研究.....津 江 和 成 (330)

臨 床

セラミックス・インプラント (Bioceram®) による頸椎前方固定の経験.....織 田 祥 史, 他 (352)

バルサルバ洞動脈瘤の外科治療.....佐 賀 俊 彦, 他 (358)

症 例

先天性冠動脈瘻の 1 手術治療例.....南 一 明, 他 (366)

腸型バーチェットの再発例.....笠 原 洋, 他 (377)

第12回近畿脳腫瘍研究会..... (383)

第11回中国・四国神経外傷研究会..... (396)

目 次

話 題

脳室シャントの合併症予防……………森 惟 明 (403)

綜 説

幽門の解剖と機能……………岡 村 貞 夫, 他 (405)

原 著

左心低形成を伴うファロー四徴症根治手術の臨床的研究:

とくに左房・左室容積の根治手術成績ならびに

術後血行動態に及ぼす影響に関する検討……………節 家 直 己 (414)

分節性及び伝導性脊髄誘発電位に関する臨床的研究……………小 谷 博 信 (426)

CT 所見からみた胸椎椎管腔の形態に関する研究……………中 村 修 二 (445)

脊柱諸靱帯骨化の素因に関する遺伝学的検討

一家系調査を中心にして……………瀬 戸 信 夫 (461)

胆石の化学的分析

第2編: 胆石の分類法と構成成分組成に関する研究……………向 原 純 雄 (476)

臨 床

バージャ病における下腿動脈血行再建術 Prostaglandin E₁ の併用効果について……………岡 本 好 史, 他 (501)

直腸癌の手術々式の評価について……………後 藤 明 彦, 他 (509)

肋骨に発生する Monostotic fibrous dysplasia……………南 一 明 (516)

脳室内出血を主体とした閉鎖性頭部外傷の5例……………山 本 豊 城, 他 (526)

症 例

妊娠中に生じたと思われる無腐性大腿骨頭壊死の1例……………服 部 彰, 他 (534)

Fungus ball を形成した肺アスペルギルス症の1治験例……………岡 本 好 史, 他 (539)

第12回中国・四国脳神経外科談話会抄録…………… (543)

目 次

話 題

人工肝臓—その現状と将来への展望—.....小 澤 和 恵 (557)

原 著

Budd-Chiari 症候群を伴った下大静脈閉塞症の外科治療.....岩 橋 寛 治 (559)

マイクロ波組織凝固装置の肝外科臨床への応用

—肝癌自然破裂に対する止血および腫瘍壊死効果—.....田 伏 克 惇, 他 (571)

銀反応陽性細胞に関する研究:

脾ラ氏島細胞と亜鉛反応との関連性.....中 川 正 久 (580)

銀反応陽性細胞に関する研究:

ヒト下垂体銀反応陽性細胞の組織化学的研究.....中 川 正 久 (589)

臨 床

狭小弁輪を伴う大動脈狭窄症の外科治療.....南 一 明, 他 (599)

外科領域における経腸栄養剤 Ensure® の臨床応用.....斎 藤 徹, 他 (611)

症 例

石灰化脾嚢腫の2例.....八 木 誠, 他 (619)

Freeman-Sheldon 症候群の口唇および鼻翼再建例.....奈 良 卓 (626)

第13回近畿脳腫瘍研究会..... (633)

目 次

話 題

食道癌治療について.....白 羽 誠 (647)

原 著

僧帽弁エコー図と弁口血流波形の関係からみた

僧帽弁輪縫縮術の評価法に関する実験的ならびに臨床的研究.....石 原 浩 (649)

各種心筋保護法の実験的，臨床的検討

特に Mannitol-Insulin-Potassium(MIK)-Solution による

間歇的冷却冠灌流法の臨床応用について.....村 田 雄 彦 (669)

臨 床

B型完全型心内膜床欠損症の手術.....南 一 明，他 (689)

術后脾炎診断におけるアミラーゼ・クレアチニン

クリアランス比の有用性の評価.....田 中 明，他 (699)

OK-432 (Picibanil) による末期進行癌の免疫化学療法.....仁 尾 義 則，他 (704)

症 例

マイクロ波組織凝固法による脾部分切除術

—脾嚢腫に対する臨床応用—.....田 伏 克 惇，他 (711)

昭和55年京都大学脳神経外科学教室同門会集談会..... (718)

目 次

話 題

人工血管……………岡 本 好 史 (727)

原 著

- フレイムレス原子吸光分光光度計による血漿および
胆汁中銅、亜鉛、マンガンの測定……………関 谷 司, 他 (729)
- 高速液体クロマトグラフィーによる血清トコフェロール同族体の測定……………加 藤 仁 司, 他 (740)
- 食道再建用胃管の自律神経支配とその循環動態および
血行改善策としての胸部交感神経切除術……………三 井 俊 明 (747)
- 食道癌の制癌剤感受性と手術補助制癌剤投与法に関する研究……………正 木 康 史 (769)
- 骨・腱コラーゲン, ピリジノリン架橋の in vitro aging について……………清 水 克 時, 他 (789)
- 脳疾患, 特に脳腫瘍患者血清の抗体産生抑制作用に関する研究……………岩 城 和 男 (796)
- 実験脳腫瘍におけるナチュラルキラー細胞及び
サブレッサーT細胞に関する研究……………徳 力 康 彦 (809)
- 頸部脊椎骨軟骨症の臨床的研究—脊髓症の病型分類の再検討—……………松 岡 彰 (826)

臨 床

- 右房還流型総肺静脈還流異常症に対する有茎右房壁を利用した新しい手術法……………村 岡 隆 介, 他 (860)
- 片側唇裂に伴う外鼻変形の修復……………奈 良 卓, 他 (867)

症 例

- 腹壁手術創瘢痕内異所性骨形成……………笠 原 洋, 他 (876)
- 胸部レ線上的特異な陰影を呈した肝副葉の1症例……………井 田 健, 他 (885)
- Vater 乳頭部に乳頭状腺腫と高分化型腺癌の共存した1例……………壺 井 和 彦, 他 (891)
- 肝内魚骨刺入の1例—CT scan による術前診断の可能性について—……………壺 井 和 彦, 他 (899)
- 多脾症候群に合併した心内膜床欠損症根治術後に発症した
高度機械的溶血性貧血に対する手術治験例……………佐 賀 俊 彦, 他 (904)
- 自然破裂を疑った脾類表皮嚢腫の1例……………金 秀 男, 他 (911)

日本外科宝函購読・投稿規定（昭. 55. 3. 改正）

- 本誌は毎年1月, 3月, 5月, 7月, 9月および11月の各月1日に発行する。状況により臨時増刊を発行する。
- 予約購読料は昭和56年度より年額 5,000円（送料を含む）とし、分売は1冊 900円とする。予約購読希望者は1年間購読料を添え日本外科宝函編集部に申し込まれたい。
- 掲載論文の著者および共著者は本誌予約購読者でなければならぬ。
- 投稿原稿は編集者において必要と認める場合、加筆・訂正することがある。
- 原稿は横書きとし、新かなづかいを用いること。欧文はすべてタイプライターを使用されたい。
- 原稿の長さはおおよそ下記の限度とし、和文原稿には欧文表題および欧文抄録、欧文原稿には和文表題および和文抄録を添付されたい。なおこの他に欧文原稿とも 100 words 以内の欧文抄録を添付されたい。原著論文、綜説、臨床、400字詰40枚以内（図表共）症例報告、研究速報、400字詰15枚以内（図表共）
- 原稿の用語中、欧文固有名詞の頭文字は大文字を、数字は原則としてアラビア数字を使用し、日本語化した外国語は片かなで書くこと、欧文中の人名にはアンダーラインを引くこと（文献を除く）。
- 数量の単位は下記の例による。
例：m, cm, mm, ml, kg, g, °C, μ , %, pH など。
- Key words 日本語、英語のそれぞれ5語を選定し、表題の下に記入すること。また欧文で文献請求宛名（Present address）を記入されたい。著者の所属は正式名称に従われたい。
- 挿画、図などは白紙または青色方眼紙に黒で清書し、直ちに凸版製作可能な状態で送付されたい（学会発表などのスライド原稿は、太字を用いることが多いため不適当である）。その挿入位置は原稿に記入のこと。

○表、写真などは、すべて別紙に記入もしくは添付し、挿入箇所を原稿に記入のこと。

○引用文献は一括して原稿末尾に記載する。原則として Index Medicus に準じアルファベット順に並べ、日本語文献も筆頭者のローマ字名のアルファベット順に並べること、著者名は2名までとし、その後はその他として省略する。

例。

1) Faris TD, Dkians AJ, et al: Radioisotope scanning in auxiliary liver transplantation. Surg Gyn Obst **123**: 1261-1273, 1966.

2) 三宅 儀: 副腎皮質ホルモンの測定と臨床。最新医学 **6**: 769-782, 昭26.

3) Sissons HA: The growth of bone. In The Biochemistry and Physiology of Bone edited by Bourne. GH, New York, Academic Press Inc 1956, p. 72.

4) 所 安夫: 脳腫瘍。東京, 医学書院, 昭34.

5) Wolf S and Wolf HG: Human Gastric Function, London, Oxford University Press, 1943.

○掲載料は1頁6,000円、図表、写真、アート紙の使用、コロタイプ、カラー図版などは著者の実費負担とする。

○別刷希望の場合は、投稿と同時に希望部数を申し込まれたい。別刷は1頁20円を申しつける。

○原稿、図表は必ずコピーを一部添付し送付されたい。

○原稿は完全なものとして御送付願いたい。著者校正の際における加筆訂正は認めない。

○原稿は書留郵便で下記編集室宛に送付されたい。原稿が当編集室へ到着した日付を受付日とする。

○なお原則として原稿は返却しない。

〒606 京都市左京区聖護院川原町54

京都大学医学部外科整形外科教室内

日本外科宝函編集室宛

☎ (075) 751-3659

昭和 56 年 8 月 20 日 印刷

昭和 56 年 9 月 1 日 発行

編集兼発行者

京都市左京区聖護院川原町

戸 部 隆 吉

印 刷 者

京都市上京区下立売通小川東入

中 西 亨

印 刷 所

京都市上京区下立売通小川東入

中 西 印 刷 株 式 会 社

京都大学医学部外科整形外科学教室

発 行 所

日本外科宝函編集室

代 表 者 戸 部 隆 吉

(振替口座 京都 4-3691)

痛みのfirst stepを ブロックする!



Indometacin oint. : Inteban oint.

経皮鎮痛消炎剤

インテバン®軟膏

組成 インドメタシン 1% (W/W)

- すぐれた鎮痛・消炎作用
- さわやかな使用感

適応症 下記疾患並びに症状の鎮痛・消炎

変形性関節症、肩関節周囲炎、腱・腱鞘炎、腱周囲炎、
上腕骨上顆炎(テニス肘等)、筋肉痛、外傷後の腫脹・疼痛

用法用量 症状により、適量を1日数回患部に塗擦する。

使用上の注意

●副作用

皮膚：ときに痒疹、熱感、発赤及び発疹が、また、まれに腫脹、乾燥感及びヒリヒリ感があらわれることがある。これらの症状が強い場合は使用を中止すること。

★ その他の使用上の注意については、添付文書をご一読ください。

●適用上の注意

- (1)眼及び粘膜に使用しないこと。
- (2)表皮が欠損している場合に使用すると一時的にしみる、ヒリヒリ感を起こすことがあるので使用に際し注意すること。
- (3)密封包装法で使用しないこと。

包装 25g×10, 50 50g×10, 50

薬価基準収載



大阪市東区道修町2丁目40
住友化学 医薬事業部

販売元
稲畑産業 医薬事業部

日本外科宝函購読・投稿規定(昭. 55. 3. 改正)

- 本誌は毎年1月, 3月, 5月, 7月, 9月および11月の各月1日に発行する。状況により臨時増刊を発行する。
- 予約購読料は昭和56年度より年額5,000円(送料を含む)とし、分売は1冊900円とする。予約購読希望者は1年間購読料を添え日本外科宝函編集部に申し込まれたい。
- 掲載論文の著者および共著者は本誌予約購読者でなければならない。
- 投稿原稿は編集者において必要と認める場合、加筆・訂正することがある。
- 原稿は横書きとし、新かなづかいを用いること。欧文はすべてタイプライターを使用されたい。
- 原稿の長さはおよそ下記の限度とし、和文原稿には欧文表題および欧文抄録、欧文原稿には和文表題および和文抄録を添付されたい。なおこの他に欧和文原稿とも100 words 以内の欧文抄録を添付されたい。原著論文、綜説、臨床、400字詰40枚以内(図表共)症例報告、研究速報、400字詰15枚以内(図表共)
- 原稿の用語中、欧文固有名詞の頭文字は大文字を、数字は原則としてアラビア数字を使用し、日本語化した外国語は片かなで書くこと、欧文中の人名にはアンダーラインを引くこと(文献を除く)。
- 数量の単位は下記の例による。
例: m, cm, mm, ml, kg, g, °C, μ , %, pH など。
- Key words 日本語、英語のそれぞれ5語を選定し、表題の下に記入すること。また欧文で文献請求宛名(Present address)を記入されたい。著者の所属は正式名称に従われたい。
- 挿画、図などは白紙または青色方眼紙に黒で清書し、直ちに凸版製作可能な状態で送付されたい(学会発表などのスライド原稿は、太字を用いることが多いため不適当である)。その挿入位置は原稿に記入のこと。

○表、写真などは、すべて別紙に記入もしくは添付し、挿入箇所を原稿に記入のこと。

○引用文献は一括して原稿末尾に記載する。原則として Index Medicus に準じアルファベット順に並べ、日本語文献も筆頭者のローマ字名のアルファベット順に並べること、著者名は2名までとし、その後はその他として省略する。

例。

1) Faris TD, Dkihans AJ, et al: Radioisotope scanning in auxiliary liver transplantation. Surg Gyn Obst **123**: 1261-1273, 1966.

2) 三宅 儀: 副腎皮質ホルモンの測定と臨床。最新医学 **6**: 769-782, 昭26.

3) Sissons HA: The growth of bone. In The Biochemistry and Physiology of Bone edited by Bourne. GH, Now Yook, Academic Press Inc 1956, p. 72.

4) 所 安夫: 脳腫瘍。東京、医学書院, 昭34.

5) Wolf S and Wolf HG: Human Gastric Function, London, Oxford University Press, 1943.

○掲載料は1頁6,000円、図表、写真、アート紙の使用、コロタイプ、カラー図版などは著者の実費負担とする。

○別刷希望の場合は、投稿と同時に希望部数を申し込まれたい。別刷は1頁20円を申しつける。

○原稿、図表は必ずコピーを一部添付し送付されたい。

○原稿は完全なものとして御送付願いたい。著者校正の際における加筆訂正は認めない。

○原稿は書留郵便で下記編集室宛に送付されたい。原稿が当編集室へ到着した日付を受付日とする。

○なお原則として原稿は返却しない。

〒606 京都市左京区聖護院川原町54

京都大学医学部外科整形外科教室内

日本外科宝函編集室宛

☎ (075) 751-3659

昭和55年12月20日印刷

昭和56年1月1日発行

編集兼発行者

京都市左京区聖護院川原町

戸部隆吉

印刷者

京都市上京区下立売通小川東入

中西亭

印刷所

京都市上京区下立売通小川東入

中西印刷株式会社

京都大学医学部外科整形外科教室

発行所

日本外科宝函編集室

代表者 戸部隆吉

(振替口座 京都 3691)

欧 文
和文の学会誌
学術雑誌の編集
印 刷

(学会事務のお引受けもいたしておりますので、
御相談下さい)

中 西 印 刷 株 式 会 社

取締役社長 中 西 亨

京 都 本 社 602 京都市上京区下立売通小川東入

電話 京都 075 (441) 3155代表

東京連絡所 113 東京都文京区本郷一丁目21-8

電話 東京 03 (815) 7465

日本外科宝函購読・投稿規定（昭. 55. 3. 改正）

- 本誌は毎年1月, 3月, 5月, 7月, 9月および11月の各月1日に発行する。状況により臨時増刊を発行する。
- 予約購読料は昭和56年度より年額5,000円（送料を含む）とし、分売は1冊900円とする。予約購読希望者は1年間購読料を添え日本外科宝函編集部申し込まれたい。
- 掲載論文の著者および共著者は本誌予約購読者でなければならない。
- 投稿原稿は編集者において必要と認める場合、加筆・訂正することがある。
- 原稿は横書きとし、新かなづかいを用いること。欧文はすべてタイプライターを使用されたい。
- 原稿の長さはおおよそ下記の限度とし、和文原稿には欧文表題および欧文抄録、欧文原稿には和文表題および和文抄録を添付されたい。なおこの他に欧文原稿とも100 words 以内の欧文抄録を添付されたい。原著論文、総説、臨床、400字詰40枚以内（図表共）症例報告、研究速報、400字詰15枚以内（図表共）
- 原稿の用語中、欧文固有名詞の頭文字は大文字を、数字は原則としてアラビア数字を使用し、日本語化した外国語は片かなで書くこと、欧文中の人名にはアンダーラインを引くこと（文献を除く）。
- 数量の単位は下記の例による。
例：m, cm, mm, ml, kg, g, °C, μ , %, pH など。
- Key words 日本語、英語のそれぞれ5語を選定し、表題の下に記入すること。また欧文で文献請求宛名（Present address）を記入されたい。著者の所属は正式名称に従われたい。
- 挿画、図などは白紙または青色方眼紙に黒で清書し、直ちに凸版製作可能な状態で送付されたい（学会発表などのスライド原稿は、太字を用いることが多いため不適当である）。その挿入位置は原稿に記入のこと。

○表、写真などは、すべて別紙に記入もしくは添付し、挿入箇所を原稿に記入のこと。

○引用文献は一括して原稿末尾に記載する。原則として Index Medicus に準じアルファベット順に並べ、日本語文献も筆頭者のローマ字名のアルファベット順に並べること、著者名は2名までとし、その後はその他として省略する。

例。

1) Faris TD, Dkians AJ, et al: Radioisotope scanning in auxiliary liver transplantation. Surg Gyn Obst 123: 1261-1273, 1966.

2) 三宅 儀：副腎皮質ホルモンの測定と臨床。最新医学 6：769-782, 昭26.

3) Sissons HA: The growth of bone. In The Biochemistry and Physiology of Bone edited by Bourne. GH, New York, Academic Press Inc 1956, p. 72.

4) 所 安夫：脳腫瘍。東京、医学書院、昭34.

5) Wolf S and Wolf HG: Human Gastric Function, London, Oxford University Press, 1943.

○掲載料は1頁6,000円、図表、写真、アート紙の使用、コロタイプ、カラー図版などは著者の実費負担とする。

○別刷希望の場合は、投稿と同時に希望部数を申し込まれたい。別刷は1頁20円を申しつける。

○原稿、図表は必ずコピーを一部添付し送付されたい。

○原稿は完全なものとして御送付願いたい。著者校正の際における加筆訂正は認めない。

○原稿は書留郵便で下記編集室宛に送付されたい。原稿が当編集室へ到着した日付を受付日とする。

○なお原則として原稿は返却しない。

〒606 京都市左京区聖護院川原町54

京都大学医学部外科整形外科教室

日本外科宝函編集室宛

TEL (075) 751-3659

昭和56年2月20日印刷

昭和56年3月1日発行

編集兼発行者

京都市左京区聖護院川原町

戸 部 隆 吉

印刷者

京都市上京区下立売通小川東入

中 西 亨

印刷所

京都市上京区下立売通小川東入

中西印刷株式会社

京都大学医学部外科整形外科学教室

発行所

日本外科宝函編集室

代表者 戸 部 隆 吉

(振替口座 京都 3691)

日本外科宝函購読・投稿規定（昭. 55. 3. 改正）

- 本誌は毎年1月, 3月, 5月, 7月, 9月および11月の各月1日に発行する。状況により臨時増刊を発行する。
- 予約購読料は昭和56年度より年額5,000円（送料を含む）とし、分売は1冊900円とする。予約購読希望者は1年間購読料を添え日本外科宝函編集部に申し込まれたい。
- 掲載論文の著者および共著者は本誌予約購読者でなければならない。
- 投稿原稿は編集者において必要と認める場合、加筆・訂正することがある。
- 原稿は横書きとし、新かなづかいを用いること。欧文はすべてタイプライターを使用されたい。
- 原稿の長さはおおよそ下記の限度とし、和文原稿には欧文表題および欧文抄録、欧文原稿には和文表題および和文抄録を添付されたい。なおこの他に欧和文原稿とも100 words 以内の欧文抄録を添付されたい。原著論文, 綜説, 臨床, 400字詰40枚以内（図表共）症例報告, 研究速報, 400字詰15枚以内（図表共）
- 原稿の用語中、欧文固有名詞の頭文字は大文字を、数字は原則としてアラビア数字を使用し、日本語化した外国語は片かなで書くこと、欧文中の人名にはアンダーラインを引くこと（文献を除く）。
- 数量の単位は下記の例による。
例：m, cm, mm, ml, kg, g, °C, μ , %, pH など。
- Key words 日本語, 英語のそれぞれ5語を選定し、表題の下に記入すること。また欧文で文献請求宛名（Present address）を記入されたい。著者の所属は正式名称に従われたい。
- 挿画, 図などは白紙または青色方眼紙に黒で清書し、直ちに凸版製作可能の状態で送付されたい（学会発表などのスライド原稿は、太字を用いることが多いため不適当である）。その挿入位置は原稿に記入のこと。

○表, 写真などは, すべて別紙に記入もしくは添付し, 挿入箇所を原稿に記入のこと。

○引用文献は一括して原稿末尾に記載する。原則として Index Medicus に準じアルファベット順に並べ, 日本語文献も筆頭者のローマ字名のアルファベット順に並べること, 著者名は2名までとし, その後はその他として省略する。

例.

1) Faris TD, Dkihans AJ, et al: Radioisotope scanning in auxiliary liver transplantation. Surg Gyn Obst 123: 1261-1273, 1966.

2) 三宅 儀: 副腎皮質ホルモンの測定と臨床. 最新医学 6: 769-782, 昭26.

3) Sissons HA: The growth of bone. In The Biochemistry and Physiology of Bone edited by Bourne. GH, New York, Academic Press Inc 1956, p. 72.

4) 所 安夫: 脳腫瘍. 東京, 医学書院, 昭34.

5) Wolf S and Wolf HG: Human Gastric Function, London, Oxford University Press, 1943.

○掲載料は1頁6,000円, 図表, 写真, アート紙の使用, コロタイプ, カラー図版などは著者の実費負担をする。

○別刷希望の場合は, 投稿と同時に希望部数を申し込まれたい。別刷は1頁20円を申しつける。

○原稿, 図表は必ずコピーを一部添付し送付されたい。

○原稿は完全なものとして御送付願いたい。著者校正の際における加筆訂正は認めない。

○原稿は書留郵便で下記編集室宛に送付されたい。原稿が当編集室へ到着した日付を受付日とする。

○なお原則として原稿は返却しない。

〒606 京都市左京区聖護院川原町54

京都大学医学部外科整形外科教室内

日本外科宝函編集室宛

TEL (075) 751-3659

昭和56年10月20日印刷

昭和56年11月1日発行

編集兼発行者

京都市左京区聖護院川原町54

戸 部 隆 吉

印刷者

京都市上京区下立売通小川東入

中 西 亨

印刷所

京都市上京区下立売通小川東入

中西印刷株式会社

京都大学医学部外科整形外科学教室

発行所

日本外科宝函編集室

代表者 戸 部 隆 吉

(振替口座 京都 4-3691)

Techniques of Valvuloplastic Surgery of the Aortic Valve Prolapsed into a Ventricular Septal Defect

NORIKAZU TATSUTA

The 2nd Surgical Department, Faculty of Medicine, Kyoto University (Director: Prof. Dr. YORINORI HIKASA), Sakyo-ku, Kyoto, Japan.

Arch Jpn Chir 50: 3~13, 1981.

Recent techniques of valvuloplastic surgery of the aortic valve prolapsed into a VSD are described in detail.

The main principles are:

- 1) Lifting up the prolapsed cusps to the same level as the non-involved cusps by shortening the elongated free edge of the prolapsed cusps.
- 2) Strengthening commissural support by reinforcement of the commissures of the involved cusps.

Patients with infracristal VSD should be treated differently from patients with supracristal VSD, since involvement of the right commissure and its adjacent cusps is the dominant feature in the former and involvement of the right coronary cusp in the latter.

In conclusion, this combined disease can be treated safely by using individually appropriate techniques of valvuloplastic surgery.

京都大学医学部外科学教室 龍田憲和

Vagal Influence on Gastrointestinal Histamine in the Rat

SEONG-EON KIM

The 2nd Department of Surgery, Faculty of Medicine, Kyoto University (Director: Prof. Dr. YORINORI HIKASA), Sakyo-ku, Kyoto, Japan.

Arch Jpn Chir 50: 14~28, 1981.

The effects of electrical vagal stimulation and vagotomy on gastrointestinal histamine were evaluated in rats using chemical and histochemical methods. The histamine concentrations in the gastrointestinal tract and blood under various conditions were determined fluorimetrically after appropriate extraction and histamine cells in the gastrointestinal tract were observed by fluorescence histochemical methods. Consequently it can be suggested that histamine in the gastrointestinal tract is closely related under a strong vagal influence with gastric secretion.

京都大学医学部外科学教室第2講座 金 盛彦

Immunological Studies on Esophageal Cancer Cellular Immunocompetence and Histological Responses in Main Tumor and Regional Lymph Nodes in Esophageal Cancer Patients

MASAAKI OKA

The 2nd Surgical Division, Yamaguchi University School of Medicine (Director: Prof. Dr. KOICHI ISHIGAMI), Ube, Yamaguchi, Japan.

Arch Jpn Chir 50: 29~44, 1981.

One hundred and eleven cases which were resected at the 2nd Surgical Clinic, Yamaguchi University Hospital from 1970 to 1978 were investigated. The four-type skin tests (SK-SD, Candida, PHA and PPD) and lymphocyte blastogenesis in esophageal cancer patients were suppressed. As a result it seems that immunocompetence of the patients was suppressed. Furthermore after operation these values decreased as compared with before operation. In the preoperative radiotherapeutic group C.I. and S.H. significantly correlated with the prognosis of esophageal cancer patients. In the preoperative non-therapeutic group S.H. significantly correlated with prognosis. But the skin tests did not correlate with histological response.

山口大学医学部外科学教室第2講座 岡 正朗

Induction of Hepatoma in Mice by Direct Deep Blac-Extra (DDB-EX) and Occurrence of Serum AFP

ISAMU ASADA, YOSHIRO MATSUMOTO, TAKAYOSHI TOBE, OSAMU YOSHIDA, MIEKO MIYAKAWA

The First Department of Surgery, The Department of Urology, Faculty of Medicine, Kyoto University, Sakyo-ku, Kyoto, Japan.

Arch Jpn Chir 50: 45~55, 1981.

Hepatic tumor was observed in about 80% of ICR (SLC) mice which were given 0.3% solution of Direct Deep Black-Extra (DDB-EX). The tumor showed a histology of hepatocellular carcinoma, however, the cholangiocellular carcinoma and cirrhosis were not observed. Serum AFP was detected in about 90% of tumor bearing mice by either single radial immunodiffusion (SRID) method or latex fixation (LF) method. A correlation between the size of the tumor and AFP level was observed in the group in which the AFP was detectable by SRID method. Besides hepatic tumor, soft tissue tumor was observed in about 30% of the mice with histology of squamous cell carcinoma whose origin was mammary gland.

京都大学医学部外科学教室第1講座 麻田 勇, 松本由朗, 戸部隆吉
京都大学医学部泌尿器科教室 吉田 修, 宮川美栄子

Relationship Between Appearance of AFP-Producing Cells and Serum AFP Levels in Chemically Induced Mouse Hepatoma

ISAMU ASADA, YOSHIRO MATSUMOTO, TAKAYOSHI TOBE

The First Department of Surgery, Faculty of Medicine, Kyoto University, Sakyo-ku, Kyoto, Japan.

Arch Jpn Chir 50: 56~66, 1981.

The relationship between the productivity of AFP, the serum AFP level by single assay and the pattern of periodic assay of AFP was studied using chemically induced hepatoma in mice. The productivity of AFP in the tumor tissue is demonstrated as a density of AFP-positive cell by immunofluorescent technique. The single assay serum AFP level does not always reflect the productivity of AFP in the tumor tissue. On the contrary, the pattern of serial change of serum AFP level tends to have a high correlation to the degree of productivity of AFP in the tumor tissue.

京都大学医学部外科学教室第1講座 麻田 勇, 松本由朗, 戸部隆吉

Studies on Surgical Adjuvant Chemotherapy for Colorectal Cancer-Especially the Administration of Neocarzinostatin into the Lumen of the Colon or Rectum using a Double Balloon Catheter and Iontophoresis

SHINJI AKAO

The Second Surgical Division, Yamaguchi University School of Medicine (Director: Prof. Dr. KOICHI ISHIGAMI), Ube, Yamaguchi, Japan.

Arch Jpn Chir 50: 67~82, 1981.

For the purpose of improving the operative curability of colorectal cancer, the author studied on local adjuvant chemotherapy combined with operation, intraluminal administration and intramural injection of 5-FU and NCS, and intraluminal administration of NCS combined with NCS-Iontophoresis. Considering the high levels of drug distribution, intramural injection of 5-FU and NCS-Iontophoresis are effective on the colorectal cancer as an adjuvant chemotherapy.

山口大学医学部第2講座 赤尾伸二

A Study on Non-specific Immunity of Whole Body Irradiated Mice SEIICHI KINOSHITA

Second Department of Surgery, Faculty of Medicine, Kyoto University (Director: Prof. Dr. YORINORI HIKASA) Sakyo-ku, Kyoto, Japan.

Arch Jpn Chir 50: 83~94, 1981.

Spleen weight and lymphoproliferative response to mitogens after whole body irradiation in C3H/He mice were periodically examined.

Spleen weight and mitotic responses decreased after irradiation. B-cell was suspected to be more radiosensitive than T-cell.

OK-432 had little effect on the lowered response to PHA after irradiation, but elevated the lowered response to LPS. Spleen cells in irradiated mice injected with OK-432 suppressed lymphoproliferative response to PHA, Con A and LPS of normal spleen cells. It was indicated that Sephadex G-10 adherent cells had more suppressive activity than non-adherent cells.

京都大学医学部外科学教室第2講座 木下誠一

Clinical Study of the Cervical Intra-discal Pressure HIROTSUGU ODA

From the Department of Orthopaedic Surgery, Yamaguchi University School of Medicine (Director: Prof. Dr. SUSUMU HATTORI), Ube, Yamaguchi, Japan.

Arch Jpn Chir 50: 95~116, 1981.

Cervical intra-discal pressure were measured during motion and traction of cervical spine.

1) In normal discs, the pressure indicated 3.17 ± 0.59 kg/cm² in supine position. With sitting position, the pressure went up indicating 4.41 ± 0.79 kg/cm² in neutral, 5.9 ± 1.1 kg/cm² in flexion, 9.3 ± 1.62 kg/cm² in extension.

As degeneration of the discs progresses, the intradiscal pressure decreased and showed almost the pattern of flexion > neutral > extension or extension > neutral > flexion.

2) The pressure went down as the weight of traction increased and rate of decrease in the pressure was larger in 0~6 kg.

When 10 kg weight was applied, the pressure indicated 43% of that of pretraction in normal discs, but showed "Zero" in most degenerated discs in supine position.

The pressure went up as the weight of traction decreased, but when weight was all removed, the pressure was not recovered to the level of pretraction.

山口大学医学部整形外科教室 小田裕胤

Clinical Study on Selective Arteriography of the Spinal Cord in Disorders of the Thoracic and Thoraco-lumbar Region

TERUAKI SHIBATA

Department of Orthopaedic Surgery, Yamaguchi University School of Medicine (Director: Prof. Dr. SUSUMU HATTORI), Ube, Yamaguchi, Japan.

Arch Jpn Chir 50: 117~142, 1981.

The purpose of this paper is to elucidate hemodynamics on spinal artery of thoracic or thoraco-lumbar spinal disorders. In the author's series there are 45 cases.

The findings of spinal artery of disorders have been analysed.

The results are follows;

- 1) Arteriograms demonstrate mostly the location and the extent of lesion in the spinal cord.
- 2) The localization of arterial occlusion suggests the direction of the expanded lesion in the spinal cord.
- 3) In most cases, thoracic or thoraco-lumbar myelopathy has abnormal findings of the anterior spinal artery.
- 4) Selective spinal arteriography gives us useful information on hemodynamics of the spinal artery in thoracic or thoraco-lumbar disorders.

山口大学医学部整形外科科学教室 柴田輝明

Study on Pathogenesis of Thoracic Outlet Syndrome—Clinical and Morphological Study—

TETSUO IMAGAMA

Department of Orthopaedic Surgery, Yamaguchi University School of Medicine, (Director: Prof. Dr. SUSUMU HATTORI), Ube, Yamaguchi, Japan.

Arch Jpn Chir 50: 143~170, 1981.

The author presumes that the pathogenesis of this disorder is compression of this neurovascular bundle at the thoracic outlet region proceed by narrow interscalene triangle under the condition of narrow costoclavicular space, plus dynamic factor or direct trauma in the thoracic outlet region. Narrow interscalene triangle is mainly due to thickening, tendon-like or anomaly of the scalenus anticus and medius muscles, or anomalous band such as scalenus minimus muscle. And it is also considered that disfunction of sympathetic nerve system might be involved in the appearance of vascular compression symptoms.

山口大学医学部整形外科科学教室 今釜哲男

Long-Term Pacing in Conscious Dogs with Experimental Heart Block: Hemodynamic Changes at Rest and during Exercise

SHINJI MURATA

Second Department of Surgery, Faculty of Medicine, Kyoto University (Director: Prof. Dr. YORINORI HIKASA), Sakyo-ku, Kyoto, Japan.

Arch Jpn Chir 50: 171~189, 1981.

Hemodynamic changes in conscious paced dogs with complete heart block have been compared with these in unpaced dogs with complete heart block, and normal dogs, both at rest and during treadmill exercise after a period over two and a half years.

Conclusively, if the residual capacity for physical work is profoundly related to the increase of cardiac output, as Anderson emphasizes, the chronically paced patients with heart block has more than 70% of the normal healthy persons, and 20% higher capacity than the unpaced patients with heart block.

京都大学医学部外科学教室第2講座 村田真司

Chemical Analysis of Gallstones

[I] Extraction and Quantification of Gallstone Components

SUMIO MUKAIHARA

Second Department of Surgery, Faculty of Medicine, Kyoto University. (Director: Prof. Dr. YORINORI HIKASA), Sakyo-ku, Kyoto, Japan.

Arch Jpn Chir 50: 190~201, 1981.

[I] Extraction and quantification of gallstone components

A microchemical technique for the analysis of gallstones has been developed. This method requires only 10 mg of a sample and is easy, rapid and accurate. Stepwise solvent extraction consists of petroleum ether, 1N-hydrochloric acid, petroleum ether, and dimethylsulfoxide, with ultrasonic stirring and centrifugation. Each step takes less than 20 minutes. Aliquots of the extracts are used for colorimetric determinations of cholesterol, fatty acids, calcium, inorganic phosphorus and bilirubin. Bilirubin and biliverdin of gallstones are directly extracted with acidified DMSO. Bilirubin is measured by Malloy-Evelyn's method, bilirubin and biliverdin by the oxidation method. Biliverdin is determined from the difference of the values of the two methods. The recoveries of each gallstone component range from 94% to 106% in these colorimetric determinations.

京都大学医学部外科学教室第2講座 向原純雄

Late Results of Open Mitral Commissurotomy —Factors Influencing Long-term Functional Rehabilitation—

YUTAKA KONISHI, NORIKAZU TATSUTA, KAZUAKI MINAMI, KATSUHIKO MATSUDA, KAZUO HIRATA, HIROSHI ISHIHARA, YUKIO CHIBA, ARIO YAMASATO, SHINJI MURATA, YOSHISADA SHIRAISHI, TOMOHIKO MURAGUCHI and YORINORI HIKASA

The 2nd Department of Surgery, Faculty of Medicine, Kyoto University, Sakyo-ku, Kyoto, Japan.

Arch Jpn Chir 50: 202~211, 1981.

A total of 60 patients who survived for at least one year after open mitral commissurotomy were analyzed to define the factors which prevent complete functional rehabilitation (NYHA Class I) following surgery.

Duration of symptoms, presence of atrial fibrillation or coexisting valvular disease, cardiac size and pathology of the mitral valve were closely related to the prognosis. Especially, the results of valvotomy in cases with subvalvular lesion were poor and valve replacement in such cases should be considered more actively than before. Furthermore, early operation, prior to the development of atrial fibrillation or secondary tricuspid regurgitation, is recommended.

京都大学医学部外科学教室第2講座 小西 裕, 他11名

Surgical Treatment of Esophageal Varices in Portal Hypertension

AKIHIKO GOTO, ATSUYOSHI ONITSUKA, JINZO FUKUDA, MASATOMO HAYASHI, RYOSHO TOMITA, TOSHIO SAIKA, HAJIME YAMAUCHI, TOSHIKI SAITO, NOBUYASU KANO, TOSHIHIKO SAWAMURA and TAKUYA UMEMOTO

The First Department of Surgery, Gifu University School of Medicine, Gifu, Japan.

Arch Jpn Chir 50: 212~218, 1981.

Eighty-seven patients underwent surgical treatment for esophageal varices. The surgical treatment was portal systemic shunt, thoracic esophageal transection, abdominal devascularization with splenectomy, upper gastric resection and upper gastric transection with splenectomy. The portacaval shunt is now no longer performed in Japan, because of the high frequency of postoperative encephalopathy. Thoracic esophageal transection (Sugiura's method) appears to be effective for esophageal varices. Other direct surgical treatments would be recommended to poor risk patients depending of clinical features.

岐阜大学医学部第1外科学教室 後藤明彦, 他10名

Clinical Application of a New Intravenous Fat Emulsion, "Venolipid"

HIROSHI, TANIMURA, YORINORI HIKASA, NOBUAKI KOBAYASHI, SUMIO MUKAIHARA, HITOSHI KATO, KIICHIRO MIKI, KEISUKE MARUYAMA, TSUKASA SEKIYA, TOMONOBU SATO, HIROSHI TAKAHASHI and TOHRU SAITO
Second Department of Surgery, Faculty of Medicine, Kyoto University (Director: Prof. Dr. YPROPNRI HIKASA), Sakyo-ku, Kyoto, Japan.

KIYOSHI OHSUMI and KINYA HASHIMOTO Mitsubishi Kyoto Hospital
KAZUMASA INOUE Takeda Hospital, YASUO MURAYAMA Shimazu Hospital
IANAE MATSUDA The Japan Baptist Hospital

Arch Jpn Chir 50: 219~228, 1981.

An intravenous fat emulsion "Venolipid" composed of soy bean phospholipid as a surfactant and newly produced in Japan, was applied clinically in 20 patients mainly with GI and biliary tract disorders in the surgical field. 500 ml of 10% Venolipid was given intravenously daily for consecutive 5 to 8 days. Serum average levels of total lipid, triglycerides, phospholipids, total cholesterol and free fatty acids increased on the following day of the last administration. However, one week later, each of them returned within normal limits. Serious side effects were not observed at all. It might be concluded that Venolipid can be given clinically as safely as currently used fat preparations emulsified by egg yolk lecithin.

京都大学医学部外科学教室第2講座 谷村 弘, 他14名

Acute Gastric Anisakiasis

—with Special References to Clinical Features and its Roentgenological and Endoscopic Findings—

TADAKAZU YOH and KUREO TSUSHIMI

Surgical Department of Tsushimi Hospital

Arch Jpn Chir 50: 229~234, 1981.

Clinical, roentgenological and endoscopic investigations have been carried out on 23 cases of acute gastric anisakiasis for the past four years since February 1977. Results were as follows:

The parasite bodies which identified as Anisakis larva type I were discovered and picked up with biopsy forceps of fiberscope in all cases.

We could ascertain that all the patients have eaten raw mackerel before onset.

Incidence of anisakiasis were more common in women than in men sexes and in spring among four seasons.

It took 2 days on the average from onset to picking up the Anisakis larva.

X-ray examinations revealed the marginal rigidity of the gastric outline, marked swelling of the mucosa and widened gastric angle. Their X-ray findings were similar to the gastric allergy.

Endoscopic examinations showed edematous swelling around the sites of the larval penetration to the gastric wall. Careful difference for edematous elevation like a submucosal tumor is needed.

都志見病院 楊 忠和, 都志見久令男

A Case of Lipoma of the Terminal Ileum Showing Intussusception and Melena

YOSHINORI NIO, NAOKI NITTA, AKIRA TANAKA, KOUICHI NAKAMOTO, SEI-ICHI KINOSHITA, and KIMIO HENMI

Department of Surgery, Ako Municipal Hospital (Director: Dr. WASHIRO OGINO)
Ako, Hyogo, Japan.

Arch Jpn Chir 50: 235~241, 1981.

A 72 years old man was admitted to our clinic, complaining of massive melena and lower abdominal pain. The X-ray examination by barium enema revealed intussusception of the ascending colon and an oval tumor of the terminal ileum. The tumor was suspected to be benign by angiography. Right hemicolectomy was performed and the specimen showed a polypoid tumor, $45 \times 43 \times 37$ mm in size, at 10 cm oral site from the ileocecal valve.

The histological finding of the tumor was lipom of the ileum.

赤穂市民病院外科 仁尾義則, 新田直樹, 田中 明, 木下誠一, 辺見公雄

Malignant Melanoma of the Rectum. Report of one Case

HIROYUKI NOGUCHI and MASAHARU KATSUMI

Department of Gastroenterological Surgery, Wakayama Medical College, Wakayama, Japan.

MASAO HASHIMOTO, KENJI TSUHATA, KIYO RYO and GENTA ICHIMIYA

Department of Surgery, Wakayama Rosai Hospital, Wakayama, Japan.

Arch Jpn Chir 50: 242~249, 1981.

A case of malignant melanoma arising in the rectum is described and the literature is reviewed.

A 78 year-old Japanese woman was admitted to the Wakayama Roasi Hospital because of rectal bleeding with pain. She was diagnosed rectal carcinoma because the tumor had shown ulceration and no abdominal pigmentation had been found in its surface.

Following the abdominoperineal rectal amputation, the resected specimen revealed malignant melanoma by pathological examination.

和歌山医科大学消化器外科 野口博志, 勝見正治
和歌山労災病院外科 橋本雅夫, 津秦建治, 梁 貴容, 一宮源太

Studies on the Pathogenesis of Stress Ulcers

TOSHISHIGE SHIMOI

The Second Surgical Division, Yamaguchi University School of Medicine (Director: Prof. Dr. KOICHI ISHIGAMI), Ube, Yamaguchi, Japan.

Arch Jpn Chir 50: 253~271, 1981.

Stress ulcers were produced by immersing restrained rats into water. The microcirculatory disturbance of the gastric mucosa was demonstrated in these stressed rats. The activities of cathepsin (the auto-tissue protein splitting enzyme, one of the lysosomal enzymes) of the gastric mucosa in stressed rats was significantly enhanced as compared with findings in normal rats, both histochemically and biochemically. Vagotomy, prednisolone and prostaglandin E₁ inhibited the increase of catheptic activities of the gastric mucosa in stressed rats and had a protective effect against stress ulcer formation.

山口大学医学部外科学第2講座 下井利重

Gallstones in Western Japan —Epidemiologic Factors Affecting the Type and Location of Gallstones—

YORINORI HIKASA, MASAO NAGASE, ROGER D. SOLOWAY*, HIROSHI TANIMURA, MOTOICHI SETOYAMA, HITOSHI KATO, NOBUAKI KOBAYASHI, SUMIO MUKAIHARA, TOSHIO KAMATA, KIICHIRO MIKI

Second Department of Surgery, Faculty of Medicine, Kyoto University, Sakyo-ku Kyoto, Japan.

*University of Pennsylvania School of Medicine, Pa, USA.

Arch Jpn Chir 50: 272~288, 1981.

Epidemiologic data, prospectively collected on 3387 patients operated upon for cholelithiasis at 40 hospitals in western Japan were analysed to identify factors affecting type and location of gallstones. Stones were classified visually as cholesterol (75%), bilirubin (16%) or black (9%) stones. At present, the differences between Japanese and United States cholelithiasis lie in the increased incidence of bilirubin and decreased incidence of black stones. There was an increased incidence of common bile duct stones among Japanese patients. In addition, there was a significant increase in the incidence of cholesterol stones in common bile duct compared to United States patients.

京都大学医学部外科学教室第2講座 日笠頼則, 長瀬正夫, Roger D. Soloway, 谷村 弘, 瀬戸山元一, 加藤仁司, 小林展章, 向原純雄, 鎌田寿雄, 三木毅一郎

Effects of Enflurane on the Brain Electrical Activities of Experimental Seizures in Cats

NOBUKATA URABE

Department of Anesthesiology, Faculty of Medicine, Kyoto University (Director: Prof. Dr. KENJIRO MORI), Sakyo-ku, Kyoto, Japan.

Arch Jpn Chir 50: 289~294, 1981.

Ictal periods in penicillin-seizures were shortened gradually by increasing concentration of enflurane, until they were abolished by 3% enflurane. However, sporadic spikes increased along with the shortening of ictal periods. Average duration of seizures by bicuculline 0.2 mg/kg i.v. was approximately 30% and 20% of control at 1.5 and 4.0 % enflurane, respectively.

In the amygdaloid-kindling model, there developed after-discharges in the dorsal hippocampus at low concentration. At high concentration the discharges involved the cortex and other areas.

It is concluded that enflurane has anti-convulsive effect against experimental seizure models.

京都大学医学部麻酔学教室 浦部伸方

Clinical Studies on Cervical Osteochondrosis —In Special Reference to Type I of Myelopathy in Our Classification—

TATSUHIKO MIYAMOTO

Department of Orthopedic Surgery, Yamaguchi University School of Medicine (Director: Prof. Dr. SUSUMU HATTORI), Ube, Yamaguchi, Japan.

Arch Jpn Chir 50: 295~312, 1981.

We have classified cervical osteochondrotic myelopathy into 3 types. The characteristic clinical features of 16 patients diagnosed myelopathy type I were reported as follows. The most frequent initial symptom was numbness in the hand. They had hand muscle atrophy, clumsiness of the finger movement and sensory deficit in the gauntlet or the ulnar 2 or 3 digits without neurological deficits in the lower limbs. On X-ray examination and myelography, affected interspaces were mainly located in C₄₋₅ and/or C₅₋₆. These symptoms, signs and the findings of electrophysiological examinations (EMG, SEP) of type I were different from those of radiculopathy.

The extent of the damage in the cord of myelopathy type I was also discussed.

The author concludes that myelopathy type I is an early stage of cervical osteochondrotic myelopathy.

山口大学医学部整形外科教室 宮本龍彦

Studies on Experimental Cervical Spondylotic Myelopathy

SHUNKA NISHIJIMA

Department of Orthopedic Surgery, Yamaguchi University School of Medicine (Director: Prof. Dr. SUSUMU HATTORI), Ube, Yamaguchi, Japan.

Arch Jpn Chir 50: 313~329, 1981.

Experimental studies were done to clarify the etiology and pathogenesis of cervical spondylotic myelopathy.

Three metal nails were driven into C₄, C₅ and C₆ spine of 40 rabbits through the anterior approach to a depth of 0.25 mm at intervals of 3 weeks. Ten rabbits developed "delayed spinal paralysis" with sagittal canal diameter of 45% on an average of 9 months after the operation. Microangiogram showed reduced filling of the vessels on the cord.

Central artery and its branches were deformed with elongation of the small arteries in the lateral columns.

Histological findings showed degenerative change of the gray matter and demyelination around the gray matter to lateral column.

Conclusion is that mechanical factors compress the nervous tissue and deform the small vessels in the cord, which result in the ischemia of the gray matter to the lateral column.

山口大学医学部整形外科教室 西嶋嵩嘉

Epidemiological and Clinical Study of Ossified Yellow Ligament in the Thoracic Spine

KAZUNARI TSUE

Department of Orthopedic Surgery, Yamaguchi University School of Medicine (Director: Prof. Dr. SUSUMU HATTORI), Ube, Yamaguchi, Japan.

Arch Jpn Chir 50: 330~351, 1981.

Incidence of ossified yellow ligament (O. Y. L.) was about 25% in the epidemiological investigation on asymptomatic group. The ossification were found mostly in the lower thoracic spine. The ossification in plain X-ray could be divided into 4 types. Jutting type was mostly observed in this asymptomatic group.

In our clinic 19 patients with thoracic myelopathy due to O. Y. L. have been treated surgically.

Knotty type was mostly observed in the myelopathy group. A-P diameter of the thoracic spine (T₁₁) showed that myelopathy group had significant narrowing of the canal. On roentgenography, O. Y. L. was often found to be associated with other spinal ligaments ossification.

Roentgenography, myelography and C. T. scanning including neurological investigation are important for diagnosis.

Laminectomy used air drill is the only one which will cure this type of thoracic myelopathy. The diagnosis should be made earlier and the results improve greatly.

山口大学医学部整形外科教室 津江和成

Alumina-Ceramics (Bioceram®) as the Implant Material in Anterior Cervical Fusion

YOSHIFUMI ODA, SHIN-ICHI MIYATAKE, YASUHIKO TOKURIKI, HAJIME HANDA

Department of Neurosurgery, Kyoto University Medical School, Sakyo-ku, Kyoto, Japan.

Arch Jpn Chir 50: 352~357, 1981.

A patient of cervical spondylosis was treated by anterior cervical fusion applying a new designed alumina-ceramic (Bioceram®) dowel in CLOWARD's technique.

A forty-seven-year old male had been suffered from hypesthesia in the both hands and spastic gait for more than one year. He was thoroughly relieved from all the symptoms soon after the operation. A development of thick bony cortices surrounding the Bioceram® dowel was demonstrated by the follow-up X-ray films.

Bioceram® has a compressive strength as 30,000 kg/cm², and has strong resistance against erodible alkali and acid. It has been reported that Bioceram® is a completely inert material in vivo and adhere with the surrounding bony tissue not only mechanically but also in some organic fashions without any intermediate fibrous tissues.

京都大学医学部脳神経外科学教室 織田祥史, 宮武伸一, 徳力康彦, 半田 肇

Surgical Treatment for Ruptured Aneurysm of Sinus of Valsalva

TOSHIHIKO SAGA, NOBUO WAKAKI, SHUNJI HORIO, HIROSHI OKA, SHOZO NORITAKE, TAKASUMI NISHIOKA, HIDETAKA OKU, JUN KAWAI, MASAHIRO TASHI*, RYO KATORI*, and HITOSHI SHIROTANI

The Department of Cardiovascular Surgery, and The First Department of Internal Medicine*, Kinki University School of Medicine, Sayama-cho, Osaka, Japan.

Arch Jpn Chir 50: 358~365, 1981.

Two patients with ruptured aneurysm of sinus of Valsalva (RASV) into the right ventricle were reported and surgical intervention for them was discussed.

Case 1 was RASV type I of KONNO's classification with supracristal ventricular septal defect. Case 2 was RASV type II with infracristal defect.

At operation, it is imperative to avoid the recurrence of RASV and postoperative aortic regurgitation. So, we make it a rule to resect the aneurysm completely and reconstruct the sinus of Valsalva with substitutive patch.

Trans-rightventricular closure with a sandwitched patch is, in particular, given a strong consideration for RASV type I or II with infracristal defect.

近畿大学医学部心臓外科学教室, 第1内科学教室 佐賀俊彦, 若木伸夫, 堀尾俊治, 梶弘志, 則武正三, 西岡孝純, 奥 秀喬, 河井 淳, 田仕雅洋, 香取 瞭, 城谷 均

Congenital Coronary Arterial Fistula

—A Case Report—

KAZUAKI MINAMI, NORIKAZU TATSUTA, YUTAKA KONISHI, KATSUHIKO MATSUDA, KAZUO HIRATA and YORINORI HIKASA

The 2nd Department of Surgery, Faculty of Medicine, Kyoto University (Director: Prof. Dr. YORINORI HIKASA), Sakyo-ku, Kyoto, Japan.

TADASHI HAYASHIDERA and TADASHI UEDA

Department of Pediatrics, Faculty of Medicine, Kyoto University (Director: Prof. Dr. HARUKI MIKAWA), Sakyo-ku, Kyoto, Japan.

Arch Jpn Chir 50: 366~376, 1981.

The case of a 7-year-old boy with left coronary artery to right atrium fistula was reported here. The fistula was closed with ligation and division at the distal portion just before entrance into right atrium, and was closed with sutures from the inside at the proximal portion. Additional aneurysmorrhaphy was performed at the proximal portion. Anti-coagulant drug was administered for three months postoperatively. The postoperative course was uneventful.

Ultrasonic cardiography was useful in detecting and observing the aneurysmatic dilatation of the aortic root of the fistula during diagnosis and follow-up study.

京都大学医学部外科学教室第2講座 南 一明, 龍田憲和, 小西 裕, 松田捷彦, 平田和男, 日笠頼則

京都大学医学部小児科学教室 林寺 忠, 上田 忠

Recurrent Intestinal Behcet —A Case Report—

YOH KASAHARA, YUKIKAZU YAMADA, SHIGERU TANAKA, SHUJI KAWAI, HIROKI MATSUMOTO, TAKAAKI SUDO, HIROYA UMEMURA, SEI SHIRAHARA and TAKESHI KUYAMA

The Second Department of Surgery, Kinki University School of Medicine (Director: Prof. Dr. TAKESHI KUYAMA), Sayama-cho, Osaka, Japan.

Arch Jpn Chir 50: 377~381, 1981.

"Intestinal Behcet" is a condition that makes ulcer formation in the alimentary tract during the course of Behcet's disease, and is one of the major fatalities of the disease. "Intestinal Behcet" is characterized by multiple ulcers, high rate of perforation, postoperative complication and recurrence. In the review of 138 surgical cases in the Japanese literature, 36 recurred cases are noted. In comparison with 60 non-recurred cases, several findings are discussed, and our own case is presented.

近畿大学医学部第2外科学教室 笠原 洋, 山田幸和, 田中 茂, 川合秀治, 松本博城, 須藤峻章, 梅村博也, 白羽 誠, 久山 健

Anatomy and Function of the Pylorus

SADAO OKAMURA, NOBUJI KONO and MASAHARU KASTUMI

Department of Gastroenterological Surgery, Wakayama Medical College, Wakayama, Japan.

Arch Jpn Chir 50: 405~413, 1981.

Many arguments have been presented in this decade against the structure and function of the pylorus.

The pylorus forms a characteristic well defined torus, yet it has no specific anatomical structure to be distinguished from that of the pyloric antrum.

It is the reason why some investigators doubt whether the pylorus functions physiologically as a sphincter at the gastric outlet.

But an intense interest has been taken towards the functioning pylorus since the demonstration of a pyloric high pressure zone, whose reaction to gastrointestinal hormones is obviously different from the other part of the stomach.

In this paper, an anatomy, physiology and dysfunction of the pyloric sphincter are presented in connection with our experiences on the pyloric sphincter preserving gastrectomy.

和歌山県立医科大学消化器外科 岡村貞夫, 河野暢之, 勝見正治

Quantitative Analysis of Preoperative Left Heart Volume in Tetralogy of Fallot

—The Effect on Results and Hemodynamics after Total Repair—

NAOKI SETSUIE

The 2nd Department of Surgery, Kyoto University, Faculty of Medicine (Director: Prof. Dr. YORINORI HIKASA), Sakyo-ku, Kyoto, Japan.

Department of Surgery, Heart Institute, Hyogo Kenritsu Amagasaki Hospital (Director: Dr. HITOSHI SHIROTANI), Hyogo, Amagasaki, Japan.

Arch Jpn Chir 50: 414~425, 1981.

Quantitative analysis of left heart volume on preoperative angiogram in cases of tetralogy of Fallot was performed retrospectively in three patients who died of left heart failure immediately after total correction in 14 with postoperative pulmonary hypertension (PH) and in 20 survivors with an excellent postoperative course and hemodynamics. It was concluded that primary repair is indicated only for those with 40% or greater normal values of left atrial maximal volume (LAMax) and also with 60% or more of normal of left ventricular end-diastolic volume (LVEDV). The patients who have a 40% of normal or less value of LAMax and a normal value of LVEDV can survive the total correction, however, postrepair PH develops, and such can be improved at a later period if the total repair is performed during early childhood.

京都大学医学部外科学教室第2講座, 兵庫県立尼崎病院心臓血管外科 節家直己

Clinical Studies on the Segmental and Conductive Spinal Evoked Potentials

HIRONOBU KOTANI

Department of Orthopaedic Surgery, Yamaguchi University School of Medicine (Director: Prof. Dr. SUSUMU HATTORI), Ube, Yamaguchi, Japan.

Arch Jpn Chir 50: 426~444, 1981.

Spinal evoked potentials (SEP) from human spinal cord were studied in 78 patients with spinal cord lesion or root lesion to determine the location, severity and extension of the lesion.

Segmental (SEP) from cervical and lumbar enlargement of the spinal cord were recorded after the stimulation of the median and tibial nerve respectively, and cauda equina action potentials were recorded, stimulating the tibial nerve. Ascending and descending conductive SEP were recorded from the epidural space by the epidural stimulation of the spinal cord.

In the case with extensive lesions involving the cervical and thoracic cords, it is possible to diagnose the level of the main lesion and the function of the spinal cord including cauda equina by observing the segmental SEP, conductive SEP and cauda equina action potentials.

山口大学医学部整形外科学教室 小谷博信

Computed Tomography of the Thoracic Canal

—Experimental and Clinical Studies—

SHUJI NAKAMURA

Department of Orthopaedic Surgery, Yamaguchi University School of Medicine, Ube, Yamaguchi (Director: Prof. Dr. SUSUMU HATTORI), Ube, Yamaguchi, Japan.

Arch Jpn Chir 50: 445~460, 1981.

A study was carried out to investigate the configuration and dimension of normal thoracic canal and pathological condition of thoracic canal stenosis.

Thoracic canal was studied in twelve normal cases, nine cases of cervical myelopathy with developmental cervical stenosis and four cases of thoracic myelopathy with thoracic ossification of yellow ligament.

Thoracic canal was narrowed in developmental cervical canal stenosis in sagittal diameter, but not narrowed in transverse diameter.

Three of four cases of ossification of thoracic yellow ligament had narrow canals.

Concerning to sagittal diameter, there was a good relation between dimension measured by conventional radiography (Hattori's method) and CT scans.

山口大学医学部整形外科学教室 中村修二

Genetic Study for Ossification of the Spinal Ligaments

NOBUO SETO

Department of Orthopaedic Surgery, Yamaguchi University School of Medicine (Director: Prof. Dr. SUSUMU HATTORI), Ube, Yamaguchi, Japan.

Arch Jpn Chir 50: 461~475, 1981.

This study is to try to elucidate causative factors of the ossification on ankylosing spondylitis (AS) and ankylosing hyperostosis (AH) in a special reference of a genetical study of AS and hereditary analysis of AH through family studies.

It is suggested that the genes controlling AS are not limited to HLA-B27 and the other factors might trigger the disease. The result of analysis of AH suggests that there exists a genetic diathesis of ossification of the spinal ligaments and a heredity of AH.

山口大学医学部整形外科学教室 瀬戸信夫

Chemical Analysis of Gallstones

[II] Classification and Composition of Human Gallstones

SUMIO MUKAIHARA

Second Department of Surgery, Faculty of Medicine, Kyoto University (Director: Prof. Dr. YORINORI HIKASA), Sakyo-ku, Kyoto, Japan.

Arch Jpn Chir 50: 476~500, 1981.

Six hundred and two specimens from 365 gallstones were analyzed by the previously described easy, rapid and accurate microchemical technique. The gallstones are classified into 5 main groups: cholesterol, bilirubin, black, combined and other. Cholesterol stones, with more than 70% cholesterol, are subdivided into 3 groups. Bilirubin stones, with about 30% bilirubin, are subdivided into 2 groups. Black stones are subdivided into 4 groups. Combined stones are subdivided into 2 groups. Fatty acid calcium stones, atypical cholesterol stones in the intrahepatic bile ducts, inorganic stones and unclassifiable stones are classified as other stones.

京都大学医学部外科学教室第2講座 向原純雄

Surgical Re-establishment of the Arterial Circulation in the Leg in Buerger's Disease—with Special Reference to the Efficacy of Prostaglandin E₁ used Concomitantly

YOSHIFUMI OKAMOTO, KENGO NAKAYAMA

The First Department of Surgery, Shimane Medical University, Izumo, Shimane, Japan.

HIROSHI WATANABE

The Department of Surgery, Ohtsu Red Cross Hospital, Otsu, Shiga, Japan.

MASATAKA OSARAGI

The Department of Surgery, Shimane Prefectural Central Hospital, Izumo, Shimane, Japan.

Arch Jpn Chir 50: 501~508, 1981.

The exact pathogenesis of Buerger's disease remains obscure. Controversy therefore exists concerning the valid policy of treatment for the disease. It is generally believed that an attempt at re-establishing the below-knee arterial circulation by an ordinary procedure, if made, yields no results other than extremely poor with regard to patency. Following surgical re-establishment in lower limb we used prostaglandin E₁ intraarterially. Prostaglandin E₁ has the property of inducing peripheral vasodilatation and antithrombosis. In 8 cases we could overcome in achieving improved patency of a long bypass graft in the presence of a slow-flow state of the below-knee arteries.

島根医科大学第1外科 岡本好史, 中山健吾

大津赤十字病院外科 渡辺 裕

島根県立中央病院外科 大仏正隆

Retrospective Evaluation of the Operative Methods for Cancer of the Rectum

AKIHIKO GOTO, ATSUYOSHI ONITSUKA, RYOSHO TOMIDA, MASATOMO HAYASHI, HARUHIKO FURUTA, NOBUYASU KANO, HAJIME YAMAUCHI, TOSHIKI SAITO, MITSU HARU KOKUBO and HIROSHI INUI

The First Department of Surgery, Gifu University School of Medicine, Gifu, Japan.

Arch Jpn Chir 50: 509~515, 1981.

During the last twenty-two years, 205 patients with carcinoma of the rectum underwent operation. The abdominoperineal resections were performed on cases in more advanced stage irrespective of location of cancer, while sphincter preserving operations on cases in less advanced stage at upper and lower rectum.

The sphincter preserving operations should be indicated for the cancer with localized type which are located at 6 to 8 cm distance above anal verge and with cancer invasion limited to the muscle layer.

岐阜大学医学部第1外科 後藤明彦, 鬼束惇義, 富田良照, 林 勝知, 古田治彦, 加納宣康, 山内 一, 斎藤敏明, 小久保光治, 乾 博史

Monostotic Fibrous Dysplasia of the Rib

KAZUAKI MINAMI

The Second Department of Surgery, Faculty of Medicine, Kyoto University, Sakyo-ku, Kyoto, Japan.

YOSHIO OKADA, SHOJI NAMIKAWA, MASAKI NAKAJIMA, ATSUMI MORI, SHOGORO HIGO and JUN SONO

The Second Department of Surgery, Shiga University of Medical Science, School of Medicine, Seta, Otsu, Japan.

Arch Jpn Chir 50: 516~525, 1981.

We experienced two cases of the monostotic fibrous dysplasia both involving the right 6th rib.

It is difficult to make an accurate diagnosis of the monostotic fibrous dysplasia from only the plane and tomo-roentgenogram preoperatively. And because there is a small incidence of malignance changing to sarcoma of the fibrous dysplasia, we think that lesion involving the rib should be excised slightly wider than necessary so as to include the periosteum, the intercostal muscles and parietal pleura.

京都大学医学部外科学教室第2講座 南 一明

滋賀医科大学第2外科学教室 岡田慶夫, 並河尚二, 中島真樹, 森 渥視, 肥後昌五郎, 藺 潤

Intraventricular Hemorrhage in Blunt Head Injury

TOYOSHIRO YAMAMOTO and MASAHIRO OGATA

Department of Neurosurgery, Kobe Municipal Central Hospital, Chūō-ku, Kobe, Japan.

Arch Jpn Chir 50: 526~533, 1981.

Five patients were recently found to have definite intraventricular hemorrhage (IVH) in blunt head injury as the main CT abnormality. All five cases were male and the age ranged from 3 to 75 years. Degree of severity of head injury was severe in all cases except one and clinical manifestations were very serious. Site of the impact was frontal in 4 cases and temporal in 1 case. Clinical manifestations, CT findings, the mechanism of traumatic IVH and prognosis were discussed.

Aseptic Necrosis of the Femoral Head after Pregnancy

AKIRA HATTORI, MASAOKI OGINO, YUICHI MIZUTANI, HITOSHI INABA

Department of Orthopedic Surgery, Akita University School of Medicine (Director: Prof. Dr. MICHIO ARAI), Akita, Japan.

Arch Jpn Chir 50: 534~538, 1981.

Reported cases of aseptic necrosis of the head of the femur associated with pregnancy are rare. A case is presented and other known predisposing causes of aseptic necrosis are discussed. The possibility that a normal pregnancy may very rarely be associated with aseptic necrosis is suggested.

秋田大学医学部整形外科教室 服部 彰, 荻野正明, 水谷洋一, 稲場 斉

Aspergilliosis Forming Fungus Ball —A Report of case—

YOSHIFUMI OKAMOTO, KENGO NAKAYAMA

The First Department of Surgery, Shimane Medical University, Izumo, Shimane, Japan.

Arch Jpn Chir 50: 539~542, 1981.

A 61-year-old-man complaining of hemoptysis and cough, was found an intracavitary aspergilloma surrounding by a crescent of air in the left upper pulmonary lobe on the chest roentgenogram. Left upper lobectomy was performed. Patient was rapidly cured.

The experience with antifungal drugs has not been uniformly encouraging, so lobectomy is the treatment of choice for the patient with aspergilloma unless other factors make the risk prohibitive. About fungus ball, some authors believe that aspergilloma may be a primary disease consequent to allergic bronchopulmonary aspergilliosis.

Surgical Correction of the Inferior Vena Cava Obstruction with Budd-Chiari Syndrome

KANJI IWAHASHI

1st Department of Surgery, Ehime University School of Medicine (Director: Prof. Dr. KENGO TSUNEKAWA), Onsen-gun, Ehime, Japan.

Arch Jpn Chir 50: 559~570, 1981.

Three patients of inferior vena cava obstruction with Budd-Chiari syndrome were reported. Two patients were treated by direct surgical approach to the inferior vena cava block, i.e., transcardiac membranotomy, and patching with autologous pericardium after an open resection. One patient was treated using a dilator to fracture the membrane.

Some considerations of pathogenesis, diagnosis, and several surgical procedures are discussed. According to our experience, the selected surgical procedure for the inferior caval obstruction should be depended on the type of occlusion.

愛媛大学医学部第1外科学教室 岩橋寛治

Application of a Microwave Tissue Coagulator to Hepatic Surgery. —The Hemostatic Effects on Spontaneous Rupture of Hepatoma and Tumor Necrosis—

KATSUYOSHI TABUSE and MASAHARU KATSUMI

Department of Gastrointestinal Surgery, Wakayama Medical College, Wakayama.

Arch Jpn Chir 50: 571~579, 1981.

The microwave tissue coagulator devised by us was tried in the management of four cases of spontaneously ruptured hepatoma, which is known to be difficult to treat surgically. Its excellent hemostatic and necrotizing effects were confirmed by autopsy in two cases and by second look operation in one case. One of the four patients whose hepatoma was excised without bleeding thanks to the use of the device was still alive and the rest of three survived 1 week to 5 months longer than expected. In the present paper, we discussed the clinical usefulness of our microwave tissue coagulator in the area of liver surgery and the possibility of surgical treatment of such intractable cases of hepatoma with the aid of this device.

和歌山県立医科大学消化器外科 田伏克博, 勝見正治

Studies on Silver Reactive Cells: The Relation of Pancreatic Islet Cells to Zinc

MASAHISA NAKAGAWA

Department of Pathology, Faculty of Medicine, Kyoto University (Director: Prof. Dr. OSAMU MIDORIKAWA), Sakyo, Kyoto 606, Japan.

Arch Jpn Chir 50: 580~588, 1981.

Islet cells stained by one of the Grimelius, the Hellerström-Hellman silver method and the Gomori aldehyde-fuchsin stain were compared with those stained by the Voigt sulfide-silver method for zinc in the same sections of normal pancreas from several animals.

The following results were obtained in all animals examined.

- (1) Most of cells containing zinc are A and B cells.
- (2) D cells do not contain zinc.
- (3) In addition to D cells, there are a few cells which do not contain zinc.

京都大学医学部病理学教室 中川正久

Studies on Silver Reactive Cells: Histochemical Identification of Silver Reactive Cells in the Human Pituitary Gland

MASAHISA NAKAGAWA

Department of Pathology, Faculty of Medicine, Kyoto University (Director: Prof. Dr. OSAMU MIDORIKAWA), Sakyo, Kyoto 606, Japan.

Arch Jpn Chir 50: 589~598, 1981.

The sections of the human pituitary glands were stained by one of the Grimelius, the Hellerström-Hellman and the Mason-Fontana silver methods. The results were compared, in cellular level, with those stained on the same sections by conventional special procedures, such as PM-AB-PAS-OG stain.

The following results were obtained.

- (1) Corticotropin producing cells of human pituitary gland are not stained by the Grimelius silver method.
- (2) Cells in human pituitary gland stained by the Grimelius silver method are both thyrotropin producing cells and gonadotropin producing cells.
- (3) There are no cells stained by the Hellerström-Hellman or the Masson-Fontana method.

京都大学医学部病理学教室 中川正久

Surgical Treatment for Aortic Stenosis Associated with Narrow Annulus

KAZUAKI MINAMI, NORIKAZU TATSUTA, YUTAKA KONISHI, KATSUHIKO MATSUDA, KAZUO HIRATA, YUKIO CHIBA, ARIO YAMAZATO, HIROSHI ISHIHARA, KAZUHIKO MURAGUCHI, YOSHISADA SHIRAISHI, SHINJI MURATA and YORINORI HIKASA

The 2nd Department of Surgery, Faculty of Medicine, Kyoto University. (Director: Prof. Dr. YORINORI HIKASA)

TADASHI HAYASHIDERA and TADASHI UEDA

The Department of Pediatrics Faculty of Medicine, Kyoto University (Director: Prof. Dr. HARUKI MIKAWA)

Arch Jpn Chir 50: 599~610, 1981.

Konno's operation was performed on 2 cases with severe aortic valvular stenosis due to narrow annulus. In the first case, a 12-year-old boy, a Björk-Shiley prosthesis of 21 mm in diameter was inserted. In the early postoperative period LOS appeared but effectively controlled by medication and IABP. The boy is now active and doing well. In the second case, a 13-year-old girl, a Björk-Shiley prosthesis of 23 mm in diameter was used. Moderate right heart failure continued 2 weeks postoperatively due to a L-R shunt and tricuspid regurgitation. IABP was effective.

京都大学医学部外科学教室第2講座 南 一明, 龍田憲和, 小西 裕, 松田捷彦, 平田和男, 千葉幸夫, 山里有男, 石原 浩, 村口和彦, 白石義定, 村田真司, 日笠頼則
京都大学医学部小児科学教室 林寺 忠, 上田 忠

Clinical Application of Ensure® in Surgical Fields

TOHRU SAITO, HIROSHI TANIMURA, TOMONOBU SATO, HIROSHI TAKAHASHI, KEISUKE YOSHIDA, TAKASHI INAMOTO, KAZUHISA OOGAKI, NOBUAKI KOBAYASHI, and YORINORI HIKASA

The 2nd Surgical Department, Faculty of Medicine Kyoto University (Director: Prof. Dr. YORINORI HIKASA)

Arch Jpn Chir 50: 611~618, 1981.

1. Ensure which contained corn-syrup and sucrose as carbohydrates instead of lactose could be administered safely on Japanese people whose lactose was frequently deficient. Only one case of diarrhea was observed.
2. The patients with poor renal function could tolerate it because of its low total renal solute.
3. Even in diabetic patients, blood sugar level could be well controlled during Ensure administration.
4. Ensure is a low residue diet and so applicable to decrease fecal volume for colon preparation before surgery and enema study.

京都大学医学部外科学教室第2講座 斎藤 徹, 谷村 弘, 佐藤友信, 高橋 裕, 吉田圭介, 稲太 俊, 大垣和久, 小林展章, 日笠頼則

Two Cases of Calcifying Splenic Cyst

MAKOTO YAGI, EITETSU TOKUSAWA, MASATAKA YAKANO, MASAFUMI TAKENAKA, TETSUO TOTSUKA, and AKIRA HAJIRO

Department of Surgery, Shimada City Hospital:

MITSUHIRO MATSUMOTO, and TSUNEJI SHIMADA

Department of Internal Medicine, Shimada City Hospital:

TAKASHI TOSHIMITSU

Department of Pathology, Shimada City Hospital:

Arch Jpn Chir 50: 619~625, 1981.

Splenic cysts are a rare entity. In Japan there have been more than 140 cases reported since Arita et al. described the first case in 1890. Previously it was difficult to make definitive diagnosis preoperatively. Over the past year we have encountered two cases of splenic cysts. In case 1 experienced in 1977 we were not able to diagnose correctly before the operation. But in case 2 in 1980 we could make definitive diagnosis preoperatively with the aids of compiled imaging diagnosis. Since imaging studies such as ultrasonography, scintigraphy, CT scan and selective angiography are well developed, it does not seem that preoperative diagnosis of splenic cysts is difficult. The literature on this subject is briefly reviewed.

市立島田市民病院外科 八木 誠, 徳沢英哲, 高野正孝, 竹中正文, 戸塚哲男, 羽白 洸
市立島田市民病院内科 松本光弘, 島田恒治
市立島田市民病院病理 利光 敏

Reconstruction of an Upper Lip Deformity and the Coloboma in the Nasal Ala Accompanying with Freeman-Sheldon Syndrome

TAKU NARA

Department of Plastic Reconstructive surgery Iwate Medical University Hospital

Arch Jpn Chir 50: 626~632, 1981.

The author reconstructed microstomia, coloboma in the nasal ala and abnormal depressive philtrum dimple. The oral angular distance in microstomia was enlarged by Kazanjian's method. Though coloboma was reconstructed by implantation of a piece of the ear cartilage, grafted material was absorbed after 2 years.

Clinical and Experimental Studies of the Relationship Between Phasic Mitral Flow and Mitral Valve Echogram: Echocardiographic Evaluation of Annuloplasty for Mitral Regurgitation

HIROSHI ISHIHARA

The 2nd Department of Surgery, Faculty of Medicine, Kyoto University, Sakyo-ku, Kyoto, Japan.

(Director: Prof. Dr. YORINORI HIKASA)

Arch Jpn Chir 50: 649~668, 1981.

In an experiment with mongrel dogs with normal mitral valves, MR, or mitral annuloplasty, echocardiographically recorded mitral valve motion was compared with phasic transmitral flow which was recorded simultaneously by electromagnetic flowmetry.

In patients, the hemodynamic results of pre- and postoperative cardiac catheterizations were correlated with the echogram of mitral valve motion.

The usefulness of echocardiography, especially with corrected E-F slope, was argued in the determination of the degree of MR and in the evaluation of mitral reconstructive surgery.

京都大学医学部外科学教室第2講座 石原 浩

Experimental and Clinical Studies on Various Methods of Myocardial protection —With Special Reference to Mannitol-Insulin-Potassium (MIK)-Solution

KATSUHIKO MURATA

The 2nd Department of Surgery, Faculty of Medicine, Kyoto University, Sakyo-ku, Kyoto, Japan.

Arch Jpn Chir 50: 669~688, 1981.

In this paper, 9 model groups for myocardial protection were inspected in animal experiments from the aspect of myocardial energy metabolism, cardiac function and ultrastructural evaluation.

I concluded that topical cooling (myocardial temperature 15°C) with Young Solution and cold cardioplegic coronary perfusion containing Mannitol-Insulin-Potassium (MIK) should be now the best recommended technique for myocardial protection.

The absolute safe period of ischemia in this method was 180 min. from the point of myocardial energy metabolism and cardiac function in animal experiments.

In clinical applications, this method was also used with excellent results from observations of myocardial ultrastructure, cardiac function and intra and post-operative changes of serum CPK-MB activity.

京都大学医学部外科学教室第2講座 村田雄彦

Surgical Treatment of Type B Complete Atrioventricular Canal

KAZUAKI MINAMI, NORIKAZU TATSUTA, YUTAKA KONISHI, KATSUHIKO MATSUDA, KAZUO HIRATA, ARIO YAMASATO, YUKIO CHIBA, HIROSHI ISHIHARA, YOSHISADA SHIRAIISHI, KAZUHIKO MURAGUCHI, SHINJI MURATA and YORINORI HIKASA

The 2nd Department of Surgery, Faculty of Medicine, Kyoto University (Director: Prof. Dr. YORINORI HIKASA) Sakyo-ku, Kyoto Japan.

TADASHI HAYASHIDERA and TADASHI UEDA

Department of Pediatrics, Faculty of Medicine, Kyoto University (Director: Prof. Dr. HARUKI MIKAWA)

Arch Jpn Chir 50: 689~698, 1981.

A 4-year-old boy with type B complete A-V canal, complicated pulmonary stenosis and Down's syndrome, was operated upon, using cold cardioplegic myocardial protection.

An abnormal papillary muscle was divided into halves, making a suture-line between the divided papillary muscles. The anterior and posterior common leaflets were incised in the midline and were reconstructed with a cross-patch technique which was specially designed. The patient survived the operation. The postoperative cardiac catheterization revealed no residual shunt at atrial or ventricular levels and minimum regurgitation of either atrio-ventricular valves.

The method in which the abnormal papillary muscle is divided and a cross-patch is used, is advisable for type B complete A-V canal.

京都大学医学部外科学教室第2講座 南 一明, 龍田憲和, 小西 裕, 松田捷彦, 平田和男, 山里有男, 千葉幸夫, 石原 浩, 白石義定, 村口和彦, 村田真司, 日笠順則
京都大学医学部小児科学教室 林寺 忠, 上田 忠

Evaluation of the Amylase Creatinine Clearance Ratio in Postoperative Patients

AKIRA TANAKA, TOSHIHIRO ICHIKAWA, NAOKI NITTA, YOSHINORI NIO, KIMIO HENMI

Department of Surgery, Ako Municipal Hospital (Director: Dr. WASHIRO OGINO) Kariya, Ako, Hyogo, Japan.

Arch Jpn Chir 50: 699~703, 1981.

The value of the amylase creatinine clearance ratio (ACCR) was assessed in 21 patients undergoing alimentary tract surgical procedures.

In the postoperative pancreatitis group, Mean ACCR rose from a preoperative level of 2.52 ± 0.47 to 7.60 ± 4.31 on the first postoperative day ($P < 0.05$).

In the non-postoperative pancreatitis group, Mean ACCR rose from a preoperative level of 2.60 ± 1.00 to 3.69 ± 0.87 on the first postoperative day ($P < 0.01$).

We conclude that the ACCR is often abnormally elevated nonspecifically following alimentary tract surgery and cannot be used as evidence of postoperative pancreatitis.

赤穂市民病院外科 田中 明, 市川利洋, 新田直樹, 仁尾義則, 辺見公雄

Clinical Evaluation of Immunochemotherapy with Streptococcal Preparation "OK-432" on Inoperable Advanced Cancers

YOSHINORI NIO, NAOKI NITTA, AKIRA TANAKA, TOSHIHIRO ICHIKAWA
and KIMIO HENMI

Department of Surgery, Ako Municipal Hospital, Kariya, Ako, Hyogo, Japan.

Arch Jpn Chir 50: 704~710, 1981.

Between 1973 and 1980, out of 185 cases of inoperable advanced cancers, 54 were administered non-specific immunostimulator OK-432 in combination with chemotherapy, 70 with chemotherapy alone and 61 without anti-cancer agent. The therapeutic effect better than 1-A of Karnofsky's criteria was obtained in 8.0% of chemotherapy group and in 21.0% of OK-432 group. The mean survival term was 2.2 months for non-chemotherapy group, 4.2 for chemotherapy group and 5.9 for OK-432 group. The one year survival rate was respectively 0, 6.0 and 18.0%.

It was concluded that the clinical benefit and the improvement of survival rate could be obtained by immunochemotherapy with OK-432.

赤穂市民病院外科 仁尾義則, 新田直樹, 田中 明, 市川利洋, 辺見公雄

Microwave Tissue Coagulation in Partial Splenectomy for Non-parasitic Splenic Cyst

KATSUYOSHI TABUSE and MASAHARU KATSUMI

Department of Gastroenterological Surgery, Wakayama Medical College, 7-bancho, Wakayama, Japan.

Arch Jpn Chir 50: 711~717, 1981.

A 57-year-old female patient with splenic cyst was subjected to partial splenectomy, in which a microwave tissue coagulator devised by the authors was used with a satisfactory result. In effect, the use of this device led to a perfect hemostatic effect and made it feasible to minimize the resected portion of the spleen. In this way, it was shown to serve for preserving the normal splenic parenchyma. With the aid of our tissue coagulation method, partial splenectomy can be performed simply and safely without foreseeable troubles.

和歌山県立医科大学消化器外科 田伏克惇, 勝見正治

Simplified Determination of Copper, Zinc and Manganese in Plasma and Bile by Flameless Atomic Absorption Spectrometry

TSUKASA SEKIYA, HIROSHI TANIMURA, and YORINORI HIKASA

The 2nd Department of Surgery, Faculty of medicine, Kyoto University (Director: Prof. Dr. YORINORI HIKASA), Sakyo-ku, Kyoto, Japan.

Arch Jpn Chir 50: 729~739, 1981.

Flameless atomic absorption spectrometry is very sensitive and requires only a small sample, so that it is highly suitable for the measurement of trace metals in biological materials. We studied a direct dilution method (with pure water) for the determination of copper, zinc and manganese in human plasma and bile with a flameless instrument. Except for plasma manganese, the reproducibility and recovery in each case were satisfactory, and matrix interferences were not detected with the use of a deuterium arc background corrector. The coefficients of variation were under 6.7%, and the range of average recovery was from 95.7% to 103.5%. However, a certain pretreatment before measuring was necessary to increase the accuracy of determination of plasma manganese.

京都大学医学部外科学教室第2講座 関谷 司, 谷村 弘, 日笠頼則

Determination of Serum Tocopherols by High Performance Liquid Chromatography

HITOSHI KATO, HIROSHI TANIMURA, YORINORI HIKASA

The 2nd Department of Surgery, Faculty of Medicine, Kyoto University (Director: Prof. Dr. YORINORI HIKASA), Sakyo-ku, Kyoto, Japan.

Arch Jpn Chir 50: 740~746, 1981.

A simple and rapid method for measuring all the analogues of Vitamin E, α -, β -, γ - and δ -tocopherols in human serum using high performance liquid chromatography was developed. The average level of α -, β -, γ -, δ - and total tocopherol in sera of normal Japanese were 9.1 ± 1.7 mg/L, 0.1 ± 0.1 mg/L, 0.8 ± 0.4 mg/L, 0.0 mg/L and 10.2 ± 0.2 mg/L respectively. Intravenous fat emulsions contained 20-30 mg/500 ml of Vitamin E. Patients with pancreatic diseases and biliary atresia had lower α -tocopherol. And patients who underwent abdominal operations show 20% decrease of serum α -tocopherol in the early post-operative days.

京都大学医学部外科学教室第2講座 加藤仁司, 谷村 弘, 日笠頼則

Relationship between Autonomic Innervation and Hemodynamics of the Gastric Tube for Esophageal Reconstruction, Especially the Effect of Thoracic Sympathectomy on the Microcirculatory Disturbance in the Gastric Tube

TOSHIAKI MII

The Second Surgical Division, Yamaguchi University School of Medicine (Director: Prof. Dr. KOICHI ISHIGAMI)

Arch Jpn Chir 50: 747~768, 1981.

This experimental study was performed to clarify the causes of blood circulatory disturbance of the Kirschner-Nakayama type of gastric tube and the effect of thoracic sympathectomy as a countermeasure. Consequently, it was revealed that vagotomy is the most significant cause of this hemodynamic changes in the microcirculatory system of the gastric tube and strongly suggested that the opening of arteriovenous anastomosis was induced by vagotomy. The right thoracic sympathectomy (Th5-10) had remarkable effect on this impaired blood circulation, but left thoracic sympathectomy (Th5-10) had no influence on the blood circulation of the gastric tube.

山口大学医学部外科学教室第2講座 三井俊明

Studies on the Sensitivities of Esophageal Cancer to Anticancer Agents and the Supplementary Chemotherapy Combined with Surgical Treatment

YASUSHI MASAKI

The Second Surgical Division, Yamaguchi University School of Medicine (Director: Prof. Dr. KOICHI ISHIGAMI), Ube, Yamaguchi, Japan.

Arch Jpn Chir 50: 769~788, 1981.

For the purpose of improving the results of surgical treatment for esophageal cancer, the sensitivities of esophageal cancer to anticancer agents and various types of drug administration were investigated. The sensitivities of esophageal cancer to Bleomycin or Peplomycin were investigated by INAS method, and drug levels in various body fluids and organs were determined by the Band Culture method. The divided administration of small doses of Bleomycin surpassed one shot administration in a large dose judging from the drug distribution in the lesions and lungs, and the preventing effects on the development of experimental BNUR esophageal cancer.

山口大学医学部外科学教室第2講座 正木康史

In Vitro Aging of Pyridinoline Crosslinks in Bone and Tendon Collagens

KATSUJI SHIMIZU, TAKAO YAMAMURO, KEIICHI HIGUCHI*, and TOSHIO TAKEDA*

Department of Orthopaedic Surgery, Faculty of Medicine and Department of Pathology*, Chest Disease Research Institute, Kyoto University, Sakyo-ku, Kyoto, Japan.

Arch Jpn Chir 50: 789~795, 1981.

During incubation of rabbit and bovine bone insoluble collagen with physiological buffer at 37°C, the content of pyridinoline, non-reducible crosslink of collagen, increased significantly. The increase of pyridinoline content did not occur when bovine bone collagen was incubated at 4°C. Bovine tendon collagen, on the other hand, showed no increase of pyridinoline content during incubation.

京都大学医学部整形外科教室 清水克時, 山室隆夫
京都大学結核胸部疾患研究所病理部門 樋口京一, 竹田俊男

Immunosuppressive Activity of the Serum in Patients with Brain Tumors and Various Neurological Disorders—Anti-Sheep Red Blood Cell Plaque-Forming Cell Response in Mouse Spleens

KAZUO IWAKI

Department of Neurosurgery, Kyoto University Medical School (Director: Prof. Dr. HAJIME HANDA), Sakyo-ku, Kyoto, Japan.

Arch Jpn Chir 50: 796~808, 1981.

The immunosuppressive activity of the serum in patients with brain tumors and various neurological disorders was studied by means of anti-sheep red blood cell plaque-forming cell response in C₃H/He mouse spleens. Immunosuppression was more frequently observed in patients with brain tumors and various neurological disorders than in healthy adults.

The experimental data suggest that there exist both immunosuppressive and immuno-enhancing factors in the healthy serum in competitive fashion, and that the immunoenhancing factor is selectively reduced in cases with brain tumors, resulting in immunosuppression.

京都大学医学部脳神経外科学教室 岩城和男

Lymphocytes Reactivities Against Rat Neurogenic Tumor: Natural Killer and Suppressive Activities

YASUHIKO TOKURIKI

Department of neurosurgery, Kyoto University Medical School (Director: Prof. Dr. HAJIME HANDA) Sakyo-ku, Kyoto, Japan.

Arch Jpn Chir 50: 809~825, 1981.

Suppressive activity riched in the spleen cells was activated earlier than killer activity via memory cells and suppressed not only killer activity but also natural killer activity which was thought to be identical with prethymic cells after subcutaneous inoculation. On advancing of tumor development, memory cells were neutralized. When tumor antigen was strong, suppressive activity was hard to be activated and killer activity was strongly activated. When inoculated in the brain, suppressive activity was not activated at all and killer activity was strongly activated, and antigenicity caused no differences in cyto to xicity.

京都大学医学部脳神経外科学教室 徳力康彦

Clinical Studies on Cervical Osteochondrosis—Reassessment of Our Classificationonn for Myelopathy—

AKIRA MATSUOKA

Department of Orthopaedic Surgery, Yamaguchi University School of Medicine (Director: Prof. Dr. SUSUMU HATTORI), Ube, Yamaguchi, Japan.

Arch Jpn Chir 50: 826~859, 1981.

The cases with type II and type III comprise wide variety of degree of myelopathy.

The best standard for the subdivision is the motor function of the lower limb, which is divided into two groups according to point system of standards for judgement of CSM created by Jpn. Orthop. Ass.

The area of spinal cord lesion is inferred by the neurological findings in every type, and the pattern and the velocity of the advancement are discussed.

The prognosis is good in the mild group, in which the velocity of the advancement is rapid.

山口大学医学部整形外科教室 松岡 彰

A New Technique for Correction of Total Anomalous Pulmonary Venous Connection to the Right Atrium Using a Flap of the Right Atrial Wall

RYUSUKE MURAOKA, MICHIO YOKOTA, MINORU AOSHIMA, INSHIN KYOKU, SHINICHI NOMOTO, AKIRA KOBAYASHI, HIROYUKI NAKANO, KEN UEDA, and AKIHIRO SAITO

Arch Jpn Chir 50: 860~866, 1981.

A new operative procedure for repair of total anomalous pulmonary venous connection (TAPVC) to the right atrium was developed. A flap of the right atrial wall was used for redirect the pulmonary venous flow to the left atrium to prevent late pulmonary venous obstruction. A 15-month-old boy with TAPVC to the body of the right atrium was successfully operated on using this procedure and an atriotomy also was closed with atrial wall itself. Postoperative angiocardiology revealed satisfactory morphologic and hemodynamic results. The atrial flap can be expected to grow without developing pulmonary venous obstruction.

静岡県立こども病院心臓血管外科, 循環器科 村岡隆介, 横田通夫, 青嶋 実, 曲 人伸, 野本慎一, 小林 彰, 中野博行, 上田 憲, 斎藤彰博

Correction of the Nasal Deformities Associated with the Unilateral Cleft Lip

TAKU NARA and MASATOMO KIKUCHI

Department of Plastic and Reconstructive Surgery Iwate Medical University Hospital.

Arch Jpn Chir 50: 867~875, 1981.

The nasal deformities which accompany the unilateral cleft lip are corrected during the primary or secondary operation. During the primary correction we have done negative correction by McComb's procedure. As this reason, we choose the secondary nasal correction before the primary correction from the point of view of the development in the nasal components. To correct the fallen alar dome the upper flap of the incision is then turned up and a nylon suture is attached to the dermis of the inner rim of the alar cartilage and passed subcutaneously over the upper lateral cartilage towards the radix nasi where it is anchored with a mattress suture.

Heterotopic Bone Formation in the Scar of Abdominal Surgery

YOH KASAHARA, YUKIKAZU YAMADA, SHIGERU TANAKA, NARUMI SONOBE, HIROYA UMEMURA and TAKESHI KUYAMA

The Second Department of Surgery, Kinki University School of Medicine (Director: Prof. Dr. TAKESHI KUYAMA), Sayama, Minami kawachi, Osaka, Japan.

YOSHIO IMANISHI

The Second Department of Anatomy, Tokai University School of Medicine (Director: Prof. Dr. KANJI KIVOKI), Isehara, Kanagawa, Japan.

Arch Jpn Chir 50: 876~884, 1981.

While bone formation in various organs is a well-known fact, heterotopic ossification in laparotomy scars has been rare. A 28-year-old male was operated three times in a short period for abdominal trauma. Laparotomy was made through vertical mid-line incision. Six months later, he was incidentally found the bone in abdominal scar by plain film and abdominal CT. The bone was resected. In the review of 71 cases in the Japanese literature including our three cases, the male-to-female ratio was 10 : 1, males in the fifth to seventh decades were prevalent, 80 percent of the patients developed bone in the upper mid-line incision.

近畿大学医学部第2外科学教室 笠原 洋, 山田幸和, 田中 茂, 園部鳴海, 久山 健
東海大学医学部第2解剖学教室 今西嘉男

An Isolated Traumatic Hernia of Right Diaphragm Presenting a Mashroom-shaped Lesion

TAKESHI IDA, KINYA YAMADA, MASAHISA NAKAGAWA, TAISUKE MORIMOTO, YOSHIFUMI OKAMOTO, and AKIRA NAKASE

The 1st Department of Surgery, Shimane Medical University, Izumo Shimane, Japan.

Arch Jpn Chir 50: 885~890, 1981.

A case of a traumatic right diaphragmatic hernia of which chest X-ray showed a strange shadow, was presented. A mashroom-shaped shadow in the midregion of the right diaphragm was pointed out by chance after an episode of gallbladder stones, and various examinations made us diagnose preoperatively as an accessory lobe of the right hepatic lobe. But the definite diagnosis was a rare traumatic right diaphragmatic hernia which had been asymptomatic for about eight years.

The Coexistence of Benign Papillary Adenoma and Adenocarcinoma of the Ampulla of Vater

KAZUHIKO TSUBOI, YOSHIRO NAKAJIMA, SHUNJI YAMAMOTO, MICHIKO YAMAMOTO, MASAO YOSHII and NORIKAZU NAGATA

Department of Surgery, Shiga Health Insurance Hospital.

Department of Internal Medicine, Shiga Health Insurance Hospital.

Department of Radiology, Faculty of Medicine, Kyoto University.

2nd Department of Pathology, Faculty of Medicine, Kyoto University.

Arch Jpn Chir 50: 891~898, 1981.

A 50-year-old man was admitted to our hospital because of epigastralgia.

Routine examinations revealed acute pancreatitis and cholestasis.

The conservative therapy was effective for acute pancreatitis, but cholestasis persisted.

When ERCP was performed, a polyp was found involving the ampulla of Vater, and endoscopic biopsy revealed benign adenoma.

Pancreaticoduodenectomy was performed and postoperative microscopic examination revealed the coexistence of benign papillary adenoma and adenocarcinoma.

The postoperative course was uneventful.

The possibility of malignant change of adenoma of the ampulla of Vater was discussed.

健康保険滋賀病院外科 壺井和彦, 中島芳郎, 山本俊二

健康保険滋賀病院内科 山本道子

京都大学医学部放射線科 吉井正雄

京都大学医学部第2病理学教室 長田憲和

A Case of an Intrahepatic Fish Bone Penetration—Possibility of the Preoperative Diagnosis by CT scan—

KAZUHIKO TSUBOI, YOSHIRO NAKAJIMA, SHUNJI YAMAMOTO, MASATOSHI NAGAO, KAZUMASA NISHIMURA and MASAO YOSHII

Department of Surgery, Shiga Health Insurance Hospital.

Department of Internal Medicine, Shiga Health Insurance Hospital.

Department of Radiology, Shiga Medical College

Department of Radiology, Faculty of Medicine, Kyoto University.

Arch Jpn Chir 50: 899~903, 1981.

A 56-year-old man was admitted to our hospital because of epigastric discomfort, appetite loss and body weight loss.

A gallstone, signs of chronic inflammation and CEA-Z: 12.5 ng/ml were found.

Abdominal CT scan revealed an intrahepatic low density nodule and an intra-and-extrahepatic high-dense, needle-like foreign body.

By laparotomy a fish bone penetrating into the left lateral segment of the liver from the anterior wall of the prepyloric region of the stomach was found.

Cholecystectomy was performed. The penetrating fish bone was withdrawn from the liver easily. The postoperative course was smooth.

The possibility of the definitive preoperative diagnosis of the intestinal fish bone penetration by abdominal CT scan was suggested.

健康保険滋賀病院外科 壺井和彦, 中島芳郎, 山本俊二

健康保険滋賀病院内科 長尾昌寿

滋賀医科大学放射線科 西村一雅

京都大学医学部放射線科 吉井正雄

Hemolytic Anemia after Open Heart Surgery of Endocardial Cushion Defect with Polysplenia Syndrome

TOSHIHIKO SAGA, JUNZO IEMURA, YUKIHIRO KUSUMOTO, NOBUO WAKAKI, HIROSHI OKA, SHOZO NORITAKE, TAKASUMI NISHIOKA, HIDETAKA OKU, JUN KAWAI, AKIO SUNAGAWA, YOSHIHIDE NAKAMURA, TORU SHINOHARA, TATSUO YOKOYAMA and HITOSHI SHIROTAMI

The Department of Cardiovascular Surgery, Kinki University School of Medicine.

Arch Jpn Chir 50: 904~910, 1981.

A two-year-old female who had severe hemolytic anemia after open heart surgery of endocardial cushion defect (ECD) was presented.

She had undergone incomplete repair of ECD (at the first time) in the other hospital. The mitral annuloplasty, the repair of the mitral cleft, and closure of oblique foramen defect were carried out at the second operation. The etiology of the hemolysis was considered due to a jet stream of regurgitant blood through remnant cleft of the mitral valve against a rough surface of the autopericardial patch which was used to close the defect at the second operation. To prevent the hemolysis, a smooth surface prosthesis such as Gore-Tex sheet or fresh autopericardial patch should be used to close the atrial septal defect, because complete repair of the mitral regurgitation is occasionally difficult in complete atrioventricular canal or in the patients with mitral cleft.

近畿大学医学部心臓外科学教室 佐賀俊彦, 家村順三, 楠木幸弘, 若木伸夫, 梶 弘志, 則武正三, 西岡孝純, 奥 秀喬, 河井 淳, 砂川晶生, 中村好秀, 篠原 徹, 横山達郎, 城谷 均

A Case of Suspected Spontaneous Rupture of Splenic Epidermoid Cyst

HIDEO KIM, MASAHARU KATSUMI, KATSUYOSHI TABUSE, HIROTOSHI KOHNO and HIROYUKI NOGUCHI

Department of Gastroenterological Surgery, Wakayama Medical College (Director: Prof. Dr. MASAHARU KATSUMI), Wakayama, Japan.

Arch Jpn Chir 50: 911~917, 1981.

Epidermoid cysts of the spleen are relatively rare and most of them are incidentally found by the presence of a mass in the left upper quadrant.

In this paper, a case of suspected spontaneous rupture of splenic epidermoid cyst is reported. The patient was a 17-year-old girl and hospitalized on Feb. 18, 1980 with sudden onset of epigastralgia. Her clinical course and operative and pathological findings suggested that spontaneous rupture of splenic epidermoid cyst was strongly suspected.

和歌山県立医科大学消化器外科学教室 金 秀男, 勝見正治, 田伏克博, 河野裕利, 野口博志