



TITLE:

Hepatic Arterioportal Fistula Following Cholecystectomy

AUTHOR(S):

SUDO, TAKAAKI; ISHIYAMA, KENNJI; SHIRAHA, SEI;
KAWAMURA, MASAO; TSUBAKIMOTO, RYUJI; TAKEMOTO,
MASAHIKO; SHONO, KIICHI; ... KASAHARA, YOH; UMEMURA,
HIROYA; KUYAMA, TAKESHI

CITATION:

SUDO, TAKAAKI ...[et al]. Hepatic Arterioportal Fistula Following Cholecystectomy. 日本外科宝函 1983, 52(3): 391-398

ISSUE DATE:

1983-05-01

URL:

<http://hdl.handle.net/2433/208854>

RIGHT:

Hepatic Arterioportal Fistula Following Cholecystectomy

TAKAAKI SUDO, KENJI ISHIYAMA, SEI SHIRAHA, MASAO KAWAMURA,
RYUJI TSUBAKIMOTO, MASAHICO TAKEMOTO, KIICHI SHONO,
RYUJI SHOBU, YOH KASAHARA, HIROYA UMEMURA
and TAKESHI KUYAMA

Second Department of Surgery, Kinki University School of Medicine

(Director: Prof. Dr. TAKESHI KUYAMA)

Received for Publication, Jan. 20, 1983.

Sacks³²⁾, in 1892, was the first to report an intrahepatic arterioportal fistula, which had been found at autopsy in a patient who died of hemorrhage from esophageal varices. Intrahepatic arterioportal fistula has been said to result from congenital arteriovenous malformation⁴¹⁾, ruptured hepatic aneurysm²⁷⁾, trauma^{26, 21)}, iatrogenic causes³³⁾, liver cirrhosis^{6, 16)}, or liver tumor⁴⁰⁾. There have not been very many papers concerning post-traumatic and iatrogenic intrahepatic arterioportal fistulas. Diagnosis, usually based on abdominal pain, portal hypertension, and auscultation of abdominal bruits, is confirmed by angiography. Hepatic artery ligation, hepatic resection and suture ligation have become the standard forms of management. This paper presents our recent experience with an intrahepatic arterioportal fistula in a patient who had undergone a cholecystectomy in another hospital but was admitted to our hospital as an emergency case because of subcapsular tearing of the liver. Selective angiography revealed an intrahepatic arterioportal fistula. The patient was successively treated with catheter embolization and ligation of the right hepatic artery.

Case Report

A 37-year-old man was admitted to the Kinki University Hospital emergency room on June 11, 1981, with operative wounds in the upper midline with an abdominal drainage tube. He had been undergone cholecystectomy in the other hospital on June 9, 1981. Blood pressure was 110/60 mmHg, pulse 108 beats/min and respirations 20/min. The abdomen was rigid with muscle guarding in the right upper quadrant. Physical examination revealed no bruit over the epigastrium. Laboratory data revealed the following: hematocrit 34%, red blood cell count 394×10^4 , hemoglobin 12.3 g/dl, white blood cell count 16,100, SGOT 606 units, SGPT 754 units, AL-Pho 70 units and total protein 6.3 g/dl.

A selective celiac arteriogram was carried out via the right transfemoral route, revealing the presence of a fistula between the hepatic artery and the portal vein, stretching to the right hepatic artery suggesting a hematoma in the right hepatic lobe (Fig. 1). A selective superior mesenteric

Key words: Hepatic arterioportal fistula, Cholecystectomy, Embolization.

索引語: 肝動脈門脈瘻, 胆嚢摘除術, 肝動脈塞栓術.

Present address: Second Department of Surgery, Kinki University School of Medicine, Sayama-cho, Osaka, 589, Japan.

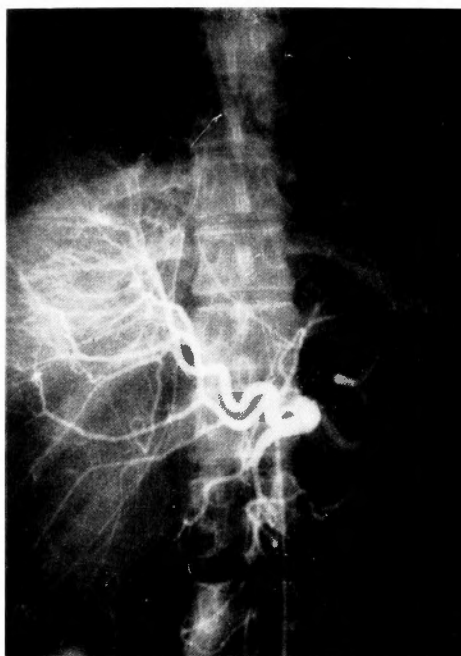

Fig. 1. Angiographic findings before embolization

arteriogram was then carried out, which was normal; so, a selective right hepatic embolization was carried out using gelfoam (Fig. 2). Post-embolization, bleeding from the abdominal drainage tube was stopped, and the patient was generally well for a week. On June 18, 1981, hematemesis and melena developed suddenly, and emergency surgery was carried out. Upon laparotomy, a hematoma in the right hepatic lobe was revealed but bleeding was no longer present. The duodenal bulb was opened by sharp dissection, revealing bleeding and oozing from the posterior wall of the bulb. Purse string sutures were taken, and bleeding was stopped; the anterior wall of the duodenal bulb was closed with interrupted sutures. The right hepatic artery was tied with 0-0 silk. The patient's postoperative course was uncomplicated.

Selective angiographic findings three months after right hepatic artery ligation demonstrated as follow (Fig. 3).

Three months after ligation of the hepatic artery, arterial branches extended from the pancreaticoduodenal and left hepatic arteries to the right hepatic lobe. This indicated that the right hepatic lobe was being supplied with blood from the portal vein as well as from the arteries three months after right hepatic artery ligation.

Changes in serum GOT, GPT, AL-Phos, and LDH after embolization and right hepatic artery ligation (Fig. 4): GOT, 606 U/L on admission, was abruptly elevated to 2,300 U/L within one day of embolization, and one week later was reduced to 220 U/L. It was, however, re-elevated to 950 U/L due to right hepatic artery ligation, returning to 43 U/L three months after the operation. GPT which was 754 U/L admission, markedly increased to 3,300 U/L within one day of embolization, was reduced to 220 U/L one week later. It again rose to 1,000 I/L after



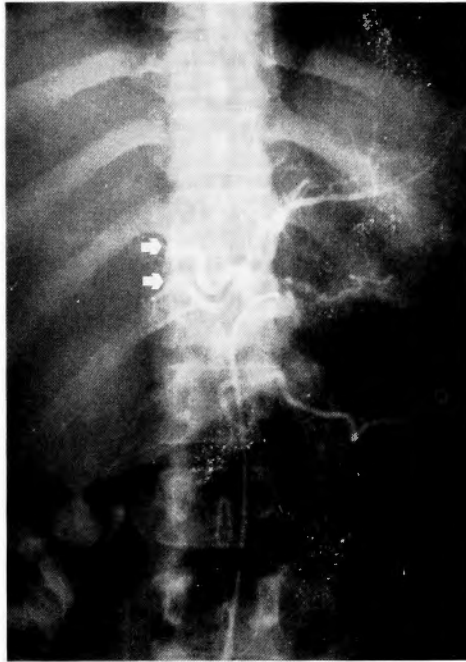

Fig. 2. Angiographic findings after embolization

right hepatic artery ligation, and returned to 32 U/L three months after the operation. AL-Phos, 70 U/L on admission, was elevated to 129 U/L on the first day after embolization, and kept in-

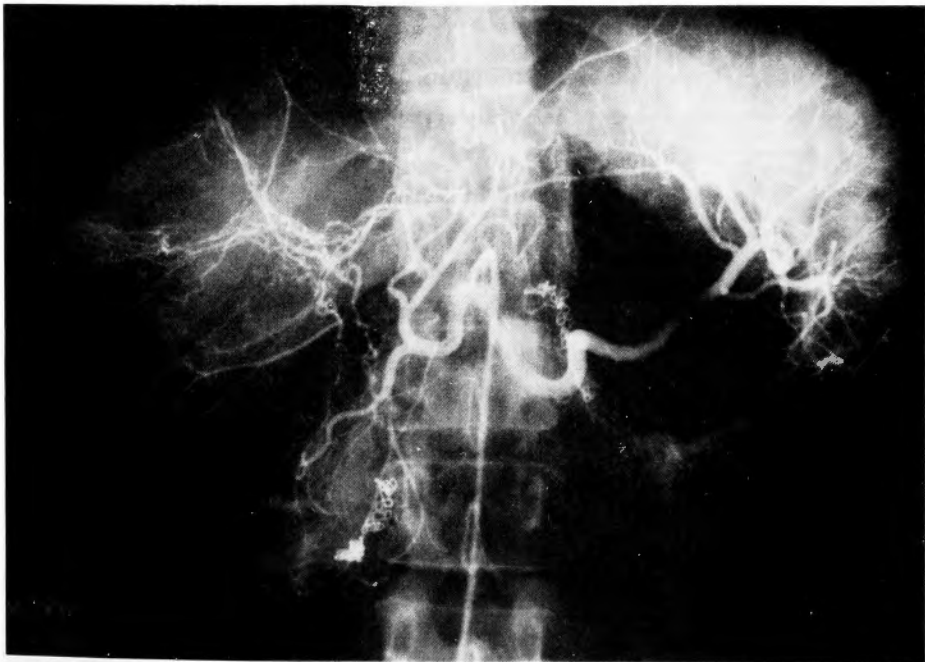

Fig. 3. Angiographic findings following embolization and ligation of right hepatic artery after three months

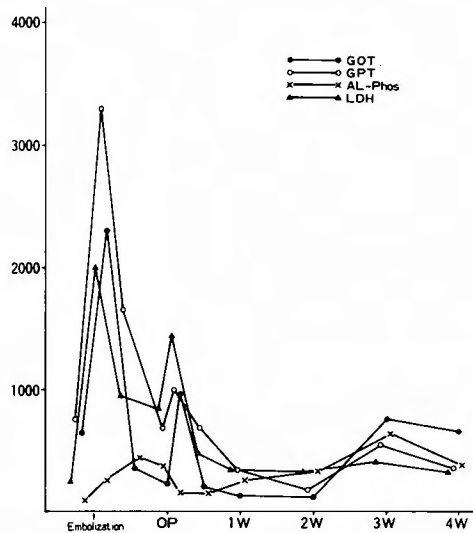

Fig. 4. Changes in serum GOT, GPT, AL-Phos and LDH after embolization and ligation of right hepatic artery

ligation, and further to 664 U/L in the third week. It eventually returned to 95 U/L in three months. LDH, 218 U/L on admission, increased to 2,000 U/L on the first day after embolization, 850 U/L on the third day, 1,450 U/L after hepatic artery ligation and 210 U/L three months later.

Discussion

There are a wide variety of causes of intrahepatic arterioportal fistula, e.g., congenital arteriovenous malformation⁴¹⁾, ruptured hepatic aneurysm²⁷⁾, trauma^{26,21)}, iatrogenic arterioportal fistula³³⁾, cirrhosis^{6,16)}, and tumor⁴⁰⁾.

However, available case reports on post-traumatic as well as iatrogenic intrahepatic arterioportal fistulae were few in number, in totality only 35 in the entire world: 6 in Japan and 29 in Europe and America (Table 1). 27 were males, 7 were females and one was unknown. Males far exceeded females in number. The type of trauma was as follows: liver biopsy, 9 cases; traffic accident, 8; and other trauma, 9; (gunshot wound, 7 and cholecystectomy⁴¹⁾. It should be emphasized that there were not a few cases due to liver biopsy. Selective angiography after liver biopsy might reveal a considerable number of concealed intrahepatic arterioportal fistulae.

Common clinical symptoms were right upper abdominal pain as well as gastrointestinal bleeding, portal hypertension and auscultation of abdominal bruit, which was obtained in 14 of the 35 cases.

They underwent hepatic lobectomy²⁾, hepatic artery ligation¹³⁾, or closing of the arteriovenous fistula⁴⁾. When hepatic arterioportal fistula was seen in the left hepatic lobe, left hepatic lobectomy was performed. In the case of hepatic arterioportal fistula in the right hepatic lobe, however, right hepatic artery ligation was carried out because right hepatic lobectomy was

Table 1. Review of post-traumatic arterio-portal fistulae in the world literature.

Reviewed in Japanese Literatures

No	Authors	Date	Age	Sex	Cause	Signs and Symptoms	Operation
1	Okuda	30, 1973	35	M	Liver biopsy	Asymptomatic	None
2	Harada	20, 1975	41	M	Stab wound	Gastrointestinal bleeding Bruit	Ligation of right hepatic artery
3	Imoto	21, 1977	38	M	Liver biopsy	Asymptomatic	None
4	Kawashima	23, 1977	16	M	Automobile accident	Upper abdominal pain	Repair of liver
5	Watanabe	41, 1979	45	M	Trauma	Right upper abdominal pain Bruit	Ligation of right hepatic artery
6	Mizuno	27, 1981	27	M	Automobile accident	Upper abdominal pain	Drainage

Reviewed in European and American Literatures

1	Grant	19, 1958	19	M	Trauma	Murmur in the epigastrium	Closing of arteriovenous fistula
2	Browning	7, 1959	33	M	Trauma	Abdominal pain vomiting	Packing
3	Cohen	8, 1960	32	M	Gun shot wound	Gastrointestinal bleeding Epigastric murmur	Closing of arteriovenous fistula
4	Markgraf	24, 1960	42	M	Gun shot wound	Gastrointestinal bleeding Bruit	Laparotomy
5	Shumacker	36, 1961	41	F	Cholecystectomy	Abdominal pain	Left hepatic lobectomy
6	Creech	11, 1965	44	M	Trauma	Bruit	Closing of arteriovenous fistula
7	Stone	38, 1965	22	M	Gun shot wound	Gastrointestinal bleeding	Closing of arteriovenous fistula
8	Preger	31, 1967	42	F	Liver biopsy	Gastrointestinal bleeding Bruit	Laparotomy
9	Berner	6, 1967	21	M	Trauma	Gastrointestinal bleeding Bruit	Drainage
10	Ryan	32, 1968	61	M	Gun shot wound	Bruit	Porta-caval Shunt
11	Debray	12, 1968	56	F	Liver biopsy	Bruit	Ligation of hepatic artery
12	Kaude	22, 1969	8	F	Automobile accident	Shock	Ligation of hepatic artery
13	Donavan	13, 1969	43	F	Gun shot wound	Gastrointestinal bleeding	Ligation of hepatic artery
14	Baillet	4, 1969	unknown		Liver biopsy	Portal hypertension	None
15	Almen	3, 1969	40	M	Liver biopsy	Portal hypertension	None
16	Cleveland	10, 1970	24	M	Trauma	Abdominal pain Bruit	Left hepatic lobectomy
17	Fulton	17, 1970	30	M	Gun shot wound	Bruit	Ligation of hepatic artery
18	Foley	14, 1971	16	F	Automobile accident	Lack of appetite	Drainage
19	Foley	14, 1971	52	M	Trauma	Right upper abdominal Pain	Debridment
20	Foley	14, 1971	62	M	Liver biopsy	Bruit	None
21	Foley	14, 1971	65	M	Liver biopsy	Anemia	None
22	Malette	26, 1971	55	M	Traffic accident	Gastrointestinal bleeding pain	Right hepatic lobectomy
23	Aakhus	1, 1971	27	M	Traffic accident	Right hypochondralgia	Suture of right lobe
24	Aakhus	1, 1971	73	M	Traffic accident	Edema	None
25	Aakhus	1, 1971	16	M	Traffic accident	Abdominal pain	None
26	Baer	5, 1973	52	M	Liver biopsy	Bruit	Porta-caval Shunt
27	Sorensen	37, 1978	62	F	Cholecystectomy	Gastrointestinal bleeding	Porta-caval Shunt
28	Scalafani	35, 1981	24	F	Trauma	Gastrointestinal bleeding	Embolization
29	Scalafani	35, 1981	30	M	Gun shot wound	Shock	Drainage

considered as constituting a major operative invasion. In the present case, celiac angiography and embolization with gelfoam were performed in order to complete the diagnostic picture and

to stop bleeding.

The first therapeutic application of embolization was carried out by Newton and Adams¹⁸⁾ in 1968, when they used the technique to treat spinal hemangioma. In 1972, Rosch³⁴⁾ and Frederick²⁰⁾ independently carried out embolization in 25 cases of upper gastrointestinal bleeding, and obtained favorable results in bleeding management in 92%.

In 1980, Vujic⁸⁾ applied angiographic embolization to the treatment of arteriportal fistula. Regarding the effects of embolization on liver function, Cho et al.³⁹⁾ based on an experiment using dogs, reported that AL-Phos was abruptly elevated within 24 hours and returned to almost normal in four to six weeks, while GPT, rapidly increasing after embolization, reached a peak on the 3rd day and returned to almost normal six weeks later. They also reported that histologic examination of the infarcted area of the livers revealed fibroblastic and vascular proliferation, hyaline fibrosis, cellular debris and coagulation necrosis. In our case, the patient required approximately three months for complete recovery because there were liver function disorders prior to surgery, and because ligation of the hepatic artery was performed one week after embolization. Selective angiography conducted three months after operation disclosed no findings of hepatic arteriportal fistula, while it showed the presence of a collateral pathway (Fig. 4). Kaude¹⁷⁾ and Donavan et al.³⁾ separately reported that hepatic angiography two months after operation gave evidence of collateral pathways and a small arteriportal fistula. Moreover, Aaron and co-workers¹⁴⁾ carried out ligation of the hepatic artery in 60 patients with hepatic trauma, concluding that the ligation induced an increase in oxygen pressure in the portal blood, and that the collateral pathway was restored on the 11th day after operation. All these results indicate that embolization and ligation of the hepatic artery are effective in the treatment of patients with hepatic trauma or intrahepatic arteriportal fistulae.

References

- 1) Aakhus T, Enge I: Angiography in rupture of the liver. *Acta Radiol* **11**: 353-363, 1971.
- 2) Aaron S, Fulton RL, et al: Selective ligation of the hepatic artery for trauma of the liver. *Surg Gynecol Obst* **141**: 187-189, 1975.
- 3) Almen T, Nylander G: Intrahepatic arteriovenous fistula from needle biopsy. *Fortschr Roent* **111**: 292-293, 1969.
- 4) Baillet J, Rozan R, et al: Intrahepatic arteriovenous fistula following needle biopsy of the liver. *Lille Med* **14**: 610-617, 1969.
- 5) Baer JW: Hepatic arteriportal fistula related to a liver biopsy. *Gastrointest Radiol* **2**: 297-299, 1977.
- 6) Berner CF, Cox EF, et al: Unusual arteriovenous fistula involving hepatic artery, portal vein and internal iliac vessels. *Am J Surg* **33**: 276-282, 1967.
- 7) Browning LD, Clauss RH, et al: Aneurysm of the hepatic artery. *Ann Surg* **150**: 320-326, 1959.
- 8) Cohen A, Debakay M: Successful repair of traumatic arteriovenous fistula between hepatic artery and inferior vena cava. *Surgery* **48**: 548-553, 1960.
- 9) Cho KJ, Stewart RR, et al: Effect of experimental hepatic artery embolization on hepatic function. *Am Roentgenol* **127**: 563-567, 1976.
- 10) Cleveland RJ, Jackson BM, et al: Traumatic intrahepatic artery-portal vein fistula with associated hemobilia. *Ann Surg* **171**: 451-454, 1979.
- 11) Creech O, Gantt J, et al: Traumatic arterio-venous fistula at unusual sites. *Ann Surg* **161**: 908-920, 1965.
- 12) Debray C: Hepatoportal arteriovenous fistula following needle biopsy of the liver. *Presse Med* **76**: 737-740, 1968.

- 13) Donavan AJ, Reynolds TB, et al: Systemic portal arteriovenous fistula. *Surgery* **66**: 474-482, 1969.
- 14) Foley WJ, Turcotte JG, et al: Intrahepatic arteriovenous fistula between the hepatic artery and vein. *Ann Surg* **174**: 849-855, 1971.
- 15) Foster JH, Sandblom P: Portal hypertension secondary to an hepato-portal arteriovenous fistula. *Ann Surg* **154**: 300-304, 1961.
- 16) Frederick SK, Rosch J, et al: Percutaneous angiographic embolization: A procedure of increasing usefulness. *Am J Surg* **142**: 5-13, 1981.
- 17) Fulton RL, Wolfel DA: Hepatic artery-portal vein arteriovenous fistula. *Arch Surg* **100**: 307-309, 1970.
- 18) Graham WP, Eiseman B, et al: Hepatic artery aneurysm with portal vein fistula in a patient with familial hereditary telangiectasia. *Ann Surg* **159**: 362-367, 1964.
- 19) Grant RN, Capt MC, et al: Coexisting traumatic arteriovenous fistula between the aorta and vena cava and the hepatic artery and portal vein complicated by a "Goldblatt" kidney. *Ann Surg* **148**: 286-293, 1958.
- 20) Harada N, Ito T, et al: Portal hypertension due to hepatic artert-portal vein arteriovenous fistula—A caes report. *Jpn J Surg* **5**: 145-152, 1975.
- 21) Imoto T, Matsumoto H, et al: Intrahepatic arterioportal fistula following liver biopsy—A case report. *Kanzou* **18**: 516, 1977.
- 22) Kaude J, Dudgeon DL, et al: The role of selective angiography in the diagnosis and treatment of hepatoportal arteriovenous fistula. *Radiology* **92**: 1271-1273, 1963.
- 23) Kawashima B, Fukatani K, et al: Hepatic arterio-portal fistula after traumatic liver rupture.—A case report. *Nippon Geka Gatsukaishi* **79**: 1546, 1978.
- 24) Markgtaf WH: Traumatic hemobilia associated with a hepatoportal biliary fistula, a case report. *Arch Surg* **100**: 154-156, 1970.
- 25) Mckinnon WM, Smith RII, et al: Ruptured hepatic artery aneurysm with hepatic artery to portal vein fistula. *Surgery* **89**: 626-630, 1981.
- 26) Melette, WG, Griffen WO, et al: Traumatic intrahepatic fistula of the hepatic artery and portal vein. *Am J Surg* **39**: 164-169, 1973.
- 27) Mizuno T, Watanobe Y, et al: A case of liver rupture with angiographic multiple findings. *Geka* **43**: 507-510.
- 28) Nagasue N, Inokuchi K, et al: Hepatoportal arteriovenous fistula in primary carcinoma of the liver. *Surg Gyne Obst* **145**: 504-508, 1977.
- 29) Newton TH, Adams JE: Angiographic demonstration and nonsurgical embolization of spinal cord angioma. *Radiology* **91**: 873-876, 1968.
- 30) Okuda K, Kotoda K, et al: Intrahepatic arterio-venous fistula resulting from needle biopsy: A case report. *Acta Hepat Gastro* **21**: 422-435, 1974.
- 31) Preger L: Hepatic arteriovenous fistula after percutaneous liver biopsy. *Am J Roent* **101**: 619-620, 1967.
- 32) Ryan KG, Lorber SH: Traumatic fistula between hepatic artery and portal vein. *N Eng J Med* **279**: 1215-1216, 1968.
- 33) Rösh J, Dotter T, et al: Selective arterial embolization. A new method for control of acute gastrointestinal bleeding. *Radiology* **102**: 303-306, 1972.
- 34) Sacks R: Zur Casuistik der Gefesserkrankungen. *Deutsche med Wochenshr* **18**: 443-445, 1892.
- 35) Scalafani SJA, Nayaramaswamy T, et al: Radiologic management of traumatic hepatic artery-portal vein arteriovenous fistula. *J Trauma* **21**: 576-580, 1981.
- 36) Schumacker HB, Waldhausen JA: Intrahepatic arteriovenous fistula of the hepatic artery and portal vein. *Surg Gyne Obst* **112**: 497-501, 1961.
- 37) Sörensen R, Holtz U, et al: Differential diagnosis of early opacification of the portal vein and its trivutaries during arteriography. *Cardiovasc. Radiol.* **1**: 179-185, 1978.
- 38) Stone HH, Jordaw WD, et al: Portal arteriovenous fistulas. *Am J Surg* **109**: 191-196, 1965.
- 39) Viamonte LO: Angiographic investigation in portal hypertension. *Surg Gyne Obst* **130**: 37-53, 1970.
- 40) Vugic I, Hubert CM, et al: Embolization for hepatoportal arteriovenous fistula. *Am Surg* **46**: 366-370, 1980.
- 41) Watanabe Y, Sadakata S, et al: Intrahepatic arteriovenous fistula.— A case of liver rupture with angiographic multiple findings. *Geka* **27**: 581, 1979.

和文抄録

胆嚢摘除後の肝内動脈門脈瘻の1例

近畿大学医学部第二外科学教室（主任：久山 健教授）

須藤 峻章，石山 堅司，白羽 誠，河村 正生，椿本 龍次
竹本 雅彦，正野 喜一，菖蒲 隆治，笠原 洋
梅村 博也，久山 健

肝内動脈門脈瘻の報告は、1892年 Sachs が食道静脈瘤の出血で死亡した症例の剖検例を報告したのが最初であり、本邦では、奥田が1973年肝生検後の肝内動脈門脈瘻の1例を報告したのが本邦第1例目である。

最近私達は、某病院にて胆嚢摘除術を受け、肝被膜下破裂を来し、本院に緊急入院し腹腔動脈撮影にて、肝内動脈門脈瘻を生じていたきわめて稀な症例を経験したので若干の文献的考察を加えて報告した。