
症 例

Duodenal Obstruction by Gallstone: Case Report of Bouveret's Syndrome

YASUO KASANO, HIROSHI TANIMURA, HIROKI YAMAUE, KAZUHISA UCHIYAMA,
MOTONORI HAYASHIDO AND TAKASHI HAMA

Second Department of Surgery Wakayama Medical School

Received for Publication, Oct. 2, 1997

Abstract

Bouveret's syndrome involves gastric outlet obstruction by gallstone. Herein we describe an unusual case of duodenal bulb obstruction by gallstone. An 80-year-old woman was hospitalized with a fifteen-day history of vomiting. Computed tomography (CT) showed pneumobilia and a round calcified mass in the second portion of the duodenum. Upper gastrointestinal tract series demonstrated the same sized oval radiolucency between the bulb and the second portion of the duodenum. Endoscopic examination revealed a round black mass in the second portion of the duodenum, totally occupying the lumen. Endoscopic removal and destruction of the gallstone was attempted using a dye-laser, but the stone was too hard to crush. Eventually surgical enterolithotomy was successfully performed without cholecystectomy or closure of the fistula.

Improved preoperative systemic management and prompt examination allowed earlier surgical intervention and reduced the morbidity. Surgical approach whether fistula closure should be performed remains controversial.

Introduction

Bouveret's syndrome is an uncommon cause of gastric outlet obstruction. Duodenal bulb obstruction was first reported by *Beaussir* in 1770 and *Bouveret* in 1896, and may occur in 1-3% of patients with cholecystoenteric fistulas¹⁾. Since then, more than 300 case reports have published in the literature to 1993²⁾. This syndrome is characterized by abdominal pain, vomiting, dehydration, and a prior history of symptomatic biliary tract disease. The diagnosis is easy using endoscopy³⁾ and CT⁴⁾. The most common therapy involves laparotomy, but non-invasive alternatives including endoscopic electrohydraulic lithotripsy (EHL), endoscopic mechanical lithotripsy (EML)⁵⁾ and extracorporeal shock wave lithotripsy (ESWL)⁶⁾ have been employed recently.

We present a case of Bouveret's syndrome successfully treated by surgical enterolithotomy and discuss the controversial issue whether fistula closure should be performed.

Present address: Second Department of Surgery Wakayama Medical School 27 Shichibancho Wakayama 640 Japan

索引用語: 十二指腸閉塞, 胆石イレウス, Bouveret 症候群

Key words: Duodenal obstruction, Gallstone ileus, Bouveret's syndrome

Case Report

An 80-year-old woman was admitted with a 15-day history of vomiting. She had no history of jaundice, discolored urine or feces. She had been diagnosed as having cholecystolithiasis in 1966, but she had remained asymptomatic, so she was untreated.

On admission, the patient was dehydrated due to the daily loss of more than 700 ml gastric juice through the nasogastric tube. She had no findings on physical examination except for right hypochondrial tenderness. Laboratory evaluation revealed mildly elevated transaminase levels (GOT 67 U/l; GPT 106 U/l), alkaline phosphatase 465 U/l (normal range 80–260 U/l) and gamma glutamyl transpeptidase 164 U/l (normal range 10–110 U/l).

Plain abdominal X-ray revealed a 4.5×6.0 cm oval calcification in the right hypochondrium and air in the biliary tree indicating pneumobilia. CT also showed pneumobilia and a 4.0×4.0 cm round calcified mass in the second portion of the duodenum (Fig. 1). Upper gastrointestinal series and endoscopic examination revealed a round black mass in the second portion of the duodenum, totally occupying the lumen.

First, endoscopic removal of this gallstone was attempted, but the stone was too large to be caught by lithotriptor. Second, an ileal tube was inserted beyond the gallstone and we tried to extract from the pylorus ring using the dilated balloon, but the stone was so large that it could not pass through the pylorus ring. Third, dye-laser was adapted for use through the endoscope to break the gallstone, but the stone was too hard to crush.

Finally laparotomy was performed 4 days after admission. The wall of gallbladder was calcified and very thick. It adhered to duodenal wall so tightly that it was impossible to investigate fistula and

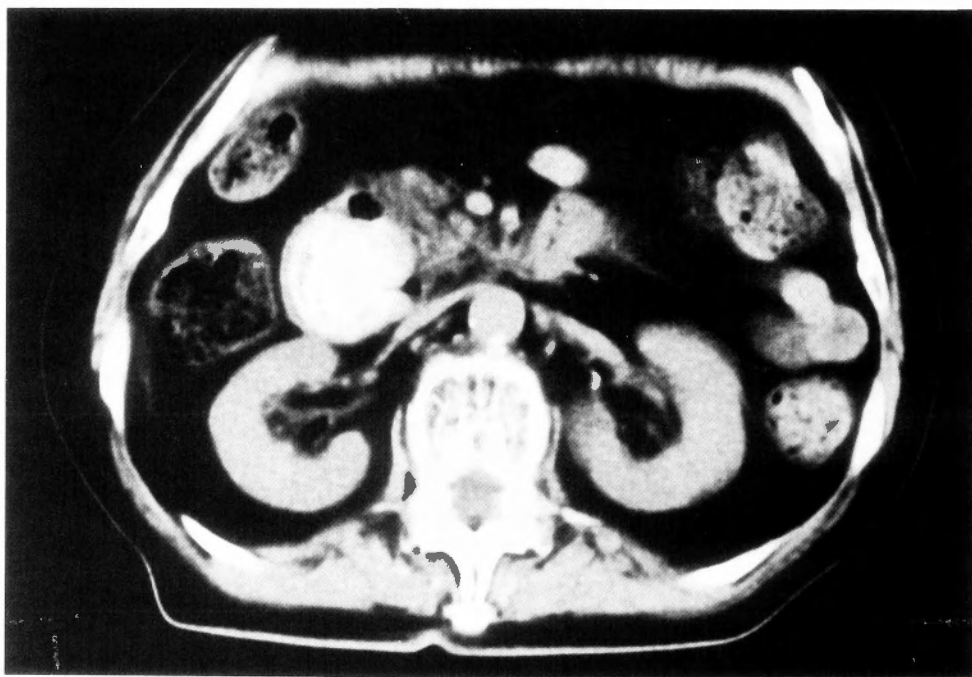

Fig. 1 Computed Tomography showed a 4.0×4.0 cm round calcified mass in the second portion of the duodenum.



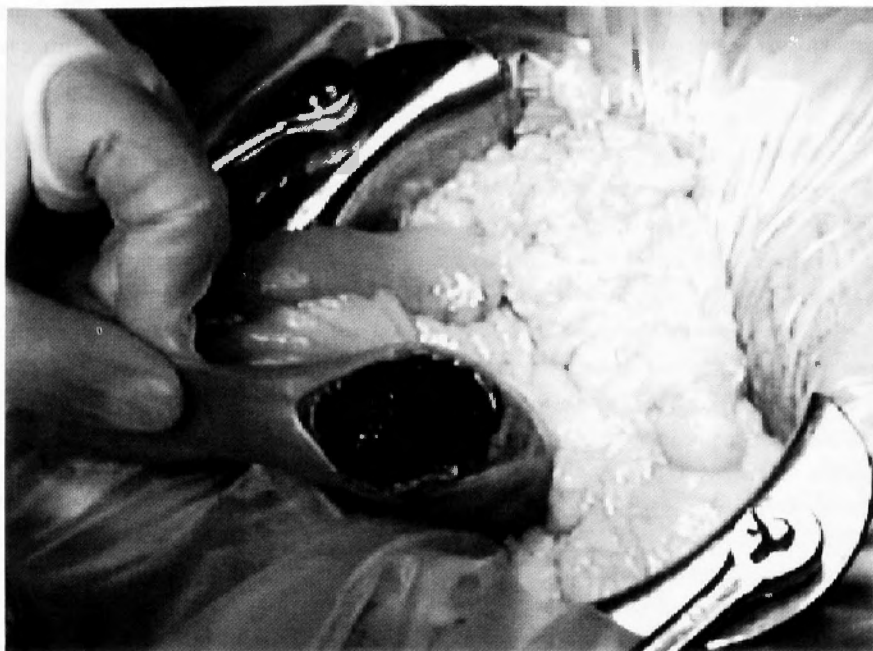

Fig. 2 Intraoperative findings. A 4.5×6.0 cm oval black gallstone was removed through a longitudinal enterotomy.

residual stones. A hard mass was palpable in the transverse portion of the duodenum, but could be moved forcibly through Treitz's ligament to the jejunum. A 4.5×6.0 cm oval black gallstone was removed through a longitudinal enterotomy that was subsequently closed along the transverse axis (Fig. 2). Cholecystectomy and closure of the fistula were not performed, because it seemed very difficult to do these procedure in a short time. The postoperative course was uneventful, and the patient was discharged on the 14th postoperative day. Eight months after surgery, she remains asymptomatic.

Discussion

It is generally accepted that gallstone ileus accounts for no more than 2% of all cases of intestinal obstruction, and sometimes causes life threatening complications with a mortality of 8–25%⁷⁾. It is quite uncommon for the gallstone to become impacted in the duodenum, showing clinical and radiological features of Bouveret's syndrome. The incidence of duodenal obstruction is usually 1–3% in patients with gallstone ileus¹⁾.

Clinical manifestations of patients with Bouveret's syndrome include nausea, vomiting, dehydration, and epigastric pain. This syndrome often accompanies a prior history of symptomatic biliary tract disease. Furthermore, patients with gallstone ileus are frequently complicated by cardiovascular disease (50% to 63%) or diabetes mellitus (16% to 50%)^{8,9)}.

The diagnosis of Bouveret's syndrome, which is usually easy, is made by abdominal plain X-ray¹⁰⁾, upper gastrointestinal series with water soluble contrast medium⁴⁾, endoscopic examination³⁾, and computed tomography⁴⁾. Abdominal plain X-ray demonstrates air in the biliary tree. Upper gastrointestinal series reveal filling defect in the duodenum and fistula. Endoscopic examination

often shows a round and rock-hard mass adherent to the duodenal wall, and computed tomography usually demonstrates pneumobilia and a calcified gallstone in the duodenum. In our case, we obtained all of these findings.

The most common therapy involves laparotomy, but recently other non-invasive treatments have been employed. In some cases, gallstone ileus was treated EEHL, EML⁵⁾ and ESWL⁶⁾. In our case, although we tried several noninvasive approaches, the stone was so large and hard that laparotomy was eventually required.

Decision regarding fistula closure remains controversial in cases of gallstone ileus. One stage procedure, enterolithotomy with fistula repair and cholecystectomy, has been recommended in a few reports^{11,12)}. In these reports, enterolithotomy alone will cause biliary disorder, upper gastrointestinal bleeding, recurrent gallstone ileus, symptomatic cholecystitis, and gallbladder cancer.

However, patients with gallstone ileus are often complicated by cardiovascular disease and diabetes mellitus. Poor preoperative conditions including dehydration and malnutrition occasionally do not permit definitive one stage operation. Furthermore, spontaneous closure of fistula has been reported in patients with patent cystic duct and no residual stones⁷⁾. Indeed the age of our patient was quite advanced, and preoperative dehydration was very severe, so we chose to perform enterolithotomy alone.

References

- 1) Printen KJ, Sofaire-Shirazi S: Duodenal obstruction caused by gallstones: report of six cases. *Ann Surg* 39: 688-672, 1923.
- 2) Heinrich D, Meier J, Wehrli H, et al: Upper gastrointestinal hemorrhage preceding development of Bouveret's syndrome. *Am J Gastroenterol* 88: 777-780, 1993.
- 3) Torgerson SA, Greening GK, Juniper K, et al: Gallstone obstruction of duodenal cap (Bouveret's syndrome) diagnosed by endoscopy. *Am J Gastroenterol* 72: 165-167, 1979.
- 4) Cooper SG, Sherman SB, Steinhardt JE, et al: Bouveret's syndrome: diagnostic considerations. *JAMA* 258: 226-228, 1987.
- 5) Moriai T, Hasegawa T, Fuzita M, et al: Successful removal of massive intragastric gallstones by endoscopic electrohydraulic lithotripsy and mechanical lithotripsy. *Am J Gastroenterol* 86: 627-629, 1991.
- 6) Sackmann M, Holl J, Haerlin M, et al: Gallstone ileus successfully treated by shock-wave lithotripsy. *Dig Dis Sci* 36: 1794-1795, 1991.
- 7) Kasahara Y, Umemura H, Shiraha S, et al: Gallstone ileus. Review of 112 patients in the Japanese literature. *Am J Surg* 140: 437-440, 1980.
- 8) Day EA, Marks C: Gallstone ileus. Review of the literature and presentation of thirty-four new cases. *Am J Surg* 129: 552-558, 1980.
- 9) Deckoff SL: Gallstone ileus: a report of 12 cases. *Ann Surg* 142: 52-65, 1955.
- 10) Rigler LG, Bormen CN, Noble JF et al: Gallstone obstruction: pathogenesis and roentgen manifestation. *JAMA* 77: 1753, 1941.
- 11) Cooperman AM, Dickson RE, ReMine WH: Changing concepts in the surgical treatment of gallstone ileus: a review of 15 cases with emphasis on diagnosis and treatment. *Ann Surg* 167: 377-383, 1968.
- 12) Rubin M, Asseo G, Shimonov M, et al: Management of gallstone ileus: a controversial issue. *Isr J Med Sci* 29: 680-682, 1993.

和文抄録

胆石による十二指腸閉鎖 (Bouveret's 症候群の 1 例)

和歌山県立医科大学 第 2 外科

笠野 泰生, 谷村 弘, 山上 裕機

内山 和久, 林堂 元紀, 濱 卓至

Bouveret's 症候群は胆石による胃内容排泄障害を主症状とする症候群である。われわれはここに胆石による十二指腸球部閉鎖をきたした症例を報告する。症例は80歳の女性で、15日間持続する嘔吐を主訴に入院した。CT では胆管内空気像と十二指腸下行脚内に球形の石灰化像を認めた。上部消化管透視では十二指腸球部と下行脚の間に同じ大きさの卵円形の陰影欠損を認めた。上部消化管内視鏡では十二指腸下行脚を完全に占める黒色の結石を認めた。

ダイレーザーを用いた内視鏡的破碎を試みたが結石が固すぎて破碎できなかったため、腸管切開により結石を除去した。胆嚢摘出術と瘻孔閉鎖は行わなかった。

術前の全身管理の進歩と迅速な術前検査により本症候群では、早期の外科的治療が可能となり、死亡率は低下した。瘻孔閉鎖を一期的に施行するかどうかは議論の残るところである。