

Cavernous Angioma of the Middle Cranial Fossa. Report of Two Cases and a Review

YOKO NAKASU, JYOJI HANDA, MASAYUKI MATSUDA and TSUNEMARO KOYAMA

Department of Neurosurgery, Shiga University of Medical Science
and Ohtsu Municipal Hospital

Received for Publication, June 25, 1985.

Intracranial extraparenchymal cavernous angiomas (cavernomas) are rare. A few such lesions involving the cerebellar tentorium^{7,16)} or the dura mater of the cerebral convexity¹¹⁾ have been reported. In most of the reported cases of intracranial extracerebral cavernomas, however, the lesion has been found in the middle cranial fossa, particularly involving the wall of the cavernous sinus. We recently experienced two such cases.

Report of Cases

Patient 1: A 53-year-old woman was admitted with 3 months' history of intermittent severe pain in her left cheek. She had experienced two episodes of ptosis of her left lid 13 years and again 11 years before admission. On both occasions ptosis resolved spontaneously in a month.

Physical examinations on admission were normal except for mild hypesthesia in her left cheek and decreased left corneal reflex. Results of the laboratory examinations including hormonal profile were within normal limits.

Plain radiograph of the skull showed erosion of the left anterior clinoid process and depression of the left sellar edge. Technetium brain scan revealed an intense accumulation of radioactivities in the left parasellar region (Fig. 1). Computed tomographic (CT) scan demonstrated a left parasellar isodense mass, which showed marked homogeneous enhancement following an administration of the contrast medium. The mass was cylindrical in shape, had its base on the left lateral surface of the body of the sphenoid bone, and pointed superolaterally (Fig. 2). Carotid angiography demonstrated superior displacement of the cavernous segment of the left internal carotid artery and elevation of the trunk of the left middle cerebral artery. A faint tumor stain was seen but no feeding artery was found. Cavernous sinography via the inferior petrosal sinuses showed obliteration of the left cavernous sinus.

The parasellar mass was reached intradurally via a frontotemporal craniotomy. The tumor arose from the left cavernous sinus and it was covered by the dura. The capsule (the dura) was incised, and the vascular tumor was subtotally removed. Bleeding from the tumor was rather severe but not pulsatile. Mild paresis of the left abducens nerve was noted postoperatively but

Key words: Cavernous angioma, Cavernoma, Cavernous sinus, Computed tomography (CT), Middle cranial fossa.

索引語: 海綿状血管腫, 海綿静脈洞, コンピューター断層撮影, 中頭蓋窩

Present address: Department of Neurosurgery, Shiga University of Medical Science, Seta, Ohtsu, 520-21 Shiga-ken, Japan.



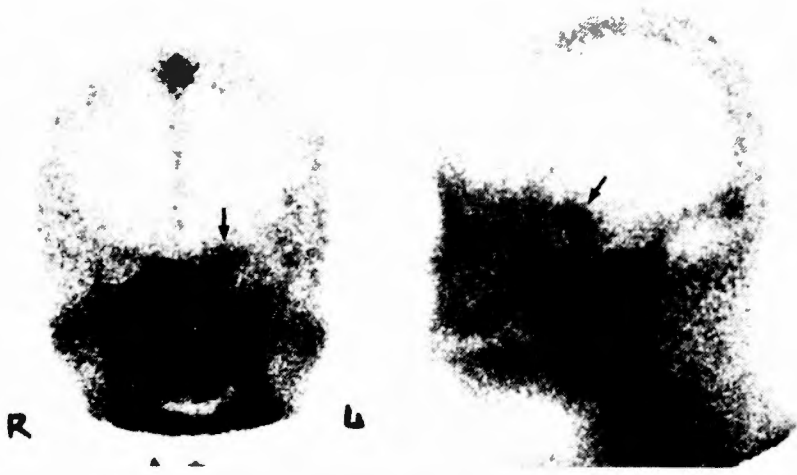

Fig. 1. *Patient 1.* Technetium brain scan showing an intense radionuclide uptake in the left parasellar region (arrow).

it cleared in a few months. Pathological diagnosis was a typical cavernous angioma.

Patient 2: Two years prior to admission, this 43-year-old woman noticed paresthesia in her right cheek. One year later she began to complain of double vision.

Neurologic examination on admission found paresis of the right oculomotor and abducens nerves. Sensory and motor functions of the trigeminal nerve were objectively normal. The

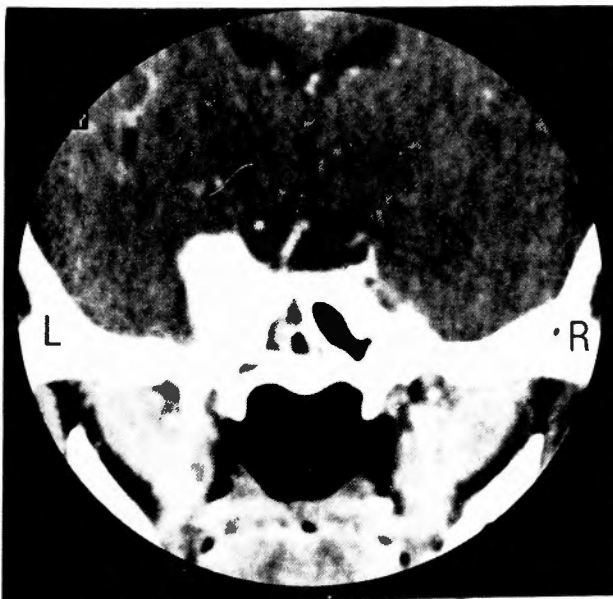

Fig. 2. *Patient 1.* Direct coronal computed tomogram after contrast medium injection, showing markedly enhanced left parasellar mass.

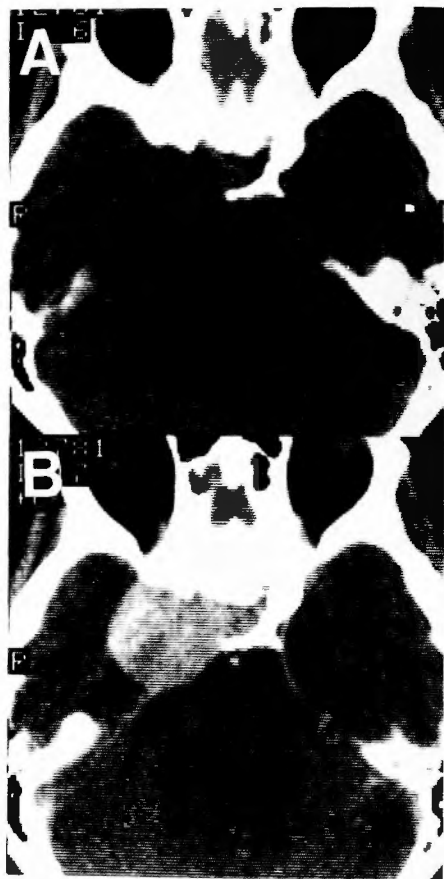

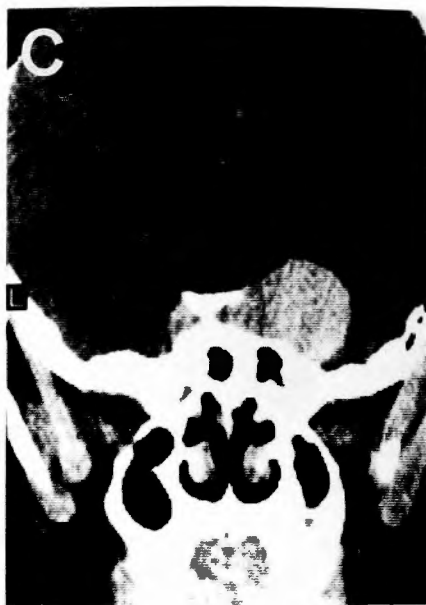

Fig. 3. Patient 2. (A) Plain and (B) enhanced axial computed tomograms, showing an enhancing parasellar mass. The anterior and posterior clinoid processes and the body of the sphenoid bone on the right are eroded. (C) Contrastenhanced direct coronal computed tomogram showing a round enhancing tumor and bony erosion. (D) Bone window image of axial computed tomogram, showing an erosion of the sphenoid bone.

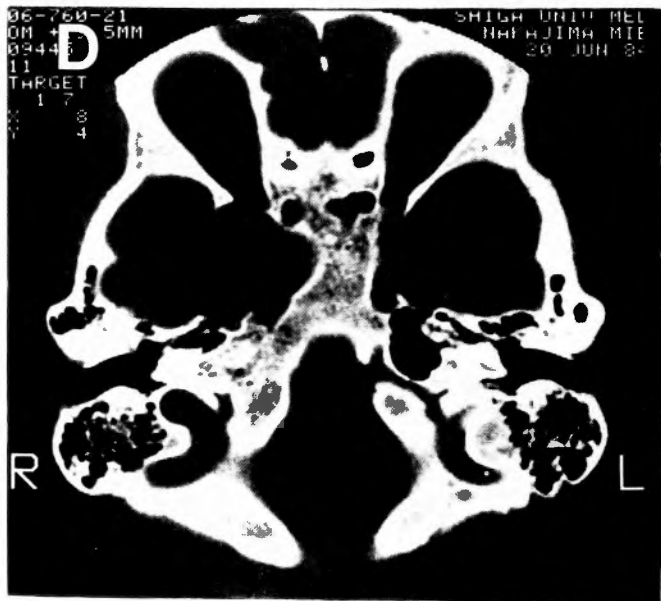

Fig. 3.

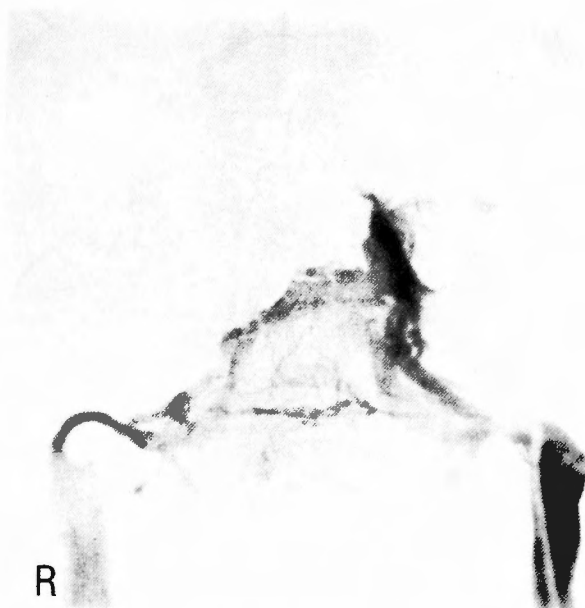

Fig. 4. *Patient 2.* Axial projection of cavernous sinography, showing an obliteration of the right cavernous sinus and the anterior intercavernous sinus.

results of routine laboratory examinations were within normal limits.

Plain radiograph of the skull showed erosion of the right anterior and posterior clinoid processes and excavation of the right half of the sella turcica. The right superior orbital fissure was enlarged. CT scan demonstrated an isodense round tumor in the right parasellar region, which was markedly and homogeneously enhanced after an administration of the contrast material (Fig. 3). The right cavernous sinus and the anterior intercavernous sinus were not opacified at cavernous sinography (Fig. 4). Right carotid angiography showed superior displacement of the cavernous and ganglionic segments of the right internal carotid artery. In addition, the inferior cavernous sinus artery and tiny tumor vessels were opacified (Fig. 5), and homogeneous tumor stain was seen on the subtraction films. Bilateral selective external carotid and left internal carotid angiograms were normal.

A right frontotemporal osteoplastic flap was raised and the parasellar region was reached intradurally. The dura mater of the medial one-third of the middle cranial fossa was elevated by an underlying compressible mass. A needle puncture of the mass resulted in profuse but non-pulsatile bleeding. The dura was incised and the spongy, highly vascular tumor was partially removed. First division of the trigeminal nerve was found to have penetrated the tumor. On removing the tumor, it became evident that the tumor arose from the cavernous sinus and extended between the two layers of the dura mater of the middle fossa. Paresthesia of her face disappeared but double vision persisted after the operation. Pathological diagnosis was a cavernous angioma.



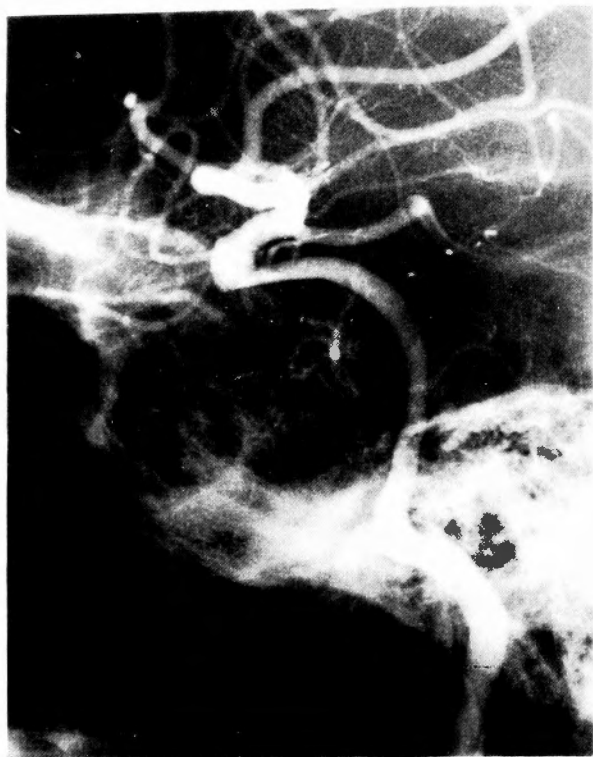

Fig. 5. *Patient 2.* Lateral projection of left carotid angiogram, showing a marked displacement and narrowing of the cavernous, ganglionic and petrous portions of the internal carotid artery. Small, irregular tumor vessels are opacified.

Discussion

Cavernous angiomas are relatively infrequent vascular anomalies involving the central nervous system. They usually occur in the parenchyma of the brain, and are characterized by an aggregation of sinusoidal blood vessels separated by fibrous septa without intervening brain tissue¹⁵⁾.

Intraparenchymal cavernous angiomas may occur in any age groups, and the sex distribution is equal. Of 164 such intraparenchymal lesions reported by VOIGT and YASARGIL²³⁾, 125 (76.8%) were supratentorial and 34 (20.7%) were infratentorial in location. In the remaining 4 patients, multiple lesions were found both infra- and supratentorially. Clinical onset is usually acute or subacute, commonly with initial symptoms of epileptic seizures, acute headache and subarachnoid or intracerebral hemorrhage^{4,23,24)}. Conventional angiography most often reveals a hypovascular area without abnormal feeding vessels, although a subtle vascular stain, possibly associated with a few draining veins, may be detected. CT scan usually demonstrates a well demarcated collection of round densities with mild contrast enhancement and no significant mass effect. CT scan is highly sensitive diagnostic method, but its findings are by no means specific^{22,24)}.

Extracerebral location of intracranial cavernomas are very rare. Although a few such lesions

involving the cerebellar tentorium^{7,16)} or the dura mater of the cerebral convexity¹¹⁾ have been reported, a majority of intracranial extracerebral cavernomas in the previous papers were found in the middle cranial fossa. In a careful search of the literature, we could collect 23 such cases excluding the cases repeatedly quoted by various authors^{1-3,5,6,8-10,12-14,17-22,25)}. Of particular interest is the fact that they often arose primarily from the cavernous sinus as was the case in our two patients^{1,5,6,12,14,22,25)}, or at least secondarily involved it.

In sharp contrast to intraparenchymal counterparts, cavernomas of the middle cranial fossa affect predominantly the middle-aged woman. Namely, twenty-two out of 25 patients including 2 of ours were female and only 3 were male. Twelve out of 25 patients were in their fifth decade of life, although the youngest was 22 years old and the oldest was 72 years old. It seems interesting to note here that the symptoms may occur or be exacerbated during pregnancy and disappear after delivery^{1,25)}. Unfortunately, however, sex hormone receptors in the tissue specimen have not been assayed yet. The tumor involved the left side in 10 patients and the right side in 10. In the remaining 5, laterality of the lesion was not specified or the mass occupied the midline position.

Onset of symptoms was acute in only 3 of 25 patients; in one of them hemorrhage from the tumor was found at operation⁶⁾. In 12, onset was insidious and the clinical course was chronic, with the interval between onset and admission ranging from 3 months to 12 years. No clinical details were given in the remaining 10 patients; two of them died of unrelated causes and the cavernoma of the middle cranial fossa was an incidental finding at autopsy^{19,21)}. Most common symptoms were headaches and those of slowly progressing involvement of cranial nerves II through VII in various combinations.

Plain radiograph of the skull was normal in 2 of 16 patients, and it demonstrated destruction of the bone in the parasellar region and/or the base of the middle cranial fossa in 14. Neither abnormal calcification within the tumor nor hyperostotic changes have been described. Radio-nuclide brain scan was positive in all of 8 patients with large lesions. Angiography was performed in 21 out of 25 cases. In contrast to intraparenchymal cavernomas, tumor stain was present in 14 and absent in 7, and the hypertrophied feeding vessels were found at least in 5 patients. Cavernous sinography in a case of SAVOJARDO²²⁾ and 2 of ours showed obstruction of the involved cavernous sinus. In all 9 patients in whom the CT scan was available, it demonstrated a highly and homogeneously enhancing mass with sharp margin and little or no peritumoral edema. Prior to an administration of the contrast medium, density of the mass was high in 4 patients^{2,3,17,18)} and similar to that of the brain in 4 (cases of HARADA et al.⁵⁾ and SAVOJARDO and PASSERINI²²⁾ and 2 of ours). The remaining one patient showed a mixed high and low density lesion; the low density area was proved to have corresponded to an area of previous hemorrhage⁵⁾. Bony erosion was precisely shown on the CT images with high level and wide window settings. Thus, CT scanning obviously is the single most useful diagnostic method, but its findings are by no means specific to cavernous angiomas and the CT differentiation between meningiomas and cavernous angiomas particularly seem to be hardly possible.

Although the cavernoma of the middle cranial fossa is a well-defined extraparenchymal lesion,

a total surgical removal is difficult for two reasons. Twenty-three of 25 patients were operated upon but the mass could not be totally removed and at least 7 of them expired mainly due to massive bleeding. In the remaining 2 patients the tumor was an incidental autopsy finding^{19,21)}. In our experience and that of several others, however, bleeding from the lesion at operation is certainly severe but usually not pulsatile and controllable by compression and application of hemostatic agents such as oxidized cellulose. The mass is also characteristically compressible, and can be reduced in size by enucleating a part of it and applying a series of purse-string sutures with progressively large diameters on the capsule¹⁾. The use of surgical laser would potentially improve the operative results in the future. Another factor that often prohibits a total removal is an anatomical one that cavernomas of the middle cranial fossa often arise from the cavernous sinus or secondarily involve it, incorporating the cranial nerves III through VI within it.

References

- 1) Finkemeyer H and Kautzky R: Das Kavernom des Sinus cavernosus. *Zbl Neurochir* **29**: 23-30, 1968.
- 2) Fukui M, Numaguchi Y, et al: Cavernous hemangioma of the central nervous system...Its diagnosis and treatment (in Japanese). *Neurol Med Chir (Tokyo)* **18** (Part II): 863-871, 1978.
- 3) Gi H, Mori K, et al: Intracranial cavernoma. Report of nine cases (in Japanese). *Neurol Surg (Tokyo)* **9**: 268-276, 1981.
- 4) Giombini S and Morello G: Cavernous angiomas of the brain. Account of fourteen personal cases and review of the literature. *Acta Neurochir (Wien)* **40**: 61-82, 1978.
- 5) Harada T, Aoyama N, et al: A case of extracerebral cavernous hemangioma of the middle fossa. (in Japanese). *Progr Computerized Tomogr (Tokyo)* **4**: 460-465, 1982.
- 6) Hirata Y, Matsukado Y, et al: A case of cavernous hemangioma with acute visual disturbance (in Japanese). *Neurol Surg (Tokyo)* **10**: 201-206, 1982.
- 7) Huber P: Gefaessmissbildungen und Gefaessstumoren der A. carotis externa und der Dura. *Fortschr Roentgen* **109**: 325-335, 1968.
- 8) Ichikizaki K, Shiobara R, et al: The usefulness of computed tomography for the diagnosis of intracranial cavernous hemangiomas (in Japanese). *Progr Computerized Tomogr (Tokyo)* **2**: 319-327, 1980.
- 9) Ishijima H, Matsumura H, et al: Intracranial cavernous hemangioma: Report of two cases (in Japanese). *Arch Jpn Chir* **35**: 748-753, 1966.
- 10) Ito J, Takahashi M, et al: Cavernous angioma of the middle cranial fossa with angiographic demonstration of feeding artery and tumor stain (in Japanese) (present authors' translation). *Rinsho Hoshasen (Tokyo)* **22**: 339-344, 1977.
- 11) Ito J, Konno K, et al: Convexity cavernous hemangioma. Its angiographic and CT findings. Report of a case (in Japanese). *Brain Nerve (Tokyo)* **30**: 737-747, 1978.
- 12) Kamrin R and Buchsbaum HW: Large vascular malformations of the brain not visualized by serial angiography. *Arch Neurol (Chicago)* **13**: 413-420, 1965.
- 13) Kawaguchi S and Ohsawa T: A case of cavernous hemangioma at the base of the skull (in Japanese). *Clin Neurol (Tokyo)* **5**: 705-708, 1965.
- 14) Kawai K, Fukui M, et al: Extracerebral cavernous hemangioma of the middle fossa. *Surg Neurol* **9**: 19-25, 1978.
- 15) McCormick WF: The pathology of vascular (arteriovenous) malformations. *J Neurosurg* **24**: 807-816, 1966.
- 16) McCormick WF and Boulter TR: Vascular malformations ("Angiomas") of the dura mater. Report of two cases. *J Neurosurg* **25**: 309-311, 1966.
- 17) Mori K, Handa H, et al: Cavernomas in the middle fossa. *Surg Neurol* **14**: 21-31, (1980).
- 18) Namba S: Extracerebral cavernous hemangioma of the middle cranial fossa. *Surg Neurol* **19**: 379-388, 1983.
- 19) Ogasawara S, Nakazawa K, et al: Cavernoma of the intracranial base (in Japanese). *Brain Nerve*

- (Tokyo) **25**: 735-737, 1973.
- 20) Ono M, Kurosawa N, et al: A case of cavernous angioma in the pituitary region and middle cranial fossa treated by means of electrically induced thrombosis (in Japanese) (present authors' translation). Clin Neurol (Tokyo) **19**: 326-327, 1979.
 - 21) Sansone ME, Liwnicz BH, et al: Giant pituitary cavernous hemangioma. Case report. J Neurosurg **53**: 124-126, 1980.
 - 22) Savoirdo M and Passerini A: CT, angiography, and RN scans in intracranial cavernous hemangiomas. Neuroradiology **16**: 256-260, 1978.
 - 23) Voigt K and Yasargil MG: Cerebral cavernous haemangiomas or cavernomas. Incidence, pathology, localization, diagnosis, clinical features and treatment. Review of the literature and report of an unusual case. Neurochirurgia (Stuttg) **19**: 59-68, 1976.
 - 24) Waga S: Cavernous angiomas (in Japanese). Neurol Surg (Tokyo) **9**: 881-895, 1981.
 - 25) Watanabe M: Ein Fall von Parasellarcavernom (in Japanese). Arch Jpn Chir **20**: 473-477, 1943.

和文抄録

中頭蓋窩の海綿状血管腫

滋賀医科大学脳神経外科

中洲 庸子, 半田 譲二, 松田 昌之

大津市民病院脳・神経外科

小 山 素 磨

頭蓋内脳実質外の cavernoma は、殆どが中頭蓋窩にみられ、海綿静脈洞内やその近傍に発生して、同静脈洞を巻き込みながら徐々に拡大していく。この型の cavernoma は我々の2症例を加えて25例の文献報告があり、青壮年の日本人女性に多く、頭痛、第2～7脳神経の症状が妊娠によって悪化をみることがしばしば報告されている。放射線学的診断には、CT scan が最も確実で、中頭蓋窩底の骨融解像、明瞭な境

界をもち強く均一な enhancement をうける dumb-bell型の腫瘍がみとめられる。しかし meningioma や転移性脳腫瘍との鑑別は必ずしも容易ではない。

外科的な全剔出は、高度に易出血性であることと、第3～6脳神経を腫瘍内に巻き込んでいることから、非常に困難である。今後、レーザーによる剔出術や、放射線治療の評価が必要である。