

A Case of Hodgkin's Disease of the Rectum

KATSUYOSHI TABUSE,* MASAHARU KATSUMI,* HIROKI YAMAUE,* SHIGEICHI SHOJI,*
KATSUYUKI IEDA,* and EISEI GEN**

*Department of Gastroenterological Surgery, Wakayama Medical College

**Department of Clinical Pathology, Wakayama Medical College

Received for Publication June. 17, 1983.

Abstract

Hodgkin's disease solitarily involving the rectum is quite an uncommon condition which has rarely been reported heretofore. Recently, a patient with this disease was encountered.

A 68-year-old Japanese men with the chief complaints of anal pain and constipation visited our clinic on November 16, 1981. Rectal examination disclosed a palpable mass of Borrmann II type in the anterior rectal wall. After radiotherapy with ^{60}Co , a Miles operation was performed. Radiotherapy was also carried out, combined with BONP therapy in the postoperative stage. The patient was discharged on March 14, 1982. He was successfully rehabilitated. Histopathologically, many Reed-Sternberg cells were found in the ulcer floor.

To the best of our knowledge, the present case was the first report in Japan. An effective treatment of this disease that promises favorable results seems to be surgical resection combined with radiotherapy and combined antitumor drug therapy.

Introduction

Hodgkin's disease of rectal origin is a very rare condition that has so far been reported only infrequently. Recently, we had experience with a patient with Hodgkin's disease involving the rectum alone, who had been erroneously diagnosed as having rectal cancer for lack of symptoms such as general lymph-node swelling, hepatomegaly, splenomegaly, and eosinophilia, which are usually characteristic of the disease. The present paper describes the findings in this particular case and some information obtained by literature review.

Report of a Case

A 68-year-old man with anal pain and constipation was first seen in November 1981. He had suffered from internal hemorrhoids for many years previously, however, in October 1980, anal pain was enhanced, and he became constipated and had a weight loss of about 11 pounds.

Physical findings on examination: His physical constitution was moderate. He was well

Key Word: Hodgkin's disease of the rectum, Reed-Sternberg cells.

索引語: 直腸, ホジキン病, リードステルンベルグ細胞.

Present address: 1-7 bancho Wakayama city Wakayama Japan.

The gist of the present paper was presented at the 37th annual meeting of the Japan Society of Colo-Proctology (Tokyo, November, 1982).

Table 1. Laboratory findings on admission

(1) Hematologic findings
RBC: $501 \times 10^4/\text{mm}^3$, Hb: 18.0 g/dl, Ht: 54%, WBC: $7,000/\text{mm}^3$ (eosinophils: 1%, basophils: 3%, lymphocytes: 29%), and platelet: $20.0 \times 10^4/\text{mm}^3$
(2) Blood biochemical findings
Total protein: 7.0 g/dl, albumin: 3.8 g/dl, GOT: 22, GPT: 17, LDH: 146, alkaline phosphatase: 62, and CEA: 1.7 ng/ml

nourished and was neither anemic nor jaundiced. None of the cervical, maxillary, and inguinal lymph nodes were enlarged. The heart and lung were normal. He had a flat belly, and the liver, spleen, or kidneys were not palpable. Rectal examination was performed and, as a result, a concave mass involving primarily the anterior wall of the rectum was palpated and the lumen in that part of the organ was narrowed.

Examination data on admission (Table 1): Hematologically, anemia was unseen. Atypical lymphocytes were not detected, nor was lymphopenia or eosinophilia evidenced. Liver function tests were all within normal limits. The only abnormality was positive occult blood.

Simple chest x-ray examination showed that lymph nodes in either the mediastinal or hilar region were not swollen, and pulmonary markings were normal (Fig. 1)

Ultrasonographic examination of the abdomen revealed that ascites and liver metastasis were absent, and that the spleen and kidneys were normal.

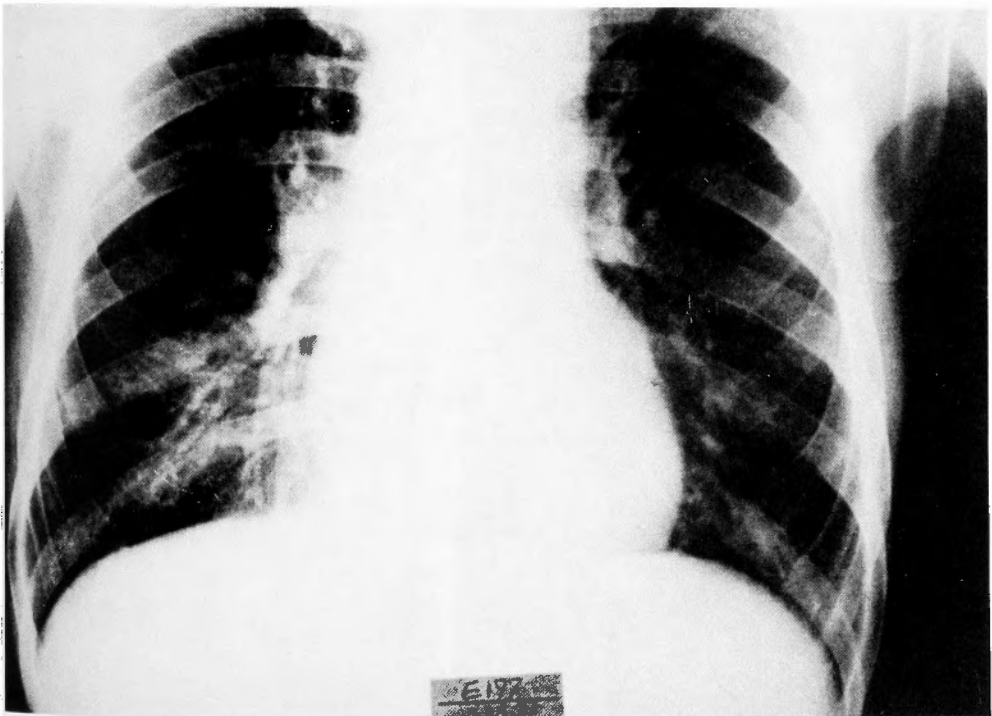

**Fig. 1.** Normal chest x-ray

Barium-enema examination showed not only an irregularly bordered filling defect approximately 3 cm from the anal verge but also a narrowing of the rectal lumen (Fig. 2).

Rectoscopically, a Borrmann II type tumor covering one-third of the circumference of the rectum was recognized. Its center was about 5 cm from the anal verge.

Preoperative biopsy demonstrated not only multinucleated cells and lymphocytes, but also large atypical mononucleated cells, some of which were binucleated, in the granulation tissue infiltrated with plasmocytes (Fig. 3). In some areas, high-density shadows indicating intensive eosinophilic infiltrations were recognized. The intranuclear structures were unclear because of strong artifacts and a diagnosis of undifferentiated carcinoma was made.

Preoperative treatment: Based on the principle of rectal cancer treatment in our department, radiotherapy was performed preoperatively. At the time of initial examination, the tumor protruded into the lumen of the rectum as ascertained by rectal examination. As therapy progressed, the protrusion regressed and the lesion looked as if it were ulceration. When the radiation dose amounted to 1,400 rads, the symptoms of fever and pain were exacerbated. Therefore, therapy was discontinued and a Miles abdominoperineal resection was performed.

Operative findings: No ascites was present in the peritoneal cavity, nor was there a metastatic lesion in the liver. Swollen lymph nodes (Azuki-bean-sized) were found at the root of the inferior mesenteric artery, but lymph nodes in all other regions, including preaortic ones were normal. The tumor mass existed in the anterior wall of the rectum, but it partially penetrated into the prostate. Miles abdominoperineal resection was performed and, simultaneously, eide-

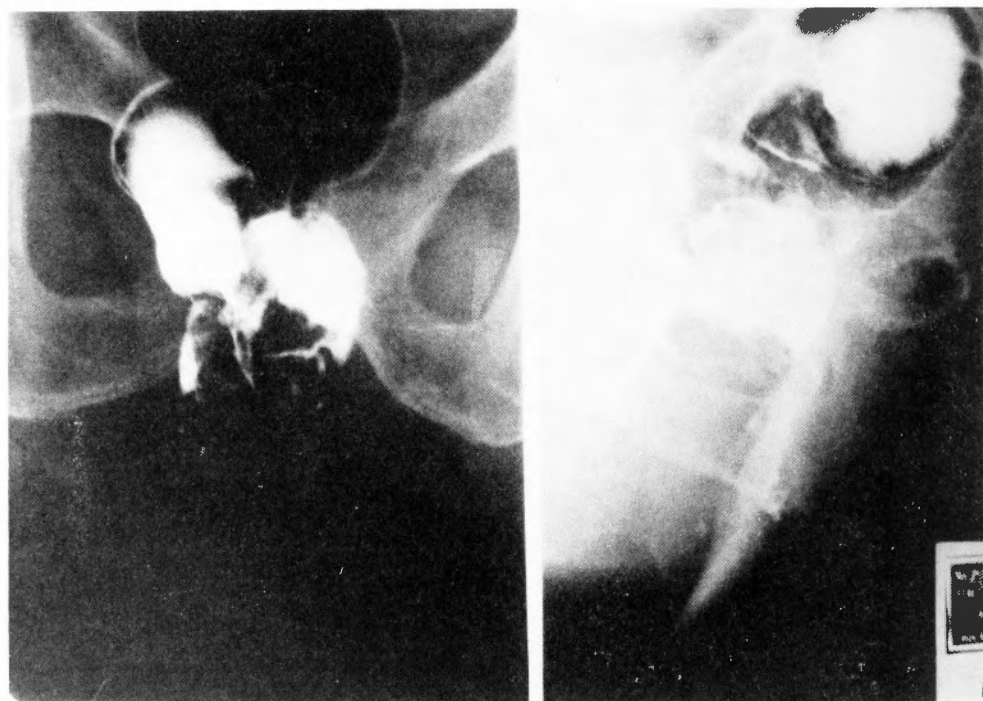

Fig. 2. Barium enema (left: front view, right: side view).

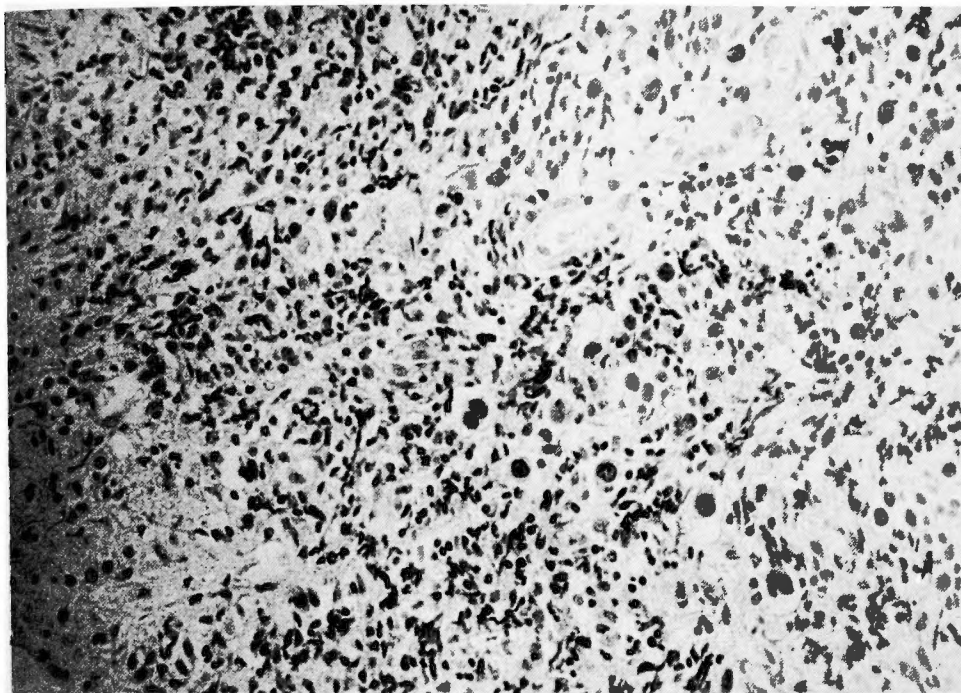

Fig. 3. Histology of preoperative biopsy (hematoxylin and eosin; $\times 125$).



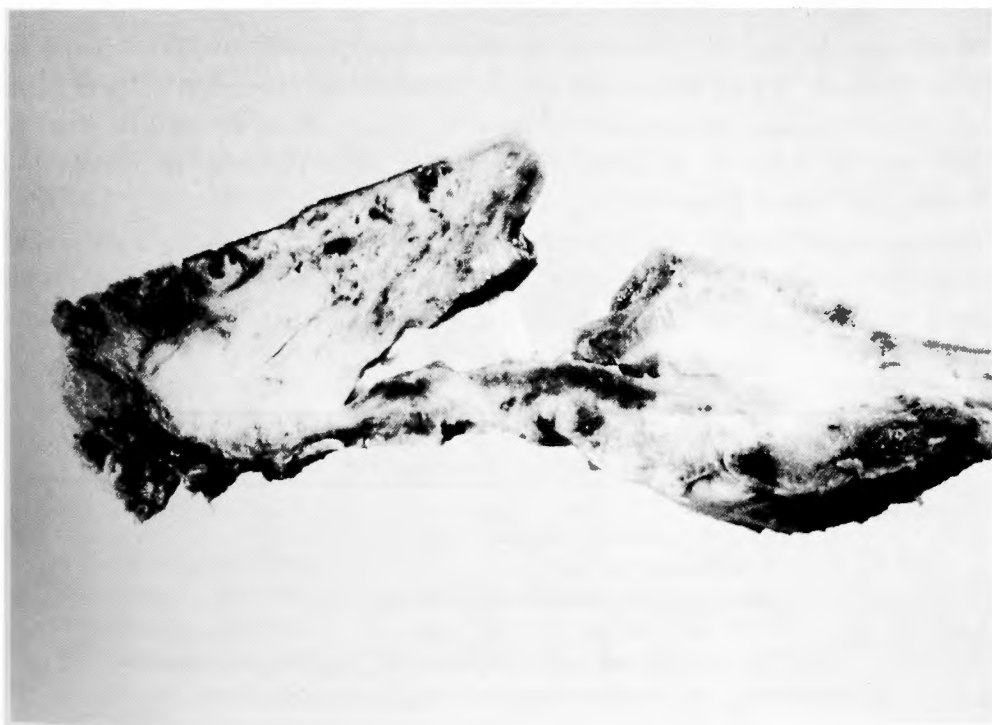

Fig. 4. Cut surface of resected specimen.

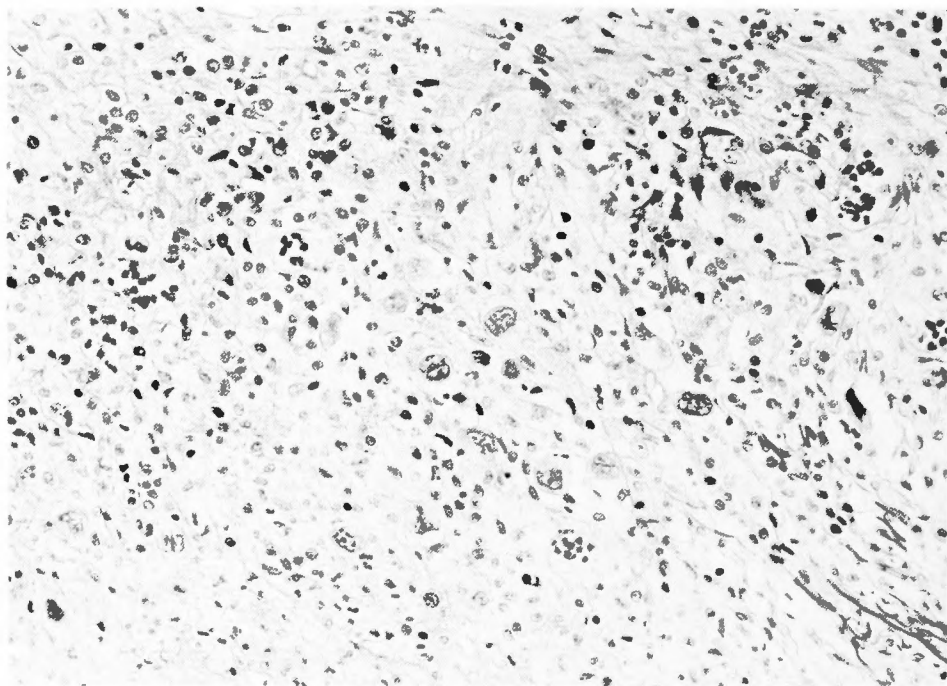

Fig. 5. Microscopic findings of resected apcimen (hematoxylin and eosin; $\times 250$).

ment of the related lymph nodes was done.

Macroscopic findings of the resected specimen: Serial rectangular sections of the rectal wall were prepared. Figure 4 shows one of those sections from the anal side. A round ulcer, $2.5 \times 2.5 \times 0.5$ cm in size, was present 3 cm from the dentate line on its oral side. The base of the lesion was flat, up to the periphery. The lesion was a type IV benign ulcer which was not protuberant and instead penetrated into the prostate.

Histopathologic findings: Large atypical mononucleated cells possessing nuclei, which are similar to the bubble-shaped nuclei with clear nucleoli of binucleated or multinucleated Reed-Sternberg cells, appeared in the granulation tissue of the ulcer base. In view of the fact that

Table 2. Particulars of treatments

Preoperative treatment:

Radiotherapy with 1,400 rad (7×200 rad) ^{60}Co

Surgical treatment:

Miles abdominoperineal resection (R_1)

Postoperative treatment:

Radiotherapy with 3,000 rad (15×200 rad) ^{60}Co

+

BONP therapy with 15mg/week of bleomycin, 1mg/week of vincristine, 50mg/week of procarbazine, and 30mg/day of prednisolone

+

OK-432 administration (maintenance dose: 2KE)

coexistent lymphocytes were not atypical, the patient was diagnosed as having Hodgkin's disease. The lymph nodes removed were proved intact and tumor cells were localized within the ulcer floor (Fig. 5).

Postoperative treatment: Radiotherapy (3,000 rads) and multiple antitumor chemotherapy, which was composed of BONP therapy (15 mg/week of bleomycin, 1 mg/week of vincristine, 50 mg/day of procarbazine, and 30 mg/day of prednisolone) and OK-432 treatment were carried out after operation (Table 2).

The patient was discharged on March 14, 1982. Since then, he has been well with no signs of recurrence.

Discussion

Hodgkin's disease often involves the digestive tract. In most cases, however, this occurs in an advanced stage of the disease after systemic dissemination^{2b} and the predilection for it is the terminal portion of the ileum where Peyer's patches are well developed⁶. In 1907, HESS *et al.*⁸ reported multiple Hodgkin's granuloma involving the stomach, small intestine, and rectosigmoid flexure. In 1956, GECHMAN *et al.*⁶ reviewed the literature and found four cases of Hodgkin's disease of the rectum. Since then, one case of Hodgkin's disease of the rectum has been reported by SHAPIRO *et al.* (1961)¹⁴, two by PERRY *et al.* (1972)¹³, and another by HARNED *et al.* (1976)⁷. These eight cases include only one patient in whom the lesion was limited to the rectum and none of the systemic lymph nodes were swollen. When the nine cases including the present case were classified by sex, the ratio of men to women was 1 to 1.3. Thus, women were slightly more susceptible to the disease. Their ages ranged from 22 to 68 years with an average of 40.3 years (Table 3).

The pathogenesis of Hodgkin's disease of the digestive tract remains to be clarified. However, due to the fact that these organs are involved mainly in a late stage of the disease, an inference may be drawn, as follows: The disease first affects the mesenteric lymph nodes, then lymphotropic metastasis occurs retrogressively to involve the digestive tract¹¹. However, in many of the reported cases of Hodgkin's disease of the rectum, the organ was invaded via the retroperitoneal route. The present case was unique in that the tumor developed solitarily in the rectum and any abnormalities were unseen in the related areas, and the pathogenesis was

Table 3. Reported cases of Hodgkin's disease of the rectum (1938-1983)

No.	Authors	Age (yrs)	Sex	Lymph nodes & other organs involved
1	Gallart, et al. (1938)	35	F	inguinal, spleen, liver
2	Craver, et al. (1945)	22	F	cervical, axillary
3	Pettinari, et al. (1947)	40	M	no signs of dissemination
4	Gechman, et al. (1956)	40	F	cervical, spleen, liver
5	Shapiro, et al. (1961)	46	M	cervical, axillary, inguinal, liver, spleen
6	Harned, et al. (1976)	31	M	axillary, inguinal, liver, spleen
7	Present authors	68	M	no signs of dissemination

unclear in this case.

Symptoms associated with Hodgkin's disease of the rectum, in common with other malignancies involving this organ, are due primarily to obstruction¹⁵⁾; that is, local pain, change in bowel habit, bleeding, and palpability of a mass. They may be accompanied with general symptoms such as Pel-Ebstein fever, pruritus, loss of weight, and anemia; however, anemia is rarely seen in Hodgkin's disease of the digestive tract⁶⁾.

Diagnostic means comprise barium-enema examination, rectoscopy, rectal fiberoscopy, and biopsy. It is true that the rectal wall in a focal region is somewhat softer in Hodgkin's disease than in cancer, but it is almost impossible to differentiate the former from the latter solely by barium enema examination^{3,7)}. In order to establish a diagnosis of Hodgkin's disease by biopsy, it is a requisite to confirm the following two points: 1) peculiar Reed-Sternberg cells are present, 2) coexistent lymphocytes are not atypical^{8,11)}.

Chemotherapy for Hodgkin's disease is performed mainly by means of MOPP* treatment⁹⁾. In the MOPP treatment, the CR** rate is usually as high as 80 per cent and may increase to 100 per cent in those patients without general symptoms⁹⁾. In the present study, however, we selected BONP treatment, in which bleomycin is substituted for NH_2 .

The diagnostic criteria of lymphoma of large intestinal origin, which were proposed by DAWSON *et al.*⁴⁾, are briefly described, as follows: 1) superficial lymph nodes are not palpable at the time of the first examination, 2) chest x-ray examination shows that the mediastinal lymph nodes are not swollen, 3) WBC and leukocyte differential count are normal, 4) at the time of laparotomy, only lymph nodes around a tumor are found to be swollen, and 5) neither the liver nor the spleen is invaded by tumor cells. According to the above criteria, our patient was considered to have Hodgkin's disease of rectal origin.

Furthermore, this case comes under the category of stage I_E according to Hodgkin's disease staging classification of Ann Arbor¹⁾ or classified under the category of H_o , Po , No , Ai , Iyo , Vo (stage III) according to the rules for interpretation of large intestinal cancer in Japan¹⁰⁾. It seems that the clinical stage of Hodgkin's disease of rectal origin is better represented by the latter classification. This disease is considered to be of "mixed cellularity" (MC) type according to the classification of Rye (1966)¹²⁾.

Conclusion

We report a case of Hodgkin's disease of rectal origin to demonstrate that Hodgkin's disease as well as carcinoma and non-Hodgkin's lymphoma may possibly develop in the rectum. The characteristics of Hodgkin's disease of the rectum are discussed, referring to the literature.

* a regimen of mechlorethamine, Oncovin (vincristine), procarbazine, and prednisone, used in cancer chemotherapy.

** Complete Regression

References

- 1) Carbone PP, Kaplan HS, Musshoff K, et al: Report of the committee on Hodgkin's disease staging classification. *Cancer Res* 1971; **31**: 1860-1.
- 2) Contreary K, Nance FC, Becker WF: Primary lymphoma of the gastrointestinal tract. *Ann Surg* 1980; **191**: 593-8.
- 3) Cornell DJO, Thompson AJ: Lymphoma of the colon. The spectrum of radiologic changes. *Gastro-intest Radiol* 1978; **2**: 377-85.
- 4) Dawson IMP, Cornes JS, Morson BC: Primary malignant lymphoid tumors of the intestinal tract. *Br J Surg* 1961; **49**: 80-9.
- 5) Desforjes JF, Rutherford CJ, Pirro A, et al: Hodgkin's disease. *New Eng J Med* 1979; **301**: 1212-22.
- 6) Gechman E, Bluth I: Hodgkin's disease of the rectum. *AMA Arch Intern Med* 1956; **97**: 483-91.
- 7) Harned RK, Sorrell MF: Hodgkin's disease of the rectum. *Radiology* 1976; **120**: 319-20.
- 8) Hess L: Über Blutbefunde bei Lymphdrüsen Erkrankungen. *Wien-Klin Wchnschr* 1907; **20**: 1352-61.
- 9) Harikoshi N, Ogawa I: Chemotherapy of malignant lymphoma. *Gann no Kagakuryoho (Cancer and Chemotherapy)* 1982; **9**(11): 1903-10. (in Japanese)
- 10) Jinnai D, Abe R, Baba S, et al: General rules for clinical and pathological studies on cancer of colon, rectum and anus. Kanehara & Co. Ltd. Tokyo. Japan. September 1980. (in Japanese)
- 11) Kageyama K, Mikata J, Watanabe M, et al: Pathology of Hodgkin's disease. *Gann no Rinsho (Jpn J Cancer Clinics)* 1973; **19**: 408-18. (in Japanese)
- 12) Lukes RJ, Craver LF, Hall TC, et al: Report of the nomenclature committee. *Cancer Res* 1966; **26**: 1311.
- 13) Perry PM, Cross RM, Morson BC: Primary malignant lymphoma of the rectum (22 cases). *Proc Roy Soc Med* 1972 Jan; **65**: 72.
- 14) Shapiro HA: Primary Hodgkin's disease of the rectum. *AMA Arch Intern Med* 1961; **107**: 270-3.
- 15) Spangler CC: Hodgkin's disease of intestine producing intestinal obstruction. *Am J Surg* 1940; **49**: 121-3.

和文抄録

直腸ホジキン病の一例

和歌山県立医科大学消化器外科

田伏 克惇, 勝見 正治, 山上 裕機, 庄司 繁市, 家田 勝幸

和歌山県立医科大学中検病理

玄 栄 世

直腸原発のホジキン病は極めて稀な疾患であり、文献的にも散見するにすぎない。我々は、最近、68才男性で、肛門部痛および便秘を主訴として来院し、直腸指診で前壁に、Borrmann II型の腫瘤を触知し、術前⁶⁰Co放射線療法施行後、直腸切断術を施行し、術後にも、放射線療法と多剤併用化学療法(MOMP)を施行

し、元気に社会復帰せしめ得た症例を経験した。本症例は、本邦第1例目と思われ、本症は、直腸に、非ホジキンリンパ腫と同様に存在するものであり、その治療法は、外科的切除か、放射線療法が有力であり、さらに多剤併用による免疫化学療法との合併治療が、良好な結果をもたらすと考えた。